



USMLE[®]

Step 2 CK

Lecture Notes

2019

Obstetrics and
Gynecology

USMLE[®] is a joint program of the Federation of State Medical Boards (FSMB) and the National Board of Medical Examiners (NBME), neither of which sponsors or endorses this product.

USMLE® STEP 2 CK: OBSTETRICS AND GYNECOLOGY

Lecture Notes

2019



Table of Contents

[USMLE Step 2 CK Lecture Notes 2019: Obstetrics and Gynecology](#)

[Cover](#)

[Title Page](#)

[Copyright](#)

[Editor](#)

[Feedback Page](#)

[Part I: Obstetrics](#)

[Chapter 1: Reproductive Basics](#)

[Placental Hormones](#)

[Physiologic Changes in Pregnancy](#)

[Physiology of Lactation](#)

[Embryology and Fetology](#)

[Perinatal Statistics and Terminology](#)

[Genetic Disorders](#)

[Chapter 2: Failed Pregnancy](#)

[Induced Abortion](#)

[Early Pregnancy Bleeding](#)

[Fetal Demise](#)

[Ectopic Pregnancy](#)

[Chapter 3: Obstetric Procedures](#)

[Obstetrical Ultrasound](#)

[Invasive Procedures](#)

[Prenatal Diagnostic Testing](#)

[Chapter 4: Prenatal Management of the Normal Pregnancy](#)

[Diagnosing Pregnancy](#)

[Establishing Gestational Age](#)

[Identifying Prenatal Risk Factors](#)

[Normal Pregnancy Events](#)

[Normal Pregnancy Complaints](#)

[Safe and Unsafe Immunizations](#)

[Chapter 5: Prenatal Laboratory Testing](#)

[First Trimester Laboratory Tests](#)

[Second Trimester Laboratory Tests](#)

[Third-Trimester Laboratory Tests](#)

[Chapter 6: Late Pregnancy Bleeding](#)

[Late Pregnancy Bleeding](#)

[Chapter 7: Perinatal Infections](#)

[Nonsexually Transmitted](#)

[Sexually Transmitted](#)

[Chapter 8: Obstetric Complications](#)

[Cervical Insufficiency](#)

[Multiple Gestation](#)

[Alloimmunization](#)

[Preterm Labor](#)

[Premature Rupture of Membranes](#)

[Post-term Pregnancy](#)

[Chapter 9: Hypertensive Complications](#)

[Hypertension in Pregnancy](#)

[Gestational Hypertension](#)

[Preeclampsia](#)

[Preeclampsia with Severe Features](#)

[Eclampsia](#)

[Chronic Hypertension with or without Superimposed](#)

[Preeclampsia](#)

[HELLP Syndrome](#)

[Chapter 10: Medical Complications in Pregnancy](#)

[Cardiac Disease](#)

[Thyroid Disease](#)

[Seizure Disorders](#)

[Diabetes](#)

[Anemia](#)

[Liver Disease](#)

[Urinary Tract Infections](#)

[Thrombophilias](#)

[Antiphospholipid Syndrome](#)

[Chapter 11: Disproportionate Fetal Growth](#)

[Intrauterine Growth Restriction](#)

[Macrosomia](#)

[Chapter 12: Antepartum Fetal Testing](#)

[Overview](#)

[Nonstress Test](#)

[Amniotic Fluid Assessment](#)

[Biophysical Profile \(BPP\)](#)

[Contraction Stress Test](#)
[Umbilical Artery Doppler](#)

[Chapter 13: Fetal Orientation in Utero](#)

[Orientation in Utero](#)

[Chapter 14: Normal and Abnormal Labor](#)

[Overview of Labor](#)

[Stages of Labor](#)

[Conduct of Normal Spontaneous Labor](#)

[Abnormal Labor](#)

[Obstetric Complications During Labor](#)

[Chapter 15: Obstetric Anesthesia](#)

[Physiology](#)

[Anesthetic Options During Labor](#)

[Chapter 16: Intrapartum Fetal Monitoring](#)

[Fetal Heart Rate Monitoring](#)

[Intrapartum Fetal Heart Rate Monitoring](#)

[Intrauterine Resuscitation](#)

[Fetal pH Assessment](#)

[Category III: Abnormal Tracings](#)

[Chapter 17: Operative Obstetrics](#)

[Operative Obstetrics](#)

[Vaginal Birth After Cesarean \(VBAC\)](#)

[External Cephalic Version](#)

[Chapter 18: Postpartum Issues](#)

[Postpartum Physiologic Issues](#)

[Postpartum Contraception and Immunizations](#)

[Postpartum Hemorrhage](#)

[Postpartum Fever](#)

[Part II: Gynecology](#)

[Chapter 1: Basic Principles of Gynecology](#)

[Female Reproductive Anatomy](#)

[Gynecologic Procedures](#)

[Chapter 2: Pelvic Relaxation](#)

[Pelvic Organ Prolapse](#)

[Vaginal Prolapse](#)

[Urinary Incontinence](#)

[Chapter 3: Disorders of the Vagina and Vulva](#)

[Vaginal Discharge](#)

[Vulvar Diseases](#)

[Chapter 4: Disorders of the Cervix and Uterus](#)

[Cervical Lesions](#)

[Cervical Neoplasia](#)

[Müllerian Anomalies](#)

[Enlarged Uterus](#)

[Endometrial Neoplasia](#)

[Chapter 5: Disorders of the Ovaries and Oviducts](#)

[Physiologic Enlargement](#)

[Prepubertal Pelvic Mass](#)

[Premenopausal Pelvic Mass](#)

[Painful Adnexal Mass](#)

[Postmenopausal Pelvic Mass](#)

[Chapter 6: Gestational Trophoblastic Neoplasia](#)

[Gestational Trophoblastic Neoplasia](#)

[Chapter 7: Sexually Transmitted Diseases](#)

[Spectrum of Organisms](#)

[STDs with Ulcers](#)

[STDs without Ulcers](#)

[Hepatitis B Virus \(HBV\)](#)

[Human Immunodeficiency Virus \(HIV\)](#)

[Chapter 8: Pelvic Pain](#)

[Pelvic Inflammatory Disease](#)

[Primary Dysmenorrhea](#)

[Secondary Dysmenorrhea](#)

[Chapter 9: Fertility Control](#)

[Fertility Control](#)

[Barrier-Spermicidal Methods](#)

[Steroid Contraception](#)

[Intrauterine Contraception](#)

[Long-Acting Reversible Contraception](#)

[Natural Family Planning—Periodic Abstinence](#)

[Coitus Interruptus](#)

[Vaginal Douche](#)

[Lactation](#)

[Sterilization](#)

[Chapter 10: Human Sexuality](#)

[Human Sexual Response Cycle](#)

[Sexual History-Taking](#)

[Sexual Dysfunction](#)

[Sexual Assault](#)

[Chapter 11: Menstrual Abnormalities](#)

[Menstrual Physiology](#)

[Premenarchal Vaginal Bleeding](#)

[Abnormal Vaginal Bleeding](#)

[Primary Amenorrhea](#)

[Secondary Amenorrhea](#)

[Chapter 12: Hormonal Disorders](#)

[Precocious Puberty](#)

[Premenstrual Disorders](#)

[Hirsutism](#)

[Polycystic Ovarian Syndrome](#)

[Infertility](#)

[Menopause](#)

[Chapter 13: The Female Breast](#)

[Normal Breast Development](#)

[Benign Breast Disorders](#)

[Breast Cancer](#)

USMLE® is a joint program of the Federation of State Medical Boards (FSMB) and the National Board of Medical Examiners (NBME), neither of which sponsors or endorses this product.

This publication is designed to provide accurate information in regard to the subject matter covered as of its publication date, with the understanding that knowledge and best practice constantly evolve. The publisher is not engaged in rendering medical, legal, accounting, or other professional service. If medical or legal advice or other expert assistance is required, the services of a competent professional should be sought. This publication is not intended for use in clinical practice or the delivery of medical care. To the fullest extent of the law, neither the Publisher nor the Editors assume any liability for any injury and/or damage to persons or property arising out of or related to any use of the material contained in this book.

© 2018 by Kaplan, Inc.

Published by Kaplan Medical, a division of Kaplan, Inc.

750 Third Avenue
New York, NY 10017

All rights reserved under International and Pan-American Copyright Conventions. By payment of the required fees, you have been granted the non-exclusive, non-transferable right to access and read the text of this eBook on screen. No part of this text may be reproduced, transmitted, downloaded, decompiled, reverse engineered, or stored in or introduced into any information storage and retrieval system, in any form or by any means, whether electronic or mechanical, now known or hereinafter invented, without the express written permission of the publisher.

ISBN-13: 978-1-5062-3627-8

EDITOR

Elmar Peter Sakala, MD, MA, MPH, FACOG

Professor of Gynecology and Obstetrics

Division of Maternal Fetal Medicine

Department of Gynecology and Obstetrics

Loma Linda University School of Medicine

Loma Linda, CA

CONTRIBUTORS

Joshua P. Kesterson, MD

Assistant Professor

Division of Gynecologic Oncology Department of Gynecology and Obstetrics

Penn State College of Medicine

Hershey, PA

Alvin Schamroth, MD, FACOG

Bethesda, MD

We want to hear what you think. What do you like or not like about the Notes? Please email us at **medfeedback@kaplan.com**.

Part I

OBSTETRICS

REPRODUCTIVE BASICS

LEARNING OBJECTIVES

- Describe the basic physiology of spermatogenesis, ovulation, pregnancy, and lactation
 - List the stages of fetal development and risks related to premature birth
 - Answer questions about the terminology and epidemiology of perinatal statistics and genetic disorders detectable at birth
-

PLACENTAL HORMONES

HUMAN CHORIONIC GONADOTROPIN

High-Yield 

Human chorionic gonadotropin (hCG) is produced by the placental syncytiotrophoblast and first appears in maternal blood 10 days after fertilization. It peaks at 9–10 weeks and then gradually falls to a plateau level at 20–22 weeks.

By **chemical structure** hCG is a glycoprotein with 2 subunits. The α -subunit is similar to luteinizing hormone (LH), follicle-stimulating hormone (FSH), and thyrotropin (TSH). The β -subunit is specific for pregnancy.

OB TRIAD

Human Chorionic Gonadotropin (hCG)

- Produced by syncytiotrophoblast
- Similar to LH, FSH, & TSH
- Maintains corpus luteum

The functions of hCG are as follows:

- **Maintain corpus luteum production** of progesterone until the placenta can take over maintenance of the pregnancy
- **Regulate steroid biosynthesis** in the placenta and fetal adrenal gland as well
- **Stimulate testosterone production** in the fetal male testes

If hCG levels are high, **twin pregnancy**, **hydatidiform mole**, choriocarcinoma, or embryonal carcinoma can occur. If levels are low, **ectopic pregnancy**, **threatened abortion**, or missed abortion can occur.

HUMAN PLACENTAL LACTOGEN

High-Yield

Human placental lactogen is chemically similar to anterior pituitary growth hormone and prolactin. Its level parallels placental growth, **rising throughout pregnancy**.

OB TRIAD

Human Placental Lactogen (hPL)

- Produced by syncytiotrophoblast
- Similar to HGH, prolactin
- Decreases insulin sensitivity

Its effect is to **antagonize** the cellular action of insulin, decreasing insulin utilization and thereby contributing to the predisposition of pregnancy to glucose intolerance and diabetes.

If levels are low, **threatened abortion or intrauterine growth restriction (IUGR)** can occur.

PROGESTERONE

High-Yield 

Progesterone is a steroid hormone produced after ovulation by the luteal cells of the corpus luteum to induce endometrial secretory changes favorable for blastocyst implantation. It is initially produced exclusively by the corpus luteum for up to 6–7 menstrual weeks. Between 7–9 weeks, both the corpus luteum and the placenta produce progesterone. After 9 weeks the corpus luteum declines, and progesterone is exclusively produced by the placenta.

OB TRIAD

Progesterone

- Produced by corpus luteum
- Prepares endometrium for implantation
- Decreased myometrial contractility

The functions of progesterone are as follows:

- **In early pregnancy** it induces endometrial secretory changes favorable for blastocyst implantation.
- **In later pregnancy** its function is to induce immune tolerance for the pregnancy and prevent myometrial contractions.

ESTROGEN

High-Yield

Estrogens are steroid hormones that occur in 3 forms. Each form has unique significance during a woman's life.

- **Estradiol** is the predominant moiety **during** the nonpregnant **reproductive years**. It is converted from androgens (produced from cholesterol in the follicular theca cells), which diffuse into the follicular granulosa cells containing the aromatase enzyme that completes the transformation into estradiol.
- **Estriol** is the main estrogen **during pregnancy**. Dehydroepiandrosterone-sulfate (DHEAS) from the fetal adrenal gland is the precursor for 90% of estriol converted by sulfatase enzyme in the placenta.
- **Estrone** is the main form **during menopause**. Postmenopausally, adrenal androstenedione is converted in peripheral adipose tissue to estrone.

Estradiol	Nonpregnant reproductive years	Follicle Granulosa
Estriol	Pregnancy	Placenta from fetal adrenal DHEAS
Estrone	After menopause	Adipose from adrenal steroids

Table I-1-1. Estrogens Throughout a Woman's Life

PHYSIOLOGIC CHANGES IN PREGNANCY

SKIN

- **Striae gravidarum:** “stretch marks” that develop in genetically predisposed women on the abdomen and buttocks
- **Spider angiomas** and **palmar erythema:** caused by increased skin vascularity
- **Chadwick sign:** bluish or purplish discoloration of the vagina and cervix caused by increased skin vascularity
- **Linea nigra:** increased pigmentation of the lower abdominal midline from the pubis to the umbilicus
- **Chloasma:** blotchy pigmentation of the nose and face

CARDIOVASCULAR

High-Yield

- **Arterial blood pressure:** Systolic and diastolic values both decline early in the first trimester, reaching a nadir by 24–28 weeks and then gradually rising toward term (but never returning quite to prepregnancy baseline). Diastolic falls more than systolic, as much as 15 mm Hg. Arterial blood pressure is **never normally elevated in pregnancy**.
- **Venous blood pressure:** Central venous pressure (CVP) is **unchanged with pregnancy**, but femoral venous pressure (FVP) increases two- to threefold by 30 weeks' gestation.
- **Plasma volume:** Plasma volume increases up to 50% with a significant increase by the first trimester. Maximum increase is by 30 weeks. This increase is even greater with multiple fetuses.
- **Systemic vascular resistance (SVR):** SVR equals blood pressure (BP) divided by cardiac output (CO). Because BP decreases and CO increases, SVR **declines** by 30%, reaching its nadir by 20 weeks. This enhances uteroplacental perfusion.
- **Cardiac output (CO):** CO **increases** up to 50%, with the major increase by 20 weeks. CO is the product of heart rate (HR) and stroke volume (SV), and both increase in pregnancy. HR increases by 20 beats/min by the third trimester. SV increases by 30% by the end of the first trimester.

CO is **dependent on maternal position**.

CO is **lowest** in the supine position because of inferior vena cava compression resulting in decreased cardiac return.

CO is **highest** in the left lateral position.

CO increases progressively through the three stages of labor.

- **Murmurs:** A systolic ejection murmur along the left sternal border is normal in pregnancy, owing to increased CO passing through the aortic and pulmonary valves. **Diastolic murmurs are never normal in pregnancy** and must be investigated.

Arterial blood pressure	Systolic	↓
	Diastolic	↓↓
Venous pressure	Central	Unchanged
	Femoral	↑
Peripheral vascular resistance		↓

Table I-1-2. Cardiovascular Changes

HEMATOLOGIC

High-Yield

- **Red blood cell (RBC) mass increases** by 30% in pregnancy; thus, oxygen-carrying capacity increases. However, because plasma volume increases by 50% the calculated hemoglobin and hematocrit values decrease by 15%. The nadir of the hemoglobin value is at 28–30 weeks' gestation. **This is a physiologic dilutional effect, not a manifestation of anemia.**
- **White blood cell (WBC) count increases** progressively during pregnancy, with a mean value of up to $16,000/\text{mm}^3$ in the third trimester.
- **Erythrocyte sedimentation rate (ESR) increases** in pregnancy because of the increase in gamma globulins.
- **Platelet count** normal reference range is **unchanged** in pregnancy.
- **Coagulation factors:** Factors V, VII, VIII, IX, XII, and von Willebrand factor **increase** progressively in pregnancy, leading to a hypercoagulable state.

GASTROINTESTINAL

- **Stomach:** Gastric motility **decreases** and emptying time **increases** from the progesterone effect on smooth muscle. This increase in stomach residual volume, along with upward displacement of intraabdominal contents by the gravid uterus, predisposes to aspiration pneumonia with general anesthesia at delivery.
- **Large bowel:** Colonic motility **decreases** and transit time **increases** from the progesterone effect on smooth muscle. This predisposes to increased colonic fluid absorption, resulting in constipation.

PULMONARY

High-Yield

- **Tidal volume** (V_t), the volume of air that moves in and out of the lungs at rest, **increases** with pregnancy to 40%. It is the only lung volume that does not decrease with pregnancy.
- **Minute ventilation** (V_e) **increases** up to 40% with the major increase by 20 weeks. V_e is the product of respiratory rate (RR) and V_t . RR remains unchanged, with V_t increasing steadily throughout the pregnancy into the third trimester.
- **Residual volume** (RV), the volume of air trapped in the lungs after deepest expiration, decreases up to 20% by the third trimester. This is largely due to the upward displacement of intraabdominal contents against the diaphragm by the gravid uterus.
- **Blood gases:** The rise in V_t produces a **respiratory alkalosis**, with a decrease in P_{CO_2} from 40 to 30 mm Hg and an increase in pH from 7.40 to 7.45. An increased renal loss of bicarbonate helps compensate, resulting in an alkalotic urine.

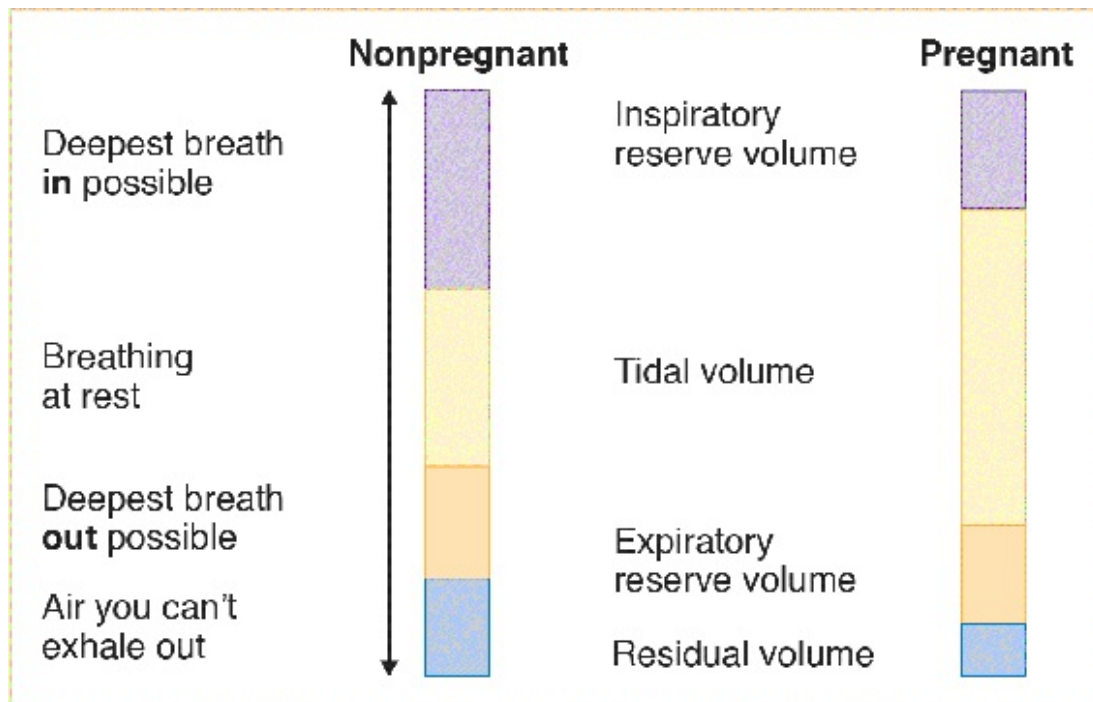

Figure I-1-1. Changes in Pulmonary System

RENAL

High-Yield

- The **kidneys increase** in size 1.5 cm because of the increase in renal blood flow; this hypertrophy does not reverse until three months postpartum.
- **Ureteral** diameter **increases** owing to the progesterone effect on smooth muscle; the right side dilates more than the left in 90% of patients.
- **Glomerular filtration rate (GFR)**, renal plasma flow, and creatinine clearance all **increase** by 50% as early as the end of the first trimester; this causes a 25% decrease in serum blood urea nitrogen (BUN), creatinine, and uric acid.
- **Urine glucose** normally **increases**; glucose is freely filtered and actively reabsorbed, although the tubal reabsorption threshold falls from 195 to 155 mg/dL.
- **Urine protein** remains **unchanged**.

ENDOCRINE

High-Yield

- **Pituitary** size **increases** up to threefold due to lactotroph hyperplasia and hypertrophy, making it susceptible to ischemic injury (Sheehan syndrome) from postpartum hypotension.
- **Adrenal** gland size is unchanged, but production of cortisol **increases** two- to threefold.
- **Thyroid** size remains **unchanged**; thyroid binding globulin (TBG) increases, resulting in **increased** total T_3 and T_4 (although free T_3 and free T_4 remain **unchanged**).

FETAL CIRCULATION

High-Yield 

Three **in utero shunts** exist within the fetus.

OB TRIAD

Fetal Circulation Shunts

- Ductus venosus (UA → IVC)
- Foramen ovale (RA → LA)
- Ductus arteriosus
(PA → DA)

- **Ductus venosus** carries blood **from umbilical vein to the inferior vena cava.**
- **Foramen ovale** carries blood **from right to left atrium.**
- **Ductus arteriosus** shunts blood **from pulmonary artery to descending aorta.**

PHYSIOLOGY OF LACTATION

ANATOMY

The breast is made of lobes of glandular tissue, with associated ducts for transfer of milk to the exterior and supportive fibrous and fatty tissue. On average, there are 15–20 lobes in each breast, arranged roughly in a wheel-spoke pattern emanating from the nipple area. The distribution of the lobes, however, is not even.

- There is a preponderance of glandular tissue in the upper outer portion of the breast (responsible for the tenderness in this region that many women experience prior to their menstrual cycle).
- About 80–85% of normal breast tissue is fat during the reproductive years. The 15–20 lobes are further divided into lobules containing alveoli (small saclike features) of secretory cells with smaller ducts that conduct milk to larger ducts and finally to a reservoir that lies just under the nipple. In the nonpregnant, nonlactating breast, the alveoli are small.
- During pregnancy, the alveoli enlarge; during lactation, the cells secrete milk substances (proteins and lipids). With the release of oxytocin, the muscular cells surrounding the alveoli contract to express the milk during lactation.
- Ligaments called **Cooper ligaments**, which keep the breasts in their characteristic shape and position, support breast tissue. In the elderly or during pregnancy, these ligaments become loose or stretched, respectively, and the breasts sag.
- The lymphatic system drains excess fluid from the tissues of the breast into the axillary nodes. Lymph nodes along the pathway of drainage screen for

foreign bodies such as bacteria or viruses.

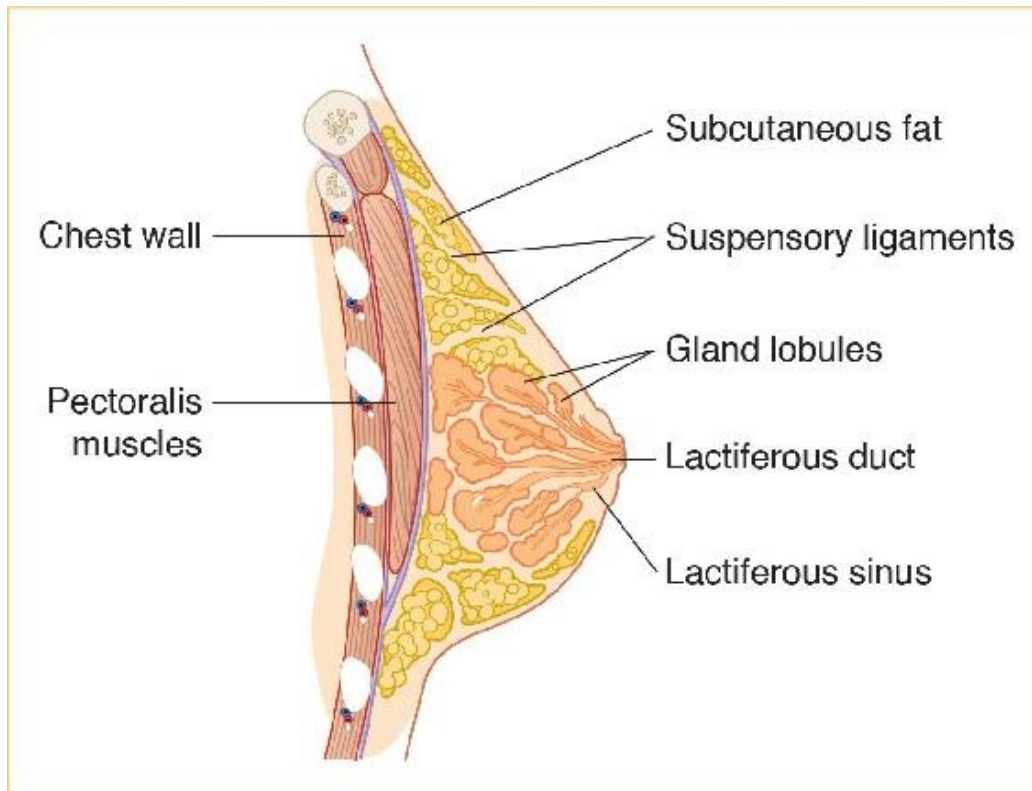

Figure I-1-2. Sagittal View of Breast

HORMONES

Reproductive hormones are important in the development of the breast in puberty and in lactation.

- **Estrogen**, released from the ovarian follicle, promotes the growth ducts.
- **Progesterone**, released from the corpus luteum, stimulates the development of milk-producing alveolar cells.
- **Prolactin**, released from the anterior pituitary gland, stimulates milk production.
- **Oxytocin**, released from the posterior pituitary in response to suckling, causes milk ejection from the lactating breast.

Estrogen	Ducts, nipples, fat
Progesterone	Lobules, alveoli
Prolactin	Milk production
Oxytocin	Milk ejection

Table I-1-3. Effect of Hormones on Breast

LACTATION

High-Yield 

The breasts become fully developed under the influence of **estrogen**, **progesterone**, and **prolactin** during pregnancy. **Prolactin** causes the production of milk, and **oxytocin** release (via the suckling reflex) causes the contraction of smooth-muscle cells in the ducts to eject the milk from the nipple.

- The first secretion of the mammary gland after delivery is colostrum. It contains more protein and less fat than subsequent milk, and contains IgA antibodies which impart some **passive immunity** to the infant. Most often it takes one to three days after delivery for milk production to reach appreciable levels.
- The expulsion of the placenta at delivery initiates milk production and causes the drop in circulating estrogens and progesterone. **Estrogen** antagonizes the positive effect of prolactin on milk production.
- The physical stimulation of suckling causes the release of oxytocin and stimulates prolactin secretion, causing more milk production.

EMBRYOLOGY AND FETOLOGY

EMBRYONIC AND FETAL DEVELOPMENT

Postconception week 1: most significant event is the **implantation of the blastocyst** on the endometrium.

Week 1 begins with fertilization of the egg and ends with implantation of the blastocyst onto the endometrial surface. Fertilization usually occurs in the distal part of the oviduct. The egg is capable of being fertilized for 12–24 hours. The sperm is capable of fertilizing for 24–48 hours. Week 1 can be divided into 2 phases:

OB TRIAD

Post-Conception Week 1

- **Starts** at conception
- **Ends** with implantation
- **Yields** morula → blastula

- The **intratubal** phase extends through the first half of the first week. It begins at conception (day 0) and ends with the entry of the morula into the uterine cavity (day 3). The conceptus is traveling down the oviduct as it passes through the 2-cell, 4-cell, and 8-cell stages.
- The **intrauterine** phase begins with entry of the morula into the uterus (day 3) and ends with implantation of the blastocyst onto the endometrial surface (day 6). During this time the morula differentiates into a hollow ball of cells. The outer layer will become the trophoblast or placenta, and the inner cell mass will become the embryo.

OB TRIAD

Post-Conception Week 2

- **Starts** with implantation
- **Ends** with 2-layer embryo
- **Yields** bi-laminar germ disk

Postconception week 2: most significant event is the development of the **bilaminar germ disk with epiblast and hypoblast layers**. These layers will eventually give rise to the 3 primordial germ layers.

OB TRIAD

Post-Conception Week 3

- **Starts** with 2-layer embryo
- **Ends** with 3-layer embryo
- **Yields** tri-laminar germ disk

Another significant event is the invasion of the maternal sinusoids by the syncytiotrophoblast. Because β -human chorionic gonadotropin (β -hCG) is produced in the syncytiotrophoblast, this now allows β -hCG to enter the maternal bloodstream. **β -hCG pregnancy test now can be positive for the first time.**

Postconception week 3: most significant event is the migration of cells through the primitive streak between the epiblast and hypoblast to form the **trilaminar germ disk with ectoderm, mesoderm, and endoderm layers**. These layers will give rise to the major organs and organ systems.

Postconception weeks 4–8 (period of major teratogenic risk): during this time, the major organs and organ systems are being formed.

- **Ectoderm:** central and peripheral nervous systems; sensory organs of seeing and hearing; integument layers (skin, hair, and nails)
- **Mesoderm:** muscles, cartilage, cardiovascular system, urogenital system
- **Endoderm:** lining of the gastrointestinal and respiratory tracts

OB TRIAD

Post-Conception Week 4-8

- Three germ layers differentiating
- Greatest risk of malformations
- Folic acid prevents NTD

PARAMESONEPHRIC (MÜLLERIAN) DUCT

This duct is present in all early embryos and is the primordium of the female internal reproductive system. **No hormonal stimulation is required.**

- In **males**, the Y chromosome induces gonadal secretion of müllerian inhibitory factor (MIF), which causes the müllerian duct to involute.
- In **females**, without MIF, development continues to form the fallopian tubes, corpus of the uterus, cervix, and proximal vagina.

FEMALE EXTERNAL GENITALIA

No hormonal stimulation is needed for differentiation of the external genitalia into labia majora, labia minora, clitoris, and distal vagina.

MESONEPHRIC (WOLFFIAN) DUCT

This duct is also present in all early embryos and is the primordium of the male internal reproductive system. **Testosterone stimulation is required** for development to continue to form the vas deferens, seminal vesicles, epididymis, and efferent ducts. This is present in males from testicular sources. In females, without androgen stimulation, the Wolffian duct undergoes regression. If a genetic male has an absence of androgen receptors, the Wolffian duct will also undergo regression.

MALE EXTERNAL GENITALIA

Dihydrotestosterone (DHT) stimulation is needed for differentiation of the external genitalia into a penis and scrotum. If a genetic male has an absence of androgen receptors, external genitalia will differentiate in a female direction.

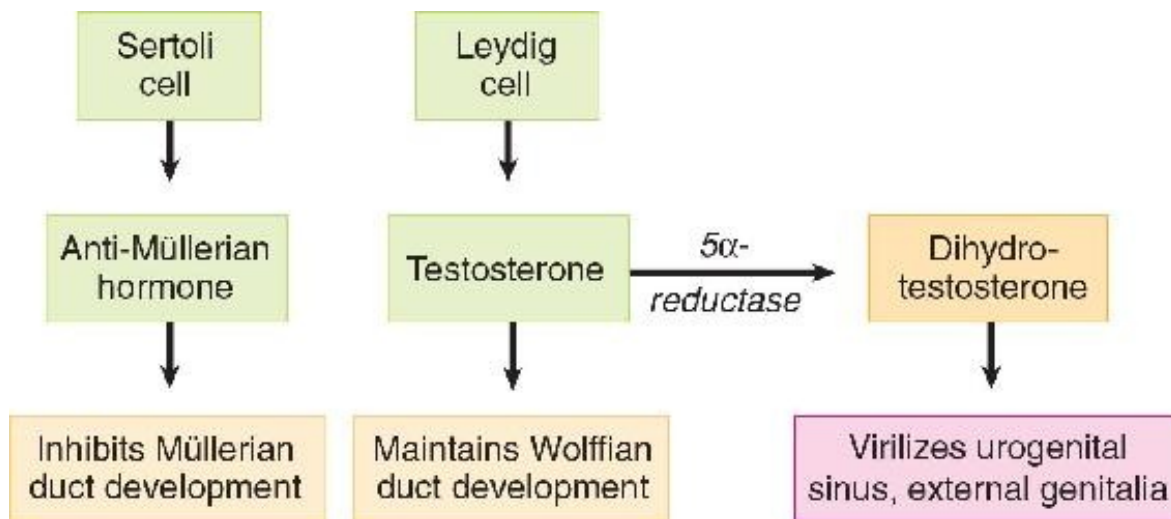

Figure I-1-3. Testicular Function

Hormones Needed for Genital Development		
♀	External?	None
	Internal?	
♂	External?	Androgen
	Internal?	

Table I-1-4. Hormones

Primordia	Female	Male	Major Determinant Factors

Gonadal			
Germ cells	Oogonia	Spermatogonia	Sex chromosomes
Coelomic epithelium	Granulosa cells	Sertoli cells	
Mesenchyme	Theca cells	Leydig cells	
Mesonephros	Rete ovarii	Rete testis	
Ductal			
Paramesonephric (Müllerian)	Fallopian tubes	Testis hydatid	Absence of zY chromosome
Mesonephric (Wolffian)	Uterus	Vas deferens	Testosterone
Mesonephric tubules	Part of vagina	Seminal vesicles	Müllerian-inhibiting factor
	Gartner's duct	Epididymis	
	Epoophoron	Efferent ducts	
	Paroophoron		
External Genitalia			
Urogenital sinus	Vaginal contribution	Prostate	Presence or absence of testosterone, dihydrotestosterone, and 5-alpha reductase enzyme
Genital tubercle	Skene's glands	Bulbourethral glands	
Urogenital folds	Bartholin's glands	Prostatic utricle	
Genital folds	Clitoris	Penis	
	Labia minora	Corpora spongiosa	
	Labia majora	Scrotum	

Table I-1-5. Embryology

TERATOLOGY

A 36-year-old woman undergoes a barium enema for rectal bleeding on February 1, with estimated radiation dose of 4 rad. Her last menstrual period (LMP) was January 1 and she has 35-day cycles. She was not using any contraception. On March 15, a urine pregnancy test is positive. She inquires about the risk to her fetus of teratogenic injury.

A teratogen is any agent that disturbs normal fetal development and affects subsequent function. The nature of the agent, as well as its timing and duration after conception, is critical. There are critical periods of susceptibility with each teratogenic agent and with each organ system.

The **stages** of teratogenesis are as follows:

- **From conception to end of second week:** embryo either survives intact or dies because the three germ layers have not yet been formed
- **Postconception weeks 3–8:** period of greatest teratogenic risk from formation of the three germ layers to completion of organogenesis
- **After week 9 of postconception:** teratogenicity is low but adverse effects may include diminished organ hypertrophy and hyperplasia

The **types** of agents that can result in teratogenesis or adverse outcomes are as follows:

- **Infectious:** Agents include bacteria (e.g., chlamydia and gonorrhea cause neonatal eye and ear infections), viruses (e.g., rubella, cytomegalovirus,

herpes virus), spirochetes (e.g., syphilis), and protozoa (e.g., toxoplasmosis).

- **Ionizing radiation:** No single diagnostic procedure results in radiation exposure to a degree that would threaten the developing pre-embryo, embryo, or fetus. No increase is seen in fetal anomalies or pregnancy losses with exposure of <5 rads. The greatest risk of exposure is between 8 and 15 weeks' gestation with the risk of nonthreshold, linear function at doses of at least 20 rads.
- **Chemotherapy:** Risk is predominantly a first-trimester phenomenon. Second- and third-trimester fetuses are remarkably resistant to chemotherapeutic agents.
- **Environmental:** Tobacco is associated with intrauterine growth restriction (IUGR) and preterm delivery, but no specific syndrome. Alcohol is associated with fetal alcohol syndrome: midfacial hypoplasia, microcephaly, intellectual disability, and IUGR.
- **Recreational drugs:** Cocaine is associated with placental abruption, preterm delivery, intraventricular hemorrhage, and IUGR. Marijuana is associated with preterm delivery but not with any syndrome.
- **Medications** (account for 1–2% of congenital malformations): The ability of a drug to cross the placenta to the fetus depends on molecular weight, ionic charge, lipid solubility, and protein binding. Drugs are listed by the FDA as category A, B, C, D, or X.

FDA PREGNANCY RISK CATEGORIES

High-Yield 

Prior to 2015

- **Category A:** adequate and well-controlled studies have **failed** to demonstrate a risk to the fetus. **Okay to use.** Examples include levothyroxine, folic acid, liothyronine.
- **Category B:** animal studies have **failed** to demonstrate a risk to the fetus but there are good studies in pregnant women. **Okay to use.** Examples include metformin, hydrochlorothiazide, cyclobenzaprine, amoxicillin, pantoprazole.
- **Category C:** animal studies have shown an **adverse effect** on the animal fetus; there are no good studies in humans but **potential benefits** may warrant use of the drug in pregnant women. **May use.** Examples include tramadol, gabapentin, amlodipine, trazodone.
- **Category D:** human studies have shown an **adverse effect** on human fetus but **potential benefits** may warrant use of the drug in pregnant women. **May use.** Examples include lisinopril, alprazolam, losartan, clonazepam, lorazepam.
- **Category X:** human studies have shown an **adverse effect** on human fetus and **risks clearly outweigh benefits** in pregnant women. **Do not use.** Examples include atorvastatin, simvastatin, warfarin, methotrexate, finasteride.

After 2015

The A, B, C, D, and X risk categories in use since 1979 have now been replaced with **narrative sections** and subsections to include **pregnancy** (includes labor and delivery), lactation (includes nursing mothers), and **females and males of reproductive potential**.

While the new labeling improves the old format, it still does not provide a definitive “yes or no” answer in most cases. Clinical interpretation is still required on a case-by-case basis.

The **Pregnancy** subsection will provide information about dosing and potential risks to the developing fetus, and **registry information** that collects and maintains data on how pregnant women are affected when they use the drug or biological product.

SPECIFIC SYNDROMES

High-Yield

- **Alcohol:** fetal alcohol syndrome—IUGR, **midfacial hypoplasia**, developmental delay, short palpebral fissures, **long philtrum**, multiple joint anomalies, cardiac defects
- **Diethylstilbestrol:** DES syndrome—**T-shaped uterus**, **vaginal adenosis** (with predisposition to **vaginal clear cell carcinoma**), cervical hood, incompetent cervix, preterm delivery
- **Dilantin:** fetal hydantoin syndrome—IUGR, **craniofacial dysmorphism** (epicanthal folds, depressed nasal bridge, oral clefts), **intellectual disability**, **microcephaly**, nail hypoplasia, heart defects
- **Isotretinoin (Accutane):** **congenital deafness**, **microtia**, CNS defects, congenital heart defects
- **Lithium:** **Ebstein's anomaly** (right heart defect)
- **Streptomycin:** VIII nerve damage, hearing loss
- **Tetracycline:** after fourth month, deciduous teeth discoloration
- **Thalidomide:** **phocomelia**, **limb reduction defects**, ear/nasal anomalies, cardiac defects, pyloric or duodenal stenosis
- **Trimethadione:** **facial dysmorphism** (short upturned nose, slanted eyebrows), cardiac defects, IUGR, intellectual disability
- **Valproic acid:** **neural tube defects** (spina bifida), cleft lip, renal defects
- **Warfarin:** **chondrodysplasia** (stippled epiphysis), microcephaly, intellectual disability, optic atrophy

PERINATAL STATISTICS AND TERMINOLOGY

Terminology	Definition
Gravidity	Total number of pregnancies irrespective of the pregnancy duration
Nulligravida	Woman who is not currently pregnant and has never been pregnant
Primigravida	Woman who is pregnant currently for the first time
Multigravida	Woman who is pregnant currently for more than the first time
Parity	Total number of pregnancies achieving ≥ 20 weeks' gestation
Nullipara	Woman who has never carried a pregnancy achieving ≥ 20 weeks' gestation
Primipara	Woman who has carried one pregnancy achieving ≥ 20 weeks' gestation
Multipara	Woman who has carried more than one pregnancy to ≥ 20 weeks' gestation
Parturient	Woman who is in labor
Puerpera	Woman who has just given birth

Table I-1-6. Terminology for Perinatal Statistics

Terminology	Definition
Abortion	Pregnancy loss prior to 20 menstrual weeks
Antepartum death	Fetal death between 20 menstrual weeks and onset of labor
Intrapartum death	Fetal death from onset of labor to birth
Fetal death	Fetal death between 20 menstrual weeks and birth

Perinatal death	Fetal/neonatal death from 20 menstrual weeks to 28 days after birth
Neonatal death	Newborn death between birth and the first 28 days of life
Infant death	Infant death between birth and first year of life
Maternal death	A woman who died during pregnancy or within 90 days of birth

Table I-1-7. Terminology for Perinatal Losses

Terminology	Definition
Birth rate	Number of live births per 1,000 total population
Fertility rate	Number of live births per 1,000 women ages 15–45 years
Fetal mortality rate	Number of fetal deaths per 1,000 total births
Neonatal mortality rate	Number of neonatal deaths per 1,000 live births
Perinatal mortality rate	Number of fetal + neonatal deaths per 1,000 total births
Infant mortality rate	Number of infant deaths per 1,000 live births
Maternal mortality ratio	Number of maternal deaths per 100,000 live births

Table I-1-8. Terminology for Mortality Rates

Figure I-1-4. Perinatal Mortality Terminology

GENETIC DISORDERS

HUMAN GENETICS IN PREGNANCY

A 37-year-old G5 P0 Ab4 comes for prenatal care at 7 weeks' gestation. She has experienced four previous spontaneous first-trimester abortions. She is concerned about the likelihood of her next pregnancy being successful.

Indicators for genetic counseling during pregnancy include the following:

- **Advanced maternal age:** women age ≥ 35 at increased risk of fetal nondisjunction trisomies (e.g., trisomies 21 and 18)
- **Incidence of chromosomal abnormalities by maternal age: the greater the age, the greater the risk**
- **Multiple fetal losses**
- **Previous child:** neonatal death, intellectual disability, aneuploidy, known genetic disorder
- **Pregnancy or fetal losses:** stillborn with birth defect, multiple pregnancy, or fetal losses
- **Family history:** genetic diseases, birth defects, intellectual disability,
- **Abnormal prenatal tests:** triple marker screen, sonogram
- **Parental aneuploidy**

CHROMOSOMAL ABERRATIONS

High-Yield

- **Aneuploidy** refers to **numeric chromosome abnormalities** in which cells contain other than 2 complete sets of 23 chromosomes. This usually occurs because of **nondisjunction**.

The **most common** aneuploidy is **trisomy**, the presence of an extra chromosome.

Most autosomal trisomies result in spontaneous abortion.

The **most common** trisomy in first-trimester losses is trisomy 16.

The **most common** trisomy at term is trisomy 21.

- **Polyploidy** refers to numeric chromosome abnormalities in which cells contain complete **sets of extra chromosomes**. The most common polyploidy is **triploidy** with 69 chromosomes, followed by **tetraploidy** with 92 chromosomes. An example of triploidy is an **incomplete molar** pregnancy, which occurs from fertilization of an egg by two sperm.
- **Structural alteration** refers to a condition in which chromosomal material is deleted, gained, or rearranged. It can involve single or multiple chromosomes. An example of a chromosomal deletion is del (5p) or cri du chat syndrome, which is a deletion of the short arm of chromosome 5.
- **Mosaicism** refers to the presence of ≥ 2 cytogenetically distinct cell lines in the same individual. Mosaicism can involve the placenta, the fetus, or both. Gonadal mosaicism can result in premature **ovarian failure** and predispose the gonad to **malignancy**.

NOTE

Trisomy: extra single, 47,XX+21

Monosomy: missing single, 45,X

Polyploidy: extra set, 69,XXY

TRANSLOCATIONS

High-Yield 

- **Reciprocal translocation** involves any 2 or more nonhomologous chromosomes and occurs when there is a **breakage and reunion** of portions of the involved chromosomes to yield new products. Carriers of **balanced reciprocal translocations** have 46 chromosomes, with both derivative chromosomes present. Offspring may also have 46 chromosomes but only one of the derivative chromosomes is present.
- **Robertsonian translocation** always involves the **acrocentric chromosomes** and is caused by centric fusion after loss of the satellite region of the short arms of the original acrocentric chromosome. The karyotype of a balanced Robertsonian translocation will appear to have only 45 chromosomes; however, the full complement of genetic material is present, and there are no clinical effects. The offspring may have 46 chromosomes but have double the genetic material of a particular chromosome.

CYTOGENETIC DISORDERS

High-Yield

At least 50% of first-trimester abortuses have abnormal chromosomes. The **2 most common aneuploidies in miscarriage** are trisomy 16 and monosomy X (50% of these abnormalities are autosomal trisomies, with trisomy 16 the most common).

- **Turner syndrome (45,X)** (also known as **gonadal dysgenesis** or **monosomy X**) (1 in 2,000 births) is most often the result of loss of the paternal X chromosome; 98% of these conceptions abort spontaneously. Obstetric ultrasound shows the characteristic nuchal skin-fold thickening and cystic hygroma. Those fetuses that do survive to term have the following:
 - Absence of secondary sexual development
 - Short stature
 - Streak gonads
 - Primary amenorrhea/primary infertility
 - Broad chest
 - Neck webbing
 - Urinary tract anomalies
 - Bicuspid aortic valve and aortic coarctation
 - Normal intelligence
 - Possible mosaic patterns, with ovarian follicles present
- **Klinefelter syndrome (47,XXY)** (1 in 1,000 births) is seldom diagnosed before puberty. Physical findings include tall stature, testicular atrophy, azoospermia, gynecomastia, and truncal obesity. Learning disorders, autoimmune diseases, and low IQ are common.
- **Down syndrome (trisomy 21)** (1 in 800 births) accounts for 50% of all

cytogenetic diseases at term. IUGR and polyhydramnios are common. T21 incidence increases with advancing maternal age. The syndrome is characterized by intellectual disability, short stature, muscular hypotonia, brachycephaly, and short neck. Typical facial appearance is oblique orbital fissures, flat nasal bridge, small ears, nystagmus, and protruding tongue. Congenital heart disease (**endocardial cushion defects**) is more common along with **duodenal atresia**.

OB TRIAD

Turner Syndrome

- Primary amenorrhea
- Web neck
- Streak gonads

OB TRIAD

Klinefelter Syndrome

- Testicular atrophy
- Gynecomastia
- Azoospermia

OB TRIAD

Down Syndrome

- Short stature
- intellectual disability
- Endocardial cushion cardiac defects

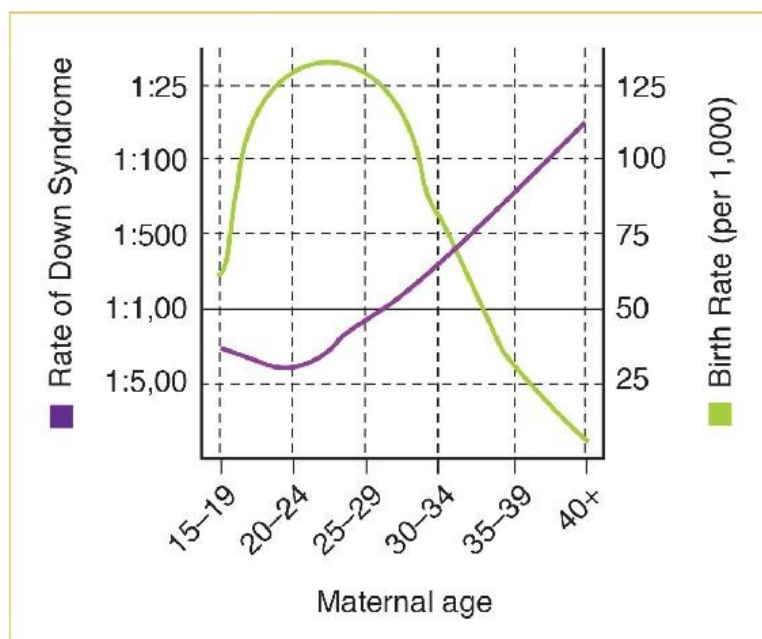

Figure I-1-5. Birth Rate and Rate of Down Syndrome versus Maternal Age

- **Edward syndrome (trisomy 18)** (1 in 5,000 births) is more frequent with advancing maternal age; 80% of cases occur in females. IUGR is common. It is associated with profound intellectual disability. Unique findings are rocker-bottom feet and clenched fists. Survival to age 1 year is <10%, with mean survival 14 days.
- **Patau syndrome (trisomy 13)** is more frequent with advancing maternal age. It is associated with profound intellectual disability. Associated findings

include IUGR, cyclopia, proboscis, holoprosencephaly, and severe cleft lip with palate. Survival to age 1 year is rare, with mean survival 2 days.

Name	Karyotype	Stature	IQ	Unique Finding
Klinefelter	47,XXY	Tall	Decreased IQ	Microgenitals, infertility
Turner	45,X	Short	Normal IQ	Web neck, coarctation aorta
Down	T21	Short	Functional intellectual disability	Duodenal atresia, AV canal defect
Edward	T18	Short	Severe intellectual disability	Abnormal feet, fist
Patau	T13	Short	Profound intellectual disability	Holoprosencephaly, cyclops

Table I-1-9. Genetic Syndromes

MENDELIAN DISORDERS

High-Yield

A 23-year-old black primigravida is seen at 12 weeks' gestation. She has been diagnosed with sickle cell trait (AS). Her husband and father of the baby is also AS. She inquires as to the risk of her baby having sickle cell disease (SS).

About **1%** of liveborn infants have a congenital Mendelian disorder. About **15%** of all birth defects are attributable to Mendelian disorders; of these, **70%** are autosomal dominant. The remainder are autosomal recessive or X-linked.

Autosomal dominant

Transmission occurs equally to males and females, and serial generations are affected. **Gross anatomic abnormalities are the most common findings.** Age of onset is usually delayed, with variability in clinical expression.

OB TRIAD

Autosomal Recessive

- Transmitted by both sexes
- Often skips generations
- Male and female carriers

Each affected individual has an affected parent (unless this is a new mutation).
Affected individuals will transmit the disease to 50% of their offspring.
Unaffected individuals will bear unaffected children (if penetrance is complete).
There are no carrier states.

Autosomal dominant examples include the following:

Polydactyly	Marfan syndrome	Neurofibromatosis
Huntington chorea	Myotonic dystrophy	Osteogenesis imperfecta
Achondroplasia	Polycystic kidneys	

Autosomal recessive

Transmission occurs equally to males and females, but the disease often skips generations. **Enzyme deficiencies are most common findings.** Age of onset is usually earlier with consistency in clinical expression. **Carrier states are common.**

- If both parents are heterozygous for the gene, 25% of offspring will be affected, 50% will be carriers, and 25% will be normal.

- If one parent is homozygous and one is heterozygous, 50% of offspring will be affected, and 50% will be carriers.
- If both parents are homozygous, 100% of children will be affected.
- **Carrier states are common.**

Autosomal recessive examples include the following:

Deafness	Albinism	Phenylketonuria
Congenital adrenal hyperplasia	Sickle cell anemia	Cystic fibrosis
Thalassemia	Tay-Sachs disease	Wilson disease

X-linked recessive

These conditions are functionally dominant in men, but may be dominant or recessive in women. There is no male-to-male transmission (because the father gives only his Y chromosome to his son), but transmission is 100% male to female. The usual transmission is from heterozygous females to male offspring in an autosomally dominant pattern.

OB TRIAD

X-Linked Recessive

- No male–male transmission
- Expressed only in males
- Female carriers

The disease is expressed in all males who carry the gene. Family history reveals the disorder is only found in male relatives, and commonly in maternal uncles.

X-linked recessive examples include:

Hemophilia A	Diabetes insipidus
Color blindness	Hydrocephalus
Complete androgen insensitivity	Duchenne muscular dystrophy

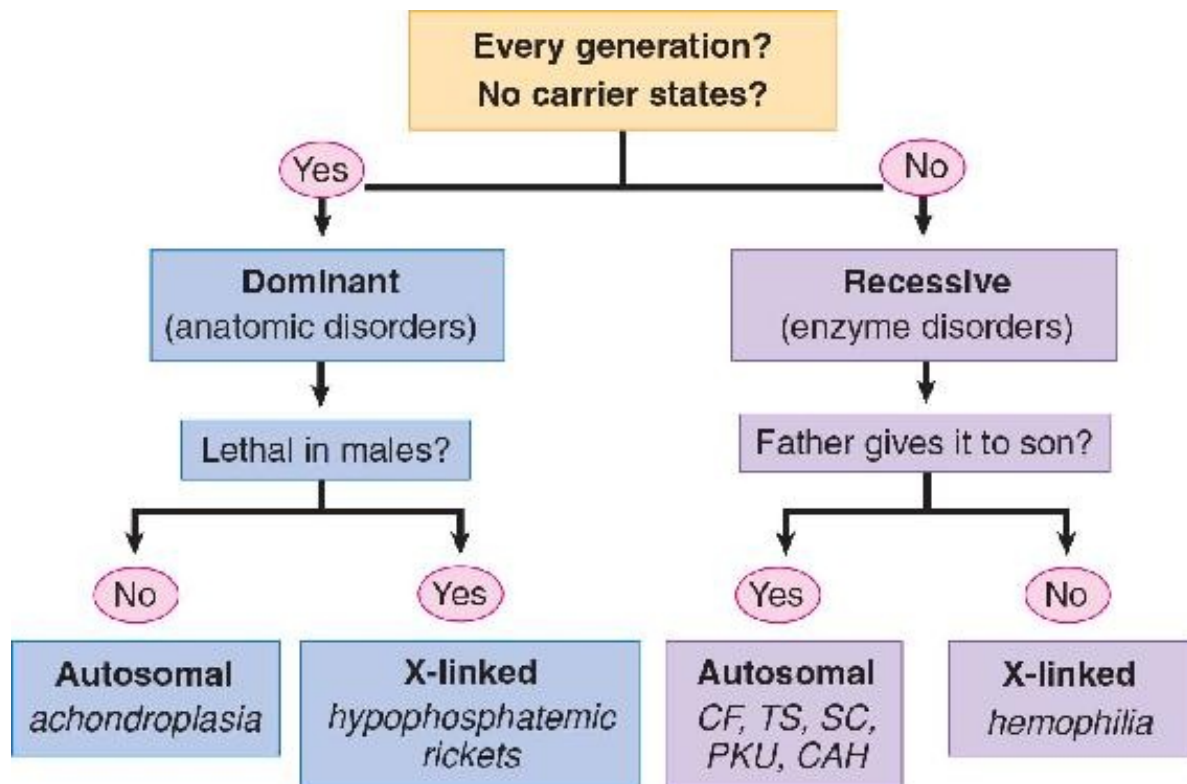

Figure I-1-6. Mendelian Genetics

X-linked dominant

These conditions may show up as two types of disorders:

- Manifested in female heterozygotes as well as carrier males (hemizygotes), e.g., hypophosphatemic rickets
- Manifested in female heterozygotes but lethal in males (the increased spontaneous abortion rate represents male fetuses), e.g., incontinentia pigmenti, focal dermal hypoplasia, orofaciodigital syndrome

	A	S
A		
A		

	A	S
A		
S		

	S	S
A		
S		

Calculations of Autosomal Recessive Risk

	X	X ^H
X		
Y		

Figure I-1-7. Calculations of X-linked Risk (Hemophilia)

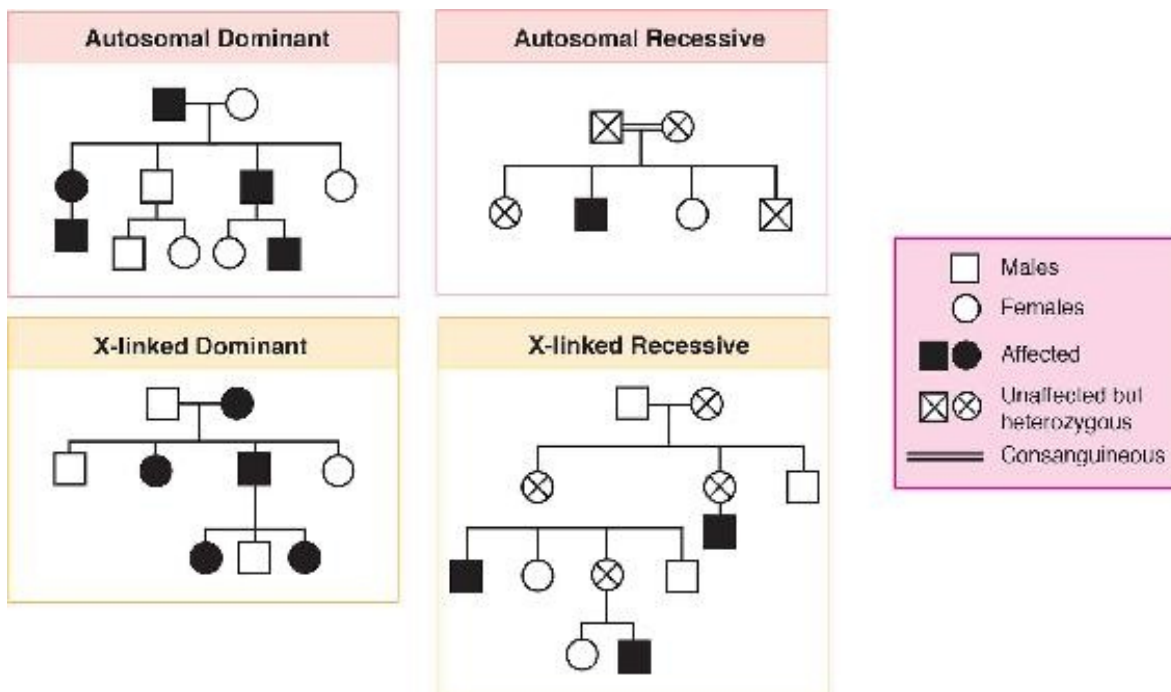

Figure I-1-8. Familial Transmission Patterns of Inheritance

MULTIFACTORIAL DISORDERS

High-Yield

A 32-year-old woman with corrected tetralogy of Fallot is pregnant at 18 weeks' gestation with a male fetus. She inquires as to the chance that her son has congenital heart disease.

The majority of birth defects (70%) are multifactorial or polygenic in origin, which means there is an **interaction of multiple genes with environmental factors**. Characteristic Mendelian patterns are not found, but there is an increased frequency of the disorder or phenotype in families. **Overall recurrence rate is 2–3%.**

- As the number of genes for a multifactorial trait increases, the liability for the disease increases.
- The more severe the malformation, the higher the risk for recurrence.

Examples of multifactorial inheritance include the following:

Neural tube defects	Cleft lip and palate
Congenital heart disease	Pyloric stenosis

- **Neural tube defects** (NTD) (1–2 per 1,000 births): The spectrum ranges from anencephaly to very slight vertebral defects. Result from failure of neural tube closure by **day 22–28 postconception**. Anencephaly and spina bifida occur with equal frequency. Polyhydramnios is frequently seen.

Women at high risk for NTD should take **4 mg** of folic acid. **Preconception folic acid supplementation** may decrease incidence

of NTD.

All women should take **0.4 mg** of folic acid.

- **Congenital heart disease (CHD)** (1% of births): The majority of isolated CHD are multifactorial **with an overall recurrence risk of 2%**. However, the specific recurrence risk depends on the defect and family history details. It is important to distinguish isolated defects from those that are part of a syndrome with a higher recurrence risk. Preconception folate reduces the risk of congenital CHD, as well as NTD.
- **Cleft lip and palate** (1 per 1,000 births): The risk of cleft lip in a second child of unaffected parents is 4%. If two children are affected, the risk of the third child being affected is 10%.
- **Pyloric stenosis (more common in males)**: The risk of the condition in the offspring of an affected parent is much greater if that parent is female.

FIELD RESEARCH

LEARNING OBJECTIVES

- Describe the detection and risks of ectopic pregnancy
 - List the approaches to induced abortion at different stages of fetal development
 - Describe the epidemiology and management of early pregnancy bleeding and fetal demise
-

INDUCED ABORTION

Nearly 50% of all pregnancies among American women are unintended, and 4 in 10 of these are terminated by abortion. Excluding miscarriages, 25% of all pregnancies end in abortion.

- Early first-trimester abortions pose virtually no long-term risk of infertility, ectopic pregnancy, spontaneous abortion (miscarriage), or congenital malformation (birth defect), and little or no risk of preterm or low birthweight deliveries. Very few abortion patients experience a complication that requires hospitalization.
- Numerous epidemiologic studies have shown no association between abortion and breast cancer or any other type of cancer.
- The risk of maternal death associated with abortion increases with advancing gestational age. The maternal mortality associated with childbirth is about 12 times as high as that associated with early first-trimester abortion.

FIRST-TRIMESTER METHODS

High-Yield

- **Vacuum curettage** (dilation and curettage [D&C]) (**most common abortion** procedure in the United States at 90%) is performed before 13 weeks' gestation. Prophylactic antibiotics are given to reduce the infection rate, and conscious sedation and paracervical block local anesthetic are administered for pain relief.

The cervical canal is dilated with tapered metal cervical dilators or hygroscopic/osmotic dilators such as **laminaria**.

Complications are rare but include endometritis (treated with outpatient antibiotics) and retained products of conception (POC) (treated with repeat curettage).

Maternal mortality ratio: **1 per 100,000** women.

- **Medical abortion: Mifepristone** has been marketed over the past decade as an alternative to surgical abortion. Medical induction of abortion can be induced using oral mifepristone (a **progesterone antagonist**) and oral misoprostol (prostaglandin E1). Use is limited to the first 63 days of amenorrhea.

Approximately 85% of patients will abort within three days. The earlier the gestational age, the higher the success rate. About 2% of patients abort incompletely and require vacuum curettage.

Rare cases of *Clostridium sordellii* sepsis have been reported.

SECOND-TRIMESTER METHODS

High-Yield

The more advanced the gestation, the higher the rate of complications.

- **Dilation and evacuation (D&E) (most common second-trimester abortion procedure):** Cervical dilation is performed by inserting osmotic laminaria dilators 24 hours prior to the procedure. The **cervical dilation in millimeters equals the number of weeks of gestation** (e.g., at 18 weeks, the cervix should be dilated 18 mm).

Early second-trimester abortions (13–14 weeks) can be performed by vacuum aspiration. After 14 weeks, the fetus is morcellated and removed in pieces. Ultrasound guidance can ensure complete evacuation of pregnancy tissues. A D&E is difficult to perform after 20 weeks due to toughness of fetal tissues.

An **intact D&E** involves more advanced pregnancies, with ≥ 2 days of laminaria treatment to obtain wide cervical dilation, allowing assisted breech delivery of the fetus under ultrasound guidance and decompression of the calvaria; the fetus is otherwise delivered intact (sometimes referred to as “partial birth” abortion). An intact D&E can be performed up to 24 weeks.

Pain relief is achieved through local, intravenous, or spinal anesthesia.

Immediate complications may include uterine perforation, retained tissue, hemorrhage, infection, and, rarely, disseminated intravascular coagulation. **Delayed complications** may include cervical trauma with resulting cervical insufficiency. Maternal mortality ratio is **4 per 100,000** women.

- **Labor induction methods:** Stimulation of **uterine contractions** to dilate the

cervix can be achieved with **prostaglandins** (intra-amniotic PGF_{2α}), vaginal PGE₂ (dinoprostone), IM 15-methyl PGF_{2α} (carboprost tromethamine), or PGE₁ (misoprostol). Interval from induction to delivery may be up to 24 hours.

Delivery of a live fetus may occur with use of prostaglandin (PG) analogs; feticidal agents used include intracardiac injection of KCl or digoxin.

Immediate complications include retained placentae (the most common problem with all PG abortions), hemorrhage, and infection. **Delayed complications** include cervical trauma with resulting cervical insufficiency. Maternal mortality ratio is **8 per 100,000** women.

Trimester	Method	Procedure	Maternity-Mortality Ratio
First Trimester	Surgical	Suction dilation & curettage (D&C)	1
	Medical	Mifepristone (progesterone antagonist)	1
Second Trimester	Surgical	Dilation & evacuation (D&E)	4
	PGE ₁	Induction of labor contractions	8
Any Trimester	Major surgery	Hysterotomy, hysterectomy	25

Table I-2-1. Methods of Induced Abortion

EARLY PREGNANCY BLEEDING

A 40-year-old woman (G3 P1 Ab1) at 9 weeks' gestation comes to the office complaining of vaginal bleeding. A urine pregnancy test was positive 3 weeks ago. She initially experienced breast tenderness, though it has now disappeared. She denies passage of any tissue vaginally.

NOTE

For more discussion about antiphospholipid syndrome, see Thrombophilias section in chapter 10.

Early pregnancy bleeding is bleeding that occurs before 12 weeks' gestation. The most common cause of early pregnancy loss is fetal in origin.

- **Cytogenetic etiology:** Most early pregnancy losses are caused by gross chromosomal abnormalities of the embryo or fetus.
- **Mendelian etiology:** Other losses may be caused by autosomal or X-linked dominant or recessive diseases.
- **Antiphospholipid syndrome:** An uncommon cause of early pregnancy loss. Some women with SLE produce antibodies against their own vascular system and fetoplacental tissues. Treatment is subcutaneous heparin.

Clinical Findings: **Speculum exam** is essential to rule out vaginal or cervical lesions that are causing bleeding.

- **RhoGAM** should be administered to all Rh-negative gravidas who undergo dilatation and curettage (D&C).
- **Molar** and **ectopic pregnancy** should be ruled out in all patients with early pregnancy bleeding.

CLINICAL ENTITIES

High-Yield

The following diagnoses represent findings along a continuum, from the beginnings of losing the pregnancy to complete expulsion of the products of conception (POC).

- **Missed abortion:** sonogram finding of a nonviable pregnancy without vaginal bleeding, uterine cramping, or cervical dilation. **Management:** Scheduled suction D&C, conservative management awaiting a spontaneous completed abortion, or induce contractions with misoprostol (PGE 1).
- **Threatened abortion:** sonogram finding of a viable pregnancy with vaginal bleeding but no cervical dilation (50% of these pregnancies will continue to term successfully). **Management:** Often the cause is implantation bleeding. Observation. No intervention is generally indicated or effective.
- **Inevitable abortion:** vaginal bleeding and uterine cramping leading to cervical dilation, but no POC has yet been passed. **Management:** Emergency suction D&C if bleeding is heavy to prevent further blood loss and anemia. Otherwise, conservative management awaiting a spontaneous completed abortion or induce contractions with misoprostol PGE 1.
- **Incomplete abortion:** vaginal bleeding and uterine cramping leading to cervical dilation, with some, but not all, POC having been passed. **Management:** Emergency suction D&C if bleeding is heavy to prevent further blood loss and anemia. Otherwise conservative management awaiting a spontaneous completed abortion or induce contractions with misoprostol PGE 1.
- **Completed abortion:** vaginal bleeding and uterine cramping have led to all POC being passed. This is confirmed by a sonogram showing no intrauterine

contents or debris. **Management:** Conservative if an intrauterine pregnancy had been previously confirmed. Otherwise, serial β -human chorionic gonadotropin (β -hCG) titers should be obtained weekly until negative to ensure an ectopic pregnancy has not been missed.



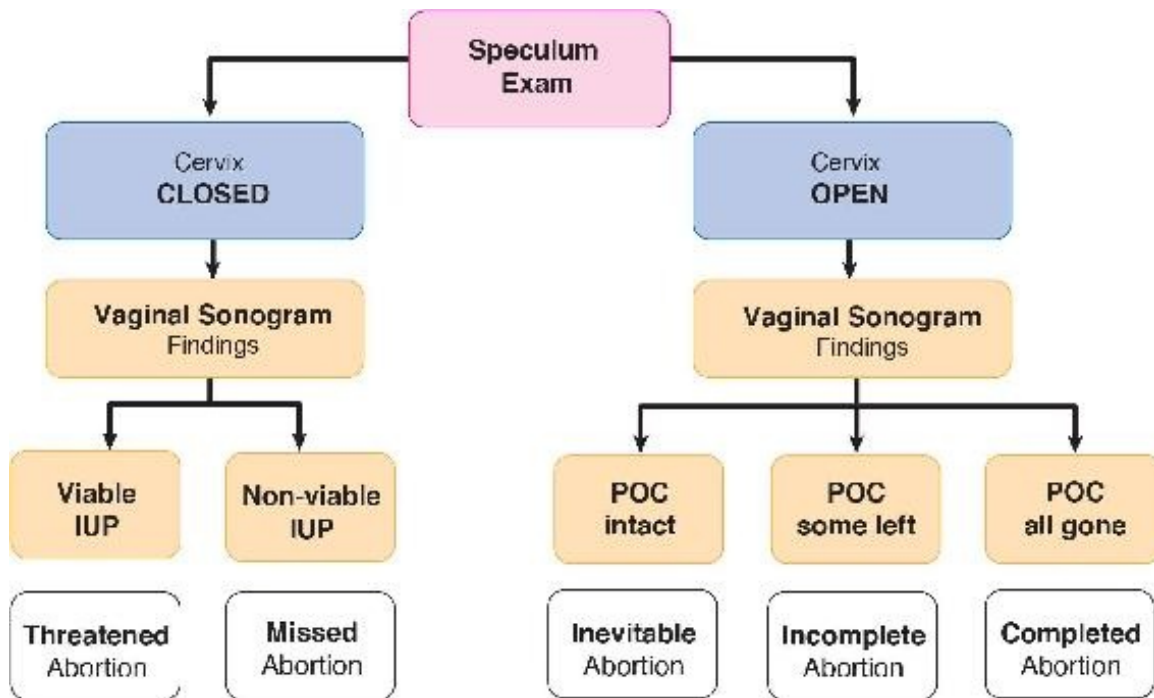

Used with permission: Emar Sa'ala, MD

Figure I-2-1. Approach to Early Pregnancy Bleeding

FETAL DEMISE

A 28-year-old multigravida at 33 weeks' gestation comes to the office stating she has not felt her baby move for 24 hours. A previous 18-week sonogram showed a single fetus with grossly normal anatomy. You are unable to find fetal heart tones by auscultation with a Doppler stethoscope.

From a medical viewpoint, fetal demise applies to any death after the embryo period (≥ 10 **menstrual weeks**). From a perinatal statistics viewpoint, the term applies to in utero death of a fetus after 20 weeks' gestation before birth.

Antenatal demise occurs before labor. **Intrapartum demise** defines death that occurs after the onset of labor.

Significance

- Disseminated intravascular coagulation (DIC) is the most serious consequence, with prolonged fetal demise (>2 weeks) resulting from release of tissue thromboplastin from deteriorating fetal organs.
- Grief resolution may be prolonged if psychosocial issues are not appropriately addressed.

Fetal demise is most commonly idiopathic. When a cause is identified, risk factors include antiphospholipid syndrome, overt maternal diabetes, maternal trauma, severe maternal isoimmunization, fetal aneuploidy, and fetal infection.

Clinical Findings. Before 20 weeks' gestation, the most common finding is uterine **fundus smaller than dates**. After 20 weeks' gestation, the most common symptom is maternal report of **absence of fetal movements**.

Diagnosis. Ultrasound demonstration of lack of fetal cardiac activity.

Management varies:

- **DIC present.** DIC is usually not seen until 4 weeks after demise. Coagulopathy should be ruled out with appropriate laboratory testing: platelet count, d-dimer, fibrinogen, prothrombin time, partial thromboplastin time. If DIC is identified, immediate delivery is necessary with selective blood product transfusion as clinically indicated.
- **No DIC present.** Delivery may best be deferred for a number of days to allow for an appropriate grief response to begin. Or if the patient wishes conservative management, follow weekly serial DIC laboratory tests. 90% of patients start spontaneous labor after 2 weeks.
- **Mode of delivery.** A dilatation and evacuation (D&E) procedure may be appropriate in pregnancies of <23 weeks' gestation if no fetal autopsy is indicated. Induction of labor with vaginal prostaglandin is appropriate in pregnancies of ≥23 weeks or if a fetal autopsy is indicated. Cesarean delivery is almost never appropriate for dead fetus.
- **Psychosocial issues.** Acceptance of the reality of the loss may be enhanced by allowing the patient and her family to see the fetus, hold the fetus, name the fetus, and have a burial. Encouraging expression of feelings and tears may speed grief resolution.
- **Identify cause.** Workup may include cervical and placental cultures for suspected infection, **autopsy** for suspected lethal anatomic syndrome, **karyotype** for suspected aneuploidy, **total body x-ray** for suspected osteochondrodysplasia, maternal blood for **Kleihauer-Betke** (peripheral

smear for suspected fetomaternal bleed). Amniocentesis can yield living fetal amniocyte cells although the fetus is demised. Up to 10% of the karyotypes show aneuploidy.



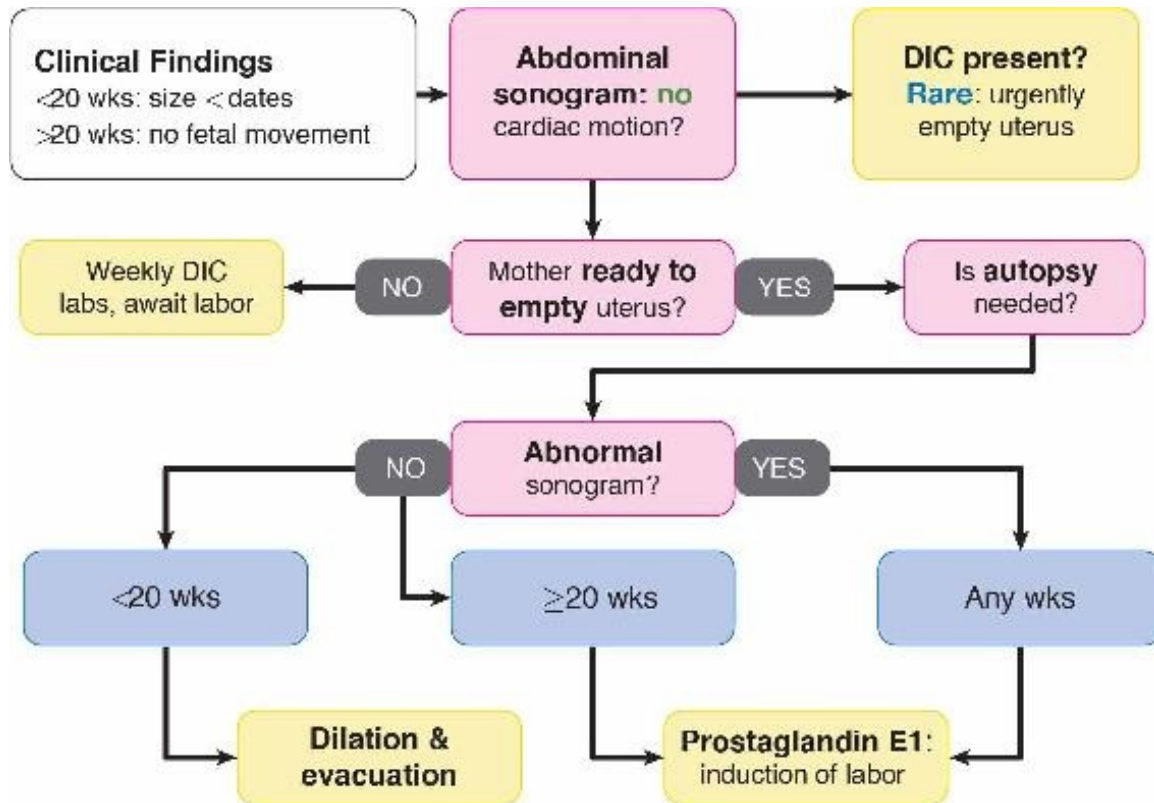

Used with permission: Elmar Sakala, MD

Figure I-2-2. Approach to Fetal Demise

ECTOPIC PREGNANCY

A 28-year-old woman visits the emergency department complaining of unilateral left-sided abdominal pain and vaginal spotting of 3 days' duration. Her last menstrual period was 8 weeks ago, and before this episode she had menses every 28 days. Her only previous pregnancy was an uncomplicated term spontaneous vaginal delivery. She had used intrauterine contraception for 3 years in the past. On pelvic examination the uterus is slightly enlarged, and there is left adnexal tenderness but no palpable mass. Quantitative serum β -hCG value is 2,600 mIU.

OB TRIAD

Ectopic Pregnancy

- **Secondary** amenorrhea
- **Unilateral** abdominal/pelvic pain
- Vaginal bleeding

Ectopic pregnancy (1% of pregnancies; 15% if patient has had one ectopic pregnancy) is pregnancy in which implantation has occurred outside of the uterine cavity. The most common location is an oviduct; within the oviduct, the most common location is the distal ampulla.

With a positive pregnancy test, the **differential diagnosis** consists of a threatened abortion, incomplete abortion, ectopic pregnancy, and hydatidiform mole. In a reproductive-age woman with abnormal vaginal bleeding, always consider the possibility of pregnancy or complication of pregnancy.

The **most common** predisposing cause is previous pelvic inflammatory disease (PID). Ectopic pregnancy risk is increased from any obstruction of normal zygote migration to the uterine cavity from tubal scarring or adhesions from any origin: infectious (PID, IUD), postsurgical (tubal ligation, tubal surgery), or congenital (diethylstilbestrol [DES] exposure).

Scarring or Adhesions Obstructing Normal Zygote Migration	
Infectious	Pelvic inflammatory disease
Postsurgical	Tuboplasty/ligation
Congenital	Diethylstilbestrol

Table I-2-2. Risk Factors for Ectopic Pregnancy**Clinical Findings.**

- **Symptoms.** The **classic triad** with an unruptured ectopic pregnancy is amenorrhea, vaginal bleeding, and unilateral pelvic-abdominal pain. With a ruptured ectopic pregnancy, the symptoms will vary with the extent of intraperitoneal bleeding and irritation. Pain usually occurs after 6–8 menstrual weeks.
- **Signs.** The classic findings with an unruptured ectopic pregnancy are unilateral adnexal and cervical motion tenderness. Uterine enlargement and fever are usually absent. With a ruptured ectopic pregnancy, the findings reflect peritoneal irritation and the degree of hypovolemia. Hypotension and tachycardia indicate significant blood loss. This results in abdominal guarding and rigidity.
- **Investigative findings.** A β -hCG test will be positive. Sonography may or may not reveal an adnexal mass, but most significantly no intrauterine pregnancy (IUP) will be seen.

Diagnosis. The diagnosis of an unruptured ectopic pregnancy rests on the results of a quantitative serum β -hCG titer combined with the results of a vaginal sonogram. It is based on the assumption that when a normal intrauterine pregnancy has progressed to where it can be seen on vaginal sonogram at 5 weeks' gestation, the serum β -hCG titer will exceed 1,500 mIU. With the lower resolution of abdominal sonography, an IUP will not consistently be seen until 6 weeks' gestation. The β -hCG discriminatory threshold for an abdominal ultrasound to detect an intrauterine gestation is 6,500 mIU compared with 1,500 mIU for vaginal ultrasound.

NOTE

Diagnosis of ectopic pregnancy is presumed when **β -hCG titer >1,500 mIU**.

Failure to see a normal intrauterine gestational sac when **β -hCG titer >1,500 mIU** is **presumptive diagnosis of an unruptured ectopic pregnancy**. No intrauterine pregnancy is seen with vaginal sonogram.

Management.

- **Ruptured ectopic.** Diagnosis of a ruptured ectopic pregnancy is presumed with a history of amenorrhea, vaginal bleeding, and abdominal pain in the presence of a hemodynamically unstable patient. Immediate surgical intervention to stop the bleeding is vital, usually by laparotomy.
- **Intrauterine pregnancy.** If the sonogram reveals an IUP, management will be based on the findings. If the diagnosis is hydatidiform mole, the patient should be treated with a suction curettage and followed up on a weekly basis with β -hCG.
- **Possible ectopic.** If the sonogram does not reveal an IUP but the quantitative β -hCG is <1,500 mIU, it is impossible to differentiate a normal IUP from an ectopic pregnancy. Because β -hCG levels in a normal IUP double every 58 hours, the appropriate management will be to repeat the quantitative β -hCG and vaginal sonogram every 2–3 days until the β -hCG level exceeds 1,500 mIU. With that information an ectopic pregnancy can be distinguished from an IUP.
- **Unruptured ectopic.** Management can be medical with methotrexate or surgical with laparoscopy. Medical treatment is preferable because of the lower cost, with otherwise similar outcomes.

Methotrexate. This **folate antagonist** attacks rapidly proliferating tissues including trophoblastic villi. Criteria for methotrexate include pregnancy mass <3.5 cm diameter, absence of fetal heart motion, β -hCG level <6,000 mIU, and no history of folic supplementation. Single dose 1 mg/kg is 90% successful. Patients with an ectopic pregnancy should be advised of the somewhat increased incidence of recurrent ectopic pregnancies. Follow-up with **serial β -hCG levels** is crucial to ensure pregnancy resolution. Rh-negative women should be administered **RhoGAM**.

Laparoscopy. If criteria for methotrexate are not met, surgical evaluation is performed through a laparoscopy or through a laparotomy incision. The preferred procedure for an unruptured ampullary tubal pregnancy is a **salpingostomy**, in which the trophoblastic villi are dissected free preserving the oviduct. Isthmic tubal pregnancies are managed with a **segmental resection**, in which the tubal segment containing the pregnancy is resected.

Salpingectomy is reserved for the patient with a ruptured ectopic pregnancy or those with no desire for further fertility. After a salpingostomy, β -hCG titers should be obtained on a weekly basis to make sure there is resolution of the pregnancy. Rh-negative women should be administered **RhoGAM**.

Patients who are treated with methotrexate or salpingostomy should be followed up with β -hCG titers to ensure there has been complete destruction of the ectopic trophoblastic villi.



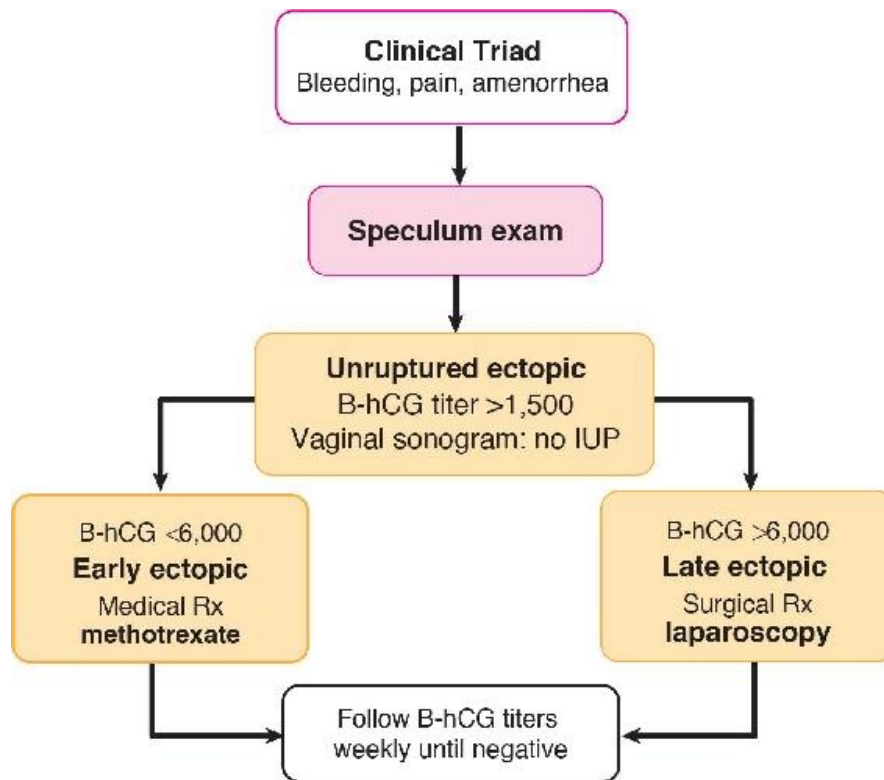

Used with permission: Elmar Sakala, MD

Figure I-2-3. Approach to Ectopic Pregnancy

SYSTEMIC PROCEDURES

LEARNING OBJECTIVES

- Describe routine and high-risk prenatal diagnostic testing
 - Describe the appropriate use of obstetrical monitoring procedures including U/S, chorionic villus sampling, amniocentesis, percutaneous umbilical blood sampling, and fetoscopy
-

OBSTETRICAL ULTRASOUND

Obstetrical ultrasound uses low-energy, high-frequency sound waves.

- Early first-trimester ultrasound utilizes a crown–rump (**CRL**) measurement.
- Later second- and third-trimester ultrasound utilizes four measurements: biparietal diameter (**BPD**), head circumference (**HC**), abdominal circumference (**AC**), and femur length (**FL**).

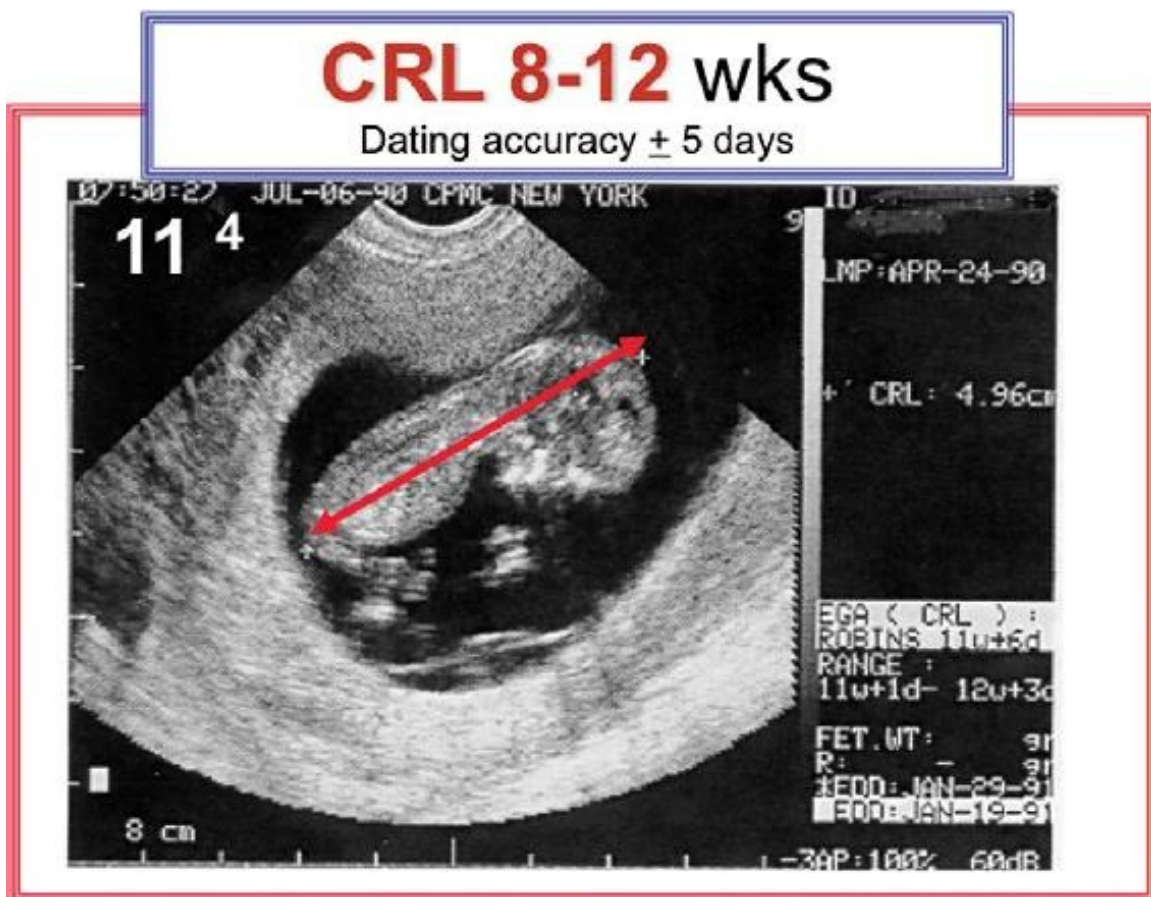

Figure I-3-1. First-Trimester Obstetrical U/S Showing Crown Rump Length



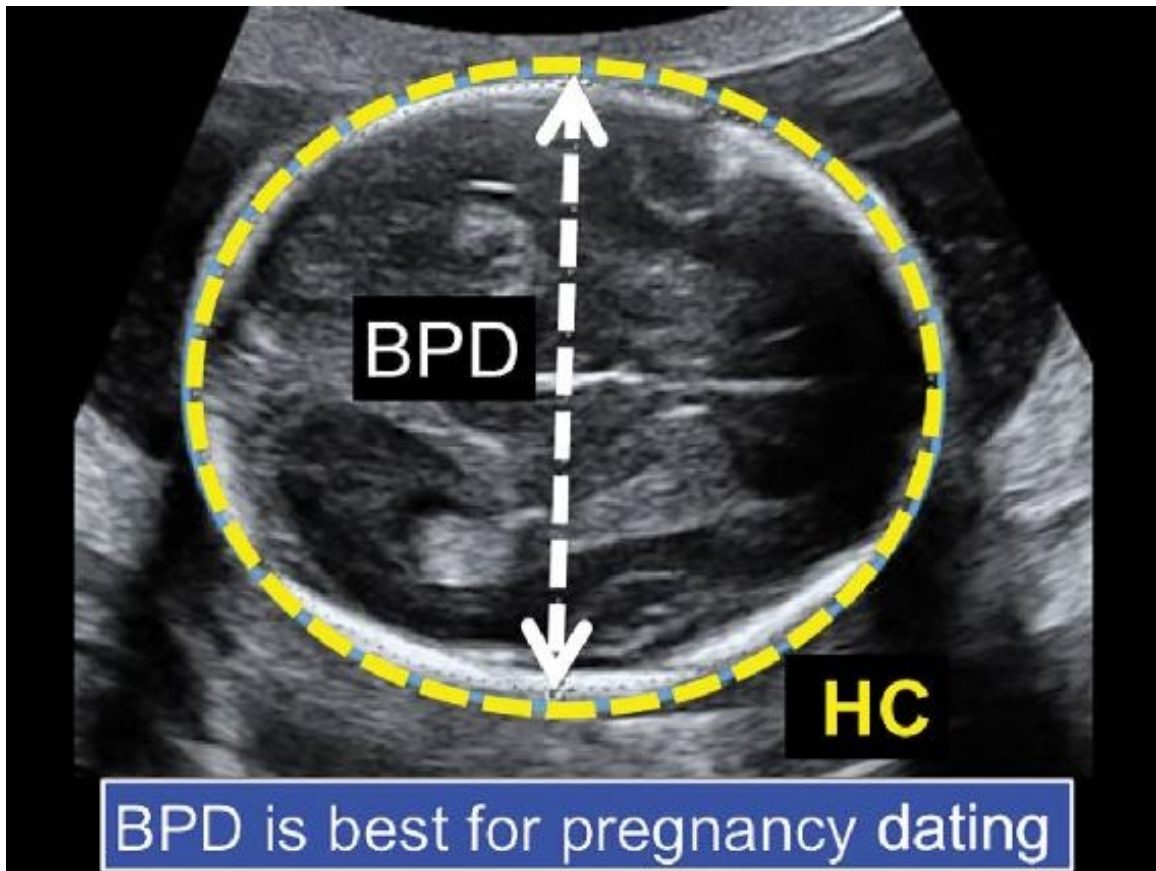

Figure I-3-2. Second- and Third-Trimester Obstetrical U/S Showing Biparietal Diameter and Head Circumference

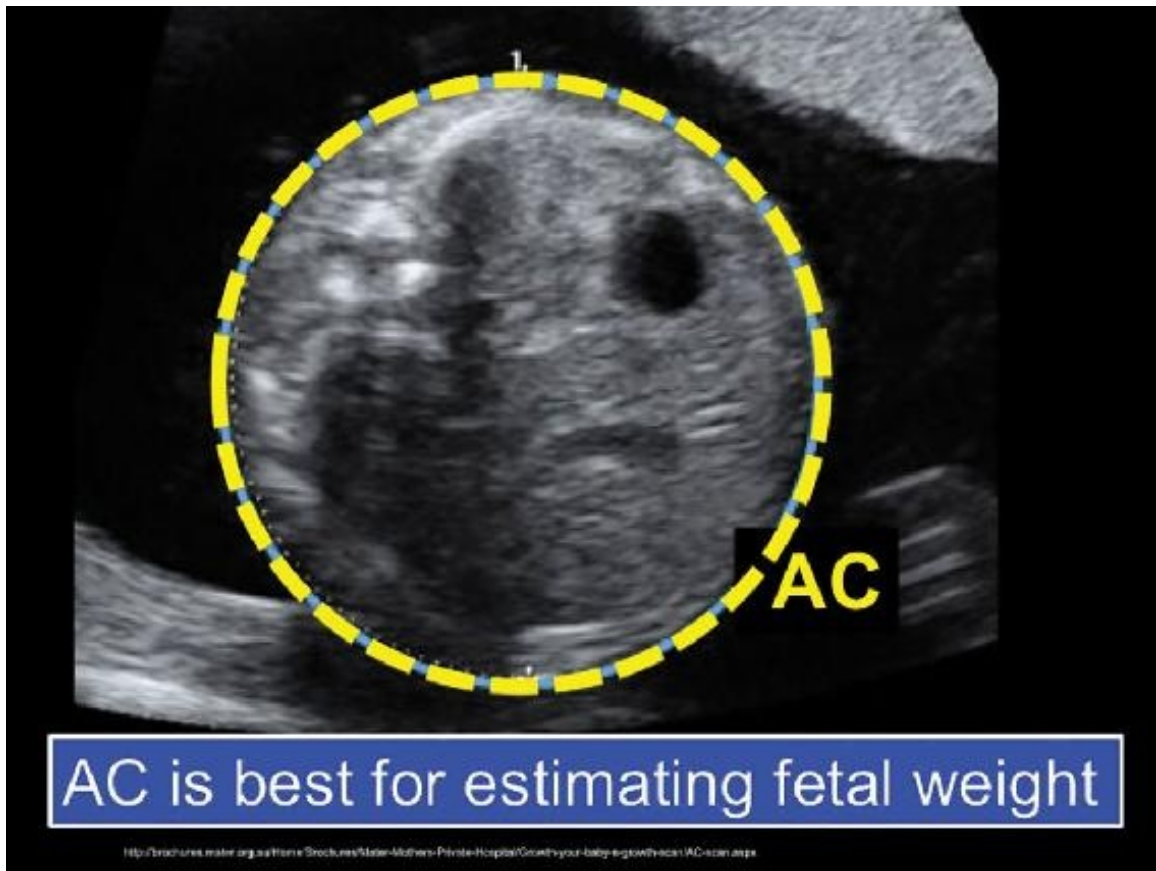

Figure I-3-3. Second- and Third-Trimester Obstetrical U/S Showing Abdominal Circumference

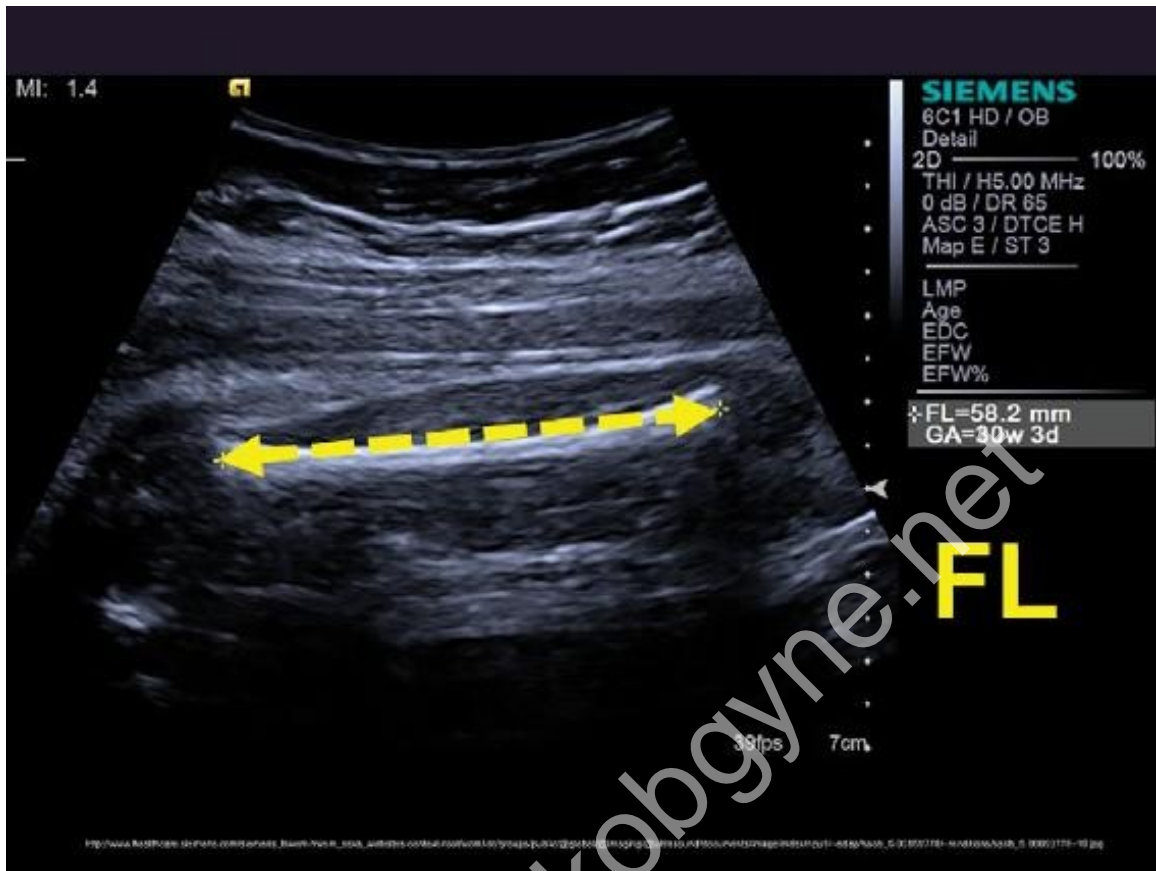

Figure I-3-4. Second- and Third-Trimester Obstetrical U/S Showing Femur Length

MODALITIES

High-Yield 

- **Transvaginal sonogram** is used in first trimester, producing high-resolution images that are not influenced by maternal BMI. Dating accuracy of early first-trimester sonogram is +/- 5–7 days.
- **Transabdominal sonogram** is used any time during the pregnancy, but image quality may be limited by maternal obesity. No adverse fetal effects have been noted during decades of research studies. Dating accuracy of early second trimester sonogram is +/- 7–10 days.
- **Doppler** ultrasound study is used to assess umbilical artery (UA) and middle cerebral artery (MCA) blood flow. This modality assesses fetal well-being in **IUGR** pregnancies, as well as fetal anemia in alloimmunized pregnancies.

INDICATIONS

There are many reasons to use obstetrical ultrasound.

- Pregnancy location & viability, gestational age dating
- Multiple gestation (zygosity, chorionicity, amnionicity)
- Amniotic fluid volume (oligohydramnios, polyhydramnios)
- Fetal growth (IUGR, macrosomia)
- Fetal anomalies, fetal well-being
- Pregnancy bleeding, fetal anemia

GENETIC SONOGRAM

High-Yield 

Genetic sonogram, ideally performed at 18–20 weeks, looks for anatomic markers of fetal aneuploidy which include:

- **Generic:** any structural abnormalities
- **Specific:** nuchal skin fold thickness (strongest predictor), short long bones, pyelectasis, echogenic intracardiac focus, hyperechoic bowel.

NOTE

Accuracy of Sonogram Dating

+/- 5 days	<9 weeks
+/- 7 days	9-14 weeks

Crown-Rump Length (CRL)

+/- 7 days	14-16 weeks
+/- 10 days	16-22 weeks
+/- 14 days	22-28 weeks
+/- 21 days	28+ weeks

BPD, HC, AC, FL

NUCHAL TRANSLUCENCY

High-Yield 

Nuchal translucency (NT) measurement is a screening test performed with sonogram between 10-14 weeks, measuring the fetal fluid collection behind the neck.

- A thickened NT increases the likelihood of aneuploidy and cardiac disease.
- It is combined with two maternal blood tests (free β -hCG & PAPP-A) in first-trimester screening to increase the sensitivity and specificity for aneuploidy screening.

INVASIVE PROCEDURES

CHORIONIC VILLUS SAMPLING

High-Yield

Chorionic villus sampling (CVS) is a diagnostic outpatient office procedure performed under ultrasound (U/S) guidance without anesthesia. Pregnancy loss rate is 0.7%.

- The catheter is placed directly into the placental tissue without entering the amniotic cavity. Chorionic villi, which are placental precursors, are aspirated from a pregnant uterus between 10 and 12 weeks' gestation.
- The tissue is sent to the laboratory for karyotyping. The chromosomes of the villi are almost always identical to those of the embryo.
- The procedure can be performed either **transcervically** or **transabdominally**. Since the fetus and chorionic villi are both derived from a common origin (the zygote), their karyotype is identical more than 99% of the time.

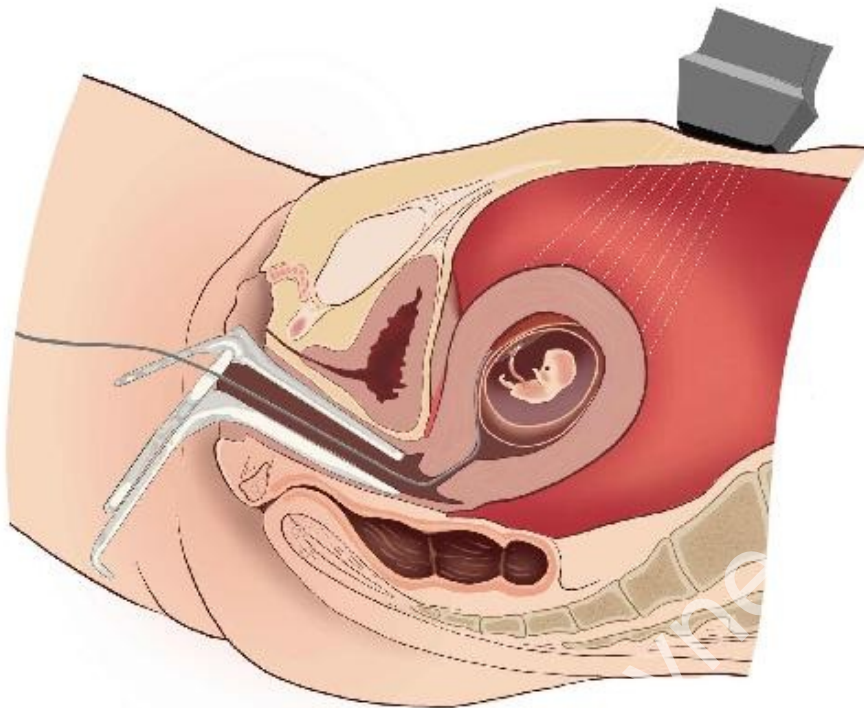

Figure I-3-5. Chorionic Villus Sampling

AMNIOCENTESIS

High-Yield

Amniocentesis is a diagnostic, outpatient office procedure performed **after 15 weeks** under U/S guidance without anesthesia. Pregnancy loss rate is 0.5%

- A needle is placed into a pocket of amniotic fluid under direct U/S guidance, aspirating amniotic fluid containing desquamated living fetal cells (**amniocytes**).
- Fetal karyotyping is performed on amniocytes. NTD (neural tube defect) screening is performed on amniotic fluid with biochemical analysis (**AFP and acetylcholinesterase**).

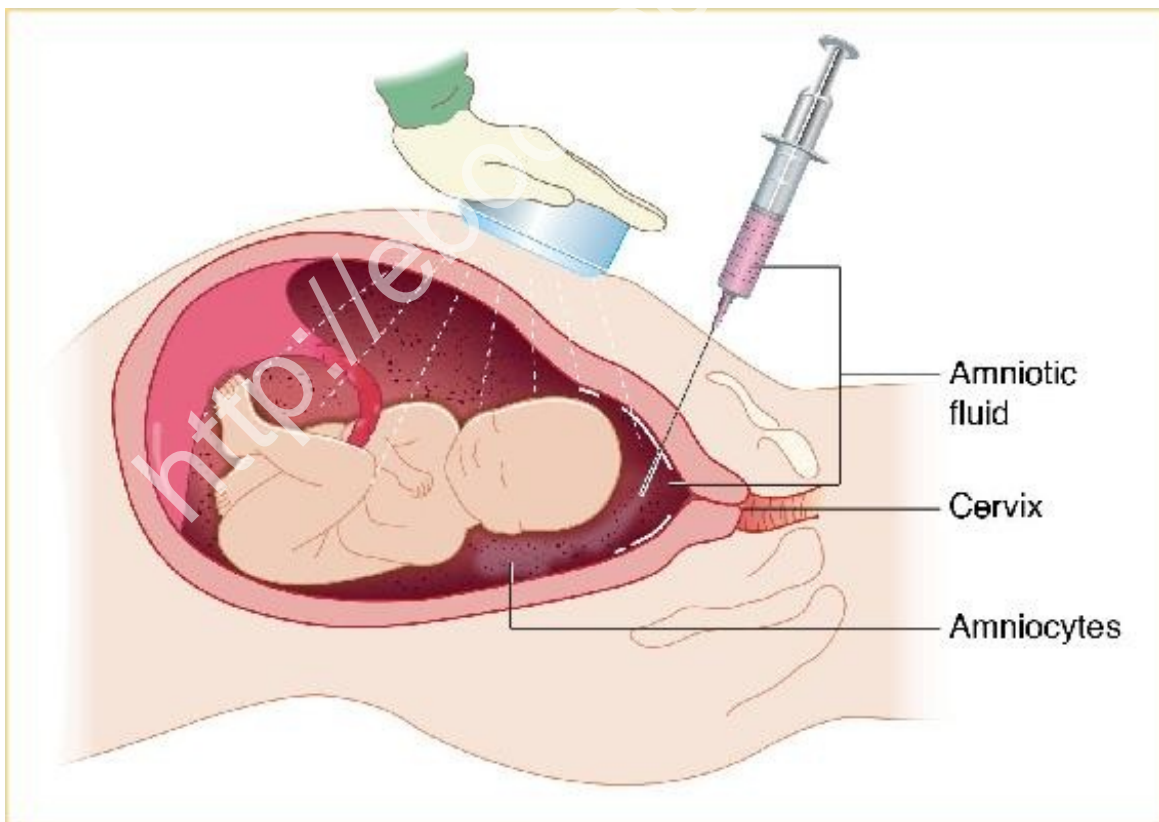

Figure I-3-6. Amniocentesis

PERCUTANEOUS UMBILICAL BLOOD SAMPLE (PUBS)

High-Yield

This transabdominal procedure, performed under U/S guidance, aspirates fetal blood from the umbilical vein after 20 weeks' gestation. It can be **diagnostic** (e.g., blood gases, karyotype, IgG and IgM antibodies) or **therapeutic** (e.g., intrauterine transfusion with fetal anemia). Pregnancy loss rate is **1–2%**.

FETOSCOPY

High-Yield 

A fetoscopy is a **transabdominal** procedure performed with a fiberoptic scope in the operating room **after 20 weeks** under regional or general anesthesia.

Indications for fetoscopy include **intrauterine surgery** or **fetal skin biopsy**.

Laser is used for coagulating placental vessels in twin–twin transfusion syndrome (TTTS). Skin biopsy may be performed for suspected fetal ichthyosis. **Risks** are bleeding, infection, membrane rupture, fetal loss. Pregnancy loss rate is **2–5%**.

PRENATAL DIAGNOSTIC TESTING

CVS	10–12 wks	0.7% pregnancy loss rate
		Placental precursor
Nuchal Translucency	10–14 wks	0% pregnancy loss rate
		Nuchal T, PAPP-A, free β -hCG
Amniocentesis	≥ 15 wks	0.5% pregnancy loss rate
		Amniocytes; amniotic fluid AFP
Expanded X-AFP	15–20 wks	0% pregnancy loss rate
		MS-AFP, β -hCG, estriol, inhibin
Sonogram	18–20 wks	0% pregnancy loss rate
		Non-invasive anatomy scan
Fetoscopy	18–20 wks	3-5% pregnancy loss rate
		Laser in TTTS, fetal biopsy
PUBS	≥ 20 wks	1-2% pregnancy loss rate
		Umbilical vein blood

Table I-3-1. Prenatal Diagnostic Testing

GENERAL MANAGEMENT OF THE NORMAL PREGNANCY

LEARNING OBJECTIVES

- Describe how to diagnose pregnancy, establish gestational age, and identify risk factors
 - List normal pregnancy events and complaints
 - Differentiate between safe and unsafe immunizations in pregnancy
-

DIAGNOSING PREGNANCY

Presumptive signs of pregnancy include amenorrhea, breast tenderness, nausea and vomiting, increased skin pigmentation, and skin striae.

Probable signs of pregnancy include **enlargement of the uterus**, maternal sensation of uterine contractions or fetal movement, Hegar's sign (softening of the junction between the corpus and cervix), and positive urine or **serum β -human chorionic gonadotropin (β -hCG)** testing.

Positive signs of pregnancy include hearing **fetal heart tones**, **sonographic visualization of a fetus**, perception of fetal movements by an external examiner, and x-ray showing a fetal skeleton.

Presumptive	Unrelated to uterus or fetus	Amenorrhea
Probable	Related to uterus or mother's feelings	Increased uterine size β -hCG
Definitive	Related to the fetus	Sonogram of fetus Heard FHT

Table I-4-1. Signs of Pregnancy

ESTABLISHING GESTATIONAL AGE

Establishing gestational age is one of the most important purposes of the first prenatal visit. The **earlier the gestational age, the more accurate the dating.**

- **Conception dating:** Normal pregnancy duration postconception is 266 days or 38 weeks. However, most women cannot accurately identify conception date.
- **Menstrual dating:** Because the last menstrual period (LMP) is more easily identified than conception, pregnancy duration in most cases is determined to be 280 days or 40 weeks from the LMP. We assume a 28-day menstrual cycle in which ovulation occurs on day 14 after the beginning of the LMP. Yet only 10% of women have a 28-day cycle. A normal cycle length can vary from 21–35 days.
- **Ultrasound dating:** The accuracy of ultrasound dating is gestational-age-dependent. Earlier sonograms are more accurate than later ones.

If the difference between menstrual dates and ultrasound dates is **within the normal range** of variation, use the **menstrual dates**.

If the difference between menstrual dates and ultrasound dates is **outside the normal range** of variation, use the **ultrasound dates**.

- **Naegle's rule:** Assuming 28-day cycles, a due date can be estimated as the LMP minus 3 months + 7 days.

Duration of pregnancy using:	Conceptional dating	266 days or 38 weeks
------------------------------	---------------------	----------------------

Duration of pregnancy using:	Menstrual dating	280 days or 40 weeks
Assumed cycle length		28 days
Calculate due date	Naegele's rule	Last menstrual period – 3 months + 7 days

Table I-4-2. Pregnancy Dating

- **Basal body temperature:** The rise in basal body temperature (BBT) is assumed to be caused by the thermogenic effect of progesterone produced by the corpus luteum that formed after ovulation. The accuracy of BBT is ± 1 week.
- **Menstrual history:** Menstrual dating assumes ovulation occurred on day 14 after the first day of the LMP. However, normal menstrual cycles can vary from 21 to 35 days, making ovulation possible on day 7 to day 21. Because most women's cycles are more or less than 28 days, adjustment of the due date may be necessary. Accuracy of menstrual dating is variable depending on the patient's memory and record keeping. The accuracy of menstrual history is ± 1 week.

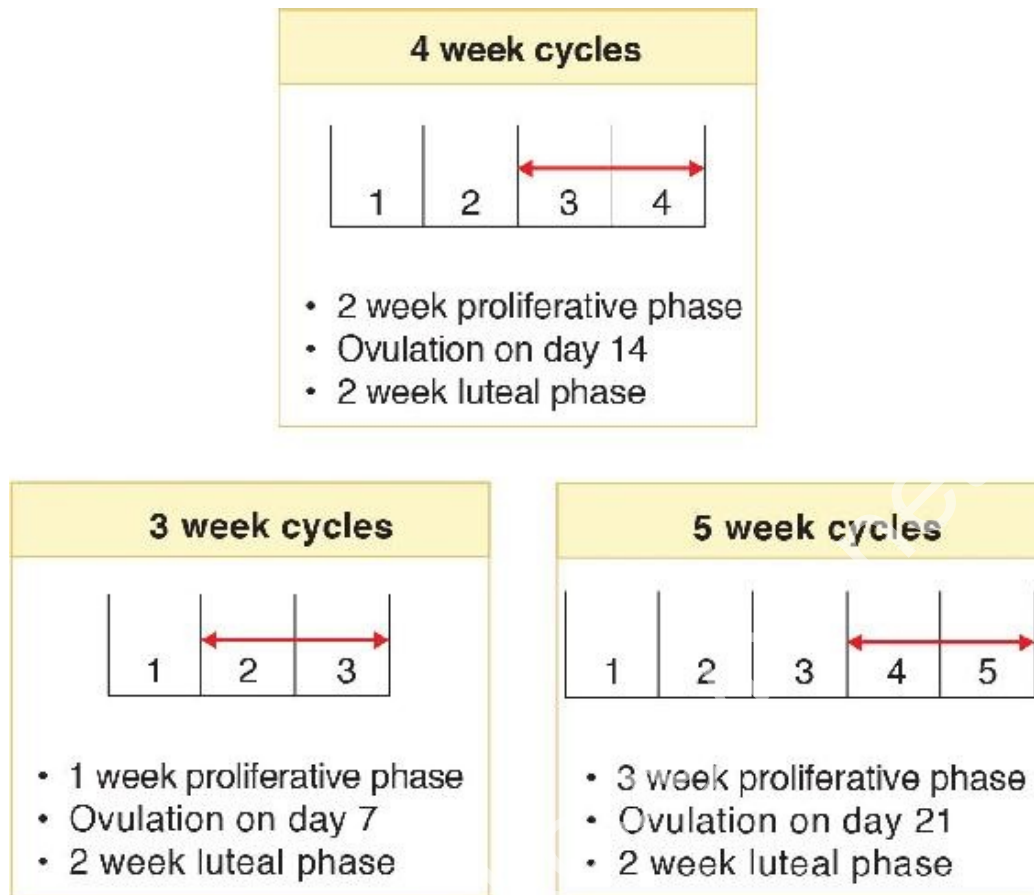

Figure I-4-1. Variations in Menstrual Cycle

OB TRIAD

Precise Day of Ovulation

- **21-day cycle:** day 7
- **28-day cycle:** day 14
- **35-day cycle:** day 21

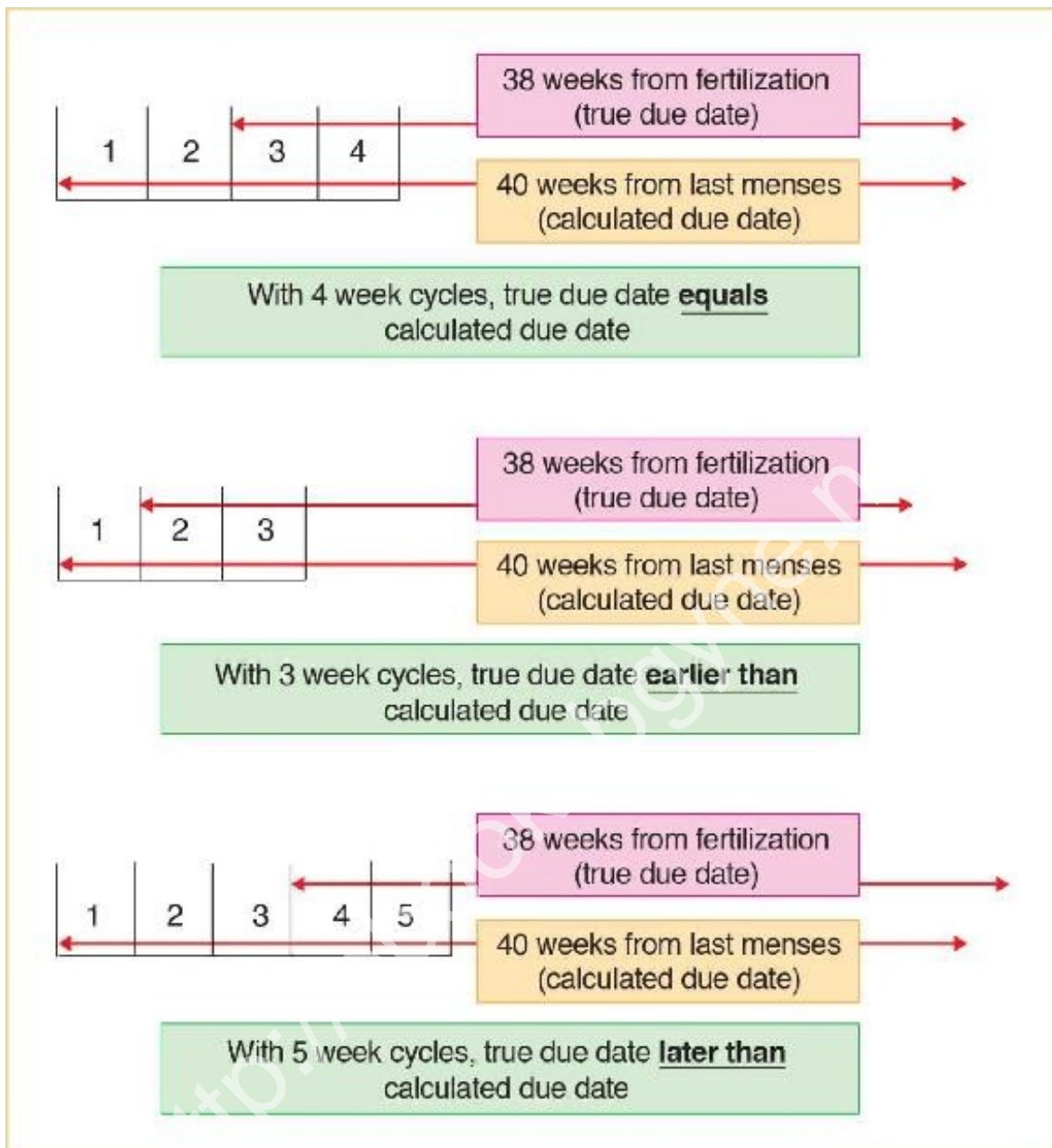

Figure I-4-2. Effect of Cycle Length on Calculated Due Date

IDENTIFYING PRENATAL RISK FACTORS

Obstetrical history: number of pregnancies, pregnancy duration, complications, mode of delivery, perinatal outcome

Medical and surgical history: diabetes mellitus, hypertension, cardiac, thyroid, seizure disorder, anemia

Social history: educational level, marital status, social support, abusive relationships

Family history: inherited diseases, intellectual disability birth defects, perinatal deaths

Sexual history: age of first intercourse, current partners, lifetime sexual partners, previous sexual abuse

Lifestyle: alcohol, tobacco, recreational drugs, poor nutrition, eating disorders

Teratogenic exposure: x-radiation, toxins, chemicals, prescription medications

NORMAL PREGNANCY EVENTS

FIRST TRIMESTER

Assuming a 40-menstrual-week pregnancy, the first trimester is assumed to extend from conception through to 13 weeks.

- Normal symptoms seen in the majority of pregnancies include nausea, vomiting, fatigue, breast tenderness, and frequent urination.
- **Spotting and bleeding** occur in 20% of pregnancies, 50% of which will continue successfully.
- Average weight gain is 5–8 pounds.
- Complications include spontaneous abortion.

SECOND TRIMESTER

Assuming a 40-menstrual-week pregnancy, the second trimester is assumed to extend from 13–26 weeks.

- Normal symptoms are an improved feeling of general well-being.
- Round ligament pain is common.
- **Braxton-Hicks** contractions are painless, low-intensity, long-duration contractions that can be palpated as early as 14 weeks.
- **Quickening** (maternal awareness of fetal movement) is detected at 18–20 weeks by primigravidas and 16–20 weeks by multigravidas.
- Average weight gain is 1 pound per week after 20 weeks.
- Complications include incompetent cervix (painless cervical dilation leading to delivery of a nonviable fetus), premature membrane rupture, and premature labor.

THIRD TRIMESTER

Assuming a 40-menstrual-week pregnancy, the third trimester is assumed to extend from 26–40 weeks.

- Normal symptoms include decreased libido, lower back and leg pain, urinary frequency, and Braxton-Hicks contractions.
- **Lightening** describes descent of the fetal head into the pelvis resulting in easier maternal breathing, pelvic pressure.
- **Bloody show** describes vaginal passage of bloody endocervical mucus, the result of cervical dilation before labor.
- Average weight gain is 1 pound per week after 20 weeks.
- Complications include premature membrane rupture, premature labor, preeclampsia, urinary tract infection, anemia, and gestational diabetes.

NORMAL PREGNANCY COMPLAINTS

- **Backache** is very common, especially in the latter part of pregnancy because of the change in center of gravity with the enlarging uterus. Muscles and ligaments are now used that otherwise would not be. **Management** is encouragement of correct posture.
- **Bleeding gums** are caused by the increase of blood flow to the gums with pregnancy. If it is associated with clinical swelling, it is known as epulis. **Management** is conservative.
- **Breast enlargement:** Each breast increases in size by 400 grams and may result in an increase of 1–2 cup sizes. **Management** is a support bra.
- **Carpal tunnel:** As many as 50% of pregnant women will experience numbness, tingling, burning, or pain in at least 2 of the 3 digits supplied by the median nerve. **Management** is fitting with a wrist splint (most cases will spontaneously resolve after delivery).
- **Complexion changes:** Some women develop brownish or yellowish patches called chloasma, or the “mask of pregnancy,” on their faces. Others may develop a linea nigra on the lower abdominal midline, as well as hyperpigmentation of the nipples and external genitalia. **Management** is conservative.
- **Dizziness:** BP normally decreases in pregnancy, which may lead to postural hypotension. **Management** is avoiding rapid postural changes, such as standing up quickly.
- **Fatigue** is very common in pregnancy, probably because of rapid hormonal changes. **Management** is adequate rest and avoiding excessive activity.

- **Fluid retention:** Increased circulating steroid levels and decreased serum albumin results in edema in over half of pregnant women. Edema is not a criterion for preeclampsia. **Management** is elevating legs and using support hose.
- **Hair and nails:** Hair shedding decreases in pregnancy. **Telogen effluvium** is the excessive shedding of hair occurring 1–5 months after pregnancy. Telogen effluvium occurs in 40–50% of women. Nails may become more brittle. **Management** is conservative.
- **Headaches:** Muscle contraction and migraine headaches are more common in pregnancy, probably because of increased estrogen levels. **Management** is physical therapy (e.g., ice packs, massage) with medication only as a last resort.
- **Leg cramps:** Lower extremity muscle cramps are frequent in pregnancy. **Management** is hydration, stretching exercises, and calcium supplementation.
- **Morning sickness:** Nausea and vomiting are common in early pregnancy and are probably mediated by elevated hCG levels. **Management** is eating small meals (with emphasis on crackers and carbohydrates).
- **Nosebleeds:** Vasodilation and increased vascular supply results in more frequent nosebleeds. **Management** is saline drops and the avoidance of nasal sprays.
- **Stretch marks:** Genetic predisposition and pregnancy can result in striae gravidarum. Women with stretch marks have increased risk of delivery lacerations. **Management** is conservative.
- **Stress incontinence:** Pressure on the bladder with an enlarging uterus frequently results in an involuntary loss of urine. **Management** is strengthening the pelvic diaphragm with Kegel exercises.
- **Varicose veins:** Increased blood volume, the relaxing effect of progesterone on smooth muscle, and an increased lower-extremity venous pressure often result in lower-extremity varicosities. **Management** is discouraging

prolonged standing and sitting.

Complaint	Possible Diagnosis
Vaginal bleeding	Early (spontaneous abortion) Later (abruption, previa)
Vaginal fluid leakage	Rupture of membrane (ROM) Urinary incontinence
Epigastric pain	Severe preeclampsia
Uterine cramping	Preterm labor Preterm contractions
↓ Fetal movement	Fetal compromise
Persistent vomiting	Hyperemesis (early) Hepatitis Pyelonephritis
Headache, visual changes	Severe preeclampsia
Pain with urination	Cystitis Pyelonephritis
Chills and fever	Pyelonephritis Chorioamnionitis

Table I-4-3. Pregnancy Danger Signs

IMMUNIZATIONS

SAFE IMMUNIZATIONS

High-Yield 

Safe immunizations include antigens from killed or inactivated organisms:

- Influenza (all pregnant women in flu season)
- Tetanus, diphtheria, pertussis (**Tdap**) (**all pregnant women** irrespective of their prior history); to maximize the maternal antibody response and passive antibody transfer to the infant, optimal timing is between 27–36 weeks gestation. For women not previously vaccinated, if Tdap is not administered during pregnancy it should be administered immediately postpartum.
- Hepatitis B (pre- and postexposure)
- Hepatitis A (pre- and postexposure)
- Pneumococcus (only high-risk women)
- Meningococcus (in unusual outbreaks)
- Typhoid (not routinely recommended)

UNSAFE IMMUNIZATIONS

High-Yield 

Unsafe immunizations include antigens from live attenuated organisms:

- MMR (measles, mumps, rubella)
- Polio
- Yellow fever
- Varicella

PERNATAL LABORATORY TESTING

LEARNING OBJECTIVES

- Clarify the difference between laboratory tests in the first, second, and third trimesters
 - Explain the importance and function of each laboratory test
-

FIRST TRIMESTER LABORATORY TESTS

A 21-year-old primigravida G1 PO presents for her first prenatal visit at 11 weeks' gestation, which is confirmed by obstetric sonogram. She has no risk factors. What laboratory tests should be ordered on her?

COMPLETE BLOOD COUNT (CBC)

High-Yield

- **Hemoglobin and hematocrit** (normal pregnancy hemoglobin 10–12 g/dL): Although nonpregnancy female hemoglobin reference range is 12–14 g/dL, normal values in pregnancy will reflect the dilutional effect of greater plasma volume increase than red blood cell (RBC) mass.
- **Mean corpuscular volume (MCV)**: Because hemoglobin and hematocrit reflect pregnancy dilution, MCV may be the most reliable predictor of true anemia. A low hemoglobin and low MCV ($<80 \mu\text{m}^3$) most commonly suggests iron deficiency, but may also be caused by thalassemia. A low hemoglobin and high MCV (>100) suggests folate deficiency or, rarely, vitamin B12 deficiency.
- **Platelet count**: A low platelet count ($<150,000/\text{mm}^3$) is most likely indicative of gestational (pregnancy-induced) thrombocytopenia. Preeclampsia with severe features and idiopathic thrombocytopenic purpura (ITP) are uncommon causes of low platelets. Disseminated intravascular coagulation is rare.
- **Leukocyte count** (normal pregnancy white blood cell count in pregnancy is up to $16,000/\text{mm}^3$): Leukopenia suggests immune suppression or leukemia.

RUBELLA IGG ANTIBODY

High-Yield 

- **Immunity:** The presence of rubella antibodies rules out a primary infection during the pregnancy. Antibodies derived from a natural, wild infection lead to lifelong immunity. Antibodies from a live-attenuated virus are not as durable.
- **Susceptibility:** An absence of antibodies leaves the woman at risk for a primary rubella infection in pregnancy that can have devastating fetal effects, particularly in the first trimester. Rubella immunization is contraindicated in pregnancy because it is made from a live virus but is recommended after delivery.

HEPATITIS B VIRUS (HBV)

High-Yield 

- HBV **surface antibodies** are expected from a successful vaccination.
- The presence of HBV **surface antigen** represents either a previous or current infection. HBV surface antigen indicates **high risk for vertical transmission** of HBV from the mother to the fetus or neonate. This is the only specific hepatitis test obtained routinely on the prenatal laboratory panel.
- The presence of HBV **E antigen** signifies a highly infectious state.

TYPE, RH, AND ANTIBODY SCREENING

High-Yield 

- The patient's blood type and Rh is determined with the **direct Coombs test**. If the patient is Rh-negative, she is at risk for anti-D isoimmunization.
- The presence of atypical RBC antibodies is determined with the **indirect Coombs test** (or atypical antibody test [AAT]). Isoimmunization is identified if atypical antibodies are present. Follow-up testing is necessary to identify whether the fetus is at risk.

STD SCREENING

High-Yield

- **Cervical cultures:** Screening cultures for **chlamydia** and **gonorrhea** will identify whether the fetus is at risk from delivery through an infected birth canal.
- **Syphilis:** Nonspecific screening tests (**venereal disease research laboratory** [VDRL] or **rapid plasma reagin** [RPR]) are performed on all pregnant women. Positive screening tests must be followed up with treponema-specific tests (microhemagglutination assay for antibodies to *T. pallidum* [**MHA-TP**] or **fluorescent treponema antibody absorption** [FTA]). **Treatment** of syphilis in pregnancy requires penicillin to ensure adequate fetal treatment.
- **Hepatitis B:** Maternal hepatitis B surface antigen (HBsAg) screening assesses if the mother could have active hepatitis, as well as if she could transmit HBV to her newborn at the time of delivery.

Chlamydia/Gonorrhea (GC)	Screening	DNA probes
Hepatitis B virus	Screening	Hepatitis B surface antigen (HBsAg)
Syphilis	Screening	VDRL/rapid plasma reagin (RPR)
	Definitive	Microhemagglutination assay/fluorescent treponema antibody absorption (MHA/FTA)
HIV	Screening	Enzyme-linked, immunosorbent assay (ELISA)
	Definitive	Western Blot

Table I-5-1. Initial Prenatal Labs for STDs

URINE SCREENING

High-Yield

- **Urinalysis:** Assessment of proteinuria, ketones, glucose, leukocytes, and bacteria is important to screen for **underlying renal disease**, diabetes, and infection.
- **Culture:** Screening for **asymptomatic bacteriuria** (ASB) is essential (~8% of pregnant women have ASB). Left untreated, 30% of ASB progresses to pyelonephritis, which is associated with septic shock, pulmonary edema, and adult respiratory distress syndrome.

TUBERCULOSIS (TB) SCREENING

High-Yield

Antituberculosis drugs are not contraindicated in pregnancy.

- **PPD or tine test:** This screening skin test determines **previous exposure to TB**. TB screening is not done routinely and performed only on high-risk populations. A negative test means no further follow-up is necessary. A positive test is induration, not erythema.
- **Chest x-ray:** If the screening skin test is positive, a chest x-ray is performed to rule out active disease. If the chest x-ray is **negative**, isoniazid (INH) (and vitamin B6) is given for 9 months. If the chest x-ray is **positive**, induced sputum is cultured and triple medications begun until cultures define the organisms involved.

HIV SCREENING

High-Yield

HIV screening is recommended for all pregnant women as part of the initial lab testing. The CDC recommends **Informed Refusal** (or “**Opt Out**,” where a patient is tested unless she refuses), rather than **Informed Consent** (or “**Opt In**,” where a patient must specifically consent). Retesting should take place in the third trimester in areas of high HIV prevalence or an at-risk patient. Rapid HIV testing in labor is recommended if the patient’s HIV status is not known.

- The **ELISA** test (**screening test**) assesses presence of detectable HIV antibodies. A three-month lag exists between HIV infection and a positive ELISA test. All babies born to HIV-positive women will be HIV-antibody positive from passive maternal antibodies.
- The **Western blot** test (**definitive test**) identifies the presence of HIV core and envelope antigens. Triple antiviral therapy is recommended for all HIV-positive women starting at 14 weeks and continuing through delivery. With cesarean delivery and triple antiviral therapy, transmission rates are as low as 1%.

SECOND TRIMESTER LABORATORY TESTS

A 23-year-old woman (G3 P1 Ab1) is seen at 16 weeks' gestation. Her previous pregnancy resulted in an anencephalic fetus that did not survive. She took 4 mg of folate preconception before this pregnancy but wants to know whether this fetus is affected.

MATERNAL SERUM A-FETOPROTEIN (MS-AFP)

High-Yield

- **Alpha-fetoprotein (AFP)** is the **major serum glycoprotein** of the embryo. The concentration peaks at 12 weeks in the fetus and amniotic fluid (AF), then rises until 30 weeks in the maternal serum. Fetal structural defects (open neural tube defect [NTD] and ventral wall defects) result in increased spillage into the amniotic fluid and maternal serum. Other causes include twin pregnancy, placental bleeding, fetal renal disease, and sacrococcygeal teratoma.

Major Serum Glycoprotein of the Embryo		
Normal AFP changes	Fetal serum	Peaks at 12 weeks
	Amniotic fluid	Peaks at 12 weeks
	Maternal serum	Peaks at 30 weeks

- **MS-AFP** is reported in multiples of the median (MoM) and is always performed as part of multiple marker screenings. Maternal serum testing is performed within a gestational window of **15–20 weeks**. Because reference ranges are specific to gestational age, accurate pregnancy dating is imperative.

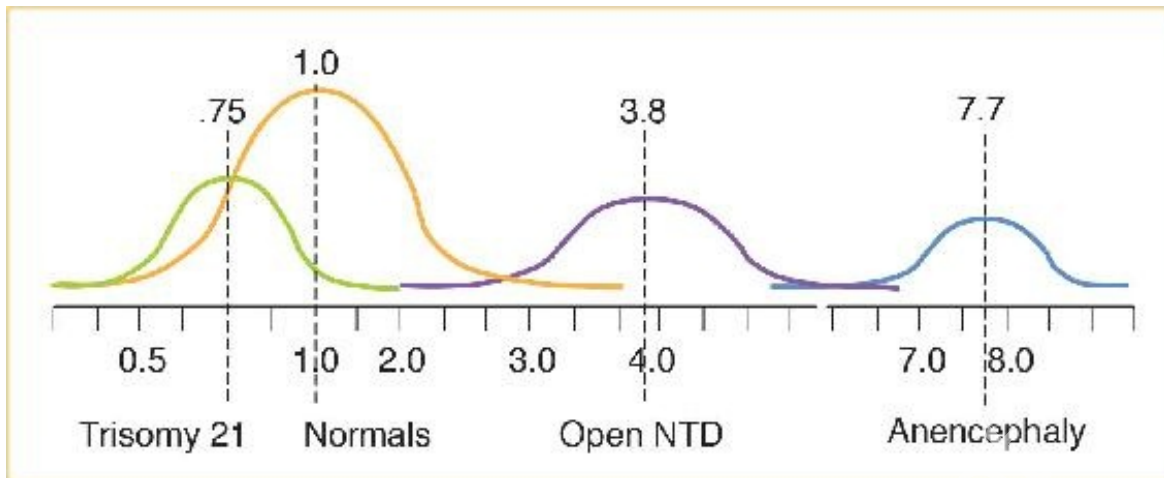

Figure I-5-1. Midpoints of MSAFP

Elevated MS-AFP: A positive high value is >2.5 MoM. The next step in management is to obtain an obstetric ultrasound to confirm gestational dating. The most common cause of an elevated MS-AFP is **dating error**.

- If the true gestational age is more advanced than the assumed gestational age, it would explain the positive high value. In cases of dating error, repeat the MS-AFP if the pregnancy is still within the 15- to 20-week window. A normal MS-AFP will be reassuring.
- If the dates are correct and no explanation is seen on sonogram, perform amniocentesis for AF-AFP determination and acetylcholinesterase activity. Elevated levels of **AF acetylcholinesterase** activity are specific to open NTD.
- With unexplained elevated MS-AFP but normal AF-AFP, the pregnancy is statistically at risk for intrauterine growth restriction (IUGR), stillbirth, and preeclampsia.

Low MS-AFP: A positive low value is <0.85 MoM. The sensitivity of MS-AFP alone for trisomy 21 is only 20%. The next step in management is to obtain an obstetric ultrasound to confirm gestational dating. The most common cause of a low MS-AFP is **dating error**.

- If the true gestational age is less than the assumed gestational age, it would explain the positive low value. In cases of dating error, repeat the MS-AFP if the pregnancy is still within the window. A normal MS-AFP will be reassuring.
- If the dates are correct and no explanation is seen on sonogram, perform amniocentesis for **karyotype**.



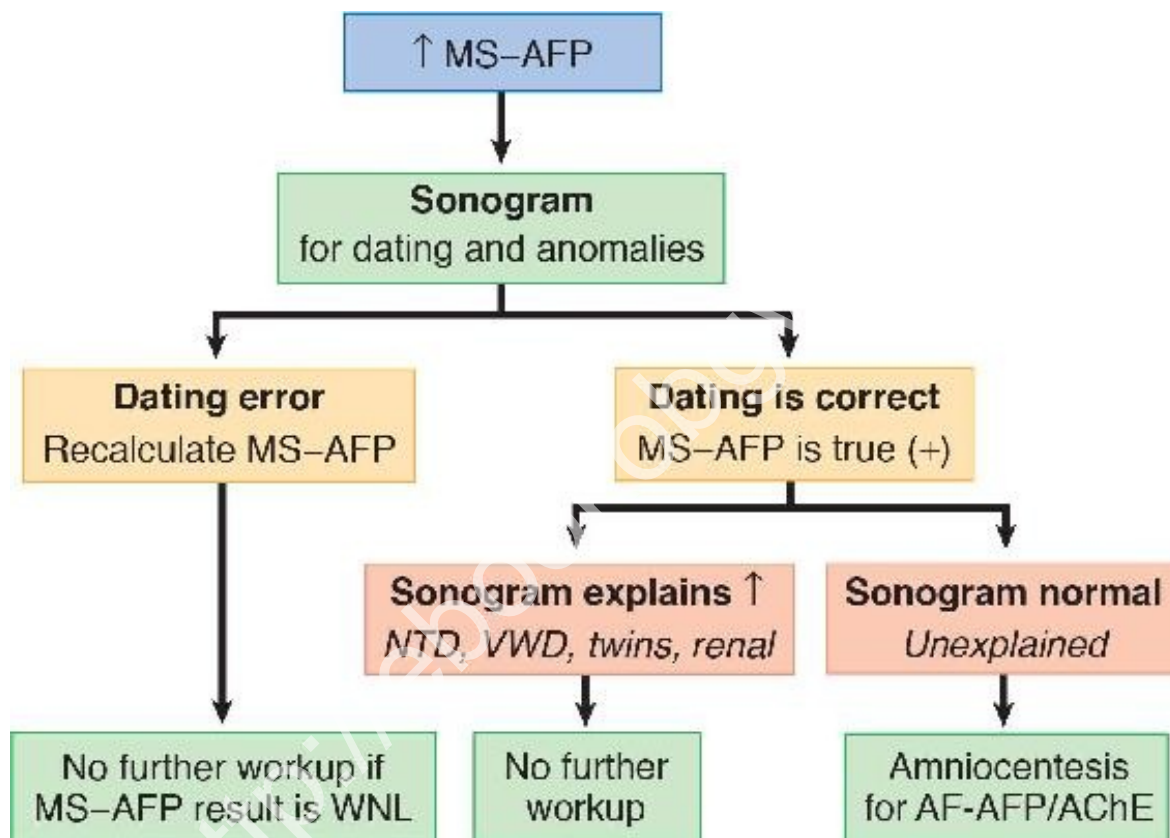

Used with permission: Elmar Sakala, MD

Figure I-5-2. Follow-up of High MS-AFP

QUADRUPLE MARKER SCREEN

High-Yield

- **Trisomy screening:** The sensitivity for trisomy 21 detection can be increased to 80% by performing maternal serum screen for not only **MS-AFP**, but also **hCG**, **estriol**, and **inhibin-A**. The window for testing is also **15–20 weeks**. Because reference values are gestational age specific, accurate dating is important.
- **Trisomy 21:** With Down syndrome, levels for MS-AFP and estriol are decreased, but **hCG and inhibin-A are increased**. Perform an amniocentesis for **karyotype**.
- **Trisomy 18:** With Edward syndrome, levels for **all four markers** (MS-AFP, estriol, inhibin-A, and hCG) **are decreased**. Perform an amniocentesis for **karyotype**.

THIRD-TRIMESTER LABORATORY TESTS

A 33-year-old woman (G4 P3) is at 25 weeks' gestation. Her height is 63 inches (160 cm) and weight 250 pounds (113 kg) for a BMI of 44.3. She has gained 30 pounds thus far this pregnancy. With her last pregnancy she gained 60 pounds, was diagnosed with gestational diabetes, and delivered a 4,300-g female neonate by cesarean section. She wants to know whether she has diabetes with this pregnancy.

DIABETIC TESTING

- **1-h 50-g oral glucose tolerance test (OGTT): screening** test administered to all pregnant women between 24–28 weeks' gestation (no fasting state is needed). A 50-g glucose load is given, and serum glucose is measured 1 h later. A **normal value** is <140 mg/dL. An abnormal value is ≥ 140 mg/dL (15% of pregnant women). **Management** is a 3-h 100-g OGTT.
- **3-h 100-g OGTT: definitive** test for glucose intolerance in pregnancy (15% of women with an abnormal screening test will be found to have gestational diabetes mellitus). After an overnight fast, a fasting blood sugar (FBS) is drawn. An FBS value >125 mg/dL indicates overt diabetes mellitus, and no further testing is performed. An FBS value <126 mg/dL requires administration of a 100-g glucose load, followed by glucose levels at 1, 2, and 3 h.

Normal values are FBS <95 mg/dL, 1 h <180 mg/dL, 2 h <155 mg/dL, and 3 h <140 mg/dL.

Gestational diabetes is diagnosed if ≥ 2 values are abnormal.

Impaired glucose intolerance is diagnosed if only 1 value is abnormal.

NOTE

For more information on diabetic testing and anemia, see Obstetric Complications.

COMPLETE BLOOD COUNT

- **Anemia:** A complete blood count (CBC) should be performed between 24–28 weeks' gestation in all women. With the increasing diversion of iron to the fetus in the second and third trimester, iron deficiency, which was not present early in pregnancy, may develop (particularly in those not taking iron supplementation).

Hemoglobin <10 g/dL is considered anemia.

The most common cause is **iron deficiency**, which occurs only after bone marrow iron stores are completely depleted.

- **Platelet count:** Reassessment of pregnancy-induced thrombocytopenia can be also be done with the CBC.

ATYPICAL ANTIBODY SCREEN

- Before giving prophylactic RhoGAM to an Rh-negative woman, an indirect Coombs test is performed at 28 weeks. This is obtained to ensure she has not become isoimmunized since her previous negative AAT earlier in pregnancy.
- Two-tenths of a percent of Rh-negative women will become isoimmunized from spontaneous feto-maternal bleeding before 28 weeks.
- If it is discovered that the patient already has anti-D antibodies, administration of RhoGAM is futile.

LATE PREGNANCY BLEEDING

LEARNING OBJECTIVES

- Differentiate between placental disorders and late pregnancy bleeding, including abruptio placentae, placenta previa, vasa previa, placenta accreta, placenta increta, and placenta percreta
 - Describe the risk factors for and prognosis of uterine rupture
-

LATE PREGNANCY BLEEDING

Late pregnancy bleeding is vaginal bleeding that occurs after 20 weeks' gestation. Prevalence is <5%, but when it does occur, prematurity and perinatal mortality quadruple.

- **Cervical** causes include erosion, polyps, and, rarely, carcinoma.
- **Vaginal** causes include varicosities and lacerations.
- **Placental** causes include abruption placentae, placenta previa, and vasa previa.

Initial Evaluation. What are patient's vital signs? Are fetal heart tones present? What is fetal status? What is the nature and duration of the bleeding? Is there pain or contractions? What is the location of placental implantation?

Initial Investigation. Complete blood count, disseminated intravascular coagulation (DIC) workup (platelets, prothrombin time, partial thromboplastin time, fibrinogen, **D-dimer**), type and cross-match, and sonogram for placental location. **Never perform a digital or speculum examination until ultrasound study rules out placenta previa.**

Initial Management. Start an IV line with a large-bore needle; if maternal vital signs are unstable, run isotonic fluids without dextrose wide open and place a urinary catheter to monitor urine output. If fetal jeopardy is present or gestational age is ± 36 weeks, the goal is delivery.

COMMON CAUSES

High-Yield 

Abruptio Placentae

A 32-year-old multigravida at 31 weeks' gestation is admitted to the birthing unit after a motor-vehicle accident. She complains of sudden onset of moderate vaginal bleeding for the past hour. She has intense, constant uterine pain and frequent contractions. Fetal heart tones are regular at 145 beats/min. On inspection her perineum is grossly bloody.

OB TRIAD

Abruptio Placentae

- Late trimester **painful** bleeding
- Normal placental implantation
- Disseminated intravascular coagulopathy (DIC)

In abruptio placentae, a normally implanted placenta (not in the lower uterine segment) separates from the uterine wall before delivery of the fetus. Separation can be partial or complete.

- Most commonly, bleeding is **overt and external**. In this situation blood dissects between placental membranes exiting out the vagina.
- Less commonly, if bleeding remains **concealed or internal**, the retroplacental hematoma remains within the uterus, resulting in an increase in fundal height over time.

Diagnosis is based on the presence of painful late-trimester vaginal bleeding with a normal fundal or lateral uterine wall **placental implantation** not over the lower uterine segment.

Clinical Presentation. **Abruptio placentae** is the most common cause of late-trimester bleeding (1% of pregnancies at term). It is the most common cause of painful late-trimester bleeding. Classification is made as follows:

- With **mild abruptio**, vaginal bleeding is minimal with no fetal monitor abnormality. Localized uterine pain and tenderness is noted, with incomplete relaxation between contractions.

- With **moderate abruption**, symptoms of uterine pain and moderate vaginal bleeding can be gradual or abrupt in onset. From 25–50% of placental surface is separated. Fetal monitoring may show tachycardia, decreased variability, or mild late decelerations.
- With **severe abruption**, symptoms are usually abrupt with a continuous knife-like uterine pain. More than 50% of placental separation occurs. Fetal monitor shows severe late decelerations, bradycardia, or even fetal death. Severe disseminated intravascular coagulation (DIC) may occur.
- Ultrasound visualization of a retroplacental hematoma may be seen.

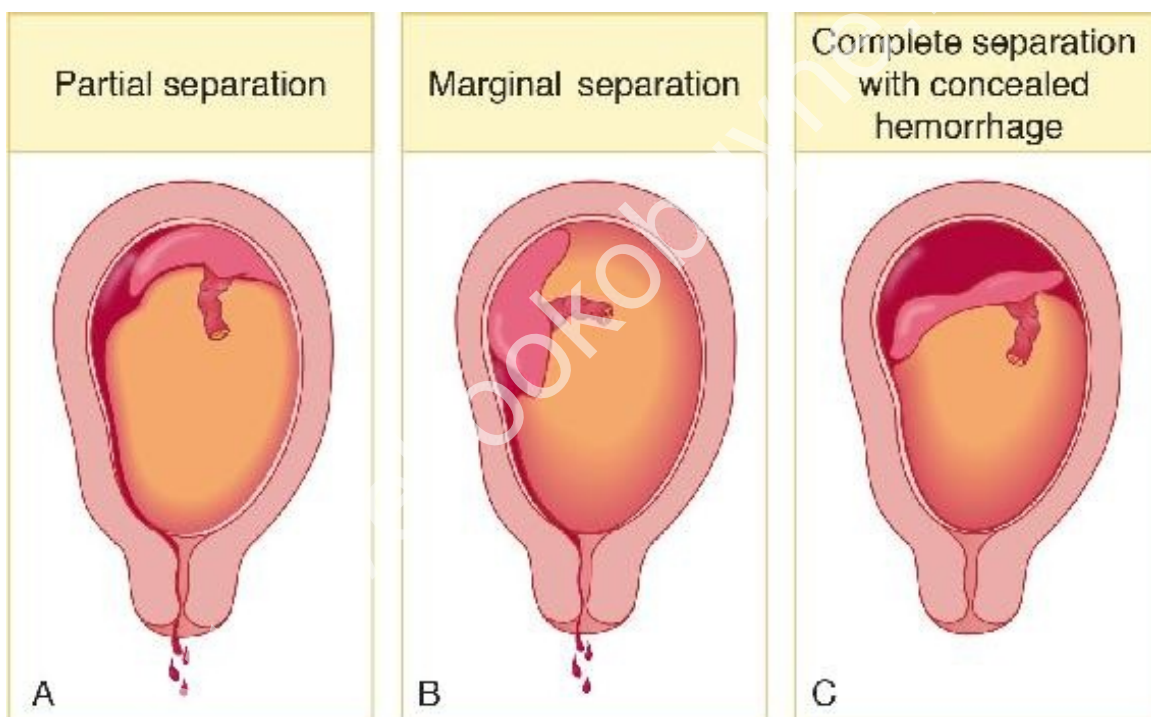

Figure I-6-1. Abruptio Placentae

Abruptio placentae is seen more commonly with **previous abruption**, **hypertension**, and **maternal blunt trauma**. Other risk factors are smoking, maternal cocaine abuse, and premature membrane rupture.

Management is variable:

- **Emergency cesarean delivery** is performed if maternal or fetal jeopardy is present as soon as the mother is stabilized.
- **Vaginal delivery** is performed if bleeding is heavy but controlled or pregnancy is >36 weeks. Perform amniotomy and induce labor. Place external monitors to assess fetal heart rate pattern and contractions. Avoid cesarean delivery if the fetus is dead.
- **Conservative in-hospital observation** is performed if mother and fetus are stable and remote from term, bleeding is minimal or decreasing, and contractions are subsiding. Confirm normal placental implantation with sonogram and replace blood loss with crystalloid and blood products as needed.

Complications include the following:

- Severe abruption can result in hemorrhagic shock with **acute tubular necrosis** from profound hypotension and **DIC** from release of tissue thromboplastin into the general circulation from the disrupted placenta.
- **Couvelaire uterus** refers to blood extravasating between the myometrial fibers, appearing like bruises on the serosal surface.

Placenta Previa

A 34-year-old multigravida at 31 weeks' gestation comes to the birthing unit stating she woke up in the middle of the night in a pool of blood. She denies pain or uterine contractions. Examination of the uterus shows the fetus to be in transverse lie. Fetal heart tones are regular at 145 beats/min. On inspection her perineum is grossly bloody.

Placenta previa occurs when the placenta is implanted in the **lower uterine segment**. This is common early in the pregnancy, but is not typically associated with bleeding.

OB TRIAD

Placenta Previa

- Late trimester bleeding
- Lower segment placental implantation
- No pain

- Usually the lower implanted placenta atrophies and the upper placenta hypertrophies, resulting in **migration of the placenta**. At term, placenta previa is found in only 0.5% of pregnancies.
- Symptomatic placenta previa occurs when painless vaginal bleeding develops through avulsion of the anchoring villi of an **abnormally implanted** placenta as lower uterine segment stretching occurs in the latter part of pregnancy.

Diagnosis is based on the presence of **painless** late-trimester vaginal bleeding with an obstetric ultrasound showing placental implantation over the **lower uterine segment**. Classification is made as follows:

- **Total, complete, or central previa** is found when the placenta completely covers the internal cervical os. This is the most dangerous location because of its potential for hemorrhage.
- **Partial previa** exists when the placenta partially covers the internal os.
- **Marginal or low-lying previa** exists when the placental edge is near but not over the internal os.

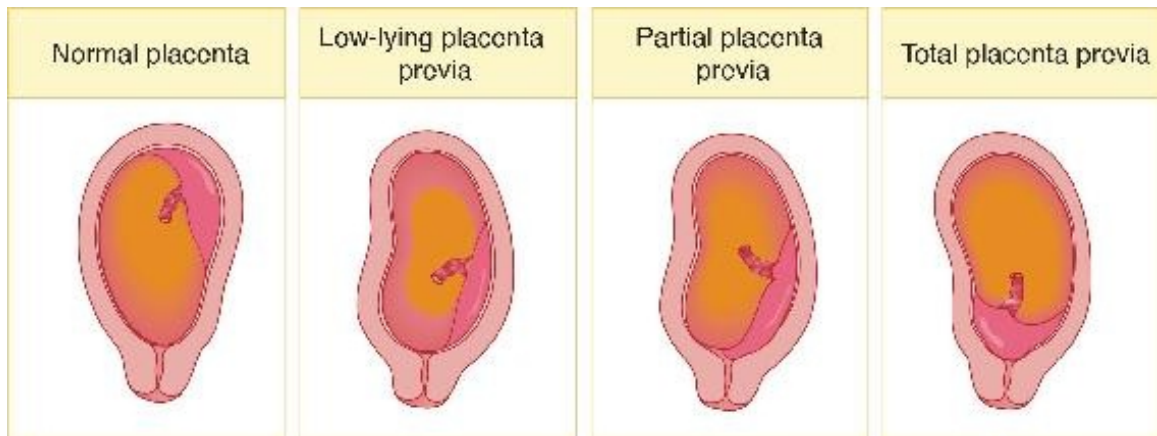

Figure I-6-2. Placenta Previa

Clinical Presentation. The classic picture is **painless** late-pregnancy bleeding, which can occur during rest or activity, suddenly and without warning. It may be preceded by trauma, coitus, or pelvic examination. The uterus is nontender and nonirritable.

Risk Factors. Placenta previa is seen more commonly with **previous placenta previa** and **multiple gestation**. Other risk factors are multiparity and advanced maternal age.

Management is variable:

- **Emergency cesarean delivery** is performed if maternal or fetal jeopardy is present after stabilization of the mother.
- **Conservative in-hospital observation** (bed rest) is performed in preterm gestations if mother and fetus are stable and remote from term. The initial bleed is rarely severe. Confirm abnormal placental implantation with sonogram and replace blood loss with crystalloid and blood products as needed.
- **Scheduled cesarean delivery** is performed if the mother has been stable after fetal lung maturity has been confirmed by amniocentesis, usually at 36 weeks'

gestation.

Complications can include:

- If placenta previa occurs over a previous uterine scar, the villi may invade into the deeper layers of the decidua basalis and myometrium, resulting in intractable bleeding requiring **cesarean hysterectomy**.
- Profound hypotension can cause anterior pituitary necrosis (**Sheehan's syndrome**) or **acute tubular necrosis**.

UNCOMMON CAUSES

High-Yield 

Morbidly Adherent Placenta

Normally, placental villi invade only the superficial layers of the endometrial decidua basalis. When the villi invade too deeply into the wall of the uterus, the condition is known as placenta accreta, placenta increta, or placenta percreta, depending on the depth of the invasion.

Approximately 1 in 2,500 pregnancies experience placenta accreta, increta, or percreta.

OB TRIAD

Abnormal Placental Invasion

- **Accreta:** deeper layers decidua basalis
- **Increta:** myometrium not complete
- **Percreta:** uterine serosa or bladder

- **Placenta accreta (most common, 80% of cases)** occurs when the villi invade the deeper layers of the endometrial decidua basalis but do not penetrate the myometrium.
- **Placenta increta** (15% of cases) occurs when the villi invade the myometrium but do not reach the uterine serosal surface or the bladder.
- **Placenta percreta** (5% of cases) occurs when the villi invade all the way to the uterine serosa or into the bladder.

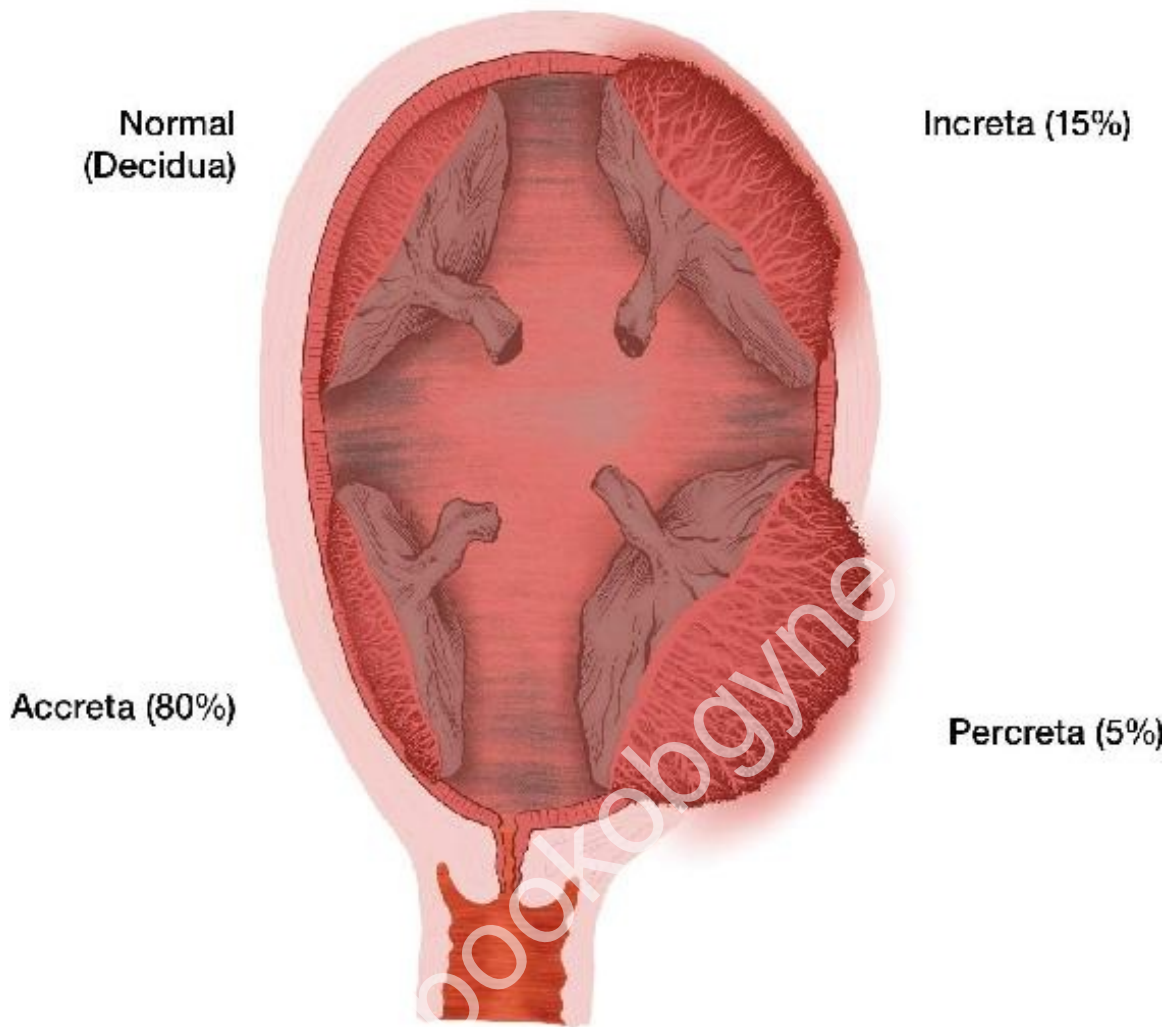

Figure I-6-3. Placenta Accreta

Vasa Previa

A 21-year-old primigravida at 38 weeks' gestation is admitted to the birthing unit at 6-cm dilation with contractions occurring every 3 min. Amniotomy (artificial rupture of membranes) is performed, resulting in sudden onset of bright red vaginal bleeding. The electronic fetal monitor tracing, which had showed a baseline fetal heart rate (FHR) of 135 beats/min with accelerations, now shows a bradycardia at 70 beats/min. The mother's vital signs are stable with normal blood pressure and pulse.

OB TRIAD

Vasa Previa

- Amniotomy—AROM
- Painless vaginal bleeding
- Fetal bradycardia

Vasa previa is present when fetal vessels traverse the fetal membranes over the internal cervical os. These vessels may be from either a velamentous insertion of the umbilical cord or may be joining an accessory (succenturiate) placental lobe to the main disk of the placenta. If these fetal vessels rupture the bleeding is from the fetoplacental circulation, and fetal exsanguination will rapidly occur, leading to fetal death.

Diagnosis. This is rarely confirmed before delivery but may be suspected when antenatal sonogram with color-flow Doppler reveals a vessel crossing the membranes over the internal cervical os. The diagnosis is usually confirmed after delivery on examination of the placenta and fetal membranes.

Clinical Presentation. The **classic triad** is rupture of membranes and **painless** vaginal bleeding, followed by fetal bradycardia.

Vasa previa is seen more commonly with **velamentous insertion** of the umbilical cord, **accessory placental lobes**, and multiple gestation.

Management. Immediate cesarean delivery of the fetus is essential or the fetus will die from hypovolemia.



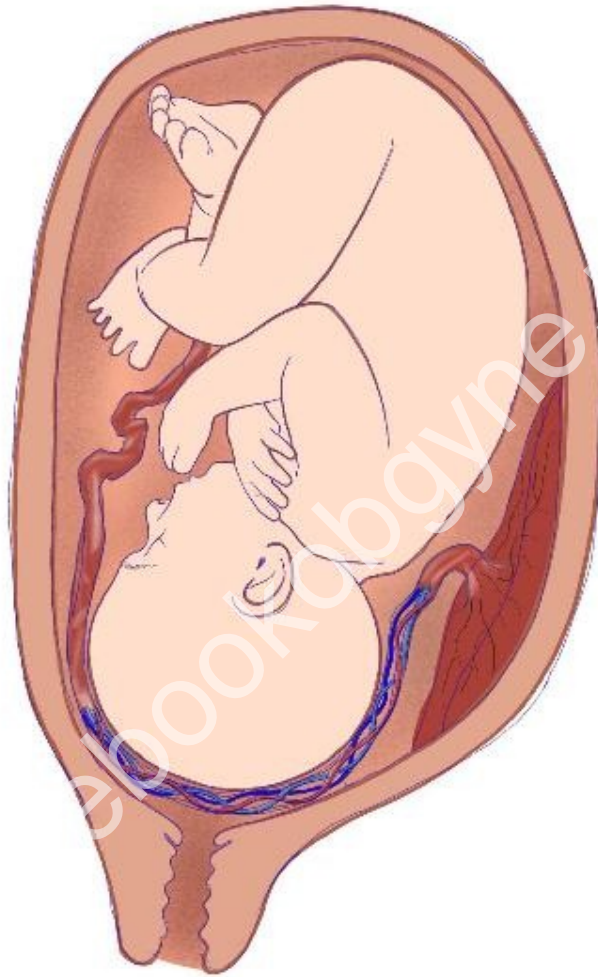

Figure I-6-4. Vasa Previa

Uterine Rupture

A 27-year-old G2 P1 woman comes to the maternity unit for evaluation for regular uterine contractions at 34 weeks' gestation. Her previous delivery was an emergency cesarean section at 32 weeks because of hemorrhage from placenta previa. A classical uterine incision was used because of lower uterine segment varicosities. Pelvic exam shows the cervix to be closed and long. As she is being evaluated, she experiences sudden abdominal pain, profuse vaginal bleeding, and fetal bradycardia. Uterine contractions cannot be detected. The fetal head, which was at -1 station, now is floating.

OB TRIAD

Uterine Rupture

- Late trimester painful bleeding
- Previous uterine incision
- High perinatal mortality

Uterine rupture is **complete separation** of the wall of the pregnant uterus with or without expulsion of the fetus that endangers the life of the mother or the fetus, or both. The rupture may be **incomplete** (not including the peritoneum) or **complete** (including the visceral peritoneum).

Clinical Presentation. The most common findings are vaginal bleeding, loss of electronic fetal heart rate signal, abdominal pain, and loss of station of fetal head. Rupture may occur both before labor as well as during labor.

Diagnosis. Confirmation of the diagnosis is made by **surgical exploration** of the uterus and identifying the tear.

The most common risk factors are previous **classic uterine incision**, **myomectomy**, and excessive oxytocin stimulation. Other risk factors are grand multiparity and marked uterine distention.

A vertical fundal uterine scar is 20 times more likely to rupture than a low segment incision. Maternal and perinatal mortality is also much higher with the vertical incision rupture.

Management. Treatment is surgical. **Immediate delivery** of the fetus is imperative. Uterine repair is indicated in a stable young woman to conserve fertility. Hysterectomy is performed in the unstable patient or one who does not desire further childbearing.

PERNITENT INFECTIONS

LEARNING OBJECTIVES

- Describe the route of transmission and common complications of perinatal infections including group B beta-hemolytic streptococci, toxoplasmosis, varicella zoster, rubella, cytomegalovirus, HSV, HIV, syphilis, and hepatitis B

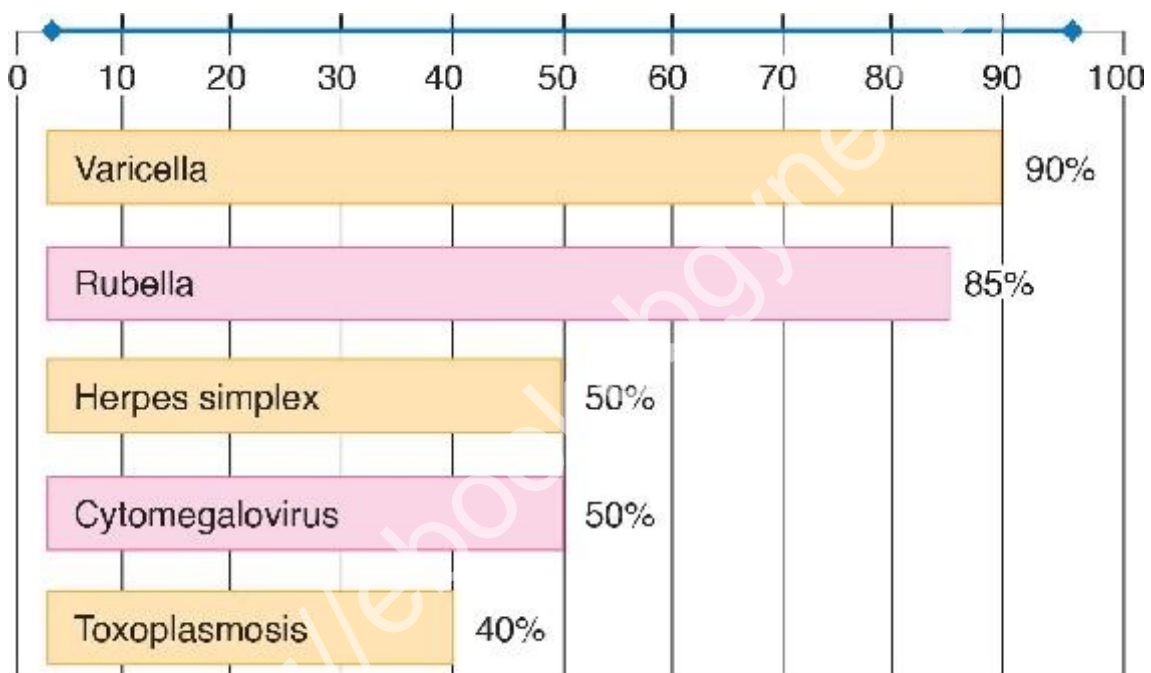

Figure 1-7-1. Prevalence of IgG Seropositivity in Pregnant Women

OB TRIAD

GBS Neonatal Sepsis

- Newborn sepsis
- Within hours of birth
- Bilateral diffuse pneumonia

NONSEXUALLY TRANSMITTED

GROUP B β -HEMOLYTIC STREPTOCOCCI

High-Yield 

A 20-year-old woman G2 P1 is admitted to the birthing unit at 35 weeks' gestation in active labor at 6 cm dilation. Her prenatal course was unremarkable, with the exception of a positive first-trimester urine culture for GBS. Her first baby was hospitalized for 10 days after delivery for GBS pneumonia.

Group B β -hemolytic streptococci (GBS) is a bacterium commonly found in normal GI tract flora (30% of women have asymptomatic **vaginal colonization** with GBS, with the majority having intermittent or transient carrier status). Most neonates delivered to colonized mothers will be culture positive. The significance of this is that **1 in 500 neonates** will develop serious clinical infections or sepsis.

- **Early onset** infection is the most common finding, occurring within a few hours to days of birth, and is characterized by fulminant **pneumonia and sepsis**. This is usually vertical transmission from mother to neonate, with a 30% mortality rate at or before 33 weeks but <5% at term.
- **Late-onset** infection is less common, occurring after the first week of life, and is characterized by meningitis. This is usually hospital acquired, with a 5% mortality rate.

Prevention is to decrease early-onset infection only. Intrapartum antibiotic prophylaxis of neonatal GBS sepsis is given with IV penicillin G. If the patient is penicillin-allergic, use clindamycin or vancomycin.

Candidates for antibiotic prophylaxis are selected as follows:

- **No screening:** All women with a positive GBS urine culture or a previous baby with GBS sepsis will receive intrapartum prophylaxis. Prophylaxis of other women is based on either of the following two protocols, each of which will prevent 70% of neonatal sepsis.
- **Screening by vaginal culture:** Third-trimester vaginal and rectal cultures are obtained at 35–37 weeks gestational age, and intrapartum prophylaxis is administered only to those with positive GBS cultures. Antepartum treatment is not given.
- **Screening by intrapartum risk factors:** No vaginal cultures are obtained. Intrapartum prophylaxis is given on the basis of risk factors being present: preterm gestation (<37 weeks), membranes ruptured >18 h, or maternal fever ($\geq 100.4^{\circ}\text{F}$) (38°C).

TOXOPLASMOSIS

High-Yield

A 26-year-old primigravida was admitted to the birthing unit at 39 weeks' gestation in active labor at 6 cm dilation. During her second trimester she experienced a mononucleosis-like syndrome. Uterine fundal growth lagged behind that expected on the basis of a first-trimester sonogram. Serial sonograms showed symmetrical intrauterine growth retardation (IUGR). She delivered a 2,250 g male neonate who was diagnosed with microcephaly, intracranial calcifications, and chorioretinitis.

OB TRIAD

Congenital *Toxoplasmosis*

- Chorioretinitis
- Intracranial calcifications
- Symmetrical IUGR

NOTE

Remember to distinguish between *intracranial* calcifications with *Toxoplasma* and *periventricular* calcifications with CMV.

Toxoplasmosis is caused by a **parasite** (*Toxoplasma gondii*) transmitted most commonly in the United States from exposure to infected **cat feces**. Infections can also occur from drinking raw goat milk or eating raw or undercooked infected meat.

- **Vertical transmission** from mother to fetus or neonate can only occur during the parasitemia of a primary infection because the result is residual lifelong immunity.
- Up to 40% of pregnant women are toxoplasmosis IgG seropositive.
- First-trimester infection risk is **low** (15%), but infections are **most serious**, even lethal.
- Third-trimester infection risk is **high** (50%), but infections are **mostly asymptomatic**.

Significance.

- **Fetal infection:** Manifestations may include symmetric IUGR, nonimmune fetal hydrops, microcephaly, and **intracranial calcifications**.
- **Neonatal presentation:** Manifestations may include **chorioretinitis**, seizures, hepatosplenomegaly, and thrombocytopenia.

Prevention includes avoidance of infected cat feces, raw goat milk, and undercooked meat.

Treatment. Pyrimethamine and sulfadiazine for known infections; spiramycin to prevent vertical transmission from the mother to the fetus

VARICELLA

High-Yield 

A 29-year-old woman (G2 P1) is at 34 weeks' gestation. She complains of uterine contractions every 5 min. During the last few days she has developed diffuse pruritic vesicles on her neck that appear to be also developing on her chest and breasts. She has a fever and complains of malaise.

OB TRIAD

Congenital Varicella

- “Zig-zag” skin lesions
- Microphthalmia
- Extremity hypoplasia

Varicella zoster (VZV) is a DNA virus that is the causative agent of chicken pox and herpes zoster. It is spread by **respiratory droplets**, but is less contagious than rubeola or rubella. By adulthood, >90% of women are immune.

Significance.

- **Fetal infection:** Transplacental infection rate is as low as 2%, with 25% mortality.
- **Neonatal presentation:** Congenital varicella syndrome is characterized by “zigzag” skin lesions, mulberry skin spots, optic atrophy, cataracts, chorioretinitis, extremity hypoplasia, and motor and sensory defects. The greatest neonatal risk is if maternal rash appears between 5 days antepartum and 2 days postpartum. No passive IgG antibodies are present.
- **Maternal infection:** 10% of patients with varicella will develop **varicella pneumonia**, which has a high maternal morbidity and mortality. Communicability begins 1–2 days before vesicles appear and lasts until all vesicles are crusted over. Pruritic vesicles begin on the head and neck, progressing to the trunk. The infection can trigger labor.

Prevention includes administration of VZIG (varicella zoster immune globulin) to a susceptible gravida within 96 h of exposure. Live-attenuated varicella virus

(Varivax III) can be administered to nonpregnant or postpartum to varicella IgG-antibody-negative women.

Treatment. IV antiviral treatment with **acyclovir** for varicella pneumonia, encephalitis, or the immunocompromised

RUBELLA

High-Yield 

An 18-year-old primigravida is at 30 weeks' gestation and is employed in a childcare center. One of the children had a rash that was diagnosed as rubella. The patient's rubella IgG titer is negative. She is concerned about the possibility of her fetus getting infected with rubella.

OB TRIAD

Congenital Rubella

- Congenital deafness
- Congenital cataracts
- Congenital heart disease

Rubella is a highly contagious RNA virus that is spread by **respiratory droplets**. Up to 85% of pregnant women are rubella IgG seropositive. **Vertical transmission** from mother to fetus or neonate can only occur during the viremia of a primary infection because the result is residual lifelong immunity.

- **Fetal infection:** Transplacental infection rate is >90% in first 10 weeks of pregnancy, but 5% in third trimester. Manifestations may include symmetric IUGR, microcephaly, or ventriculoseptal defect (VSD).
- **Neonatal infection:** Congenital rubella syndrome is characterized by **congenital deafness (most common sequelae)**, **congenital heart disease**, **cataracts**, intellectual disability, hepatosplenomegaly, thrombocytopenia, and “blueberry muffin” rash.
- **Maternal infection:** Rubella infection during pregnancy is generally a mild, low-morbidity condition.

NOTE

Rubella has been eradicated from the United States; since 2004, no cases have been reported.

Prevention includes rubella IgG antibody screening for all pregnant women. Rubella-susceptible women should avoid known rubella cases, then receive active immunization after delivery. Because rubella vaccine is made using a live attenuated virus, pregnancy should be avoided for one month after immunization.

Treatment. No specific treatment is available.

COXSACKIE VIRUS

Coxsackie is an enterovirus commonly known as hand, foot and mouth disease (HFMD). It is common, and pregnant women are frequently exposed to it, especially in summer and fall months. Infections are spread by fecal-oral and respiratory routes, with the majority of infections mild or asymptomatic mostly affecting children.

- **Fetal infection:** Enteroviruses rarely cross the placenta and cause disease in the fetus. There is no evidence of infection causing increased miscarriages, stillbirths, or malformations. Vertical transmission may occur at birth with exposure of the fetus to virus-containing maternal secretions.
- **Neonatal presentation:** Newborns who acquire infection from mothers at delivery are at risk of severe disease including sepsis, encephalitis, myocarditis, and pneumonia.
- **Maternal infection:** Most enterovirus infections during pregnancy cause mild or no illness in the mother. Clinical findings, when they occur, can include fever, oral vesicles of the mouth and tongue, as well as lesions on the hands and feet. Infection in the third trimester can trigger labor.

Prevention includes avoiding individuals with possible disease. Maintain good handwashing practices and wear a mask if contact with an infected person is unavoidable.

Treatment. No specific therapy is available.

PARVOVIRUS B19

High-Yield

Parvovirus B-19 is a DNA virus also known as fifth disease. It is a common childhood illness characterized by a “slapped cheek” appearance on the face. When infection occurs in adults it is most often asymptomatic or mild. It preferentially infects rapidly dividing cells such as RBC precursors and stimulates apoptosis or cell death. About 50% pregnant woman have protective IgG antibodies. Vertical transmission is transplacental at the time of primary viremia.

- **Fetal infection:** Almost all fetal losses are linked to infections occurring prior to 20 weeks. Parvovirus B-19 is cytotoxic to fetal RBC precursors and may cause fetal anemia and hydrops fetalis. This non-immune hydrops is seen more commonly with infections prior to 32 weeks. Transient isolated fetal pleural or pericardial effusions may be seen that resolve spontaneously prior to delivery. The effusions are thought to be due to direct cardiac/pleural inflammation.
- **Neonatal presentation:** While fetal hydrops can occur, most intrauterine parvovirus infections do not have an adverse outcome. There is no evidence of teratogenicity.
- **Maternal infection:** Maternal parvovirus B-19 infections are mild and generally do not include the rash seen in children. Joint pains and fever may occur but the clinical course is usually self-limited.

Prevention. Pregnant women exposed to or with symptoms of parvovirus infection should have serologic testing for IgG and IgM antibodies.

- A positive IgG and negative IgM is consistent with maternal immunity so the fetus is protected.
- A positive IgM antibody is consistent with acute infection and should initiate obstetric ultrasound assessment starting at 22 weeks, looking for evidence of fetal hydrops as well as fetal Doppler screening for anemia.

Treatment. Intrauterine transfusion for severe fetal anemia (only intervention available)

ZIKA VIRUS

High-Yield

Zika virus is a mosquito-borne RNA flavivirus. Vertical transmission is transplacental; however, because the virus can persist longer in the serum of a pregnant woman as compared to that of one who is not, the fetus is at risk for infection and major CNS anomalies even if the mother is asymptomatic.

- **Fetal infection:** The greatest risk of serious perinatal sequelae appears to be with 1st and 2nd trimester infections. Ultrasound abnormalities seen with congenital infections include fetal growth restriction, ventriculomegaly, microcephaly, and intracranial calcifications.
- **Neonatal presentation:** Newborn findings other than listed above include ocular abnormalities (e.g. retinal atrophy, microphthalmia), hearing loss, and neurologic abnormalities (e.g. hypertonia, hypotonia, seizures).
- **Maternal infection:** Clinical signs consistent with Zika infection are maculopapular rash, arthralgias, conjunctivitis and fever. Only 20% of infected women will have these findings which are often mild. Zika can also be transmitted through sex without a condom with an infected person even if there are no symptoms.

Prevention. Pregnant women in endemic areas should follow steps to prevent mosquito bites. Avoid unprotected sex with an infected partner. Symptomatic or Zika-exposed women should undergo serum and urine nucleic acid test and IgM serology as soon as possible through 12 weeks after. Positive blood tests should be followed up by prenatal ultrasound and repeated monthly looking for findings listed above.

Treatment. No specific maternal treatment.

SEXUALLY TRANSMITTED

CYTOMEGALOVIRUS

High-Yield 

A 31-year-old neonatal intensive care unit nurse has just undergone an uncomplicated term spontaneous vaginal delivery of a 2,300 g female neonate with a diffuse petechial rash. At 12 weeks' gestation she experienced a flulike syndrome with right upper quadrant pain. Obstetric sonograms showed fetal growth was only at the fifth percentile.

OB TRIAD

Cytomegalovirus

- Most common congenital viral syndrome
- Most common cause of deafness in children
- Neonatal thrombocytopenia and petechiae

Cytomegalovirus (CMV) is a DNA herpes virus that is spread by infected body secretions. Up to 50% of pregnant women are CMV IgG seropositive. Vertical transmission from mother to fetus or neonate occurs mainly during the viremia of a primary infection. However, because the result of primary infection is predisposition to a residual lifelong latency, fetal infection can occur with reactivation.

Significance.

- **Fetal infection:** Transplacental infection rate is 50% with maternal primary infections regardless of the pregnancy trimester, but <1% with recurrent infections. Manifestations may include nonimmune hydrops, symmetric IUGR, microcephaly, and cerebral calcifications in a periventricular distribution.
- **Neonatal infection:** From 1–2% of newborns have evidence of in utero exposure to CMV. Congenital CMV syndrome is the **most common** congenital viral syndrome in the United States. CMV is the **most common** cause of sensorineural deafness in children. Only 10% of infected infants have clinical disease, which includes **petechiae**, mulberry skin spots, meningoencephalitis, periventricular calcifications, hepatosplenomegaly, thrombocytopenia, and jaundice.

- **Maternal infection:** CMV infection during pregnancy is generally a mild, low-morbidity condition appearing as a mononucleosis-like syndrome with hepatitis.

Prevention includes following universal precautions with all body fluids. Avoid transfusion with CMV-positive blood.

Treatment. Antiviral therapy with ganciclovir

HERPES SIMPLEX VIRUS

High-Yield

A 21-year-old multipara was admitted to the birthing unit at 39 weeks' gestation in active labor at 6 cm dilation. The bag of water is intact. She had a history of genital herpes preceding the pregnancy. Her last outbreak was 8 weeks ago. She now complains of pain and pruritis. On examination she had localized, painful, ulcerative lesions on her right vaginal wall.

Herpes simplex virus (HSV) is a DNA herpes virus that is spread by intimate **mucocutaneous contact**. Up to 50% of pregnant women are HSV IgG seropositive.

- Most genital herpes results from HSV II, but can also occur with HSV I.
- Transplacental transmission from mother to fetus can occur with viremia during the primary infection but is rare. HSV infection predisposes to a residual lifelong latency with periodic recurrent attacks. The most common route of fetal infection is contact with **maternal genital lesions** during a recurrent HSV episode.

Diagnosis. The definitive diagnosis is a positive HSV culture from fluid obtained from a ruptured vesicle or debrided ulcer, but there is a 20% false-negative rate. PCR is 2–4x more sensitive and is best to detect viral shedding.

Significance.

- **Fetal infection:** The transplacental infection rate is 50% with maternal primary infections. Manifestations may include spontaneous abortions,

symmetric IUGR, microcephaly, and cerebral calcifications.

- **Neonatal infection:** With passage through an HSV-infected birth canal, the neonatal attack rate is 50% with a primary infection, but <5% with a recurrent infection. Neonatal mortality rate is 50%. Those who survive have severe sequelae: meningoencephalitis, intellectual disability, pneumonia, hepatosplenomegaly, jaundice, and petechiae.

- **Maternal infection** (two types):

Primary herpes results from a viremia and has systemic manifestations: fever, malaise, adenopathy, and diffuse genital lesions (vagina, cervix, vulva, and urethra). Transplacental fetal infection is possible; however, in 2/3 of cases the infection is mild or subclinical.

Recurrent herpes results from migration of the virus from the dorsal root ganglion but is localized and less severe, with no systemic manifestations. Fetal infection results only from passing through a birth canal with lesions present.

Prevention includes performing a cesarean section in the presence of genital HSV lesions at the time of labor. (If membranes have been ruptured >8–12 h, the virus may already have infected the fetus and cesarean delivery would be of no value.)

Treatment. Acyclovir

HUMAN IMMUNODEFICIENCY VIRUS

High-Yield 

A 22-year-old multigravida is a former IV drug user. She was diagnosed as HIV positive 12 months ago during her previous pregnancy. She underwent vaginal delivery of an infant who is also HIV positive. She is now pregnant again at 15 weeks' gestation.

Human immunodeficiency virus (HIV) is an RNA retrovirus spread by infected body secretions. Sharing contaminated needles, having sexual intercourse with an infected partner, and perinatal transmission are the most common modes of transmission.

The infected patient develops acquired immunodeficiency syndrome (**AIDS**). The clinical course from HIV to AIDS is a gradual but relentless immunosuppression during a period of years, resulting in death caused by overwhelming infection from opportunistic diseases.

Significance.

- **Fetal infection:** Transplacental infection occurs, but the major route of vertical transmission is contact with infected genital secretions at the time of vaginal delivery. Without maternal azidothymidine (AZT) prophylaxis, the vertical transmission rate is 30%, but with AZT the infection rate drops to 10% with vaginal delivery. With elective cesarean section without labor and before membrane rupture, the perinatal infection rate may be <5%. The greatest benefit to the fetus of cesarean delivery is probably in women with

low CD4 counts and high RNA viral loads, making infection through a vaginal delivery much more likely.

- **Neonatal infection:** At birth neonates of HIV-positive women will have positive HIV tests from transplacental passive IgG passage. HIV-infected breast milk can potentially transmit the disease to the newborn. Progression from HIV to AIDS in infants is more rapid than in adults.
- **Maternal infection:** Pregnancy in an HIV-positive woman does not enhance progression to AIDS.

Prevention includes the following:

- **Antiviral prophylaxis:** The U.S. Public Health Service recommends that HIV-infected pregnant women be offered combination treatment with HIV-fighting drugs to help protect their health and prevent passing the infection on to their babies. Infected pregnant women should take triple-drug therapy including the drug zidovudine (ZDV) as part of their drug regimen, starting at 14 weeks and continuing throughout pregnancy, intrapartum, and after delivery.
- **Mode of delivery:** Vaginal delivery should be planned at 39 weeks, with the following guidelines:
 - Avoid amniotomy as long as possible.
 - Do not use scalp electrodes in labor.
 - Avoid forceps or vacuum extractor operative delivery.
 - Use gentle neonatal resuscitation.
 - If viral load $\geq 1,000$ copies/mL, offer cesarean section at 38 weeks without amniocentesis.
- **Breast feeding** should probably be avoided in HIV-positive women.
- **Universal precautions:** Pay careful attention to handling of all body fluids.

Treatment. Combination triple anti-viral HAART therapy for all HIV-positive

pregnant women; this includes 2 nucleotide reverse transcriptase inhibitors (NRTIs) with an NNRTI or a protease inhibitor (e.g., zidovudine, lamivudine, or ritonavir).

SYPHILIS

High-Yield

A 34-year-old multigravida presents for prenatal care in the second trimester. She admits to a past history of substance abuse but states she has been clean for 6 months. With her second pregnancy, she experienced a preterm delivery at 34 weeks' gestation of a male neonate who died within the first day of life. She states that at delivery the baby was swollen with skin lesions and that the placenta was very large. She was treated with antibiotics but she does not remember the name or other details. On a routine prenatal panel with this current pregnancy she is found to have a positive VDRL (Venereal Disease Research Laboratory) test.

Syphilis is caused by *Treponema pallidum*, a motile anaerobic spirochete that cannot be cultured. Syphilis does *not* result in a state of immunity or latency; the infection can be eradicated by appropriate treatment but reinfection can occur over and over again. It is spread as a sexually transmitted disease by intimate contact between moist mucous membranes or congenitally through the placenta to a fetus from an infected mother.

Significance.

- **Fetal infection:** Transplacental infection is common with vertical transmission rates of 60% in primary and secondary syphilis. The rate of fetal infection with latent or tertiary syphilis is lower. Without treatment, manifestations of early congenital syphilis include nonimmune hydrops, macerated skin, anemia, thrombocytopenia, and hepatosplenomegaly. Fetal death rates are high, with perinatal mortality rates approaching 50%. The

placenta is typically large and edematous.

- **Neonatal infection:** Late congenital syphilis is diagnosed after age 2 years and includes “Hutchinson” teeth, “mulberry” molars, “saber” shins, “saddle” nose, and 8th nerve deafness.
- **Maternal infection** (four types):

Primary syphilis is the first stage after infection. Papules become painless ulcers with rolled edges (chancres) which appear 2–3 weeks after contact at the site of infection, most commonly the vulva, vagina, or cervix. Darkfield microscopy of lesion exudate is positive for the spirochete, but the nonspecific serologic tests VDRL or rapid plasma reagin [**RPR**] test) are not yet positive. Without treatment the chancre spontaneously disappears.

Secondary syphilis is characterized by systemic spirochetemia. Around 2–3 months after contact, fever, malaise, general adenopathy, and a maculopapular skin rash (“money spots”) are seen. Broad exophytic excrescences (**condyloma lata**) appear on the vulva. These physical findings also spontaneously disappear without treatment. Darkfield microscopy of condyloma exudate is positive for treponema. The VDRL or RPR test will be positive, but a diagnosis of syphilis must be confirmed with a treponema-specific test, such as the fluorescent titer antibody absorption (FTA-ABS) or microhemagglutination assay for antibodies to *T. pallidum* (MHA-TP). The treponema-specific tests do not correlate with disease activity and remain positive in spite of treatment.

Latent syphilis is characterized by absence of symptoms or physical findings. The nonspecific and treponema-specific tests remain positive. Around 35% of cases proceed to tertiary disease.

Tertiary syphilis is a symptomatic stage with symptoms dependent on which organ system is affected by the classic necrotic, ulcerative nodules (**gummas**). Lesion location may include the cardiovascular system (aortitis, saccular aneurysms), CNS (meningitis, tabes dorsalis, dementia,

ataxia), or bone (osteitis). Not only are the blood tests positive, but also the cerebrospinal fluid will be positive with CNS involvement.

Characteristic	Primary	Secondary
Classic lesion	Chancre	Condyloma lata (“money spots”)
Extent of disease	Localized	Systemic
Lab tests (VDRL, Darkfield, FTA-ABS)	VDRL (–) Darkfield (+) FTA-ABS (+)	VDRL (+) Darkfield (+) FTA-ABS (+)
Fetal infection rate	60%	60%
Treatment of choice	Penicillin	Penicillin

Table I-7-1. Syphilis in Pregnancy

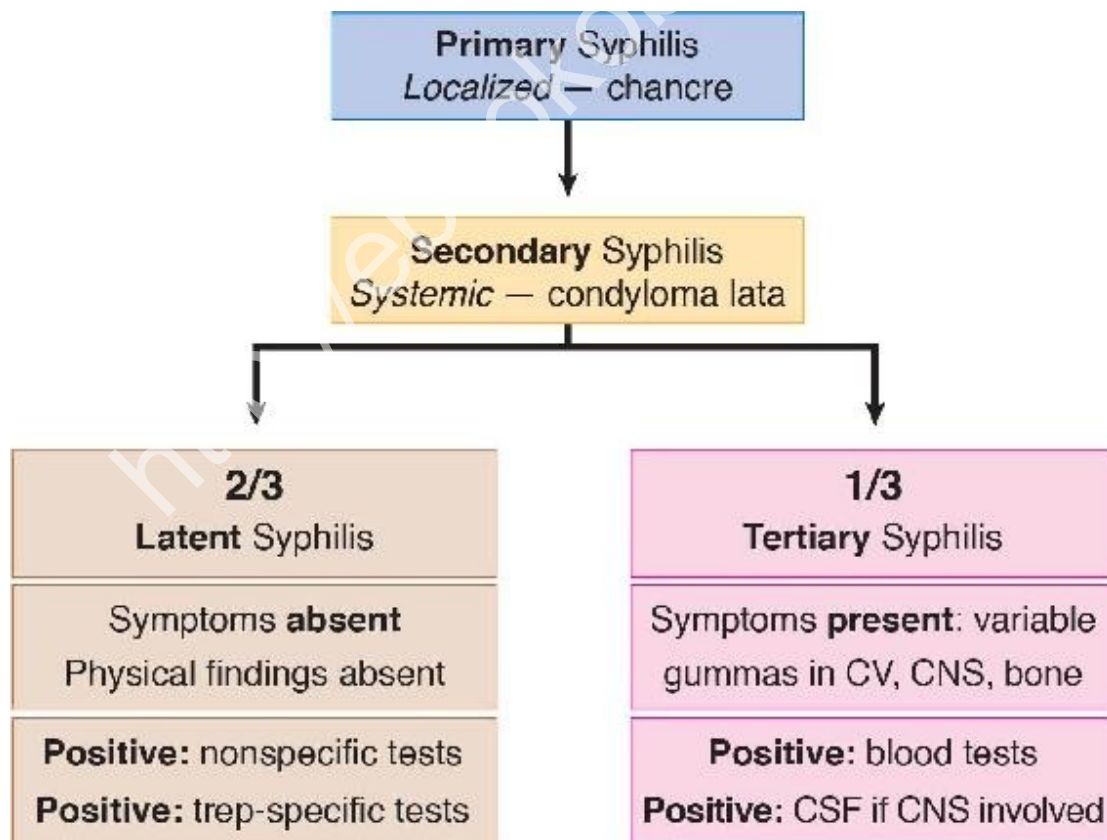

Figure I-7-2. Maternal Syphilis

Prevention includes the following:

- Vaginal delivery is appropriate with cesarean section only for obstetric indications.
- Follow the principles of avoiding multiple sexual partners, and promote use of barrier contraceptives.

Management. Benzathine penicillin 2.4 million units IM \times 1 in pregnancy to ensure adequate antibiotic levels in the fetus (other antibiotics do not cross the placenta well). Even if the gravida is penicillin-allergic, still give a full penicillin dose using an oral desensitization regimen under controlled conditions.

Follow serology titers at 1, 3, 6, 12, and 24 months. Decrease titers fourfold by 6 months; they should be negative in 12–24 months.

The **Jarisch-Herxheimer reaction** is associated with treatment and occurs in 50% of pregnant women. It starts in 1–2 hours, peaks in 8 hours, and resolves in 24–48 hours. It is associated with acute fever, headache, myalgias, hypotension, and uterine contractions. Management is supportive care.

HEPATITIS B

High-Yield

A 29-year-old multigravida was found on routine prenatal laboratory testing to be positive for hepatitis B surface antigen. She is an intensive care unit nurse. She received 2 units of packed red blood cells two years ago after experiencing postpartum hemorrhage with her last pregnancy.

Hepatitis B (HBV) is a DNA virus that is spread by infected body secretions. Sharing contaminated needles, having sexual intercourse with an infected partner, and perinatal transmission are the most common ways of transmission. Vertical transmission accounts for 40% of all chronic HBV infections. Most HBV infections are asymptomatic.

Significance.

- **Fetal infection:** Transplacental infection is rare, occurring mostly in the third trimester. The main route of fetal or neonatal infection arises from exposure to or ingestion of infected genital secretions at the time of vaginal delivery. There is no perinatal transmission risk if the mother is positive for HBV surface antibodies but negative for HBV surface antigen.
- **Neonatal infection:** Neonatal HBV develops in only 10% of mothers positive for HBsAg but in 80% of those positive for both HBsAg and HBeAg. Of those neonates who get infected, 80% will develop chronic hepatitis, compared with only 10% of infected adults.
- **Maternal infection (3 types):**
 - **Asymptomatic HBV:** The majority of all infected patients fall into this category with no impact on maternal health. Hepatitis B surface antigen

(HBsAg) is the screening test used for identifying existing infection and is obtained on all pregnant women. A positive HBsAg test is followed up with a complete hepatitis panel and liver enzymes assessing for active or chronic hepatitis.

Acute hepatitis: Acute and chronic HBV infections can result in right upper quadrant pain and lethargy varying according to the severity of the infection. Laboratory studies show elevated bilirubin and high liver enzymes. The majority of patients with acute hepatitis will recover normal liver function.

Chronic hepatitis: Cirrhosis and hepatocellular carcinoma are the most serious consequences of chronic hepatitis.

Prevention includes:

- Vaginal delivery is indicated with cesarean section only for obstetric indications.
- Avoid scalp electrodes in labor as well as scalp needles in the nursery. Neonates of HBsAg-positive mothers should receive passive immunization with hepatitis B immunoglobulin (HBIG) and active immunization with hepatitis B vaccine. Breast feeding is acceptable after the neonate has received the active immunization and HBIG.
- HBsAg-negative mothers at high risk for hepatitis B should receive HBIG passive immunization. Active immunization is safe in pregnancy because the agent is a killed virus.

Management. No specific therapy for acute hepatitis; interferon or lamivudine for chronic HBV

Lifelong	Treatment	Delivery

Group β beta streptococcus	Colonization	Penicillin G	Vaginal
Toxoplasmosis	Immunity	Pyrimethamine sulfadiazine	Vaginal
Rubella	Immunity	None	Vaginal
Cytomegalovirus	Latency	Ganciclovir	Vaginal
Varicella/HSV	Latency	Acyclovir	Cesarean section if active HSV
HIV	Latency	Triple Rx antivirals	Cesarean section if high viral load

Table I-7-2 HBV in Pregnancy

	Findings	Findings
Toxoplasmosis^{*+}	Intracranial calcifications	Chorioretinitis
Varicella⁺	Zig zag lesions	Small eyes
Rubella^{*+}	Deafness	Congenital heart disease
Cytomegalovirus^{*+}	Petechiae	Enlarged liver, spleen
Syphilis⁺	Hydrops	Macerated skin
HSV, HIV, HBV^Δ	None	
[*] Associated with IUGR		
⁺ Transplacental vertical transmission		
^Δ Vaginal delivery vertical transmission		

OBSTETRIC COMPLICATIONS

LEARNING OBJECTIVES

- Describe the management of cervical insufficiency and multiple gestation
 - Answer questions about alloimmunization
 - List the management steps for preterm labor, premature rupture of membranes, and post-term pregnancy
-

CERVICAL INSUFFICIENCY

A 32-year-old primigravida at 18 weeks' gestation comes to the maternity unit complaining of pelvic pressure and increasing vaginal mucus discharge. She denies any uterine contractions. On pelvic examination the fetal membranes are seen bulging into the vagina, and no cervix can be palpated. Fetal feet can be felt through the membranes. Two years ago she underwent a cervical conization for cervical intraepithelial neoplasia.

OB TRIAD

Cervical Insufficiency

- Pregnant 18–22 weeks
- Painless cervical dilation
- Delivery of previable fetus

Cervical insufficiency (or cervical incompetency) has been used to describe the inability of the uterine cervix to retain a pregnancy to viability in the absence of contractions or labor.

- In the past, a diagnosis was made on the basis of a history of painless cervical dilation after the first trimester with expulsion of a previable living fetus.
- Recent studies using U/S to examine cervical length suggest that cervical function is not an all-or-none phenomenon, but may be a continuous variable with a range of degrees of competency that may be expressed differently in subsequent pregnancies.

Causes of cervical insufficiency include trauma from rapid forceful cervical dilation associated with second trimester abortion procedures, cervical laceration from rapid delivery, injury from deep cervical conization, and congenital weakness from diethylstilbestrol (DES) exposure.

Diagnosis. Studies show the benefit of elective cervical cerclage with a history of ≥ 1 unexplained second-trimester pregnancy losses. However, the benefit of cervical cerclage placement is unclear in the following situations: sonographic findings of a short cervix or funneling, history of cervical surgery, DES

exposure. Serial transvaginal ultrasound evaluations of the cervix after 16–20 weeks may be helpful.

Management. With sonographic demonstration for fetal normality, elective cerclage placement at 13–14 weeks' gestation. With sonographic evidence of cervical insufficiency after ruling out labor and chorioamnionitis, possible emergency or urgent cerclage.

- Consider cerclage if cervical length <25 mm by vaginal sonography prior to 24 weeks and prior preterm birth at <34 weeks gestation.
- **McDonald cerclage** places a removable suture in the cervix. The benefit is that vaginal delivery can be allowed to take place, avoiding a cesarean.
- **Shirodkar cerclage** utilizes a submucosal placement of the suture that is buried beneath the mucosa and left in place. Cesarean delivery is performed at term.
- Cerclage removal should take place at 36–37 weeks, after fetal lung maturity has taken place but before the usual onset of spontaneous labor that could result in avulsion of the suture.

MULTIPLE GESTATION

A 21-year-old primigravida at 15 weeks' gestation is seen for a routine prenatal visit. At her last visit four weeks ago, her uterus was appropriate for size and dates. Today, her uterine fundus is palpable at the umbilicus.

OB TRIAD

Di–Di Di or Mono–Di–Di Twins

- Twin pregnancy
- Gender same or unknown
- Two placentas seen

Multiple gestation is a pregnancy in which more than one fetus is present. The fetuses may arise from one or more zygotes and are usually separate, but may rarely be conjoined.

Risk Factors.

Mono–Mono–Di Twins

- Twin pregnancy
- Gender always same
- *One* placenta but *two* sacs

- **Dizygotic twins** are most common. **Identifiable risk factors** include race, geography, family history, or ovulation induction. Risk of twinning is up to 10% with clomiphene citrate and up to 30% with human menopausal gonadotropin.
- **Monozygotic twins** have **no identifiable risk factors**.

Diagnosis. **Obstetric sonogram** demonstration of more than one intrauterine fetus.

Mono–Mono–Mono Twins

- Twin pregnancy
- Gender always same
- *One* placenta and *one* sac

Complications for all twin pregnancies include nutritional anemias (iron and folate), preeclampsia, preterm labor (50%), malpresentation (50%), cesarean delivery (50%), and postpartum hemorrhage.

ANTEpartum	Anemia ↑ 3x (iron & folate)
	Preeclampsia ↑ 3x
	Gestational diabetes ↑ 2x
	Thromboembolism ↑ 4x
INTRApartum	Preterm labor (50%)
	Malpresentation (50%)
	Cesarean delivery (50%)
POSTpartum	Hemorrhage ↑ 5x

Table I-8-1. Complications of Twin Pregnancies



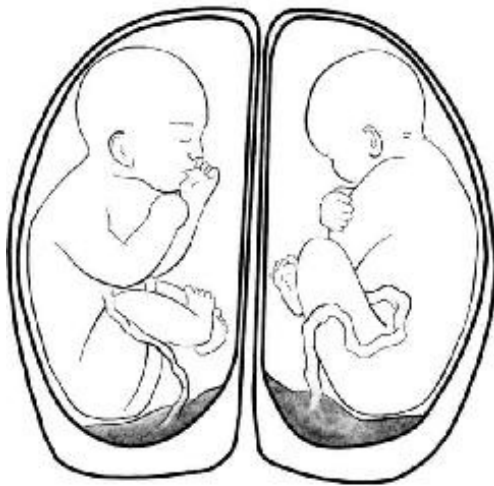

Dichorionic
diamnionic



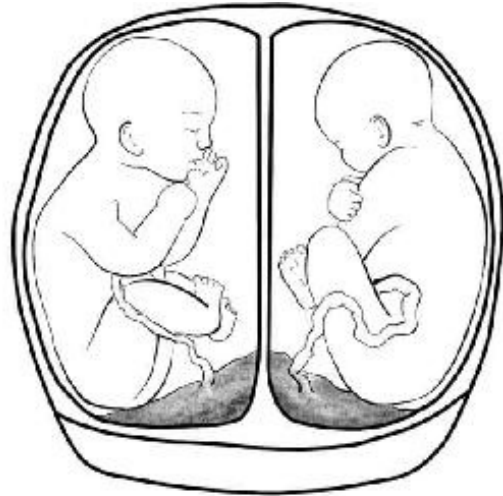

Monochorionic
diamnionic



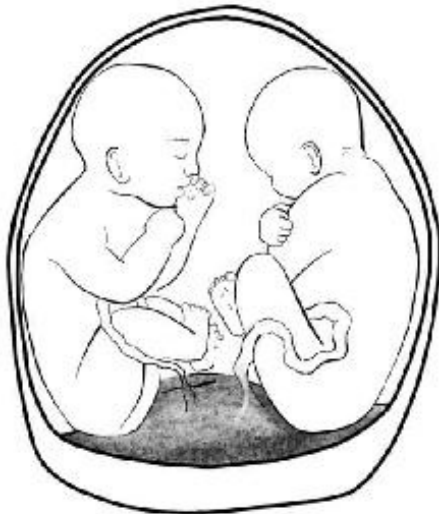

Monochorionic
monoamnionic



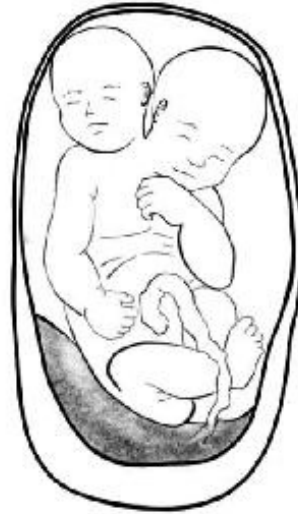

Conjoined

Figure I-8-1. Multiple Gestation

Dizygotic twins arise from multiple ovulation with two zygotes. They are always dichorionic, diamnionic.

Monozygotic twins arise from one zygote. Chorionicity and amnionicity vary according to the duration of time from fertilization to cleavage.

- **Up to 72 hours** (separation up to the morula stage), the twins are **dichorionic, diamnionic**. There are two placentas and two sacs. This is the **lowest** risk of all monozygotic twins.
- **Between 4–8 days** (separation at the blastocyst stage), the twins are **monochorionic, diamnionic**. There is one placenta and two sacs. A specific additional complication is **twin–twin transfusion**, which develops in 15% of mono-di twins. The twins share a single placenta but do so unequally. The donor twin gets less blood supply, resulting in growth restriction, **oligohydramnios**, and anemia. However, neonatal outcome is usually better. The **recipient twin** gets more blood supply, resulting in excessive growth, **polyhydramnios**, and polycythemia. Intrauterine fetal surgery is indicated to laser the vascular connections on the placental surface between the two fetuses. Neonatal course is often complicated.



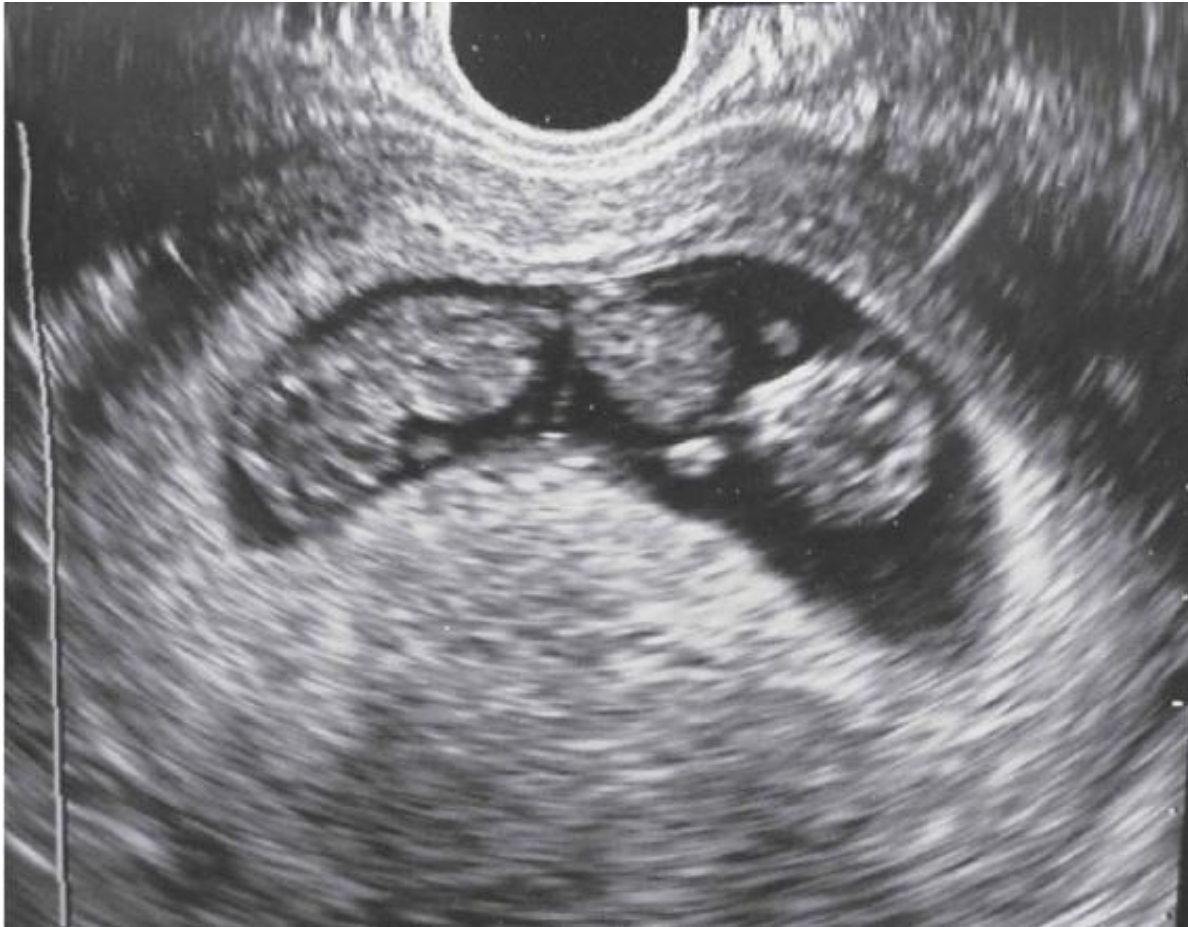

Figure I-8-2. Monochorionic, Diamniotic Twin Gestation

- **Between 9–12 days** (splitting of the embryonic disk), the twins are **monochorionic, monoamnionic**. There is only one placenta and one sac. Specific additional risks are twin–twin transfusion but particularly **umbilical cord entanglement** which can result in fetal death. This is the highest risk of all monozygotic twins.
- **After 12 days**, conjoined twins result. Most often this condition is **lethal**.

Dichorionic–diamniotic	0–3 days Morula
Monochorionic–diamniotic	4–8 days Blastocyst
Monochorionic–monoamnionic	9–12 days

	Embryonic disk
Conjoined	>12 days Embryo

Table I-8-2. Postconception Days to Identical Twin Cleavage

With multiple gestation, **hyperemesis gravidarum** is common due to high levels of β -hCG. Uterus is larger than dates. Maternal serum **α -fetoprotein** is excessively higher than with one fetus.

Management.

- **Antepartum:** Give mother iron and folate supplementation to prevent anemia, monitor BP to detect preeclampsia, educate mother regarding preterm labor symptoms and signs, and perform serial ultrasound examinations looking for twin–twin transfusion (amniotic fluid discordance).
- **Intrapartum:** Route of delivery is based on presentation in labor—vaginal delivery if both are cephalic presentation (50%); cesarean delivery if first twin in noncephalic presentation; route of delivery is controversial if first twin is cephalic and second twin is noncephalic.
- **Postpartum:** Watch for postpartum hemorrhage from uterine atony owing to an overdistended uterus.

ALLOIMMUNIZATION

A 32-year-old woman, G2 P1, is seen for her first prenatal visit at 12 weeks' gestation. Prenatal lab panel reveals a blood type of O negative. Atypical antibody screen (indirect Coombs test) is positive. She has been married to the same husband for 10 years and states he is the father of both her pregnancies. She did not receive RhoGAM during her last pregnancy.

With alloimmunization, a pregnant woman develops **antibodies to foreign red blood cells** (RBCs), most commonly against those of her current or previous fetus(es), but also caused by transfusion of mismatched blood.

The most common RBC antigens are of the Rh system (C, c, D, E, e) (**most common is big D**).

- Antibodies to RBC antigens are detected by **indirect Coombs test** (atypical antibody test [AAT]). The concentration of antibodies is reported in dilutional titers with the lowest level being 1:1, and titers increasing by doubling (e.g., 1:1, 1:2, 1:4, 1:8, 1:16, 1:32...1:1,024, etc.).
- **Hemolytic disease of the newborn** (HDN) is a continuum ranging from hyperbilirubinemia to erythroblastosis fetalis. HDN is caused by maternal antibodies crossing into the fetal circulation and targeting antigen-positive fetal RBCs, resulting in hemolysis. When severe, this can result in anemia, fetal hydrops, and even death.

Risk Factors. Alloimmunization most commonly occurs when **fetal RBCs enter** the mother's circulation transplacentally at delivery. It can also occur if a

woman is transfused with mismatched RBCs. Other pregnancy-related risk factors are amniocentesis, ectopic pregnancy, D&C, abruptio placentae, and placenta previa.

Protective Factors. ABO incompatibility decreases the risk of maternal alloimmunization from foreign RBCs. Naturally occurring anti-A and anti-B antibodies rapidly lyse foreign RBCs before maternal lymphocytes are stimulated to produce active antibodies.

Requirements (all must be present).

- Mother must be antigen-negative.
- Fetus must be antigen-positive, which means the father of the pregnancy must also be antigen-positive.
- Adequate fetal RBCs must cross over into the maternal circulation to stimulate her lymphocytes to produce antibodies to the fetal RBC antigens.
- Antibodies must be associated with HDN.
- Significant titer of maternal antibodies must be present to cross over into the fetal circulation and lead to fetal RBC hemolysis.

NOTE

Fetal blood type may be determined by amniocentesis or percutaneous umbilical blood sampling (PUBS). If the fetus is RBC antigen-negative, there is no fetal risk.

Management.

(1) Determine if the fetus is at risk for anemia.

- **Fetal risk is present** only if (a) atypical antibodies are detected in the mother's circulation, (b) antibodies are associated with HDN, (c) antibodies are present at a significant titer ($>1:8$), and (d) the father of the baby (FOB) is RBC antigen-positive.
- **No fetal risk is present** if (a) the AAT is negative, (b) antibodies are present but are NOT associated with HDN, (c) antibody titer is $\leq 1:8$, or (d) the FOB is RBC antigen-negative.
- **If the atypical antibody titer** is $\leq 1:8$, management is conservative. Repeat the titer monthly as long as it remains $\leq 1:8$.

(2) **Assess if the fetus is anemic using Doppler ultrasound.** Doppler ultrasound measures peak flow velocity of blood through the fetal middle cerebral artery (MCA). As fetal anemia worsens, the peak systolic velocity rises. Doppler MCA ultrasound is the **procedure of choice** since it is **non-invasive and has a high correlation with fetal anemia**.

(3) Intervene if the **anemia is severe**. This is diagnosed when amniotic fluid bilirubin is in Liley zone III or PUBS shows fetal hematocrit to be $\leq 25\%$ or

MCA flow is elevated. If gestational age <34 weeks, perform intrauterine intravascular transfusion. If gestational age \geq 34 weeks, perform delivery.

OB TRIAD

Preterm Contractions

- Pregnancy 20–36 weeks
- ≥ 3 contractions in 30 min
- Dilated < 2 cm and no change

OB TRIAD

Magnesium Toxicity

- Preterm labor tocolysis
- Respiratory depression
- Muscle weakness

Prevention. RhoGAM is pooled anti-D IgG passive antibodies that are given IM to a pregnant woman when there is significant risk of fetal RBCs passing into her circulation. The passive IgG antibodies attach to the foreign RBC antigens, causing lysis to occur before the maternal lymphocytes become stimulated.

- **RhoGAM** is routinely given to Rh(D)-negative mothers at 28 weeks, and within 72 h of chorionic villus sampling (CVS), amniocentesis, or D&C. It is also given within 72 h of delivery of an Rh(D)-positive infant. About 300 mcg of RhoGAM will neutralize 15 ml of fetal RBCs or 30 mL of fetal whole blood.
- **Rosette test** is a qualitative screening test for detecting significant fetomaternal hemorrhage (≥ 10 mL).
- **Kleihauer-Betke test** quantitates the volume of fetal RBCs in the maternal circulation by differential staining of fetal and maternal RBCs on a peripheral smear. This can assess whether more than one vial of RhoGAM needs to be given when large volumes of fetal–maternal bleed may occur (e.g., abruptio placentae).

PRETERM LABOR

A 24-year-old woman, G2 P1, at 28 weeks' gestation by dates comes to the birthing unit complaining of regular uterine contractions every 7–10 min. She is a smoker with chronic hypertension. She has had no prenatal care. On examination her fundal height is 35 cm. Her previous pregnancy ended with spontaneous vaginal delivery at 30 weeks' gestation.

OB TRIAD

Preterm Labor

- Pregnancy 20–36 weeks
- ≥ 3 contractions in 30 min
- Dilated ≥ 2 cm or changing

Preterm delivery is the most common cause of perinatal morbidity and mortality. Overall, 12% of pregnancies deliver prematurely. Many patients will have preterm contractions but not be in preterm labor.

Preterm delivery **categories** include:

- **Extreme** preterm: < 28 weeks
- **Very** preterm: < 32 weeks
- **Moderate** preterm: 32–33 6/7 weeks
- **Late** preterm: 34–36 6/7 weeks

Risk Factors.

- **Most common:** prior preterm birth (PTB), short transvaginal (TV) cervical length (< 25 mm), PROM, multiple gestation, uterine anomaly
- Others: low maternal pre-pregnancy weight, smoking, substance abuse, and short inter-pregnancy interval (< 18 months)

Hazards of PTB include neonatal death, respiratory distress syndrome (RDS), patent ductus arteriosus (PDA), intraventricular hemorrhage (IVH), necrotizing

enterocolitis (NEC), retinopathy of prematurity (ROP), bronchopulmonary dysplasia (BPD), and cerebral palsy (CP).

		Short Cervix	
		No	Yes
Previous Preterm Birth	No	Nothing needed	Progesterone: vaginal daily suppositories
	Yes	17-OH-progesterone: IM weekly	17-OH-progesterone + cerclage

Used with permission: Elmar Sakala, MD

Figure I-8-3. Risk Factors and Interventions to Prevent Preterm Birth

PREVENTION OF PRETERM BIRTH

High-Yield 

All pregnant women should be screened for history of previous PTB on first prenatal visit and cervical length by sonogram prior to 24 weeks.

Interventions to prevent preterm delivery include the following:

- If cervical length >25 mm with prior spontaneous PTB: weekly IM 17-hydroxy progesterone caproate (17-OH-P)
- If cervical length <25 mm before 24 weeks with prior PTB: weekly IM 17-OH-P plus cervical cerclage placement
- If cervical length <20 mm before 24 weeks but no prior PTB: daily vaginal progesterone

No interventions are shown to have any benefit in cases of twin pregnancy.

DIAGNOSIS OF PRETERM LABOR

High-Yield

Symptoms of preterm labor include lower abdominal pain/pressure, lower back pain, increased vaginal discharge, or bloody show. Particularly in primigravidas, symptoms may be present for a number of hours to days but are not recognized as contractions by the patient.

Criteria that need to be met to make a diagnosis include:

- **Gestational age:** >20 weeks but <37 weeks
- **Uterine contractions:** at least 3 contractions in 30 minutes
- **Cervical exam:** serial examinations show a change in dilation or effacement, or a single examination shows cervical dilation >2 cm

Fetal fibronectin (fFN) is a protein matrix produced by fetal cells which acts as a biological glue, binding the trophoblast to the maternal decidua. It “leaks” into the vagina if PTB is likely and can be measured with a rapid test using a vaginal swab.

- Prerequisites for testing: gestation 22–35 weeks, cervical dilation <3 cm, and membranes intact
- Interpretation: main value of test is a negative, since chance of PTB in the next 2 weeks is <1%; with a positive result, likelihood of PTB is 50%

There are conditions under which stopping labor is either dangerous for the mother and baby or futile (makes no difference in outcome). Examples include the following:

- **Obstetric:** severe abruptio placentae, ruptured membranes, chorioamnionitis
- **Fetal:** lethal anomaly (anencephaly, renal agenesis), fetal demise or jeopardy (repetitive late decelerations)
- **Maternal:** eclampsia, severe preeclampsia, advanced cervical dilation

INTERVENTIONS TO DECREASE PERINATAL M&M

High-Yield

- **Intravenous magnesium sulfate for fetal neuroprotection:** Maternal IV MgSO₄ may reduce the severity and risk of cerebral palsy in surviving very preterm neonates.

Start infusion if PTB is anticipated <32 weeks gestation regardless of anticipated route of delivery.

It takes 4 hours of infusion to achieve steady state of Mg in the fetus.

- **Antenatal corticosteroid therapy for stimulation of pulmonary surfactant:** A single course of corticosteroids is recommended for pregnant women with gestational age 23–34 weeks of gestation who are at risk of preterm delivery within 7 days. Use in pregnancies 34–37 weeks is controversial.

A complete course is either 2 IM 12 mg doses of betamethasone given 24 hours apart or 4 IM 6 mg doses of dexamethasone given 12 hours apart.

Neonates whose mothers receive antenatal corticosteroids have significantly lower severity, frequency, or both of respiratory distress syndrome, intracranial hemorrhage, necrotizing enterocolitis and death.

OB TRIAD

Beta Agonists

- Preterm labor tocolysis
- Hypokalemia
- Hyperglycemia

OB TRIAD

Calcium Channel Blocker

- Preterm labor tocolysis
- Hypotension
- Myocardial depression

- **Tocolytic agents.** Parenteral agents may prolong pregnancy, but for no more than 72 h. This does provide a window of time for (1) administration of maternal IM betamethasone to enhance fetal pulmonary surfactant and (2) transportation of mother and fetus in utero to a facility with neonatal intensive care. Oral tocolytic agents are no more effective than placebo.

Magnesium sulfate is a competitive inhibitor of calcium. Clinical monitoring is based on decreasing but maintaining detectable deep tendon reflexes. Side effects include muscle weakness, respiratory depression, and pulmonary edema. Magnesium overdose is treated with IV calcium gluconate. Contraindications include renal insufficiency and myasthenia gravis.

β -adrenergic agonists (e.g., terbutaline). Tocolytic effect depends on the β_2 -adrenergic receptor myometrial activity. Side effects include hypertension, tachycardia, and possible hyperglycemia, hypokalemia, and pulmonary edema. Contraindications include cardiac disease, diabetes mellitus, uncontrolled hyperthyroidism.

Calcium-channel blockers (e.g., nifedipine) decrease intracellular calcium. Side effects include tachycardia, hypotension, and myocardial depression. Contraindications include hypotension.

Prostaglandin synthetase inhibitors (e.g., indomethacin) decrease smooth muscle contractility by decreasing prostaglandin production. Side effects include oligohydramnios, in utero ductus arteriosus closure, and neonatal necrotizing enterocolitis. Contraindications include gestational age ≥ 32 weeks.

OB TRIAD

Indomethacin

- Preterm labor tocolysis
- Oligohydramnios
- PDA closure in utero

MANAGEMENT OF PRETERM LABOR

High-Yield

Management of preterm labor involves several steps.

Step 1: Confirm labor using the three criteria listed earlier—gestational age, contraction frequency, cervical exam.

Step 2: Rule out contraindications to tocolysis. Do not try to prolong pregnancy if obstetric, fetal, maternal complications are present.

Step 3: Start IV MgSO₄ if <32 weeks for fetal neuroprotection of cerebral palsy. Administer at least four hours before anticipated birth.

Step 4: Administer IM betamethasone if <34 weeks to stimulate fetal type II pneumocyte surfactant production. A 48-hr course is needed for full effect to take place.

Step 5: Start tocolytic therapy if <34 weeks to prolong pregnancy to allow for antenatal steroid effect. There is no benefit exceeding 48 hours. **MgSO₄**, **terbutaline**, or **nifedipine** can be used up to 34 weeks. **Indomethacin** should not be used after 32 weeks due to concerns regarding in-utero closure of the PDA.

Step 6: Start IV penicillin G if <36 weeks for GBS sepsis prophylaxis (use vancomycin if allergic to penicillin G). First obtain recto-vaginal cultures.



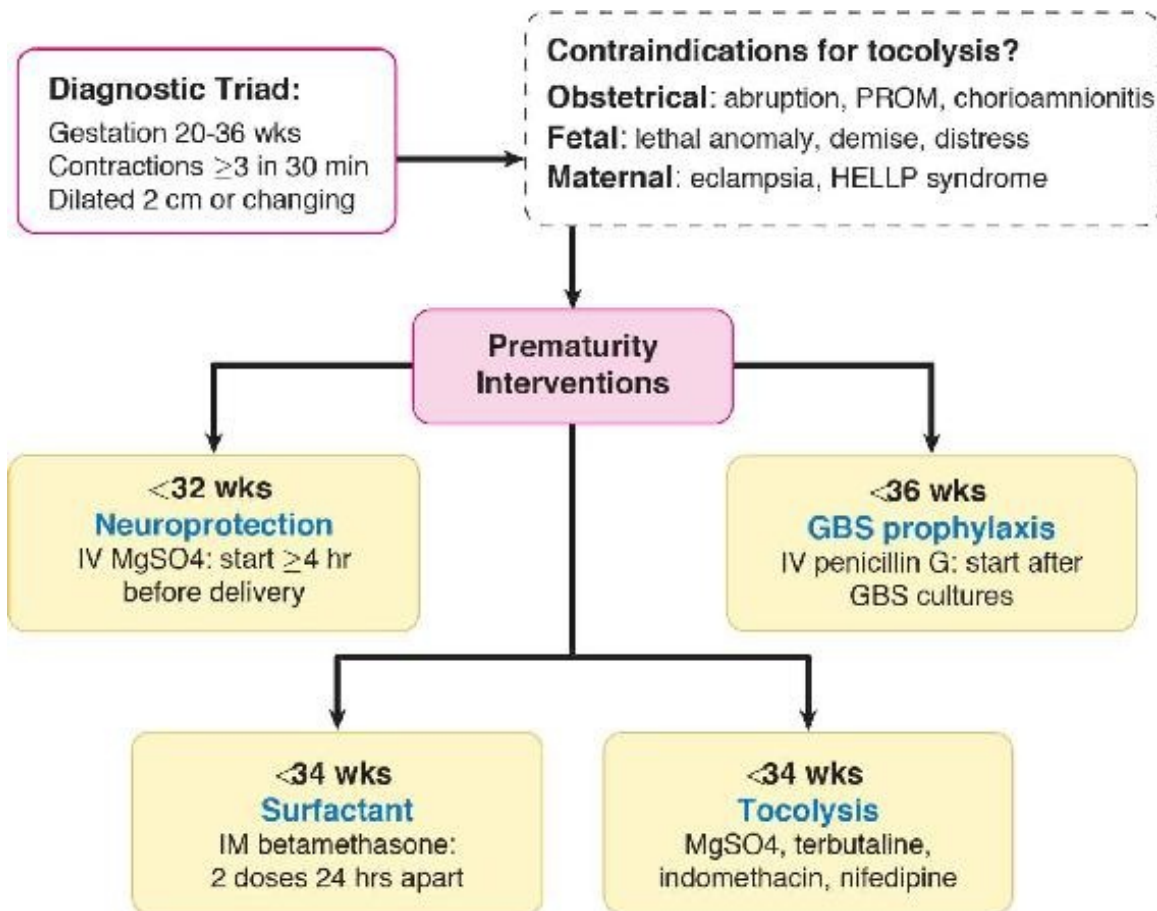

Used with permission: Elmar Sakala, MD

Figure I-8-4. Diagnosis and Management for Preterm Birth

PREMATURE RUPTURE OF MEMBRANES

A 22-year-old primigravida at 33 weeks' gestation comes to the birthing unit stating that 2 h ago she had a gush of fluid from her vagina. She denies vaginal bleeding or uterine contractions. Her perineum appears moist to gross inspection. On examination her temperature is 38.9 C (102 F).

OB TRIAD

Ruptured Membranes

- Posterior fornix **pooling**
- Fluid is nitrazine (phenolphthazine) (+)
- Glass slide drying: fern (+)

Premature rupture of membranes (PROM) is rupture of the fetal membranes before the onset of labor, whether at term or preterm.

Risk Factors. Ascending infection from the lower genital tract is the most common risk factor for PROM. Other risk factors are local membrane defects and cigarette smoking.

Clinical Presentation. Typical history is a sudden gush of copious vaginal fluid. On external examination, clear fluid is flowing out of the vagina. Oligohydramnios is seen on ultrasound examination.

Diagnosis is made by **sterile speculum examination** meeting the following criteria:

- **Pooling positive:** clear, watery amniotic fluid is seen in the posterior vaginal fornix
- **Nitrazine positive:** the fluid turns pH-sensitive paper blue
- **Fern positive:** the fluid displays a ferning pattern when allowed to air dry on a microscope glass slide

Chorioamnionitis is diagnosed **clinically** with the following criteria: maternal fever plus uterine tenderness in the presence of confirmed PROM in the absence of a URI or UTI.



With permission, Australian Society of Cytology Inc., cytology-asc.com

Figure I-8-5. Ferning Pattern of Amniotic Fluid

Management

OB TRIAD

Chorioamnionitis

- Ruptured membranes
- Maternal fever
- No UTI or URI

- If **uterine contractions** occur, tocolysis is contraindicated.
- If **chorioamnionitis** is present, obtain cervical cultures, start broad-spectrum therapeutic IV antibiotics, and initiate prompt delivery.
- If **no infection** is present, management will be based on gestational age as follows:

Before viability (<23 weeks), outcome is dismal. Either induce labor or manage patient with bed rest at home. Risk of fetal pulmonary hypoplasia is high.

With preterm viability (23 0/7–33 6/7 weeks), conservative management. Hospitalize the patient at bed rest, administer IM betamethasone to enhance fetal lung maturity if <34 weeks, obtain cervical cultures, and start a 7-day course of prophylactic ampicillin and erythromycin.

At term (≥34 weeks), initiate prompt delivery. If vaginal delivery is expected, use oxytocin or prostaglandins as indicated. Otherwise, perform cesarean delivery.

If Fetus Remains In Utero

Neonatal conditions

- Infection and sepsis
- Deformations

If Preterm Delivery Occurs

Neonatal conditions

- Respiratory distress syndrome (most common)
- Patent ductus arteriosus

<ul style="list-style-type: none"> • Umbilical cord compression • Pulmonary hypoplasia 	<ul style="list-style-type: none"> • Intraventricular hemorrhage • Necrotizing enterocolitis • Retinopathy of prematurity • Bronchopulmonary dysplasia • Cerebral palsy
Maternal conditions <ul style="list-style-type: none"> • Chorioamnionitis, sepsis • Deep venous thrombosis (DVT) • Psychosocial separation 	

Table I-8-3. Hazards Associated with PROM



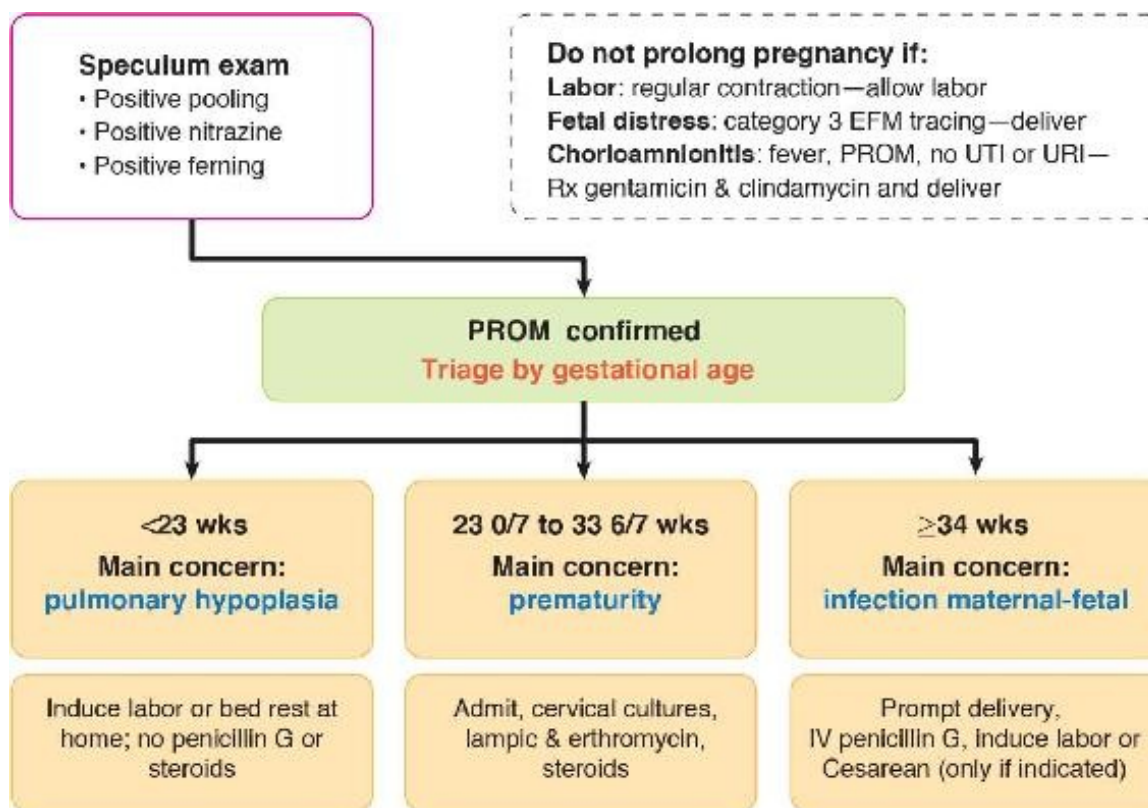

Used with permission: Elmar Sakala, MD

Figure I-8-6. Diagnosis and Management for Premature Rupture Membranes

POST-TERM PREGNANCY

A 21-year-old primigravida at 42 weeks' gestation by dates comes to the outpatient prenatal clinic. She has been seen for prenatal care since 12 weeks' gestation, confirmed by an early sonogram. She states that fetal movements have been decreasing. Fundal height measurement is 42 cm. Her cervix is long, closed, posterior, and firm. Nonstress test is reactive, but amniotic fluid index is 4 cm.

The most precise definition of post-term pregnancy is pregnancy that continues for ≥ 40 weeks or ≥ 280 days postconception (6% of all pregnancies). Because the date of conception is infrequently known, a practical definition is **pregnancy that continues ≥ 42 weeks or ≥ 294 days after the first day of the last menstrual period.**

- Generally, 50% of patients deliver by 40 weeks, 75% by 41 weeks, and 90% by 42 weeks.
- These statistics assume ovulation occurred on day 14 of a 28-day menstrual cycle (because up to 50% of patients have cycles longer than 28 days, these numbers are probably overstated).

The most common cause of true postdates cases are idiopathic (no known cause). It does occur more commonly in young primigravidas and rarely with placental sulfatase deficiency. Pregnancies with anencephalic fetuses are the longest pregnancies reported.



Used with permission: Elmar Sakala, MD

Figure I-8-7. Four Categories of Term Pregnancy

With post-term pregnancy, perinatal mortality is increased two- to threefold. This is a direct result of changes on placental function over time.

- **Macrosomia syndrome.** In most patients, **placental function continues** providing nutritional substrates and gas exchange to the fetus, resulting in a healthy but large fetus. **Cesarean rate is increased** owing to prolonged or arrested labor. Shoulder dystocia is more common with risks of fetal hypoxemia and brachial plexus injury.
- **Dysmaturity syndrome.** In a minority of patients, **placental function declines** as infarction and aging leads to placental scarring and loss of subcutaneous tissue. This reduction of metabolic and respiratory support to the fetus can lead to the asphyxia that is responsible for the increased perinatal morbidity and mortality. **Cesarean rate is increased** owing to nonreassuring fetal heart rate patterns. Oligohydramnios results in umbilical cord compression. Hypoxia results in acidosis and in utero meconium passage.

Management is based on two factors.

- **Confidence in dates.** Identify how much confidence can be placed on the gestational age being truly >42 weeks.
- **Favorableness of the cervix.** Assess the likelihood of successful induction of labor by assessing cervical dilation, effacement, position, consistency, and station. The **Bishop score** is a numerical expression of how favorable the cervix is and the likelihood of successful labor induction.

A **favorable or ripe cervix** is dilated, effaced, soft, and anterior. A Bishop score ≥ 8 is an accurate predictor of successful vaginal delivery with induction of labor.

An **unfavorable cervix** is closed, uneffaced, firm, and posterior. A Bishop score ≤ 5 is a predictor of unsuccessful vaginal delivery with induction of labor.

Parameter\Score	0	1	2	3
Position	Posterior	Intermediate	Anterior	-
Consistency	Firm	Intermediate	Soft	-
Effacement	0–30%	31–50%	51–80%	>80%
Dilation	0 cm	1–2 cm	3–4 cm	>5 cm
Fetal station	–3	–2	–1, 0	+1,+2

Table I-8-4. Bishop Scoring Method

Patients can be classified into three groups.

- **Dates sure, favorable cervix.** Management is aggressive. There is no benefit to the fetus or mother in continuing the pregnancy. Induce labor with IV oxytocin and artificial rupture of membranes.
- **Dates sure, unfavorable cervix.** Management is controversial. Management could be aggressive, with mechanical cervical ripening using a Foley balloon

catheter placed through the cervical canal, or with oral/vaginal/cervical prostaglandin to soften the cervix. Either method is followed by IV oxytocin.

- **Dates unsure.** Management is conservative. Perform twice weekly NSTs and AFI to ensure fetal well-being and await spontaneous labor. If fetal jeopardy is identified, delivery should be expedited.

Maintained	Deteriorates
Macrosomia (80%)	Dysmaturity (20%)
Difficult labor and delivery	Placental insufficiency
↑ C section (forceps, vacuum extractor, shoulder dystocia, birth trauma)	↑ C section (acidosis, meconium aspiration, oxygen deprivation)

Table I-8-5. Placental Function in Post-term Pregnancy

Management of Meconium. Previous recommendations to prevent meconium aspiration syndrome (MAS) included:

- **In labor,** amnioinfusion (with saline infused through an intrauterine catheter) to dilute meconium and provide a fluid cushion to prevent umbilical cord compression.
- **After the head is delivered,** suction the fetal nose and pharynx to remove any upper airway meconium.
- **After the body is delivered,** visualize the vocal cords with a laryngoscope to remove meconium below the vocal cords.

Newer recommendations (American Heart Association, American Academy of Pediatrics):

- **Amnioinfusion** may be helpful to prevent umbilical cord compression; okay

to perform it.

- **Suctioning of fetal nose and pharynx** makes no difference in preventing MAS; do not routinely perform.
- **Laryngoscopic visualization** of vocal cords is only indicated if the neonate is depressed; perform selectively.



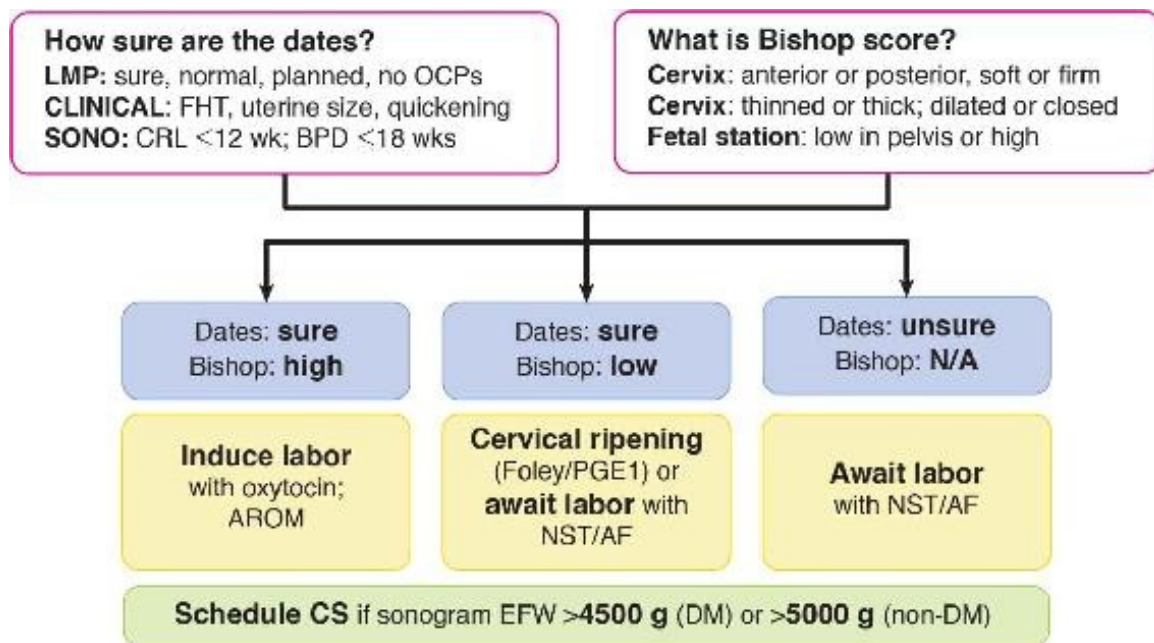

Used with permission: Elmar Sakala, MD

Figure I-8-8. Diagnosis and Management for Post-Dates Pregnancy

INTENSIVE COMPLICATIONS

LEARNING OBJECTIVES

- Differentiate between gestational hypertension, preeclampsia, eclampsia, and chronic hypertension with or without superimposed preeclampsia
 - Describe the diagnosis, management, and complications of hypertensive syndromes in pregnancy
 - Answer questions about HELLP syndrome
-

HYPERTENSION IN PREGNANCY

Systolic and diastolic BP both decline early in the first trimester, reaching a nadir by 24–28 weeks; then they gradually rise toward term but never return quite to prepregnancy baseline.

- Diastolic falls more than systolic, as much as 15 mm Hg.
- **Arterial BP is never normally elevated in pregnancy.**

GESTATIONAL HYPERTENSION

A 19-year-old primigravida is seen in the outpatient prenatal clinic for routine visit. She is at 32 weeks' gestation, confirmed by first trimester sonogram. She has no complaints. She denies headache, epigastric pain, or visual disturbances. She has gained 2 pounds since her last visit two weeks ago. On examination her blood pressure is 155/95 mm Hg, which is persistent on repeat check 10 minutes later. She has only trace pedal edema. A spot urine dipstick is negative.

OB TRIAD

Gestational Hypertension

- Pregnancy >20 wk
- Sustained HTN
- No proteinuria

Gestational hypertension is diagnosed with **sustained** elevation of BP $\geq 140/90$ mm Hg after 20 weeks of pregnancy **without** proteinuria. BP returns to normal baseline postpartum.

No symptoms of preeclampsia are seen, e.g., headache, epigastric pain, visual disturbances. Physical findings are unremarkable for pregnancy. **Lab tests are unremarkable for pregnancy.** Proteinuria is absent.

Preeclampsia should always be ruled out.

Diagnosis is made with sustained elevation of BP $> 140/90$ mm Hg without proteinuria (key finding).

Management. Conservative outpatient management with close observation since 30% of patients will develop preeclampsia. Appropriate lab testing should be performed to rule out preeclampsia, e.g., urine protein, hemoconcentration assessment. Deliver by 40 weeks.

PREECLAMPSIA

A 21-year-old primigravida without severe features is seen in the outpatient prenatal clinic for routine visit. She is at 32 weeks' gestation, confirmed by first trimester sonogram. She denies headache, epigastric pain, or visual disturbances. She has gained 10 pounds since her last visit two weeks ago. On examination her BP is 155/95 mm Hg and it remains unchanged on repeat check in 15 min. She has 2+ pedal edema, and her fingers appear swollen. A spot urine dipstick shows 2+ protein.

OB TRIAD

Preeclampsia

- Pregnancy >20 wk
- Sustained HTN (>140/90 mm Hg)
- Proteinuria (≥ 300 mg/24 h)

Preeclampsia is **sustained BP** elevation in pregnancy **after 20 weeks'** gestation in the absence of preexisting hypertension.

Pathophysiology involves **diffuse vasospasm** caused by (1) loss of the normal pregnancy-related refractoriness to vasoactive substances such as angiotensin and (2) relative or absolute changes in the following **prostaglandin** substances:

- Increases in the vasoconstrictor thromboxane
- Decreases in the potent vasodilator **prostacyclin**

This vasospasm contributes to intravascular volume constriction and decreased perfusion of most organs including uteroplacental unit, kidneys, liver, brain, and heart. Decreased renal blood flow leads to decreased clearance of body metabolic wastes. Capillary injury leads to loss of intravascular volume into the interstitial space and subsequent edema.

In preeclampsia *without* severe features, the symptoms and physical findings (if present) are generally related to excess weight gain and fluid retention. The presence of new onset of persistent headache, epigastric pain, or visual disturbances would move the diagnosis from preeclampsia without severe features to preeclampsia *with* severe features.

Differential Diagnosis. Chronic hypertension should always be ruled out.

Diagnosis is made with the **diagnostic dyad**, as there are no pathognomic tests:

- **Sustained BP elevation** of $\geq 140/90$ mm Hg
- **Proteinuria** of ≥ 300 mg on a 24 h urine collection or protein/creatinine ratio of ≥ 0.3

Risk Factors. Preeclampsia is found 8 times more frequently in **primiparas**.

Other risk factors are multiple gestation, hydatidiform mole, diabetes mellitus, age extremes, chronic hypertension, and chronic renal disease.

Lab abnormalities include the following: Evidence of **hemoconcentration** is shown by elevation of hemoglobin, hematocrit, blood urea nitrogen (BUN), serum creatinine, and serum uric acid. **Proteinuria** is present (described under diagnostic criteria). Evidence of disseminated intravascular coagulation (**DIC**) or liver enzyme elevation would move the diagnosis from preeclampsia without severe features to preeclampsia with severe features.

Management. The only definitive cure is delivery and removal of all fetal-placental tissue. However, delivery may be deferred in preeclampsia without severe features to minimize neonatal complications of prematurity. Management is based on gestational age.

- **Conservative management.** Before 37 weeks' gestation as long as mother and fetus are stable, mild preeclampsia is managed in the hospital or as outpatient, watching for possible progression to severe preeclampsia. No antihypertensive agents or MgSO_4 are used.
- **Delivery.** At ≥ 37 weeks' gestation, delivery is indicated with dilute IV

oxytocin induction of labor and continuous infusion of IV MgSO_4 to prevent eclamptic seizures.

Complications can include progression from preeclampsia without severe features to preeclampsia with severe features.

PREECLAMPSIA WITH SEVERE FEATURES

A 21-year-old primigravida is seen in the outpatient prenatal clinic for a routine visit. She is at 32 weeks' gestation, confirmed by first trimester sonogram. For the past 24 h she had experienced severe, unremitting occipital headache and mid-epigastric pain not relieved by acetaminophen, and she has also seen light flashes and spots in her vision. She has gained 10 pounds since her last visit two weeks ago. On examination her BP is 165/115mm Hg. She has 2+ pedal edema, and her fingers appear swollen. Fundal height is 29 cm. Fetal heart tones are regular at 145 beats/min. A spot urine dipstick shows 4+ protein.

NOTE

Preeclampsia with severe features has many presentations.

NOTE

Quantification of proteinuria (e.g., ≥ 5 g on a 24 h urine collection) is no longer used as a finding indicating a severe feature of preeclampsia. Proteinuria may even be absent, yet the diagnosis still can be made if there is new onset of hypertension with evidence of maternal jeopardy.

OB TRIAD

Preeclampsia with Severe Features

- Pregnancy >20 wk
- Sustained HTN (>140/90 mm Hg)
- Headache or epigastric pain or visual changes
- Pregnancy >20 wk
- Sustained HTN (>140/90 mm Hg)
- DIC or ↑ liver enzymes or pulmonary edema

The pathophysiology of preeclampsia with severe features is the same as preeclampsia, but involves **severe diffuse vasospasm** and **more intense capillary injury** to where the ischemia demonstrates itself in overt, usually multiorgan system injury. Characteristic presenting symptoms include presence of new onset of persistent headache, epigastric pain, or visual disturbances.

Diagnosis is made in the presence of (at least) mild elevation of BP and mild proteinuria plus any one of the following:

- **Sustained BP** elevation of $\geq 160/110$
- **Evidence of maternal jeopardy:** may include symptoms (headache, epigastric pain, visual changes), thrombocytopenia (platelet count $< 100,000/\text{mL}$), doubling of liver transaminases, pulmonary edema, serum creatinine $> 1.1 \text{ mg/dL}$, or doubling of serum creatinine
- Possible **edema**

Risk factors are the same as preeclampsia, with the addition of diseases with small vessel disease such as systemic lupus and longstanding overt diabetes.

Lab abnormalities include the following: Evidence of **hemoconcentration** will be more severe. Proteinuria is described under diagnostic tests. Evidence of DIC and hepatocellular injury is characteristic of severe preeclampsia.

Management. Aggressive prompt delivery is indicated for preeclampsia with severe features at any gestational age with evidence of maternal jeopardy or fetal jeopardy. Main goals are seizure prevention and BP control.

NOTE

Because IUGR is managed similarly with and without preeclampsia, it has been removed as a finding indicating a severe feature of preeclampsia.

- **Administer IV MgSO₄** to prevent convulsions. Give a 5 g loading dose, then continue maintenance infusion of 2 g/h. Continue IV MgSO₄ for 24 hours after delivery.
- **Lower BP** to diastolic values 90–100 mm Hg with IV hydralazine and/or labetalol. More aggressive BP control may jeopardize uteroplacental fetal perfusion.
- **Attempt vaginal delivery** with IV oxytocin infusion if mother and fetus are stable.
- Cesarean section is only for obstetric indications.

Conservative inpatient management may rarely be attempted in absence of maternal and fetal jeopardy with gestational age 26–34 weeks if BP can be brought <160/110 mm Hg. This should take place in an intensive care, tertiary-care setting. Continuous IV MgSO₄ should be administered, and maternal betamethasone should be given to enhance fetal lung maturity.

Complications can include progression from preeclampsia with severe features to eclampsia.

ECLAMPSIA

A 21-year-old primigravida is brought to the emergency department after suffering from a generalized tonic-clonic seizure at 32 weeks' gestation. The seizure was preceded by a severe headache. She lost control of her bowels and bladder. She has gained 10 pounds since her last prenatal visit two weeks ago. On examination she is unresponsive and in a postictal state. BP is 185/115mm Hg and spot urine dipstick shows 4+ protein.

Eclampsia is the presence of **unexplained generalized seizures** in a hypertensive, proteinuric pregnant woman in the last half of pregnancy. Pathophysiology is **severe diffuse cerebral vasospasm** resulting in cerebral perfusion deficits and cerebral edema.

In addition to those presenting symptoms of mild and severe preeclampsia, the most significant finding is **unexplained tonic-clonic seizures**.

Lab abnormalities are the same as those found with mild and severe preeclampsia.

Diagnosis is made clinically with unexplained generalized seizures occurring in a hypertensive, proteinuric pregnant woman in the last half of pregnancy.

Risk factors are the same as in preeclampsia. A primary seizure disorder does not predispose to eclampsia.

Management. The first step is to protect the mother's airway and tongue.

- **Administer MgSO₄** with an IV bolus of 5 g to stop seizures, continuing maintenance infusion rate of 2 g/h. Continue IV MgSO₄ for 24 hours after delivery.
- **Aggressive prompt delivery** is indicated for eclampsia at any gestational age after stabilization of the mother and the fetus. Attempt vaginal delivery with IV oxytocin infusion if mother and fetus are stable.
- **Lower diastolic BP** between 90–100 mm Hg with IV hydralazine and/or labetalol.

Complications can include intracerebral hemorrhage, with possible death.

	Preeclampsia without Severe Features	Preeclampsia with Severe Features	Eclampsia
Symptoms	None	Headache or epigastric pain or visual changes	Unexplained convulsions
Sustained ↑ blood pressure	>140/90 mm Hg <160/110 mm Hg	At least >140/90 mm Hg (if other findings) or >160/110 mm Hg	At least >140/90 mm Hg
Laboratory tests	Hemoconcentration >300 mg proteinuria in 24 hrs No DIC, normal liver function tests	Hemoconcentration, or DIC, or ↑ liver function tests	Hemoconcentration At least 1-2 + proteinuria
Other findings	None	Pulmonary edema	May or may not be present
Management	<36 wk: observe in hospital, no MgSO ₄ , or blood pressure meds ≥36 wks: prompt delivery	MgSO ₄ : <u>prevent</u> or <u>treat</u> convulsions Lower diastolic, BP to 90–100 mm Hg Prompt delivery: not necessarily Cesarean section	

Table I-9-1. Preeclampsia–Eclampsia Spectrum

CHRONIC HYPERTENSION WITH OR WITHOUT SUPERIMPOSED PREECLAMPSIA

A 35-year-old multigravida is seen in the outpatient prenatal clinic for her first prenatal visit. She is at 12 weeks' gestation with a BP of 155/95 mm Hg. Chronic hypertension was diagnosed five years ago for which she has been treated with oral nifedipine. A spot urine dipstick protein is 2+. A recent 24 h urine collection showed 1.2 g of protein and a creatinine clearance of 85 ml/min. Serum creatinine is 1.2 mg/dl. She has no complaints of headache or visual changes.

OB TRIAD

Chronic HTN

- Pregnancy <20 wk or prepregnancy
- Sustained HTN (>140/90 mm Hg)
- +/- proteinuria

Pathophysiology is **vasospasm** causing **decreased end-organ perfusion**, resulting in injury and damage. The acute problems arise from excessive systolic pressures, whereas the long-term problems arise from excessive diastolic pressures. **Diagnosis** of chronic HTN is made when BP $\geq 140/90$ mm Hg with onset before the pregnancy or before 20 weeks' gestation.

Risk Factors. Most chronic hypertension (HTN) is **idiopathic** without specific antecedents. Risk factors are obesity, advanced maternal age, positive family history, renal disease, diabetes, and systemic lupus erythematosus.

Pregnancy prognosis with **chronic HTN** is as follows:

- **Good:** Favorable maternal and neonatal outcome is found when BP 140/90–179/109 mm Hg and no evidence of end-organ damage.
- **Poor:** Pregnancy complications are more common in patients with severe HTN with the following end-organ damage: cardiac, renal, and retinal.

Renal disease: pregnancy loss rates increase significantly if serum creatinine value >1.4 mg/dL

Retinopathy: longstanding HTN is associated with retinal vascular changes including hemorrhages, exudates, and narrowing

Left ventricular hypertrophy: seen mostly in women with prolonged

BP values >180/110 mm Hg

- **Worst:** Tenfold higher fetal loss rate if uncontrolled HTN (before conception or early in pregnancy) and chronic HTN with superimposed preeclampsia.

OB TRIAD

Chronic HTN with Superimposed Preeclampsia

- Chronic HTN
- Worsening BP
- Worsening proteinuria

Pregnancy prognosis with **chronic HTN with superimposed preeclampsia** (25% of patients with chronic HTN) is as follows:

- Risk factors include renal insufficiency, HTN for previous 4+ years, and HTN in a previous pregnancy.
- Adverse pregnancy outcomes for both mother and baby are markedly increased. Abruption placentae incidence is markedly increased.
- Diagnosis is made on the basis of established chronic HTN along with any of the following: documented **rising BP values**, demonstrated **worsening proteinuria**, or evidence of **maternal jeopardy** (headache, epigastric pain, visual changes, thrombocytopenia [platelet count <100,000/mL], elevated liver enzymes, pulmonary edema, oliguria [<750 mL/24 h], or cyanosis). Edema may or may not be seen.

Lab abnormalities include the following:

- Mild HTN and no end-organ involvement have normal lab tests, whereas those with renal disease may have evidence of decreased renal function including proteinuria, lowered creatinine clearance, and elevated BUN,

creatinine, and uric acid.

- Chronic HTN patients have a spectrum of etiologies and disease severity.

Antihypertensive drug therapy issues include the following:

- **Discontinuing medications** may be done in patients with mild-to-moderate HTN caused by the normal decrease in BP that occurs in pregnancy. Pharmacologic treatment in patients with diastolic BP <90 mm Hg or systolic BP <140 mm Hg does not improve either maternal or fetal outcome.
- **Maintaining medications** may be necessary in patients with severe HTN. The drug of choice is methyl-dopa because of extensive experience and documented fetal safety but labetalol and atenolol are acceptable alternatives. However, β -blocking agents are associated with intrauterine growth retardation (IUGR).
- **“Never use” medications:** Angiotensin-converting enzyme inhibitors are contraindicated in pregnancy, as they have been associated with fetal hypocalvaria, renal failure, oligohydramnios, and death. **Diuretics** should not be initiated during pregnancy owing to possible adverse fetal effects of associated plasma volume reduction.
- **BP target range.** Reduction of BP to normal levels in pregnancy may jeopardize uteroplacental blood flow. Maintain diastolic values between **90–100 mm Hg**.

Management. Conservative outpatient management for uncomplicated mild-to-moderate chronic HTN.

Stop drug therapy. Attempt discontinuation of antihypertensive agents. Follow guideline outlined.

- **Serial sonograms** and antenatal testing are appropriate after 30 weeks’

gestation to monitor for increased risk of IUGR.

- **Serial BP and urine protein** assessment is indicated for early identification of superimposed preeclampsia.
- **Induce labor at 39 weeks** if the cervix is favorable.

Aggressive prompt delivery for chronic HTN with superimposed preeclampsia at any gestational age.

- Administer IV **MgSO₄** to prevent convulsions. Continue IV MgSO₄ for 24 hours after delivery.
- **Keep diastolic BP** between 90 and 100 mm Hg with IV hydralazine and/or labetalol.
- Attempt **vaginal delivery** with IV oxytocin infusion if mother and fetus are stable.

Complications can include progression from chronic HTN to superimposed preeclampsia, which can lead to maternal and fetal death.

HELLP SYNDROME

A 32-year-old multigravida is at 32 weeks' gestation. At a routine prenatal visit her BP was noted to be 160/105 mm Hg. Previous BP readings were normal. Preeclampsia workup was begun and revealed the following: elevated total bilirubin, lactate dehydrogenase, alanine aminotransferase, and aspartate aminotransferase, as well as platelet count of 85,000. She has no complaints of headache or visual changes.

OB TRIAD

HELLP Syndrome

- Hemolysis
- ↑ liver enzymes
- ↓ platelets

HELLP syndrome occurs in 5–10% of preeclamptic patients and is characterized by hemolysis (**H**), elevated liver enzymes (**EL**), and low platelets (**LP**). It can be confused with thrombotic thrombocytopenic purpura and hemolytic uremic syndrome. HTN, although frequently seen, is not always present.

Risk Factors. HELLP syndrome occurs two times as often in multigravidas as primigravidas.

Management. Prompt delivery at any gestational age. Use of maternal **corticosteroids** may enhance postpartum normalization of liver enzymes and platelet count. Complicating conditions associated with HELLP include DIC, abruptio placentae, fetal demise, ascites, and hepatic rupture.

MEDICAL COMPLICATIONS IN PREGNANCY

LEARNING OBJECTIVES

- Describe the risks and special management of co-occurring medical conditions in pregnancy, including seizure disorders, DM, anemia, thyroid disease, cardiac disease, and liver disease
 - Manage common infections occurring in pregnancy including urinary tract infections, pyelonephritis, cystitis, bacteriuria, and asymptomatic bacteriuria
 - Give an overview of diagnosis and management of thrombophilias and antiphospholipid syndrome
-

CARDIAC DISEASE

A 30-year-old multigravida with a childhood history of rheumatic fever has echocardiography-diagnosed mitral stenosis. She is now at 20 weeks' gestation and has no symptoms at rest but has mild shortness of breath and dyspnea with activity. On examination she has a diastolic murmur.

Cardiac disease includes general types of heart disease.

- **Coronary heart disease** (rarely found in women of childbearing age). Adverse consequences of hypoxic heart disease include miscarriage, fetal death, preterm delivery, and increased perinatal morbidity and mortality.
- **Rheumatic heart disease** (most common **acquired lesion** in pregnancy). The most common rheumatic heart disease is mitral stenosis. With severe stenosis (mitral valve area $<2 \text{ cm}^2$), the main problem is **inadequate diastolic flow** from the left atrium to the left ventricle. Obstruction to left ventricular filling may lead to left atrial enlargement, pulmonary congestion, atrial fibrillation, and subacute bacterial endocarditis (SBE) with valvular vegetations causing thromboemboli. Tachycardia and increased plasma volume, which are normal changes of pregnancy, will only exacerbate these problems. Treatment includes minimizing tachycardia and excessive intravascular volume. Balloon valvuloplasty may need to be performed as a last resort.
- **Congenital heart disease** (most common **congenital lesions** are atrial and ventricular septal defects [ASDs/VSDs]). The **most common cyanotic** congenital heart disease in pregnancy is tetralogy of Fallot. ASDs and VSDs are tolerated well with pregnancy, as are any regurgitation lesions.

Signs of heart disease include the following:

- Any diastolic or continuous heart murmur
- Any systolic murmur associated with a thrill
- Any severe arrhythmias
- Unequivocal cardiac enlargement

MATERNAL MORTALITY RISK

- **Low maternal mortality** (<1% risk of death): ASD, VSD, patent ductus arteriosus (PDA), minimal mitral stenosis, porcine heart valve, and corrected tetralogy of Fallot.
- **Intermediate maternal mortality** (5–15% risk of death): mitral stenosis with atrial fibrillation, artificial heart valve, uncorrected tetralogy of Fallot, and Marfan syndrome with normal aortic root diameter.
- **High maternal mortality** (25–50% risk of death): pulmonary hypertension, Eisenmenger's syndrome, Marfan syndrome with aortic root >40 mm diameter, and peripartum cardiomyopathy.

UNIQUE HIGH-RISK CONDITIONS

High-Yield

- **Eisenmenger syndrome** is characterized by pulmonary hypertension and a bidirectional intra-cardiac shunt. The normal decrease in systemic vascular resistance (SVR) in pregnancy places the patient at risk for having the pulmonary vascular resistance (PVR) exceed the SVR. When this develops, the path of least resistance for blood from the right heart is to bypass the pulmonary circulation across the shunt. This results in the left heart pumping unoxygenated blood into the systemic circulation, resulting in a 50% mortality risk. Management is by avoiding hypotension.
- **Marfan syndrome** is an autosomal dominant connective tissue disorder. In pregnancy, if the aortic root diameter is >40 mm, the risk of aortic dissection is high, placing the patient at a 50% mortality risk.
- In **peripartum cardiomyopathy**, the patient has no underlying heart disease but develops idiopathic biventricular cardiac decompensation between the last few weeks of pregnancy and the first few months postpartum. Risk factors include advanced maternal age, multiparity, hypertension, and multiple pregnancy. Mortality rate is 75% if reversal does not occur within six months. Management is supportive, in intensive care.

OB TRIAD

Peripartum Cardiomyopathy

- Late pregnancy or postpartum
- Multiparity
- Biventricular cardiac failure

CLASSIFICATION OF HEART DISEASE IN PREGNANCY

High-Yield 

Following are the **New York Heart Association** (NYHA) functional classifications of heart disease in pregnancy:

- **Class I:** no signs or symptoms of cardiac decompensation with physical activity
- **Class II:** no symptoms at rest, but minor limitations with activity
- **Class III:** no symptoms at rest, but marked limitations with activity
- **Class IV:** symptoms present at rest, increasing with any physical activity

SPECIFIC MANAGEMENT

High-Yield

- **Antepartum.** Left lateral rest, 2 g sodium diet, digitalis as indicated, diuretics as indicated, avoid strenuous activity, avoid anemia, fetal echocardiogram (if patient has congenital heart disease).
- **Intrapartum.** Aim for vaginal delivery, left lateral rest, monitor intravascular volume, administer oxygen, reassurance, sedation, SBE prophylaxis, epidural, no pushing, elective forceps to shorten the second stage of labor, possible arterial line and pulmonary artery catheter (if Class III or IV status).
- **Postpartum.** Watch closely for postpartum intravascular overload caused by sudden emptying of uterine venous sinuses after placental delivery.

Diagnosis	Problems	Management
Rheumatic mitral stenosis	↓ diastolic filling time	↓ HR; ↓ IV vol
ASD, VSD	Regurgitation	Conservative
Tetralogy of Fallot corrected	No problem	Conservative
Eisenmenger syndrome	Pulmonary HTN Intracardiac shunt	Avoid hypotension
Marfan syndrome	Dilated aortic root External diameter ≥4 cm	Surgical reconstruction
Peripartum cardiomyopathy	Biventricular cardiac failure	Supportive care

Table I-10-1. Heart Disease in Pregnancy

THYROID DISEASE

A 23-year-old primigravida is at 30 weeks' gestation. She has lost 4 pounds during the past two months. She states her heart "feels like it is racing," and her resting pulse is 135 beats/min. There is a noticeable tremor when she holds her arms out straight. Her eyes appear prominent and protruding. She is complaining of frequent uterine contractions.

In **normal thyroid physiology**, increased thyroid blood flow leads to thyromegaly. In pregnancy, increased glomerular filtration rate (GFR) enhances iodine excretion, lowering plasma iodine concentrations. Estrogen causes an increase in liver-produced thyroid binding globulin (TBG), thus increasing total T3 and T4. However, **free T3 and T4 remain unchanged**. Fetal thyroid function begins as early as 12 weeks with minimal transfer of T3 or T4 across the placenta.

HYPERTHYROIDISM

High-Yield 

The underlying etiology of hyperthyroidism may be Graves' disease, toxic nodular goiter (Plummer's disease), hydatidiform mole, or toxic diffuse goiter.

OB TRIAD

Graves Disease

- ↓ TSH level
- ↑ free T₄ level
- TSHR-Ab

- **If uncontrolled**, it is associated with increased spontaneous abortions, prematurity, intrauterine growth retardation (IUGR), and perinatal morbidity and mortality.
- **If controlled**, pregnancy outcome is not altered. Clinical features include elevated resting pulse, thyromegaly, exophthalmos, inadequate weight gain or even weight loss, and markedly elevated total and free T₄.

Thyroid storm is a life-threatening hypermetabolic state presenting with pyrexia, tachycardia, and severe dehydration. Management is propylthiouracil (PTU), β-blocking agents, steroids, and iodine.

Graves' disease (most common kind of hyperthyroidism in pregnancy) is mediated by autoimmune production of thyrotropin-receptor antibodies (TSHR-Ab) that drives thyroid hormone production independent of thyrotropin (TSH). TSHR-Ab can cross the placenta, potentially causing fetal hyperthyroidism.

Diagnosis. Diagnosis is confirmed by elevated free T₄ and TSHR-Ab, as well as low TSH in the presence of clinical features described above.

NOTE

Methimazole is an FDA pregnancy **category D** so should not be used in the first trimester (it is acceptable in the second and third). **PTU** has a risk of liver failure (rare) so should be used only in the first trimester.

Management. Antithyroid medications are the first line of therapy in pregnancy, but they can cross the placenta leading to fetal hypothyroidism. PTU and methimazole are thioamides that block thyroid hormone synthesis. **Subtotal thyroidectomy** is primarily indicated when antithyroid medical therapy fails and is ideally performed in the second trimester.

Thyroid ablation with radioactive iodine (I^{131}) is **contraindicated** because it can cross the placenta, destroying the fetal thyroid.

HYPOTHYROIDISM

High-Yield 

Hypothyroidism is most commonly a primary thyroid defect and often results in **anovulation** and **infertility**.

OB TRIAD

Hypothyroidism

- ↑ TSH level
- ↓ free T₄ level
- Anovulation

- **If uncontrolled**, it is associated with spontaneous abortion; however, if pregnancy continues, the infant is healthy.
- **If controlled** with appropriate thyroid replacement, normal fertility and pregnancy outcomes are noted.

Diagnosis. Diagnosis is confirmed with an elevated TSH.

Management. Increase supplemental thyroid hormone by 30% in pregnancy.

	Hyperthyroid	Hypothyroid
Most common cause	Graves disease	Hashimoto's thyroiditis
Diagnostic criteria	↓ TSH, ↑ free T ₄ TSHR-antibody	↑ TSH, ↓ free T ₄
Complication if untreated	Thyroid storm, IUGR	Anovulation, spontaneous abortion
Outcome if properly treated	Normal pregnancy	Normal pregnancy
Treatment medications	1st trimester: PTU 2nd+3rd trimester: methimazole	Synthroid (↑ dose 30% above prepregnancy)

Table I-10-2. Thyroid Disorders in Pregnancy

SEIZURE DISORDERS

A 25-year-old primigravida is 19 weeks' gestation. She has a 10-year history of generalized seizures poorly controlled requiring hydantoin and valproic acid. A triple marker screen result showed an elevated maternal serum alpha feto protein.

The prevalence of seizure disorders in women of childbearing age is 0.5%. There are classified as follows:

- **Partial seizures** do not involve both hemispheres. They can be **simple** (no loss of consciousness) or **complex** (consciousness may be impaired).
- **Generalized seizures** involve both hemispheres. They can be **absence** type (duration <20 s [formerly called “petit mal”]) or **tonic-clonic** (duration up to several minutes [formerly called “grand mal”]).

The **effect of pregnancy on seizure disorder** is as follows:

- **Seizures unchanged.** Up to 25% of these women will experience deterioration of seizure control during pregnancy, with 75% seeing no change. The more severe the disorder, the more likely it will worsen.
- **Anticonvulsant metabolism increased.** Seizure medication clearance may be enhanced by higher hepatic microsomal activity, resulting in lower blood levels.

The **effect of seizure disorder on pregnancy** is that pregnancy complications are minimal with appropriate prenatal care and compliance with anticonvulsant

medications.

The **effect of anticonvulsants on the fetus and infant** is that congenital malformation rate increase from 3% to >10%. In addition, cerebral palsy, seizure disorders, and intellectual disability are increased in offspring of epileptic women. Maternal phenytoin use is associated with neonatal deficiency of vitamin K-dependent clotting factors: II, VII, IX, and X.

Management. Ensure extra **folic acid supplementation** before conception and during embryogenesis to minimize neural tube defects.

- **Anomaly screening.** Offer triple-marker screen and second trimester sonography to identify neural tube defects (NTDs) or other anomalies.
- **Drug monotherapy.** Use a single drug if possible, at the lowest possible dose, to ensure freedom from seizures.
- **Medication levels.** Monitor anticonvulsant levels each trimester and adjust dose as needed. Prevent seizures to minimize maternal and fetal hypoxia.

DIABETES

A 32-year-old Hispanic multigravida is at 29 weeks' gestation. Her 1-h 50-g glucose screen came back at 175 mg/dL. She is 60 inches tall and weighs 200 pounds. Her pregnancy weight gain has been 30 pounds thus far. Her previous babies weighed 3,800 and 4,200 g.

If a pregnant woman is unable to maintain fasting (FBS) or postchallenge glucose values in the normal pregnant range before or after a standard 100-g glucose challenge, she is considered to have diabetes.

The most common risk factors for gestational diabetes are **obesity**, **age >30**, and **positive family history**. Other risk factors are fetal macrosomia, unexplained stillbirth or neonatal death, polyhydramnios, and previous traumatic delivery.

Prevalence of glucose intolerance in pregnancy is 2–3%.

Classification is done as follows.

- Gestational diabetes mellitus (**GDM**) (**most common type** with onset during pregnancy) is usually diagnosed in the last half. Pathophysiology involves the diabetogenic effect of human placental lactogen (**hPL**), placental insulinase, cortisol, and progesterone. Within 5–10 years after delivery, 35% of women with GDM will develop overt diabetes.
- **Type 1 DM** is juvenile onset, ketosis prone, insulin-dependent diabetes caused by pancreatic islet cell deficiency.
- **Type 2 DM** is adult onset, ketosis resistant, non–insulin-dependent diabetes

caused by insulin resistance.

Gestational	Pregnancy onset	Insulin resistance
Type 1	Juvenile onset	Ketosis prone
Type 2	Adult onset	Insulin resistance

Table I-10-3. Classification of Diabetes Mellitus by Pathophysiology

Class A1	GDM with normal FBS not requiring insulin
Class A2	GDM with elevated FBS requiring insulin
Class B	Overt DM onset after age 20 years and duration <10 years
Class C	Overt DM onset age 10–19 years or duration 10–19 years
Class D	Overt DM onset before age 10 years or duration ≥20 years
Class E	Overt DM with calcified pelvic vessels
Class F	Overt DM with nephropathy
Class R	Overt DM with proliferative retinopathy

Table I-10-4. White Classification of Diabetes in Pregnancy

Screening is performed on **all pregnant women** 24–28 weeks' gestation when the anti-insulin effect of hPL is maximal. On patients with risk factors it is performed on the first prenatal visit, then repeated at 24–28 weeks if initially negative.

- The screening test is a 1-h 50-g oral glucose challenge test (OGTT) with normal values being <140 mg/dL. (A fasting state is not needed.)
- If screening value ≥140 mg/dL, then proceed to a definitive 3-h 100-g OGTT. If screening value ≥200 mg/dL, and an FBS is ≥95 mg/dl, GDM is diagnosed

and no further OGTT testing is needed.

Diagnosis. The 3-h OGTT is performed on **all patients who have an abnormal screening test**. Definitive diagnosis is based on an abnormal 3-h 100-g OGTT performed after an overnight fast. Four glucose values are obtained.

- Normal pregnant values are FBS <95 mg/dL, 1 h <180 mg/dL, 2 h <155 mg/dL, 3 h <140 mg/dL. If only one value is abnormal, **impaired glucose tolerance** is diagnosed. If ≥ 2 values are abnormal, **GDM** is diagnosed.
- If FBS ≥ 125 , overt diabetes is diagnosed and the 100-g glucose load should not be given.

GENERAL MANAGEMENT ANTEPARTUM

High-Yield

Antepartum glucose management

The most significant factor in management of diabetic pregnancies is achieving maternal euglycemia.

- **American Diabetes Association diet:** 80% of patients with GDM can maintain glucose control with diet therapy. Educate patient regarding spreading calories evenly throughout the day; encourage complex carbohydrates.
- **Home blood glucose monitoring:** Patient checks her own blood glucose values at least 4x/day with target values FBS <90 mg/dL and 1 h after meal <140 mg/dL.
- **Insulin therapy:** Start subcutaneous insulin with type 1 and type 2 DM and with GDM if home glucose values are consistently above the target range. Initial dose is based on pregnancy trimester.

Total daily insulin units are determined as follows: **actual body weight in kilograms** × **0.8** (first trimester), **1.0** (second trimester), or **1.2** (third trimester).

Dosing is divided: insulin is divided with 2/3 of total daily dose in morning (split into 2/3 NPH and 1/3 regular) and 1/3 of total daily dose in evening (split into 1/2 NPH and 1/2 regular). Insulin is a large molecule and **does not cross the placenta**. Insulin requirements will normally increase through the

course of the pregnancy. About 15% of patients with GDM will require insulin.

- **Oral hypoglycemic agents:** These were contraindicated in the past because of concern that they would cross the placenta and cause fetal or neonatal hypoglycemia. **Glyburide** appears to cross the placenta minimally, if at all, and is being used for patients with GDM who cannot be controlled by diet alone.

Questions	Criteria/Problems	Diag/Mgmt
1-hr 50g OGTT Screening test	<140 mg/dL	GDM ruled out
3-hr 100g OGTT Definitive diagnosis	≥2 values ↑	GDM diagnosed
Home glucose monitoring	Mean glucose values FBS >90; 1 hr pp >140	Start insulin or glyburide
Fetal demise risk factors	1: needs insulin or glyburide 2: HTN 3: previous demise	Starting 32 wk NST & AFI 2/wk
L&D problems	Arrest stage 1 or 2 Shoulder dystocia	CS if estimated fetal weight >4,500 g
Postpartum management	Prevent postpartum hemorrhage	FBS ≥126 mg/dL 2 hr 75 g OGTT

Table I-10-5. Gestational Diabetes

Antepartum overt diabetes management

- **Hemoglobin A1c.** Obtain a level on the first visit to ascertain degree of glycemic control during the previous 60–120 days. Repeat levels each

trimester.

- **Renal status.** Obtain an early pregnancy baseline 24-h urine collection for total protein and creatinine clearance.
- **Retinal status.** Obtain an early pregnancy ophthalmologic funduscopy evaluation for proliferative retinopathy.
- **Home blood glucose monitoring.** Patient checks her own blood glucose values at least four times a day with target values of FBS 60–90 mg/dL and 1 h after a meal of <140 mg/dL.

Preconception anomaly management

- **Anomaly risk.** Women with overt diabetes are at increased risk of fetal anomalies. This risk can be minimized by lifestyle modification. Diabetic embryopathy can affect almost any fetal organ system but the most common findings are CNS (anencephaly, spina bifida), skeletal (caudal regression syndrome, sacral agenesis), and cardiovascular (transposition of the great vessels, ventricular septal defects, atrial septal defects, coarctation of the aorta).
- **Euglycemia.** Maintaining glucose values at normal levels reduces anomaly risk close to that of nondiabetes; start three months prior to discontinuing contraception.
- **Folate supplementation.** Folic acid, 4 mg a day, should be started three months prior to conception to prevent both fetal neural tube defects, as well as congenital heart defects.

Antepartum fetal testing management

- **Anomaly screening.** Anomalies are mediated through hyperglycemia and are highest with poor glycemic control during embryogenesis. **Anomalies are not**

increased in GDM because hyperglycemia is not present in the first half of pregnancy. Most common fetal anomalies with overt DM are **NTD and congenital heart disease**. An uncommon anomaly, but one highly specific for overt DM, is **caudal regression syndrome**. Obtain a **quadruple-marker screen** at 16–18 weeks to assess for NTD as well as a targeted ultrasound at 18–20 weeks to look for structural anomalies. If the glycosylated hemoglobin is elevated, order a fetal echocardiogram at 22–24 weeks to assess for congenital heart disease.

- **Fetal growth.** Monthly sonograms will assess fetal macrosomia (most commonly seen) or IUGR (seen with longstanding DM and vascular disease).
- **Fetal surveillance.** Start weekly NSTs and amniotic fluid index (AFIs) at **32 weeks** if taking insulin, macrosomia, previous stillbirth, or hypertension. Start NSTs and AFIs at **26 weeks** if small vessel disease is present or there is poor glycemic control. Biophysical profiles can be performed at the time of monthly sonograms.

GENERAL MANAGEMENT INTRAPARTUM

High-Yield

- **Timing of delivery.** Fetal maturity is often delayed in fetuses of diabetic mothers, yet prolonging the pregnancy may increase the risk of stillbirth; delivery planning is a result of balancing these factors. The target delivery gestational age is 40 weeks, but may be necessary earlier in the presence of fetal jeopardy and poor maternal glycemic control. An amniotic fluid lecithin to sphingomyelin (**L/S**) **ratio of 2.5** in the presence of **phosphatidyl glycerol** ensures fetal lung maturity.
- **Mode of delivery.** The cesarean section rate in diabetic pregnancies approaches 50% because of fetal macrosomia, arrest of labor, and concern regarding shoulder dystocia.
- **Glycemic control.** Maintain maternal blood glucose levels between 80–100 mg/dL using 5% dextrose in water and an insulin drip.

GENERAL MANAGEMENT POSTPARTUM

High-Yield 

- **Postpartum hemorrhage.** Watch for uterine atony related to an overdistended uterus.
- **Hypoglycemia.** Turn off any insulin infusion because insulin resistance decreases with rapidly falling levels of hPL after delivery of the placenta. Maintain blood glucose levels with a sliding scale.

NEONATAL ISSUES MANAGEMENT

High-Yield

- **Hypoglycemia** caused by persistent hyperinsulinemia from excessive prenatal transplacental glucose.
- **Hypocalcemia** caused by failure to increase parathyroid hormone synthesis after birth.
- **Polycythemia** caused by elevated erythropoietin from relative intrauterine hypoxia.
- **Hyperbilirubinemia** caused by liver immaturity and breakdown of excessive neonatal red blood cells (RBCs).
- **Respiratory distress syndrome** caused by delayed pulmonary surfactant production.

ANEMIA

An 18-year-old woman G3 P2 had prenatal laboratory tests drawn when she was seen for her first prenatal visit at 18 weeks' gestation. The complete blood count showed the following: hemoglobin 9.5 g/dL, hematocrit 28%, MCV 75, and RDW 17.0. Her first child was delivered two years ago, with her second child born one year ago.

Anemia is a hemoglobin concentration <10 g/dL during pregnancy or the puerperium. This is less than the 12 g/dL that is the lower limit of normal in the nonpregnant woman.

IRON DEFICIENCY ANEMIA

High-Yield

Iron deficiency anemia is a nutritional anemia resulting in decreased hemoglobin production. A pregnant woman needs 800 mg of elemental iron; 500 mg goes to expand the RBC mass and 300 mg goes to the fetal-placental unit.

NOTE

Iron deficiency anemia is the **most common** anemia in women because of **menstrual and pregnancy** needs.

Falling hemoglobin values do not occur until complete depletion of iron stores in the liver, spleen, and bone marrow, which is followed by a decrease in serum iron with increase in total iron binding capacity (TIBC).

OB TRIAD

Iron Deficiency Anemia

- Hemoglobin <10 g
- MCV <80 μm^3
- RDW >15%

Findings may vary from none to general malaise, palpitations, and ankle edema.

Diagnosis. RBCs are microcytic and hypochromic. Hemoglobin <10 g/dL, MCV <80, RDW >15.

Risk factors include chronic bleeding, poor nutrition, and frequent pregnancies. Fetal effects include increased IUGR and preterm birth.

Prevention includes elemental iron 30 mg per day.

Treatment. FeSO_4 325 mg po tid.

FOLATE DEFICIENCY ANEMIA

High-Yield 

Folate deficiency anemia is a nutritional anemia resulting in decreased hemoglobin production.

OB TRIAD

Folate Deficiency Anemia

- Hemoglobin <10 g
- MCV >100 μm^3
- RDW >15%

Folate stores in the body are usually enough for 90 days. Falling hemoglobin values occur only after folate stores have been completely depleted.

Findings may vary from none to general malaise, palpitations, and ankle edema.

Diagnosis. RBCs are macrocytic. Hemoglobin ≤ 10 g/dL, MCV >100, RDW >15. RBC folate levels are low. Peripheral smear may show hypersegmented neutrophils.

Risk factors include chronic hemolytic anemias (e.g., sickle cell disease), anticonvulsant use (phenytoin, phenobarbital), and frequent pregnancies. Fetal effects include increased IUGR, preterm birth, and NTD.

Prevention includes folate 0.4 mg po daily for all women and 4 mg po daily for those at high risk for NTDs.

Treatment. Folate 1 mg po daily.

SICKLE CELL ANEMIA

High-Yield

Sickle cell anemia is an inherited autosomal recessive disease resulting in normal production of abnormal globin chains. **Screening tests** are peripheral blood tests used to detect the presence or absence of hemoglobin S; they do not differentiate between disease and trait. A hemoglobin electrophoresis (**diagnostic test**) will differentiate between SA trait (<40% hemoglobin S) or SS disease (>40% hemoglobin S).

African and Mediterranean descent is the only significant **risk factor** for sickle cell anemia.

Effects on pregnancy **with SA** may include increased urinary tract infection but unchanged pregnancy outcome; **with SS**, possible increased spontaneous abortions, IUGR, fetal deaths, and preterm delivery.

Treatment. **Avoid hypoxia**, take folate supplements, and monitor fetal growth and well-being.

LIVER DISEASE

INTRAHEPATIC CHOLESTASIS OF PREGNANCY

High-Yield

A 31-year-old primigravida woman with a history of infertility underwent ovulation induction. She is now at 20 weeks' gestation with dizygotic twins of different genders. She is of Swedish descent and complains of intense skin-itching. She has not experienced these symptoms previously. Her sister experienced similar complaints when she was pregnant, and delivered her baby prematurely. No identifiable rash is noted on physical examination. She states that her urine appears dark-colored.

Intrahepatic cholestasis is stimulated by estrogen in genetically predisposed women in the second half of pregnancy. Bile acids are incompletely cleared by the liver and accumulate in the plasma. There is a high recurrence rate with subsequent pregnancies.

The overall prevalence is 0.5% in North America and Europe. Risk is increased in Chile, Finland, and Sweden, (as is twin pregnancy).

Clinical Findings. The most significant symptom is intractable pruritus on the palms and soles of the feet—worse at night—without specific skin findings. Lab tests show a mild elevation of bilirubin but diagnostic findings are serum bile acids increased 10- to 100-fold.

There is no adverse effect on maternal outcome, but preterm births and stillbirths are increased.

Management. Oral antihistamines for mild cases. Cholestyramine has been used to decrease enterohepatic circulation.

- **Ursodeoxycholic acid is the treatment of choice.** Antenatal fetal testing should be initiated at 34 weeks. Symptoms disappear after delivery.
- Induce labor at 37 weeks gestation.

ACUTE FATTY LIVER

High-Yield

A 29 year-old primigravida is at 33 weeks' gestation. She is brought to the maternity unit by her husband who states she is becoming mentally confused. He reports she started experiencing nausea and vomiting three days ago which are becoming worse, associated with lack of appetite. Fundal height is 30 cm. Fetal heart rate 145/min with non-reactive non-stress test, BP 150/95 mm Hg, random blood glucose 52 mg/dL. Platelet count is 75,000 and PTT is prolonged at 64.7 seconds. Creatinine is 2.1 mg/dL. Uric acid is 11.9 mg/dL, lactic dehydrogenase 1063 U/I, ALT 220 U/I, AST 350 U/I, total bilirubin 8.4 mg/dL. Serum ammonia is elevated. Urine protein dipstick is 3+.

Acute fatty liver is a rare, life-threatening complication of pregnancy that usually occurs in the third trimester. Prevalence is 1 in 15,000. Maternal mortality rate is 20%. It is thought to be caused by a disordered metabolism of fatty acids by mitochondria in the fetus, caused by deficiency in the long-chain 3-hydroxyacyl-coenzyme A dehydrogenase (LCHAD) enzyme.

Clinical Findings. Symptom onset is gradual, with nonspecific flulike symptoms including nausea, vomiting, anorexia, and epigastric pain.

- Jaundice and fever may occur in as many as 70% of patients.
- Hypertension, proteinuria, and edema can mimic preeclampsia.
- This may progress to involvement of additional systems, including acute renal failure, pancreatitis, hepatic encephalopathy, and coma. Laboratory findings may include: moderate elevation of liver enzymes (e.g., ALT, AST, GGT),

hyperbilirubinemia, DIC.

- **Hypoglycemia** and **increased serum ammonia** are unique laboratory abnormalities.

Management. Intensive care unit stabilization with acute IV hydration and monitoring is essential. Prompt delivery is indicated. Resolution follows delivery if the mother survives.

URINARY TRACT INFECTIONS

A 23-year-old primigravida at 31 weeks' gestation comes to the birthing unit with complaints of flank pain, nausea, vomiting, and shaking chills for the past 12 h. She has been diagnosed with sickle cell trait. On examination her temperature is 39.4 C (103 F), pulse 125 beats/min, and respirations 30 breaths/min. Her skin is grossly diaphoretic and she has exquisite right costovertebral angle tenderness. Electronic fetal monitoring shows baseline pulse 170/min with reactivity. Uterine contractions are noted every 10 min.

Urinary tract infections (UTI) may involve the **lower tract** (including the bladder or urethra) or **upper tract** (including the kidney). The most common organisms are **gram-negative enteric bacteria** with *Escherichia coli* the most frequent.

OB TRIAD

Asymptomatic Bacteriuria

- No urgency, frequency, or burning
- No fever
- Urine culture (+)

Pregnancy is a risk factor. Others include mechanical urinary obstructions and systemic diseases (such as sickle cell trait/disease, diabetes mellitus, and gout).

ASYMPTOMATIC BACTERIURIA

High-Yield

Asymptomatic bacteriuria is the **most common** UTI in pregnancy. If not treated, 30% of cases will develop acute pyelonephritis.

Clinical Findings. No symptoms or signs are present.

Diagnosis is made with a positive urine culture showing >100K colony-forming units (CFU) of a single organism.

Treatment. Single-agent, outpatient oral antibiotics.

ACUTE CYSTITIS

High-Yield

Acute cystitis is a UTI localized to the bladder without systemic findings. If not treated, 30% of cases will develop acute pyelonephritis.

OB TRIAD

Acute Cystitis

- Urgency, frequency, and burning
- No fever
- Urine culture (+)

Clinical Findings. Urgency, frequency, and burning are common.

Diagnosis is made with a positive urine culture showing >100 K CFU of a single organism.

Treatment. Single-agent, outpatient oral antibiotics.

ACUTE PYELONEPHRITIS

High-Yield 

Acute pyelonephritis is a UTI involving the upper urinary tract with systemic findings. It is one of the **most common** serious medical complications of pregnancy.

OB TRIAD

Acute Pyelonephritis

- Urgency, frequency, and burning
- Fever and costovertebral angle tenderness (CVAT)
- Urine culture (+)

Preterm labor and delivery can occur. Severe cases are complicated by sepsis, anemia, and pulmonary dysfunction, sometimes requiring ICU care, including intubation.

Clinical Findings. Symptoms include shaking chills, anorexia, nausea, vomiting, and flank pain. Signs include high fever, tachycardia, and costovertebral angle tenderness (R > L).

Diagnosis is confirmed with a positive urine culture showing >100 K CFU of a single organism.

Treatment. Hospital admission, generous IV hydration, parenteral antibiotics e.g., ceftriaxone, and tocolysis as needed.

THROMBOPHILIAS

A 26-year-old G4 P1 Ab2 woman comes in for her first prenatal visit at 8 weeks' gestation by dates. Her first pregnancy was a spontaneous first-trimester loss, for which she underwent a D&C. In her second pregnancy she developed right lower extremity deep venous thrombosis at 29 weeks, which was followed by an unexplained fetal demise at 30 weeks. Labor was induced with PGE2. The fetus was normal in appearance, without congenital anomalies. Autopsy on the fetus was unremarkable. Her last pregnancy was also a spontaneous first-trimester loss. Her sister has a history of recurrent deep venous thrombosis.

The thrombophilias are disorders which promote blood clotting due to an excess of clotting factors or a deficiency of ant clotting proteins that limit clot formation. Prevalence is as high as 20% of the population, but most individuals are asymptomatic. Some will develop deep vein thrombosis or venous thromboembolism (VTE) that can become life-threatening.

Risk factors include immobilization, surgery, or pregnancy. Pregnant women with a thrombophilia are also at higher risk than other pregnant women of developing a VTE.

Pulmonary embolus is the leading cause of maternal death in the United States; >50% of pregnant women who develop a pulmonary embolus or other VTE have an underlying thrombophilia.

Diagnosis. Indications for testing are history of VTE or first-degree relative with high-risk thrombophilia or VTE age <50 years.

- **Inherited thrombophilias to test for** include factor V Leiden (FVL) mutation, prothrombin gene mutation (PGM) G2021 OA, protein C deficiency (PCD), protein S deficiency (PSD), and antithrombin deficiency (ATD).

High risk thrombophilias include homozygous FVL or PGM; compound heterozygote FVL and PTM; and all ATD.

Low risk thrombophilias include heterozygous FVL or PGM; and all PCD & PSD.

- **Acquired thrombophilias to test for** include antiphospholipid syndrome (APS). One or more of the following three antiphospholipid antibodies must be positive on ≥ 2 occasions at least 12 weeks apart.

Lupus anticoagulant

Anticardiolipin antibody (IgG & IgM)

Anti- β_2 -glycoprotein 1 (IgG & IgM)

Treatment. Anticoagulation options:

- **Unfractionated heparin** (UFH) can be used antepartum & postpartum.

Advantages: inexpensive, can be reversed with protamine sulfate

Disadvantages: cannot use orally, short half-life, needs monitoring with aPTT levels, heparin-induced osteopenia, heparin-induced thrombocytopenia (HIT)

- **Low molecular weight heparin** (LMWH) can be used antepartum & postpartum.

Advantages: longer half-life, less need for monitoring with antifactor Xa

levels

Disadvantages: cannot use orally, higher cost, can not be reversed

- **Warfarin (Coumadin)** can be used only postpartum.

Advantages: oral administration, long half-life, inexpensive, OK for breast feeding

Disadvantages: crosses placenta, needs monitoring with INR

For anticoagulation medications, use the following guidelines:

Antepartum: Use LMWH from first trimester to 36 weeks; then at 36 weeks transition to UFH until delivery.

- **None or prophylactic dose**

Low-risk thrombophilia without VTE episode

- **Prophylactic or intermediate-dose**

Low-risk thrombophilia with single VTE episode

High-risk thrombophilia without VTE episode

- **Therapeutic dose**

High-risk thrombophilia with single VTE episode

Any thrombophilia with VTE in current pregnancy

Intrapartum

- Discontinue UFH during immediate peripartum interval to decrease risk of hemorrhage and permit regional anesthesia.
- Protamine sulfate can be used to reverse UFH effect.

Postpartum

- VTE risk increased 20-fold in the first week postpartum.

- All patients at risk should be receive postpartum anticoagulation even if they did not receive it antepartum.
- Resume anticoagulation 6 hours after vaginal delivery and 12 hours after cesarean section.
- Warfarin (Coumadin) is safe for breast feeding moms.

ANTIPHOSPHOLIPID SYNDROME

Antiphospholipid syndrome (APS) is an autoimmune disorder defined by both the presence of characteristic clinical features and circulating antiphospholipid antibodies. Diagnosis requires that at least one clinical and one laboratory criterion are met.

The **clinical criteria** for diagnosis and indications for lab testing include:

- **Vascular thrombosis:** ≥ 1 clinical thrombotic episodes (arterial, venous, or small vessel)
- **Pregnancy morbidity (unexplained):** ≥ 1 fetal demise at ≥ 10 weeks; ≥ 3 consecutive miscarriages at < 10 weeks

The **lab criteria** require that one or more of the following three antiphospholipid antibodies be positive on ≥ 2 occasions at least 12 weeks apart.

- Lupus anticoagulant
- Anticardiolipin antibody (IgG & IgM)
- Anti-132-glycoprotein I (IgG & IgM)

Management: For antepartum anticoagulation management, the following is recommended:

- APS without a thrombotic event: no heparin or only prophylactic heparin
- APS with a thrombotic event: prophylactic heparin

For all women with APS, the following general management is recommended:

- Antepartum: sono assessment of fetal growth monthly; modified Biophysical Profile weekly starting at 32 weeks
- Intrapartum: stop anticoagulation
- Postpartum: resume or start anticoagulation in 6 hours (after vaginal delivery) or 12 hours (after cesarean section); continue anticoagulation for 6 weeks using either heparin or warfarin (safe for breast feeding moms); avoid estrogen-containing contraceptives

THROMBOEMBOLISM

The mediating factor is frequently endothelial injury from traumatic delivery or cesarean section. In the postpartum period, the risk is increased fivefold.

Vascular stasis is the strongest predisposing factor, with decreased pelvic and lower extremity blood flow. Enhanced blood coagulability in pregnancy is due to increased factors II, VII, VIII, IX, and X. Risk is even more elevated if the patient has coagulation protein deficiencies: antithrombin III, protein C, protein S, and plasminogen.

SUPERFICIAL THROMBOPHLEBITIS

Superficial thrombophlebitis does not predispose to thromboembolism but may mimic more severe disease.

- **Clinical Findings:** Symptoms include localized pain and sensitivity. Signs include erythema, tenderness, and swelling. Diagnosis is one of exclusion after ruling out DVT.
- **Management:** Treatment is conservative: bed rest, local heat, NSAIDs.

DEEP VENOUS THROMBOSIS (DVT)

DVT **does** predispose to thromboembolic disease. The site of thrombosis is typically in the lower half of the body. Half of cases occur in the pelvic veins and half occur in the lower extremities.

- **Clinical Findings:** Symptoms may include pain and increased skin sensitivity, but there may be no complaints. Signs may include calf pain on foot dorsiflexion (Homan sign), although these findings are not highly sensitive or specific. Diagnosis is by duplex Doppler.
- **Management:** Full anticoagulation with IV heparin to increase PTT by 1.5–2.5 times the control value. Once therapeutic levels are achieved, subcutaneous heparin is used once. No warfarin is used antepartum because of teratogenicity concerns with the fetus. Perform thrombophilia workup.

PULMONARY EMBOLUS

Pulmonary embolus (PE) is a potentially fatal result of DVT in which emboli travel through the venous system to the lungs. The source of the emboli is most commonly in the lower extremities or pelvis.

- **Clinical Findings:** Symptoms include chest pain and dyspnea (80%) but no single symptom(s) predominate because thrombi location varies. Physical and imaging findings include:
 - Tachypnea (90%)
 - Chest x-ray** often normal
 - ABG** showing low pO_2 (but often in the normal range)
 - EKG** that may show tachycardia
 - Right axis deviation (but usually is normal)
- **Diagnosis** depends on the pulmonary imaging modalities used. Spiral CT scan of the chest is the best initial test for suspected PE. **Pulmonary angiography** is the most definitive diagnostic method; most common indication is a negative spiral CT scan in a high-risk and symptomatic patient.
- **Management:** Full anticoagulation (IV, SQ) heparin to increase PTT by 1.5–2.5 times the control value. No warfarin is used antepartum due to teratogenic concerns. Perform thrombophilia workup.

DISTRICT OF COLUMBIA GROWTH

LEARNING OBJECTIVES

- Demonstrate understanding of intrauterine growth restriction
 - Answer questions about macrosomia
-

INTRAUTERINE GROWTH RESTRICTION

The **common definition** of intrauterine growth restriction (IUGR) (also known as fetal growth restriction) is a fetus with estimated fetal weight (EFW) <5–10th percentile for gestational age. This assumes the fetus is not growing to its genetic potential.

Another definition is <2,500 grams (5 lb, 8 oz). Clearly, neonatal morbidity and mortality are affected by lowering birth weight. However, **70% of these fetuses are constitutionally small.**

Dating. Accurate early pregnancy dating is essential for making the diagnosis. An early sonogram (<20 weeks) is most accurate if conception date is unknown. **Don't change gestational age based on a late sonogram.**

Fetal Causes. Examples include aneuploidy (e.g., T21, T18, T13); infection (e.g., TORCH), structural anomalies (e.g., congenital heart disease, neural tube defects, ventral wall defects). These causes typically lead to **symmetric** IUGR.

Placental Causes. Examples include infarction, abruption, twin-twin transfusion syndrome (TTTS), velamentous cord insertion. These causes typically lead to **asymmetric** IUGR.

Maternal Causes. Examples include hypertension (e.g., chronic, preeclampsia), small vessel disease (e.g., SLE, long-standing type 1 diabetes), malnutrition,

tobacco, alcohol, street drugs. These causes typically lead to **asymmetric** IUGR.

OB TRIAD

Symmetric IUGR

- Head and abdomen both small
- Etiology: fetal (aneuploidy, infection, anomaly)
- Decreased growth potential

SYMMETRIC IUGR

High-Yield

- All ultrasound parameters (HC, BPD, AC, FL) are smaller than expected.
- Etiology is **decreased growth potential**, i.e., aneuploidy, early intrauterine infection, gross anatomic anomaly.
- Workup should include detailed sonogram, karyotype, and screen for fetal infections.
- **Antepartum tests are usually normal.**

OB TRIAD

Asymmetric IUGR

- Head normal; abdomen small
- Etiology: maternal-fetal (inadequate nutritional substrates)
- Decreased placental perfusion

ASYMMETRIC IUGR

High-Yield

- Ultrasound parameters show **head sparing**, but **abdomen is small**.
- Etiology is **decreased placental perfusion** due to chronic maternal diseases (hypertension, diabetes, SLE, cardiovascular disease) or abnormal placentation (abruption and infarction).
- Amniotic fluid index is often decreased, especially if uteroplacental insufficiency is severe.
- **Monitoring** is with serial sonograms, non-stress test, amniotic fluid index, biophysical profile, and umbilical artery Dopplers.

MACROSOMIA

Macrosomia is a fetus with estimated fetal weight (EFW) >90–95th percentile for gestational age. Birth weight \geq 4,000–4,500 grams (8 lb, 13 oz to 9 lb, 15 oz).

Sonogram EFW. Accuracy in estimating birth weight is poor. Errors in prediction of EFW at term are \pm 400 grams.

Risk Factors. Gestational diabetes mellitus, overt diabetes, prolonged gestation, increase in BMI (obesity), increase in pregnancy weight gain, multiparity, male fetus.

Maternal Hazards. Operative vaginal delivery, perineal lacerations, postpartum hemorrhage (uterine atony), emergency cesarean section, pelvic floor injury.

Fetal Hazards. Shoulder dystocia, birth injury, asphyxia.

Neonatal Hazards. Neonatal intensive care admission, hypoglycemia, Erb's palsy.

Prevention. No accurate ways of predicting or prevention are currently available.

Management. Consider elective cesarean (if EFW >4,500 g in diabetic mother or >5,000 g in nondiabetic mother) or early induction, but this may result in increased cesarean delivery rate due to failure of induction.

INTERIM OVERLAP TESTING

LEARNING OBJECTIVES

- Describe the appropriate use of antepartum fetal testing including nonstress test, amniotic fluid index, biophysical profile, contraction stress test, and umbilical artery Doppler
-

OVERVIEW

A 37-year-old multipara with systemic lupus erythematosus is at 31 weeks' gestation. She has chronic hypertension that is being controlled with methyldopa. She comes to the office stating her fetus is not moving as much as it used to.

Antenatal fetal tests are highly accurate in confirming fetal well-being but are poor predictors of fetal jeopardy. The most common reasons for fetal testing are decreased fetal movements, diabetes, post dates, chronic hypertension, and IUGR.

NONSTRESS TEST

The nonstress test (NST) assesses the frequency of fetal movements using an external fetal heart rate (FHR) monitoring device to detect the presence or absence of accelerations. These are abrupt increases in FHR above the baseline lasting <2 min and are unrelated to contractions. The criteria vary by gestational age:

- <32 weeks, the increase should be ≥ 10 beats/min lasting ≥ 10 s
- >32 weeks, the increase should be ≥ 15 beats/min lasting ≥ 15 s

They are mediated by the **sympathetic** nervous system and always occur in response to **fetal movements**. **Interpretation: accelerations are always reassuring.**

- **Reactive NST** requires the presence of 2 accelerations in a 20 min window of time meeting the above criteria. This is reassuring and highly predictive for fetal well-being. Fetal death rate is only 3 per 1,000 in the next week. **Management** is weekly NST.
 - **Nonreactive NST** is diagnosed when any criteria for reactivity are not met: either the number of accelerations in 20 min or the amplitude or duration of the acceleration. 80% of nonreactive NSTs are false positives (meaning the fetus is not hypoxemic). Nonhypoxemic causes include fetal sleep, prematurity, drug effects, and CNS anomalies. **Management** is fetal vibroacoustic stimulation to see whether this results in reactivity. If the NST is persistently nonreactive, perform a biophysical profile.
-

Reactive NST	Criteria: ≥ 2 accelerations in 20 min: \uparrow FHR ≥ 15 beats/min and lasting ≥ 15 seconds
	Assessment: reassuring of fetal well-being
	Follow-up: repeat weekly/biweekly
Nonreactive NST	Criteria: no fetal heart rate accelerations or did not meet criteria
	Assessment: sleeping, immature, or sedated fetus; acidotic, compromised fetus?
	Follow-up: vibroacoustic stimulation
	If still NR: do contraction stress test or biophysical profile

Table I-12-1. Nonstress Test (NST)

AMNIOTIC FLUID ASSESSMENT

In the third trimester, the volume of amniotic fluid is considered to largely reflect a balance between fetal urine production and fetal swallowing. If fluid is low (**oligohydramnios**) consideration must be given to problems with urinary tract anomalies or renal perfusion. If fluid is excessive (**polyhydramnios**) consideration must be given to problems with the decreased fetal swallowing or GI tract anomalies.

Third trimester assessment of amniotic fluid uses ultrasound measurement:

- **Single deepest pocket (SDP)** or maximum vertical pocket (MVP): This is the vertical dimension (in cm) of the largest pocket of AF not persistently containing umbilical cord or fetal extremities. The horizontal measurement of the pocket must be at least 1 cm.
 - Oligohydramnios: depth <2 cm
 - Normal: depth >2 cm and <8 cm
 - Polyhydramnios: depth >8 cm
- **Amniotic fluid index (AFI)**: The four-quadrant AFI assesses (in cm) the deepest vertical AF pocket in each of the four quadrants of the uterus. The sum of the AF pocket dimensions is known as the AFI.
 - Oligohydramnios: <5 cm
 - Normal: 5–24 cm
 - Polyhydramnios: >25 cm

BIOPHYSICAL PROFILE (BPP)

A complete BPP measures **five components of fetal well-being**: NST, amniotic fluid volume, fetal gross body movements, fetal extremity tone, and fetal breathing movements. The last four components are assessed using obstetric ultrasound. Scores given for each component are 0 or 2, with maximum possible score of 10 and minimum score of 0.

- **Score of 8 or 10**: highly **reassuring** of fetal well-being. Management is to repeat the test weekly or as indicated. Fetal death rate is only 1 per 1,000 in the next week.
- **Score of 4 or 6**: worrisome. Management is delivery if the fetus is ≥ 36 weeks or repeat the biophysical profile in 12–24 h if < 36 weeks. An alternative is to perform a CST.
- **Score of 0 or 2**: highly predictive of fetal **hypoxia** with low probability of false positive. Management is prompt delivery regardless of gestational age.

A **modified BPP** includes only the NST and amniotic fluid volume. Its predictive value is almost as high as a complete BPP.



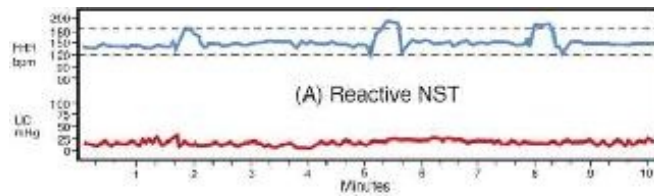

(A) Normal baseline range, and no UCs are present. Thus, only the NST component can be assessed. Because 3 accelerations are present, the assessment is reactive NST. This is a reassuring tracing.



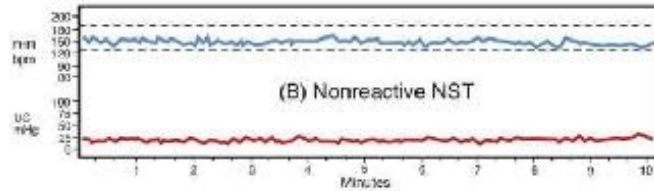

(B) Normal baseline range and no UCs are present. Thus, only the NST component can be assessed. Because no accelerations are present, the assessment is nonreactive NST. Because this is not a reassuring tracing, the next step should be a vibroacoustic fetal stimulation.



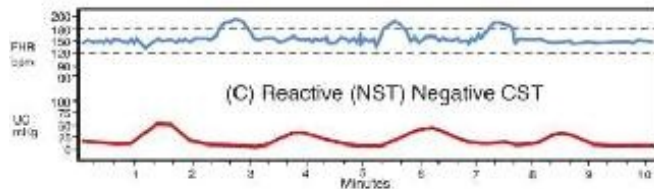

(C) Normal baseline range and 4 UCs are present in 10 minutes. Thus, both the NST and CST components can be assessed. Because 3 accelerations are present, and no late decelerations are present, the assessment is reactive NST, negative CST. This is a reassuring tracing.



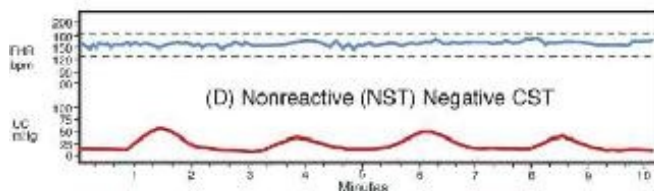

(D) Normal baseline range and 4 UCs are present in 10 minutes. Thus, both the NST and CST components can be assessed. Even though no accelerations can be seen, no late decelerations are present. The assessment is nonreactive NST, negative CST. This suggests fetal sleep, sedation, or central nervous system (CNS) abnormality.



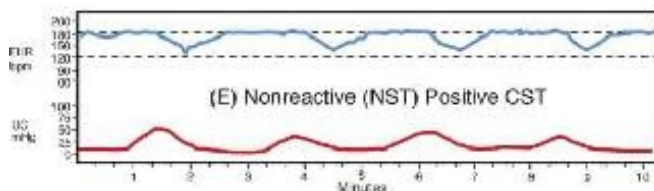

(E) Elevated baseline range and 4 UCs are present in 10 minutes. Thus, both the NST and CST components can be assessed. No accelerations can be seen, but repetitive late decelerations are present. The assessment is nonreactive NST, positive CST. This is highly suggestive of fetal compromise.

Figure I-12-1. Antepartum Electronic Fetal Monitor (EFM) Tracings

NOTE

All EFM tracings should be evaluated for the NST and the CST. If a technically adequate FHR tracing is present, the NST component can be assessed as reactive or nonreactive.

If ≥ 3 UCs are present in 10 minutes, the CST components can be assessed as negative or positive.

CONTRACTION STRESS TEST

The contraction stress test (CST) assesses the ability of the fetus to tolerate transitory decreases in intervillous blood flow that occur with uterine contractions. It uses both external FHR and contraction monitoring devices and is based on the presence or absence of **late decelerations**. These are **gradual** decreases in FHR below the baseline with onset to nadir of ≥ 30 s. The deceleration onset and end is **delayed** in relation to contractions. If 3 contractions in 10 min are not spontaneously present, they may be induced with IV oxytocin infusion or nipple stimulation. This test is **rarely performed** because of the cost and personnel time required. The most common indication is a **BPP of 4 or 6**.

- **Negative CST** requires absence of any late decelerations with contractions. This is reassuring and highly reassuring for fetal well-being. Management is to repeat the CST weekly. Fetal death rate is only 1 per 1,000 in the next week.
 - **Positive CST** is worrisome. This requires the presence of late decelerations associated with at least 50% of contractions. 50% of positive CSTs are false-positive (meaning the fetus is not hypoxemic). They are associated with good FHR variability. The 50% of true-positives are associated with poor or absent variability. Management is prompt delivery.
 - Contraindications include situations when contractions would be hazardous to the mother or fetus, e.g., previous classical uterine incision, previous myomectomy, placenta previa, incompetent cervix, preterm membrane rupture, and preterm labor.
-

Negative CST	No late decelerations are seen in the presence of 3 uterine contractions in 10 min
	Assessment: reassuring of fetal well-being
	Follow-up: repeat CST weekly as needed
Positive CST	Repetitive late decelerations are seen in the presence of 3 uterine contractions in 10 min
	Assessment: worrisome , especially if nonreactive non-stress test
	Follow-up: prompt delivery

Table I-12-2. Contraction Stress Test (CST)

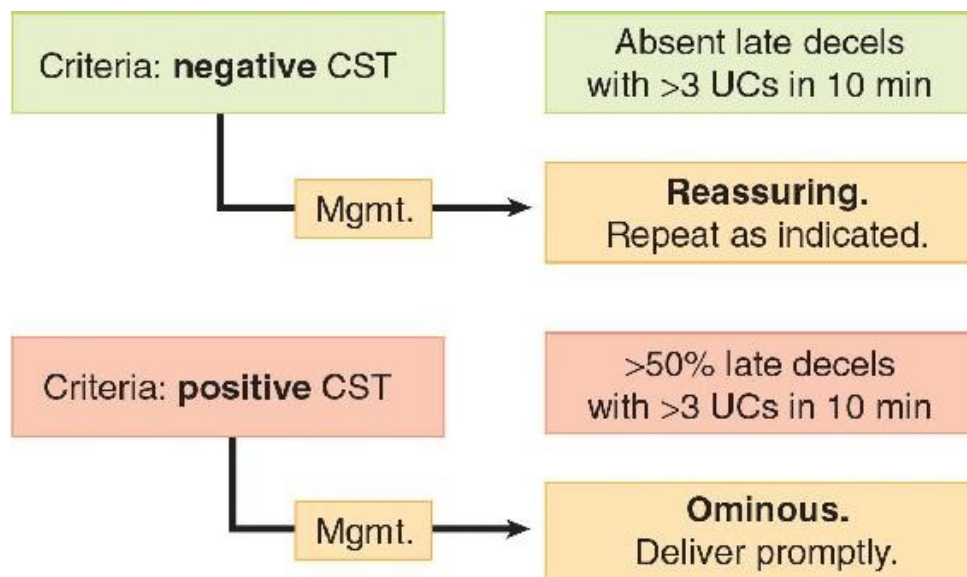

Figure I-12-2. Contraction Stress Test

UMBILICAL ARTERY DOPPLER

This test measures the ratio of systolic and diastolic blood flow in the umbilical artery (UA). The umbilical circulation normally has low resistance, so significant diastolic blood flow is expected. The systolic/diastolic (S/D) ratio normally decreases throughout pregnancy.

The test is predictive of poor perinatal outcome only in IUGR fetuses. Nonreassuring findings, which may indicate need for delivery, are absent diastolic flow and reversed diastolic flow.

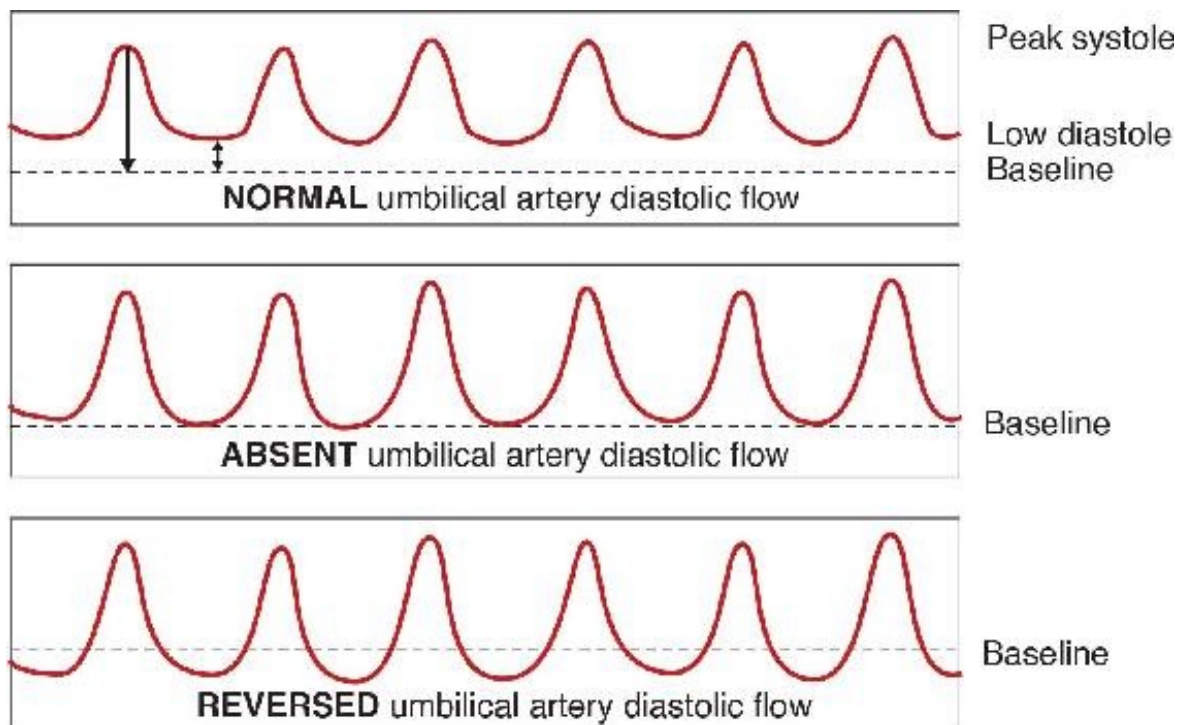

Figure I-12-3. UA Doppler Waveform Patterns



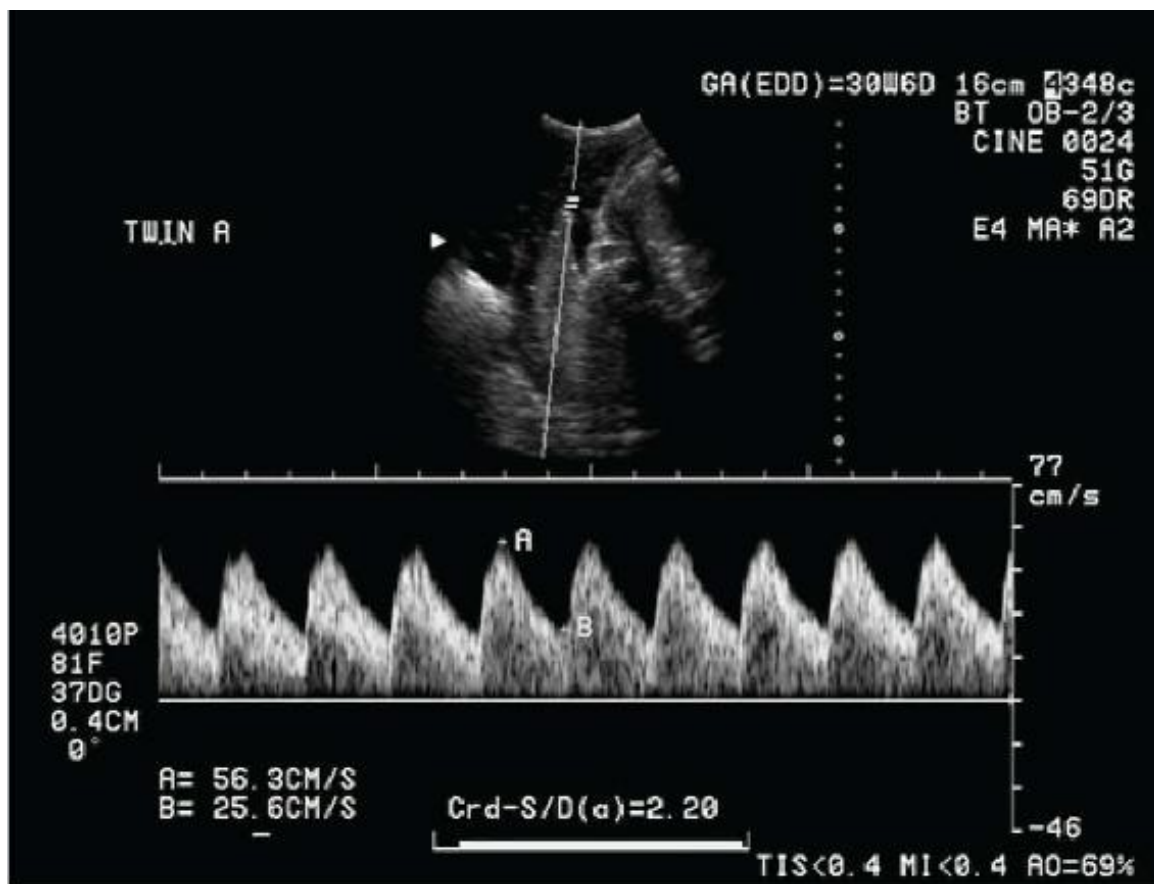

With permission, Institute for Advanced Medical Education, www.iamc.com

Figure I-12-4. Normal UA Diastolic Flow



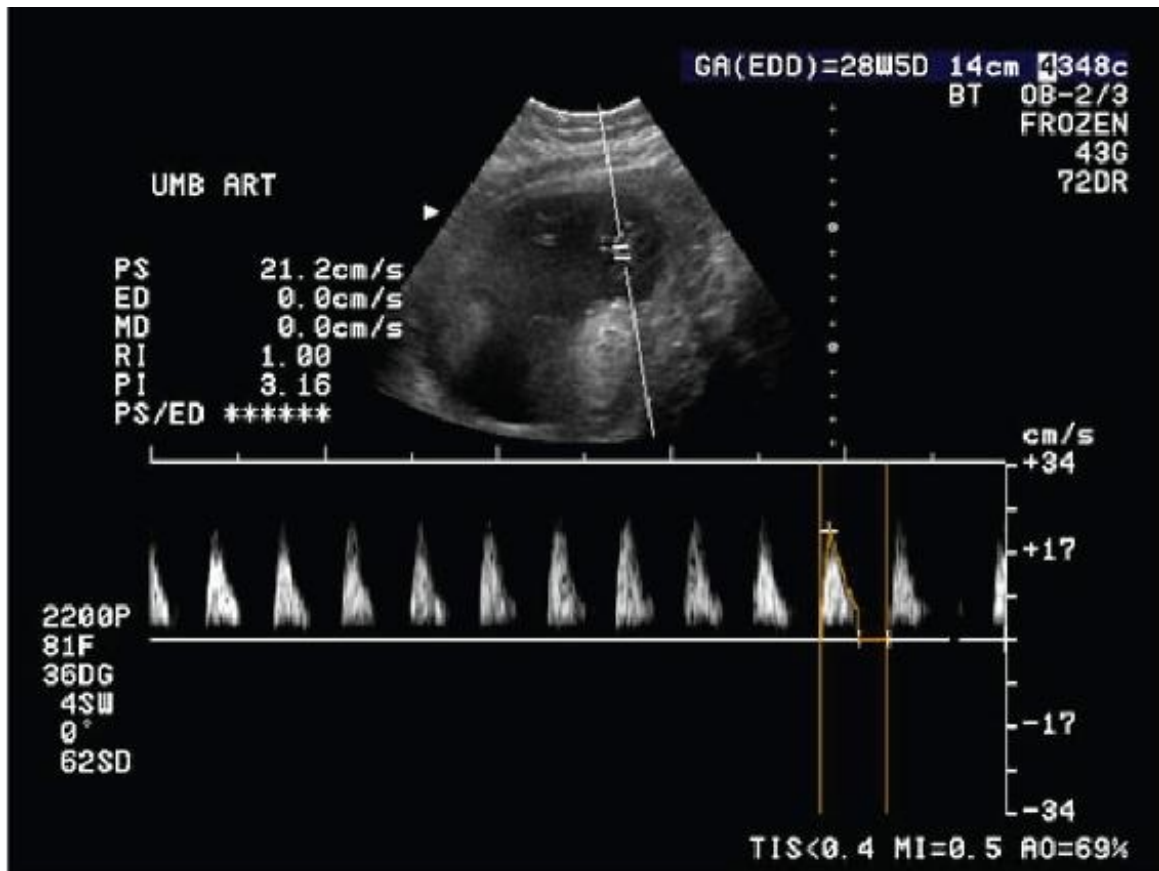

With permission, Institute for Advanced Medical Education, www.iam.edu

Figure I-12-5. Absent UA Diastolic Flow



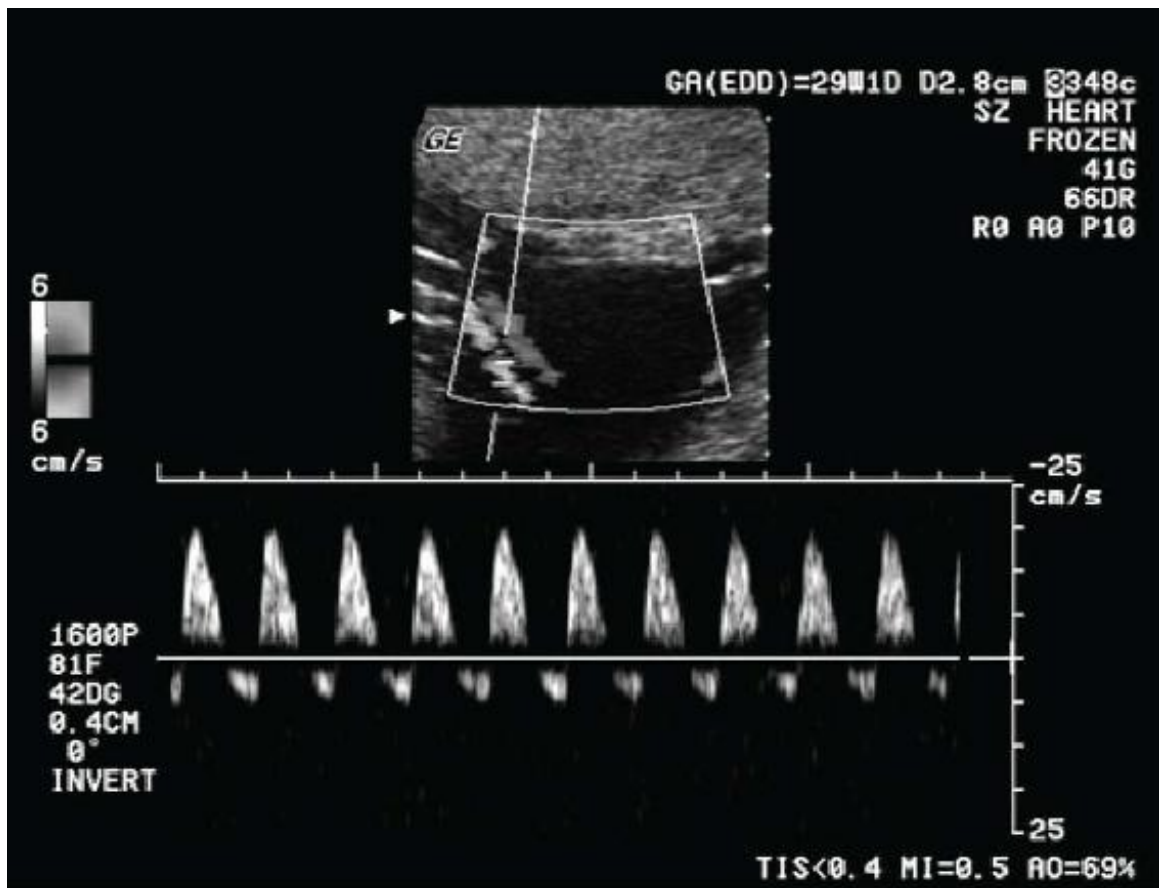

With permission, Institute for Advanced Medical Education, www.iamc.com

Figure I-12-6. Reversed Umbilical Artery Diastolic Flow

PERMEATION ORIENTATION IN CTRC

LEARNING OBJECTIVES

- List the possible fetal orientations in utero and their relation to potential complications of delivery
-

ORIENTATION IN UTERO

Orientation of the long axis of the fetus to the long axis of the uterus. The **most common lie is longitudinal** (99% of fetuses at term).

- **Longitudinal:** fetus and mother in same vertical axis
- **Transverse:** fetus at right angle to mother
- **Oblique:** fetus at 45° angle to mother

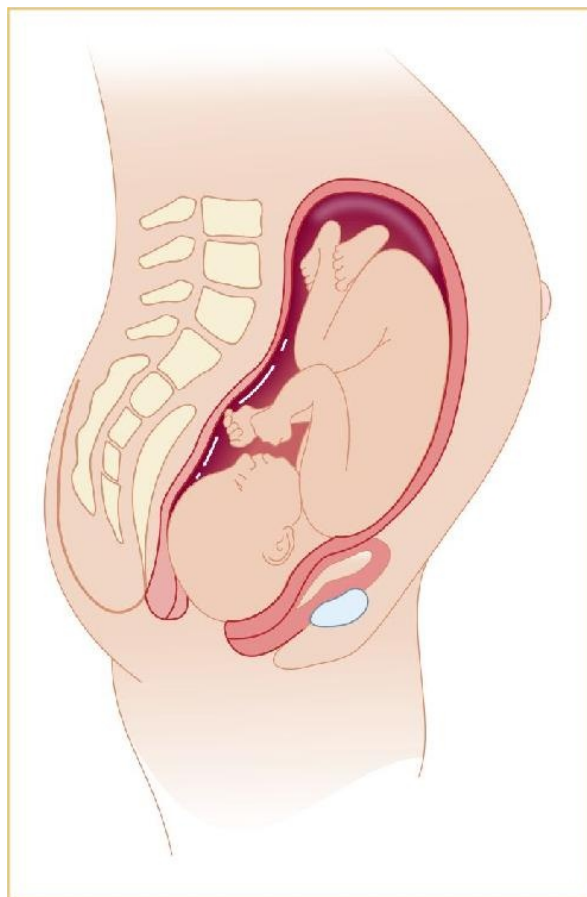

Figure I-13-1. Longitudinal Fetal Lie

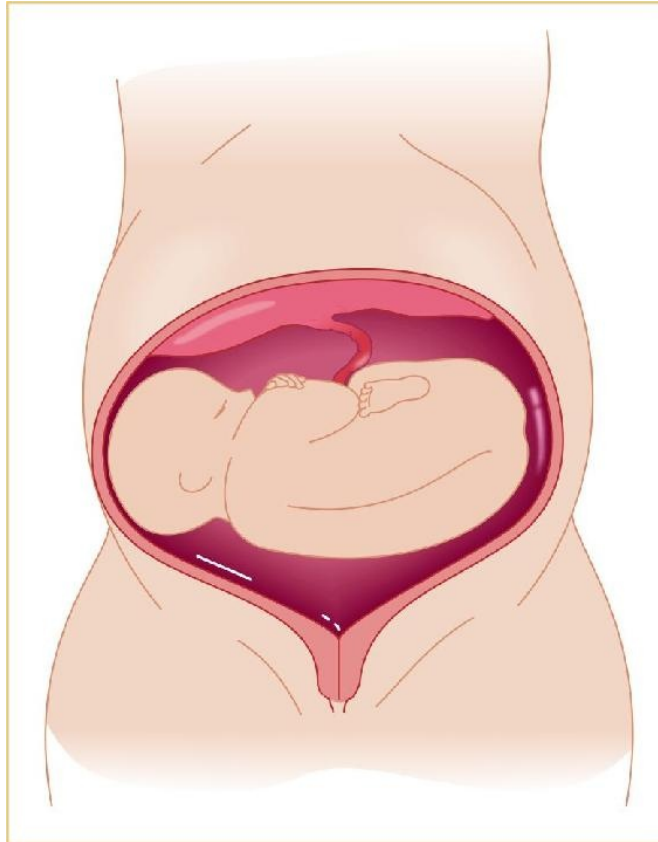

Figure I-13-2. Transverse Fetal Lie

PRESENTATION

High-Yield

Portion of the fetus overlying the pelvic inlet. The **most common presentation is cephalic** (96% of fetuses at term).

- **Cephalic:** head presents first
- **Breech:** feet or buttocks present first. The major risk of vaginal breech delivery is entrapment of the after-coming head.
 - Frank** breech means thighs are flexed and legs extended. This is the only kind of breech that potentially could be safely delivered vaginally.
 - Complete** breech means thighs and legs flexed.
 - Footling** breech means thighs and legs extended.
- **Compound:** more than one anatomic part is presenting (e.g., head and upper extremity)
- **Shoulder:** presents first

OB TRIAD

Breech Presentations

- Frank: thighs flexed, legs extended
- Complete: thighs and legs flexed
- Footling: thighs and knees extended

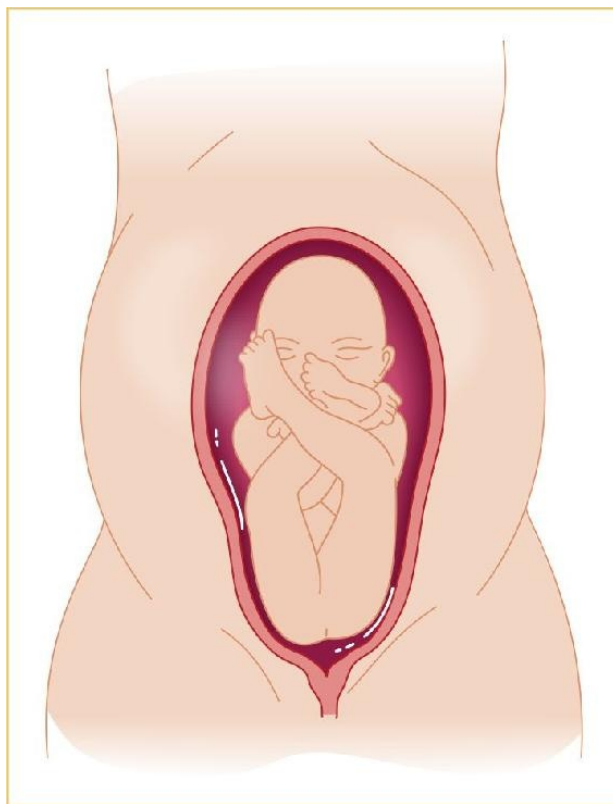

Figure I-13-3. Frank Breech

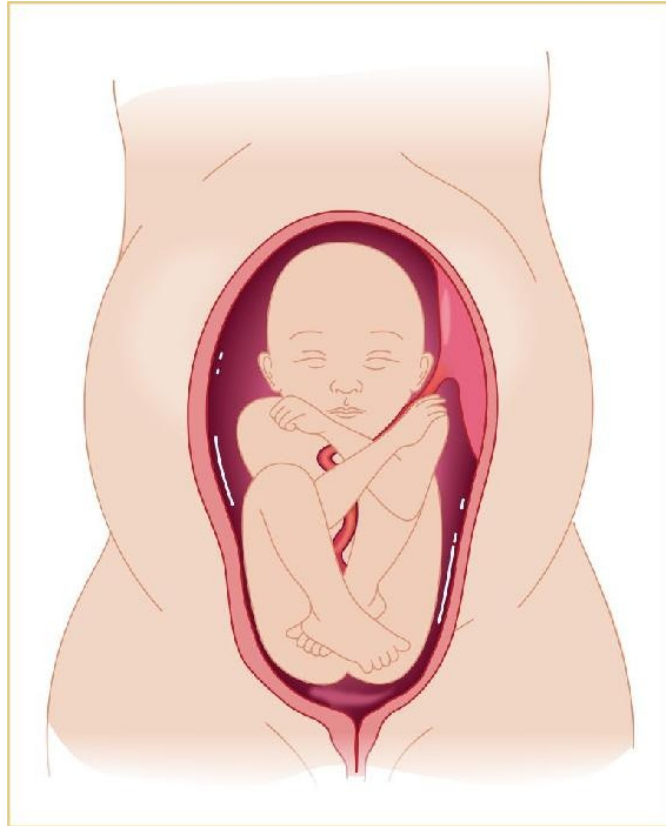

Figure I-13-4. Complete Breech



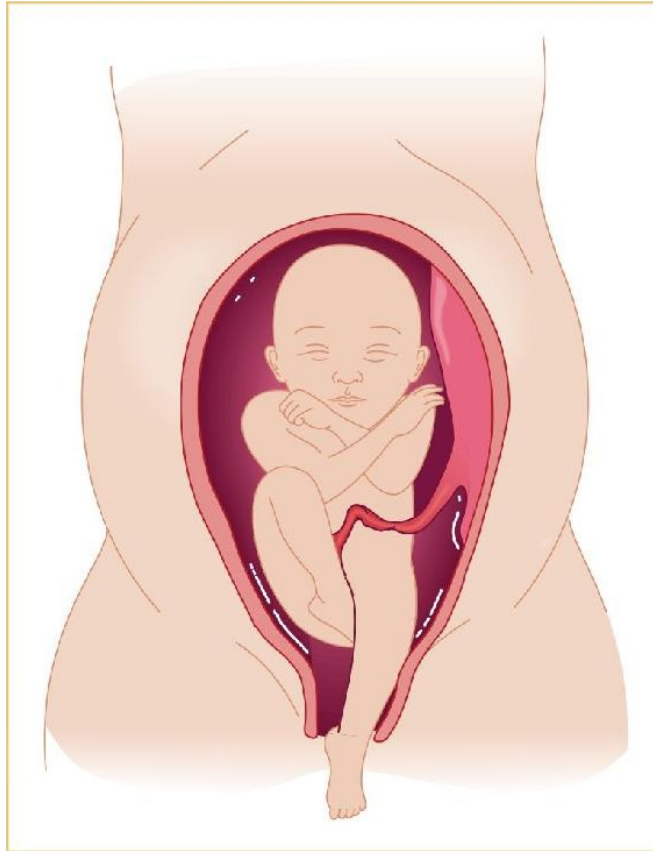

Figure I-13-5. Footling Breech

POSITION

Relationship of a definite presenting fetal part to the maternal bony pelvis. It is expressed in terms stating whether the orientation part is anterior or posterior, left or right. The **most common position at delivery is occiput anterior**.

- **Occiput:** with a flexed head (cephalic presentation)
- **Sacrum:** with a breech presentation
- **Mentum (chin):** with an extended head (face presentation)

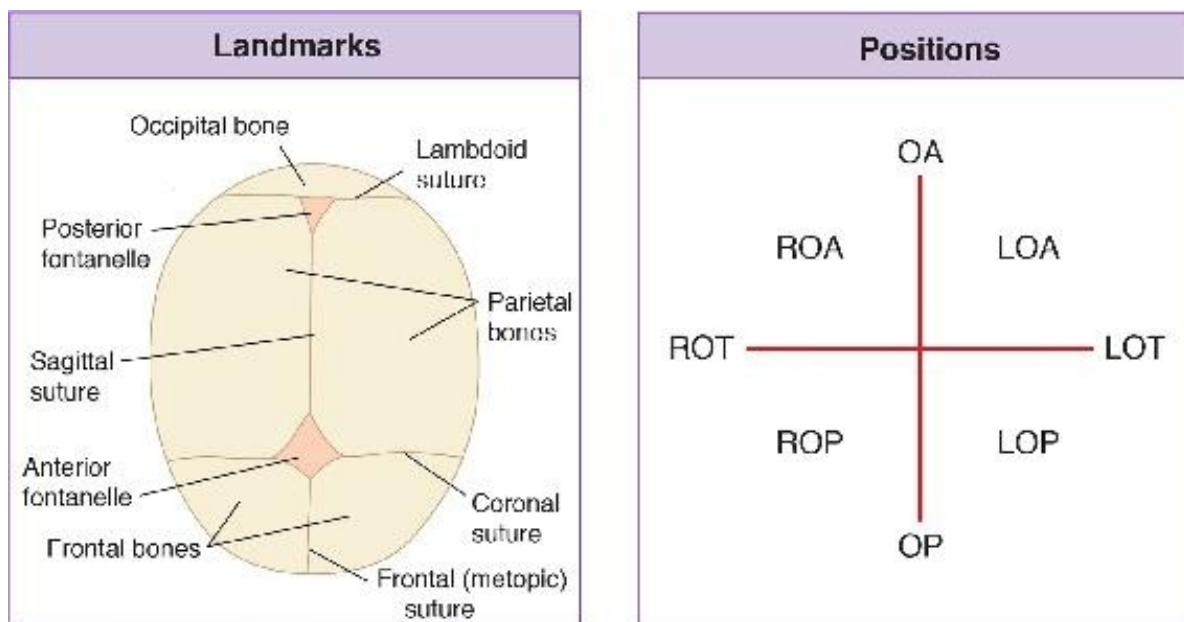

Figure I-13-6. Landmarks and Positions

ATTITUDE

Degree of extension-flexion of the fetal head with cephalic presentation. The **most common attitude is vertex.**

- **Vertex:** head is maximally flexed
- **Military:** head is partially flexed
- **Brow:** head is partially extended
- **Face:** head is maximally extended

STATION

High-Yield

Degree of descent of the presenting part through the birth canal; expressed in centimeters above or below the maternal ischial spine.

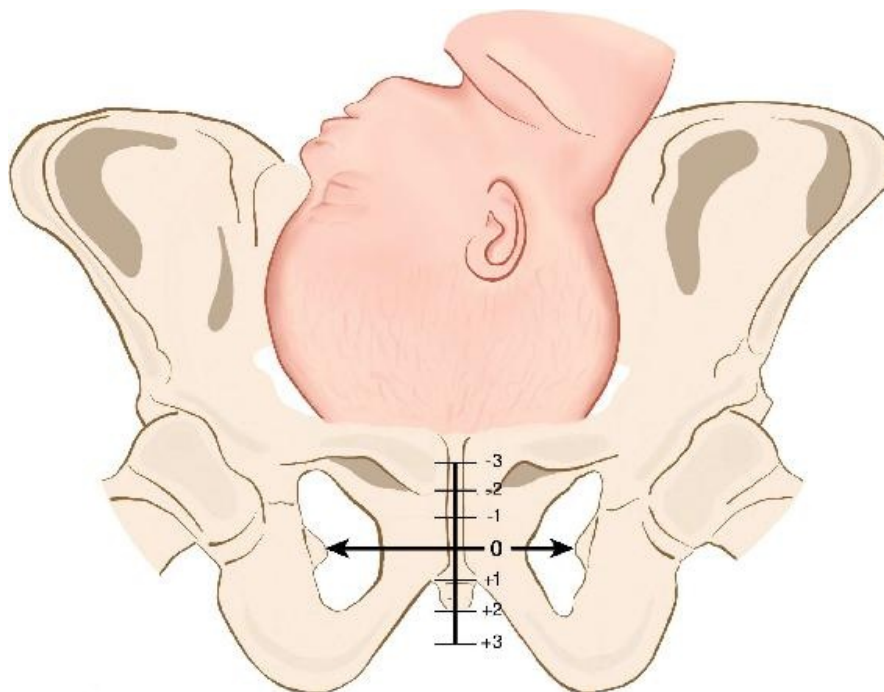

Figure I-13-7. Station of Fetal Head Descent

NORMAL AND ABNORMAL LABOR

LEARNING OBJECTIVES

- List the normal stages of labor and abnormalities that can occur in the process
 - Describe the risks and management of obstetric complications during labor
-

OVERVIEW OF LABOR

Labor is a process whereby over time regular uterine contractions bring about progressive effacement and dilation of the cervix, resulting in delivery of the fetus and expulsion of the placenta. Contractions will occur at least every 5 min lasting 30 s.

Physiology. Increasing frequency of contractions is associated with the formation of **gap junctions** between uterine myometrial cells. These events are correlated with increasing levels of **oxytocin** and **prostaglandins** along with multiplication of specific **receptors**.

Uterine Changes. The contractile **upper uterine segment**, containing mostly smooth muscle fibers, becomes thicker as labor progresses, exerting forces that expel the fetus down the birth canal. The **lower uterine segment**, containing mostly collagen fibers, passively thins out with contractions of the upper segment.

Cervical Effacement. Cervical softening and thinning occur as increasing levels of oxytocin and prostaglandins lead to breakage of **disulfide linkages** of collagen fibers, resulting in increasing water content. Effacement is often expressed in percentages with the uneffaced (0%) cervix assumed to be 2 cm long and 2 cm wide. Progressive shortening and thinning lead to full effacement (100%) in which the cervix has no length and is paper-thin.

Cervical Dilation. This occurs as the passive lower uterine segment is thinned and pulled up by the contractile upper segment. In early labor (latent phase), the

rate of dilation is slow, but at 6 cm of dilation, the rate accelerates to a maximum rate in the active phase of labor. Complete dilation is expressed as 10 cm.

Cardinal Movements of Labor. The first three steps occur **simultaneously**.

- **Engagement:** movement of the presenting part below the plane of the pelvic inlet
- **Descent:** movement of the presenting part down through the curve of the birth canal
- **Flexion:** placement of the fetal chin on the thorax

The next four steps occur **in order**.

- **Internal rotation:** rotation of the position of the fetal head in the mid pelvis from transverse to anterior-posterior
- **Extension:** movement of the fetal chin away from the thorax
- **External rotation:** rotation of the fetal head outside the mother as the head passes through the pelvic outlet
- **Expulsion:** delivery of the fetal shoulders and body

STAGES OF LABOR

Labor refers to the complex process through which **uterine contractions** bring about progressive **dilation**/opening and **effacement**/thinning of the cervix leading to descent of the fetus through the birth canal ending with expulsion of the neonate from the mother's body.

A labor curve shows the change in cervical dilation over time. **Older studies** (Friedman, 1954) were based on 500 women at a single U.S. hospital. That labor curve is not applicable to today's obstetric patients. Today's population has a higher BMI than 60 years ago. This, along and changing obstetric and anesthesia practices, have led to new normal labor curves based on more current data.

Newer studies (Zhang et al, 2010) based on >60,000 laboring women at 19 U.S. medical centers produce contemporary labor curves and norms which differ significantly from the older Friedman data. The new data suggest the following:

- **Transition from latent to active phase is at 6 cm**, rather than 4 cm.
- Rate of active phase cervical **dilation curve is much slower** than previously thought.

Labor Stage	Definition	Function	Duration
Stage 1—Latent phase Effacement	Begins: onset of regular uterine contractions Ends: acceleration of cervical dilation	Prepares cervix for dilation	<20 hours in primipara <14 hours in multipara
Stage 1—Active	Begins: acceleration of cervical dilation Ends:	Rapid	≥0.7

phase Dilation	10 cm (complete)	cervical dilation	cm/hours primipara ≥1.0 cm/hours multipara
Stage 2 Descent	Begins: 10 cm (complete) Ends: delivery of baby	Descent of the fetus	<3 hours in primipara <2 hours in multipara Add 1 hour if epidural
Stage 3 Expulsion	Begins: delivery of baby Ends: delivery of placenta	Delivery of placenta	<30 minutes

Table 14-1. Stages of Labor

Stage 1 begins with onset of regular uterine contractions and ends with complete cervical dilation at 10 cm. Identification when regular contractions began is often imprecise. Stage 1 of labor is divided into a **latent** and an **active** phase.

- **Latent phase** begins with onset of regular contractions and ends with the acceleration of cervical dilation. Its **purpose** is to soften and efface the cervix preparing it for rapid dilation

Minimal descent of the fetus through the birth canal occurs.

Rate of dilation is slower than previous studies showed and is similar in both multiparas and nulliparas.

Both nulliparas and multiparas may take up **6 h** to dilate from 4–5 cm; and up to **3 h** to dilate from 5–6 cm.

Although the upper limit of latent phase **duration** may be up to **20 h** in a primipara and up to **14 h** in a multipara, this is never an indication for cesarean section.

- **Active phase** begins with cervical dilation acceleration ending with complete cervical dilation. Cervical dilation of 6 cm should be considered the threshold for active phase.

Cardinal movements of labor occur, with beginning descent of the fetus in the latter part of this phase.

Slow but progressive labor in first stage of labor is normal and should **not be indication for cesarean delivery**.

Main abnormality is **arrest of active phase** (reserve this diagnosis for women ≥ 6 cm of dilation with ruptured membranes who show no cervical change despite **4 h of adequate uterine activity** or **≥ 6 h of oxytocin administration with inadequate uterine activity**).

Stage 2 begins with complete cervical dilation and ends with delivery of the fetus. Its **purpose** is **descent of the fetus** through the birth canal.

- Whereas in stage 1 **uterine contractions** are the only force that acts on cervical dilation, in stage 2 **maternal pushing efforts** are vitally important to augment the uterine contractions to bring about descent of the fetal presenting part.
- No absolute maximum length of time spent in stage 2 of labor, after which all women should undergo operative delivery, has been identified.
- Main abnormality is **prolonged second stage**.
- **Duration of stage 2** may be up to 3 h in a primipara (4 h with epidural) or 2 h in a multipara (3 h with epidural).

Stage 3 begins with delivery of the fetus and ends with expulsion of the placenta. The mechanism of placental separation from the uterine wall is dependent on myometrial contractions shearing off the anchoring villi. This is usually augmented with IV oxytocin infusion.

- **Signs of stage 3** include gush of blood vaginally, change of the uterus from long to globular, or “lengthening” of the umbilical cord
- **Duration** may be up to 30 minutes in all women.
- Main abnormality is **prolonged third stage**.

Stage 4 is not an official stage of labor but rather a critical 2 h period of close observation of the parturient immediately after delivery. Vital signs and vaginal bleeding are monitored to recognize and promptly treat preeclampsia and postpartum hemorrhage.

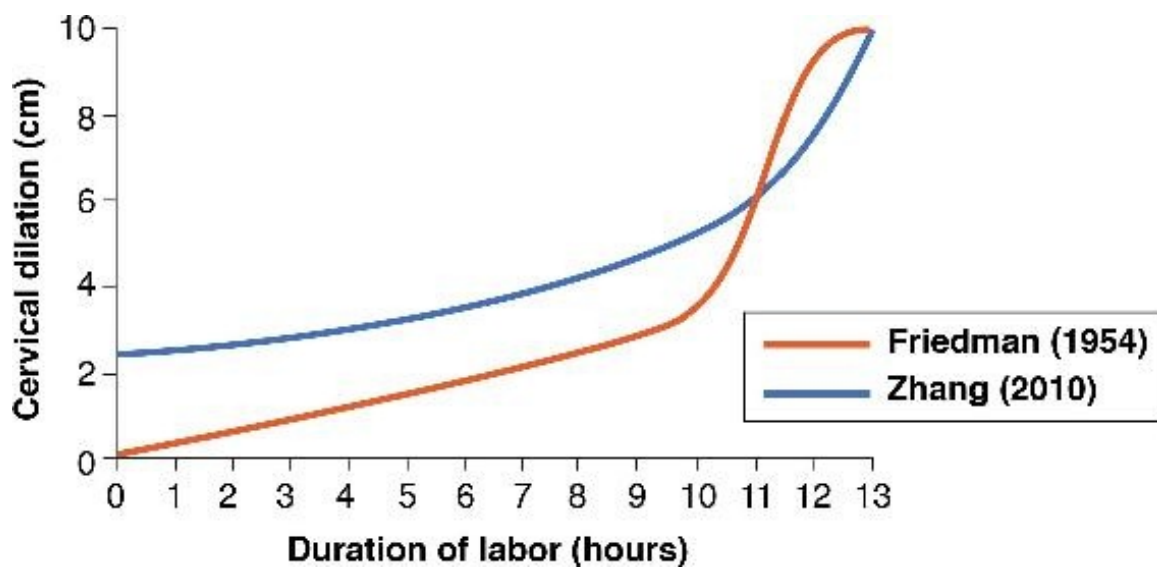

Figure I-14-1. Old versus New Labor Curves

CONDUCT OF NORMAL SPONTANEOUS LABOR

A 20-year-old primigravida comes to the maternity unit at 39 weeks' gestation complaining of regular uterine contractions every 3 min for the past 6 h. The contractions are becoming more frequent. She denies any vaginal fluid leakage. Vital signs are blood pressure 125/75 mm Hg, pulse 80 beats/min, respirations 17 breaths/min. On pelvic examination the fetus is cephalic presentation at -1 station. The cervix is 5 cm dilated, 90% effaced, and soft and anterior in position. On the electronic fetal monitor (EFM) the fetal heart rate baseline is 135 beats/min with moderate variability, frequent accelerations, and no decelerations. How will you manage this patient?

PREADMISSION

The parturient is not admitted to the maternity unit until cervical dilation is at least 4–5 cm, unless premature membrane rupture has occurred. Fetal presentation is confirmed to be cephalic.

ADMISSION

On admission intravenous access is established, and oral clear liquid may be ingested. The patient is allowed whatever position is comfortable; however, the lateral recumbent position is encouraged as it optimizes uteroplacental blood flow.

FIRST STAGE

The fetal heart rate is assessed, usually with continuous electronic monitoring. Cervical dilation and fetal head descent are followed through appropriately spaced vaginal examinations. Amniotomy is performed in the active phase when the fetal head is well applied to the cervix. Obstetric analgesia is administered at patient request.

SECOND AND THIRD STAGES

Maternal pushing efforts augment uterine contractions in the second stage of labor. An episiotomy is not routine but is performed as indicated. After delivery of the fetus, the placenta is allowed to spontaneously separate, after which IV oxytocin is administered to prevent uterine atony and bleeding.

RECOVERY PERIOD

For the first 2 hours postpartum, the parturient is observed closely for excessive bleeding and development of preeclampsia.

ABNORMAL LABOR

PROLONGED LATENT PHASE

A 29-year-old multigravida at 40 weeks' gestation is being observed in the maternity unit. She states she has been having regular uterine contractions for 24 h but cervical dilation remains at 1–2 cm. Her vital signs are stable. EFM tracing is reassuring regarding fetal status.

OB TRIAD

Prolonged Latent Phase

- Pregnant with regular uterine contractions
- Cervix dilated 2 cm
- No cervical change in 14 h

Diagnosis. Prolonged latent phase requires that, in the face of regular uterine contractions, the cervical dilation is <6 cm for a duration of >20 h in a primipara or >14 h in a multipara.

Cause. Latent-phase abnormalities are most commonly caused by injudicious analgesia. Other causes are contractions, which are hypotonic (inadequate frequency, duration, or intensity) or hypertonic (high intensity but inadequate duration or frequency).

Management. This involves (a) therapeutic rest with narcotics or sedatives, (b) oxytocin administration, or (c) amniotomy. Cesarean delivery is never appropriate management for prolonged latent phase.

ARRESTED ACTIVE PHASE

High-Yield 

A 22-year-old primigravida at 39 weeks' gestation has progressed in labor to 8 cm of cervical dilation but has not changed for 3 h. Her vital signs are stable. EFM tracing is reassuring regarding fetal status.

OB TRIAD

Active Phase Arrest

- Pregnant with regular uterine contractions
- Cervix dilated 8 cm
- No cervical change in 4 h

Diagnosis. Arrested active phase is diagnosed if membranes are ruptured and cervical dilation has not changed for (a) ≥ 4 h with adequate uterine contractions or (b) ≥ 6 h of IV oxytocin administration with inadequate uterine contractions.

Causes. Active-phase abnormalities may be caused by either abnormalities of the **passenger** (excessive fetal size or abnormal fetal orientation in the uterus), abnormalities of the **pelvis** (bony pelvis size), or abnormalities of **powers** (dysfunctional or inadequate uterine contractions).

Management. This is directed at assessment of uterine contraction quality. Contractions should occur every 2–3 min and last 45–60 s with 50 mm Hg intensity. If contractions are hypotonic, IV oxytocin is administered. If contractions are hypertonic, give morphine sedation. If contractions are adequate, proceed to emergency cesarean section.

PROLONGED SECOND STAGE

High-Yield

A 20-year-old primigravida at 41 weeks' gestation has progressed in labor to 10 cm of cervical dilation and has been pushing for the past 3 h. The fetus is cephalic presentation, right occiput transverse position. The fetal head has not descended below +2 station. Her vital signs are stable. EFM tracing is reassuring regarding fetal status.

OB TRIAD

Second-Stage Arrest

- Pregnant with regular uterine contractions
- 10 cm dilation at +1 station
- No descent change in 3 h

Diagnosis.

- **Nulliparous** women: After complete dilation, no progress in either **descent or rotation** of the fetus after ≥ 3 h without epidural anesthesia and ≥ 4 h with epidural anesthesia.
- **Multiparous** women: After complete dilation, no progress in either **descent or rotation** of the fetus after ≥ 2 h without epidural anesthesia and ≥ 3 h with epidural anesthesia.

Management. This involves assessment of uterine contractions and maternal pushing efforts. IV oxytocin can strengthen the contractions. Enhanced coaching to optimize maternal pushing should be utilized as needed. If they are both adequate, assess whether the fetal head is engaged. If the head is not engaged, proceed to emergency cesarean. If the head is engaged, consider a trial of either obstetric forceps or a vacuum extractor delivery.

PROLONGED THIRD STAGE

High-Yield 

A 20-year-old primigravida at 39 weeks' gestation underwent a spontaneous vaginal delivery 40 min ago of a healthy 3,500 g daughter. However, the placenta has still not delivered. Her vital signs are stable.

Diagnosis. Failure to deliver the placenta within 30 minutes.

Cause. May be inadequate uterine contractions. If the placenta does not separate in spite of IV oxytocin stimulation of myometrium contractions, think of abnormal placental implantation (e.g., placenta **accreta**, placenta **increta**, and placenta **percreta**).

Management. May require manual placental removal or rarely even hysterectomy.

OBSTETRIC COMPLICATIONS DURING LABOR

PROLAPSED UMBILICAL CORD

High-Yield



OB TRIAD

Prolapsed Umbilical Cord

- Pregnant with regular uterine contractions
- Amniotomy at -2 station
- Severe variable decelerations

A 34-year-old multigravida with a known uterine septum comes to the maternity unit at 34 weeks' gestation complaining of regular uterine contractions. She underwent a previous cesarean at 37 weeks' gestation for breech presentation. Pelvic examination determines that the fetus is a footling breech. Her cervix is 6 cm dilated with bulging membranes. During the examination, the patient's bag of waters suddenly ruptures, and a loop of umbilical cord protrudes through the cervix between the fetal extremities.

Umbilical cord prolapse is an obstetric emergency because if the cord gets compressed, fetal oxygenation will be jeopardized, with potential fetal death.

Prolapse can be **occult** (the cord has not come through the cervix but is being compressed between the fetal head and the uterine wall), **partial** (the cord is between the head and the dilated cervical os but has not protruded into the vagina), or **complete** (the cord has protruded into the vagina).

Risk Factors. Rupture of membranes with the presenting fetal part not applied firmly to the cervix, malpresentation.

Management. Do not hold the cord or try to push it back into the uterus. Place the patient in knee-chest position, elevate the presenting part, avoid palpating the cord, and perform immediate cesarean delivery.

SHOULDER DYSTOCIA

High-Yield 

A 20-year-old primigravida at 39 weeks' gestation was pushing in the second stage of labor for 90 min and has just delivered the fetal head. However, in spite of vigorous pushing efforts by the mother and moderate traction on the fetal head, you are unable to deliver the anterior shoulder. Since delivery of the fetal head, 30 s has passed. The fetal heart rate is now 70 beats/min.

OB TRIAD

Shoulder Dystocia

- Second stage of labor
- Head has delivered
- No further delivery of body

Diagnosis. This diagnosis is made when delivery of the fetal shoulders is delayed after delivery of the head. It is usually associated with fetal shoulders in the anterior-posterior plane, with the anterior shoulder impacted behind the pubic symphysis. It occurs in 1% of deliveries and may result in permanent neonatal neurologic damage in 2% of cases.

Risk Factors. Include **maternal diabetes**, obesity, and postdates pregnancy, which are associated with fetal macrosomia. Even though incidence increases with birth weight, half of shoulder dystocias occur in fetuses <4,000 grams.

Management. Includes suprapubic pressure, maternal thigh flexion (McRobert's maneuver), internal rotation of the fetal shoulders to the oblique plane (Wood's "corkscrew" maneuver), manual delivery of the posterior arm, and Zavanelli maneuver (cephalic replacement).

OBSTETRIC LACERATIONS

Perineal lacerations are classified by the extent of tissue disruption between the vaginal introitus and the anus.

- **First degree:** involve only the vaginal mucosa. Suture repair is often not needed
- **Second degree:** involve the vagina and the muscles of the perineal body but do not involve the anal sphincter; suturing is necessary
- **Third degree:** involve the vagina, the perineal body, and the anal sphincter but not the rectal mucosa; suturing is necessary to avoid anal incontinence
- **Fourth degree:** involve all the way from the vagina through to the rectal mucosa; complications of faulty repair or healing include rectovaginal fistula

EPISIOTOMY

This is a surgical incision made in the perineum to enlarge the vaginal opening and assist in childbirth. It is one of the most common female surgical procedures. American-trained physicians tend to prefer a midline episiotomy whereas British-trained physicians tend to perform mediolateral episiotomies. It is not practiced routinely in the United States today because the arguments made in its favor **have not been shown** to have scientific support.

- **False arguments:** less perineal pain; more rapid return of sexual activity; less urinary incontinence; less pelvic prolapse
- **Disadvantages:** more perineal pain than with lacerations; longer return to sexual activity; more extensions into the anal sphincter and rectum
- **Possible indications:** shoulder dystocia, non-reassuring fetal monitor tracing, forceps or vacuum extractor vaginal delivery, vaginal breech delivery, narrow birth canal

OBSTETRIC ANESTHESIA

LEARNING OBJECTIVES

- Differentiate the physiology of anesthesia as applied to a pregnant versus a non-pregnant woman
 - Describe possible anesthetic complications and management strategies
-

PHYSIOLOGY

Pain relief from uterine contractions and cervical dilation in **stage 1 of labor** involves thoracic nerve roots, T10 to T12. Pain relief from perineal distention in **stage 2 of labor** involves sacral nerve roots, S2 to S4.

- Pregnancy predisposes to hypoxia because of decreased functional residual capacity.
- Placental transfer of medications exposes the fetus to lipid-soluble anionic substances.
- Antacids should be given prophylactically because of delayed gastric emptying time in pregnancy.
- Uterus should be laterally displaced to avoid inferior vena cava compression in the supine position.

ANESTHETIC OPTIONS DURING LABOR

Intravenous agents include sedatives, which are frequently given in the active phase of labor. **Advantages** include ease of administration and inexpensive cost. **Disadvantages** include neonatal depression if given close to delivery. The neonate may need administration of **naloxone** to reverse the effect.

OB TRIAD

Paracervical Block Effect

- Term pregnancy in active labor
- Local anesthetic injection into cervix
- Immediate fetal bradycardia

Paracervical block is a mode of conduction anesthesia that involves bilateral transvaginal local anesthetic injection to block **Frankenhauser' ganglion** lateral to the cervix. It is administered in the active phase of labor. **Disadvantages** include temporary high levels of local anesthetic in the uterus that may lead to **transitory fetal bradycardia**, which is managed conservatively.

Pudendal block is a mode of conduction anesthesia that involves bilateral transvaginal local anesthetic injection to block the pudendal nerve as it passes by the ischial spines. It is administered in stage 2 of labor to provide perineal anesthesia.

OB TRIAD

Epidural Block Side Effect

- Pregnancy in active labor
- Conduction anesthesia given
- ½ body numb; ½ body pain

Epidural block is a mode of conduction anesthesia that involves injection of local anesthetic into the epidural space to block the lumbosacral nerve roots during both stages 1 and 2 of labor. **Advantages** include use for either vaginal delivery or cesarean section. **Disadvantages** include patchy block from nonuniform spread of the local anesthetic around the nerve roots. **Complications** include hypotension from peripheral vascular dilation owing to sympathetic blockade and spinal headache from inadvertent dural puncture, as well as CNS bleeding or infection (rare). Hypotension is treated with IV fluids and IV ephedrine. Spinal headache is treated with IV hydration, caffeine, or blood patch.

OB TRIAD

High Spinal (Intrathecal)

- Pregnancy in active labor
- Conduction anesthesia given
- Patient stops breathing

Spinal block is a mode of conduction anesthesia that involves injection of local anesthetic into the subarachnoid space to block the lumbosacral nerve roots. It is used as a saddle block for stage 2 of labor and for cesarean delivery. **Advantages** are complete predictable anesthesia. **Complications** include hypotension from peripheral vascular dilation because of sympathetic blockade (common) and spinal headache (rare), as well as CNS bleeding or infection (rare).

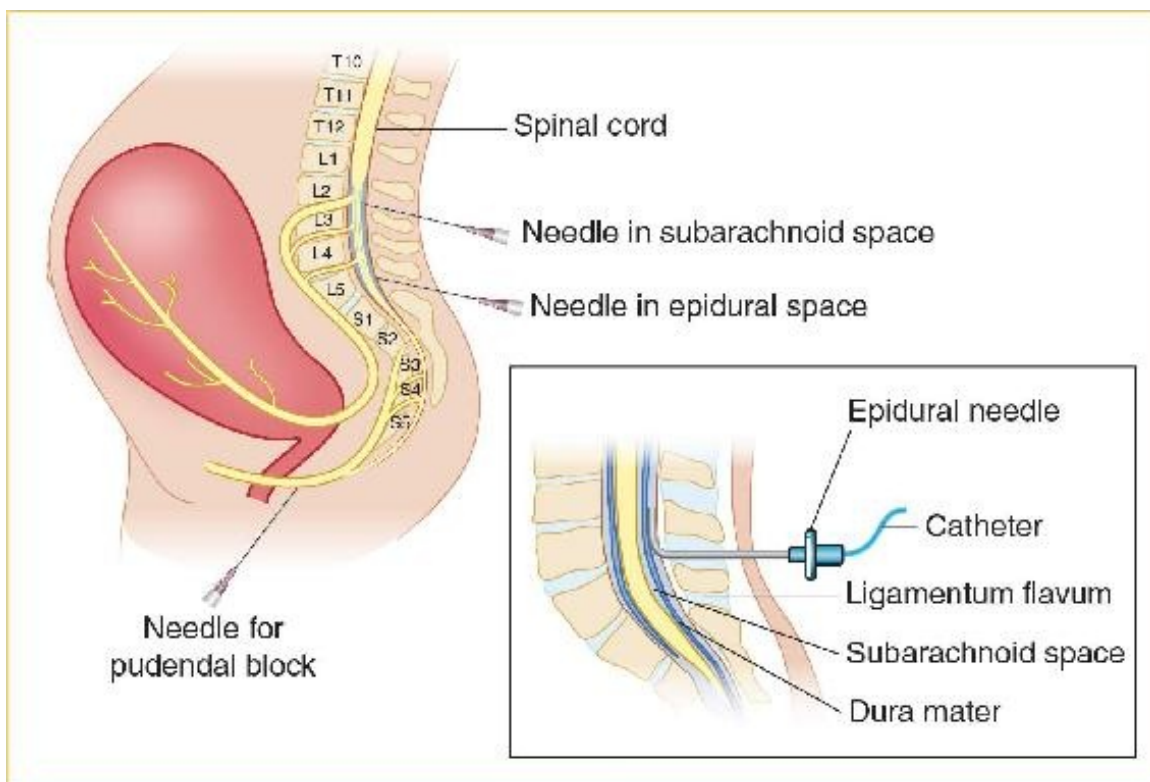

Figure I-15-1. Anesthetic Options During Labor

General anesthesia is seldom used for vaginal delivery and rarely for cesarean section. **Indications** include need for rapid emergency delivery and maternal medical conditions in which conduction anesthesia is unsafe (e.g., blood dyscrasia, thrombocytopenia). **Complications** include aspiration pneumonia, atelectasis, and uterine atony (associated with inhalation agents, e.g., halothane, enflurane).

INTERNATIONAL MONITORING

LEARNING OBJECTIVES

- Describe the appropriate use of intrapartum fetal monitoring including FHR monitoring, fetal pH assessment, and category III fetal monitoring tracings
 - Describe intrauterine resuscitation
-

FETAL HEART RATE MONITORING

Normal fetal heart rate (FHR) findings are highly reassuring of fetal well-being. Abnormal FHR findings are poor predictors of fetal compromise. Wide usage of electronic FHR monitoring has not lowered the rate of cerebral palsy (CP) because the antecedents of CP appear not to be intrapartum events, but rather antenatal events. The false-positive rate for electronic FHR monitoring for predicting CP is >99%.

Both of the following modalities are equivalent in predicting fetal outcome.

- **Intermittent auscultation** of FHR is performed with a fetoscope using auditory FHR counting averaged for 10–15 s.
- **Electronic monitoring** measures the milliseconds between consecutive cardiac cycles giving an instantaneous FHR continuously.

EXTERNAL DEVICES

High-Yield

External devices (**most common**) are placed on the uterine fundus. **Advantages** are utilization before significant cervical dilation and membrane rupture.

Disadvantages are poor quality tracing with maternal obesity and maternal discomfort from the device belts.

- **Fetal.** A continuous ultrasound transducer picks up fetal cardiac motion but also can register maternal great vessel pulsations.
- **Contractions.** A tocographic transducer device senses the change in uterine wall muscle tone. It can measure the beginning and ending of contractions but cannot assess contraction intensity.

INTERNAL DEVICES

High-Yield

Internal devices are placed through the dilated cervix. **Advantages** include optimum signal quality, which is unaffected by maternal obesity. **Disadvantages** include limitation to labor when cervical dilation and membrane rupture have occurred.

- **Fetal.** A direct scalp electrode precisely senses each QRS complex of the fetal cardiac cycle. Complications can include fetal scalp trauma and infection.
- **Contractions.** An intrauterine pressure catheter (IUPC) placed into the uterine cavity precisely registers intrauterine hydrostatic changes with each contraction.

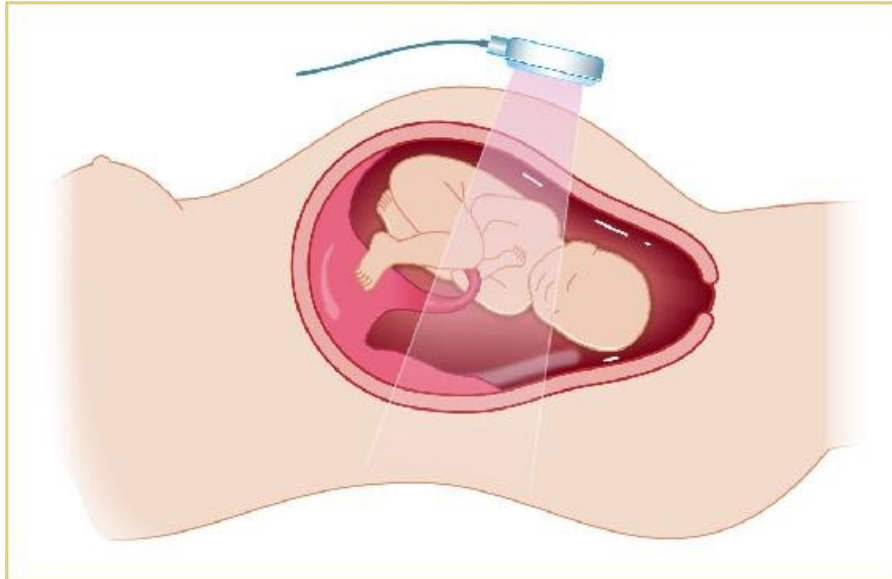

Figure I-16-1. Electronic Fetal Heart Rate Monitor

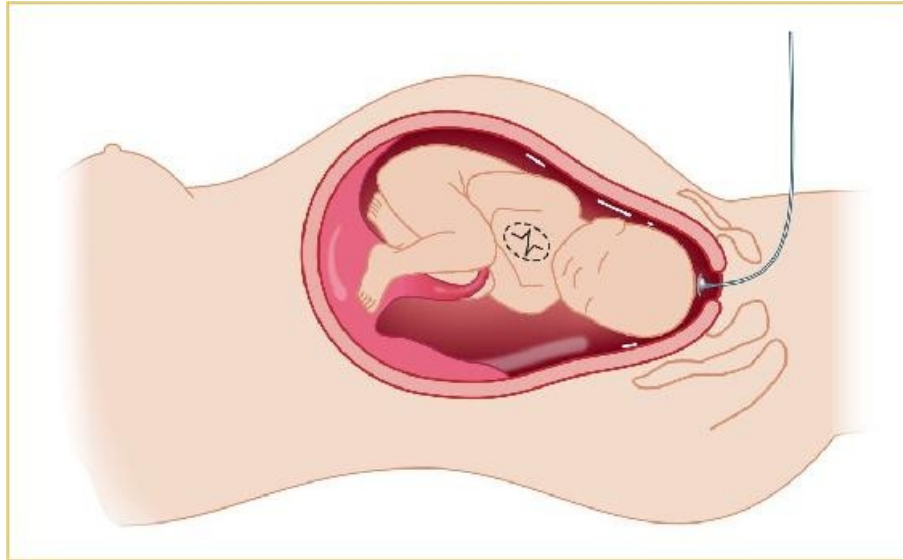

Figure I-16-2. Internal Fetal Heart Rate Monitor

INTRAPARTUM FETAL HEART RATE MONITORING

DEFINITIONS

High-Yield 

Baseline Fetal Heart Rate (FHR): The mean FHR rounded to increments of 5 beats/min during a 10-minute segment. Normal FHR baseline is 110–160 beats/minute.

Tachycardia: FHR baseline is >160 beats/min.

- Non-hypoxic explanations include:
 - Maternal:** medications (β -adrenergic agonists [terbutaline], atropine, scopolamine), fever, thyrotoxicosis
 - Fetal:** repetitive accelerations (from fetal movements), fetal tachyarrhythmias, prematurity

Bradycardia: FHR baseline is <110 beats/min.

- Non-hypoxic explanations include:
 - Maternal medications:** β -adrenergic blockers, local anesthetics
 - Fetal arrhythmia:** congenital heart block (associated with maternal lupus)

Baseline variability describes fluctuations in the baseline FHR that are irregular in amplitude and frequency. It is a reflection of the autonomic interplay between

the sympathetic and parasympathetic nervous system.

- **Absent** amplitude range undetectable
- **Minimal** amplitude range detectable but ≤ 5 beats/min
- **Moderate** (normal): amplitude range 6–25 beats/min
- **Marked**: amplitude range >25 beats/min

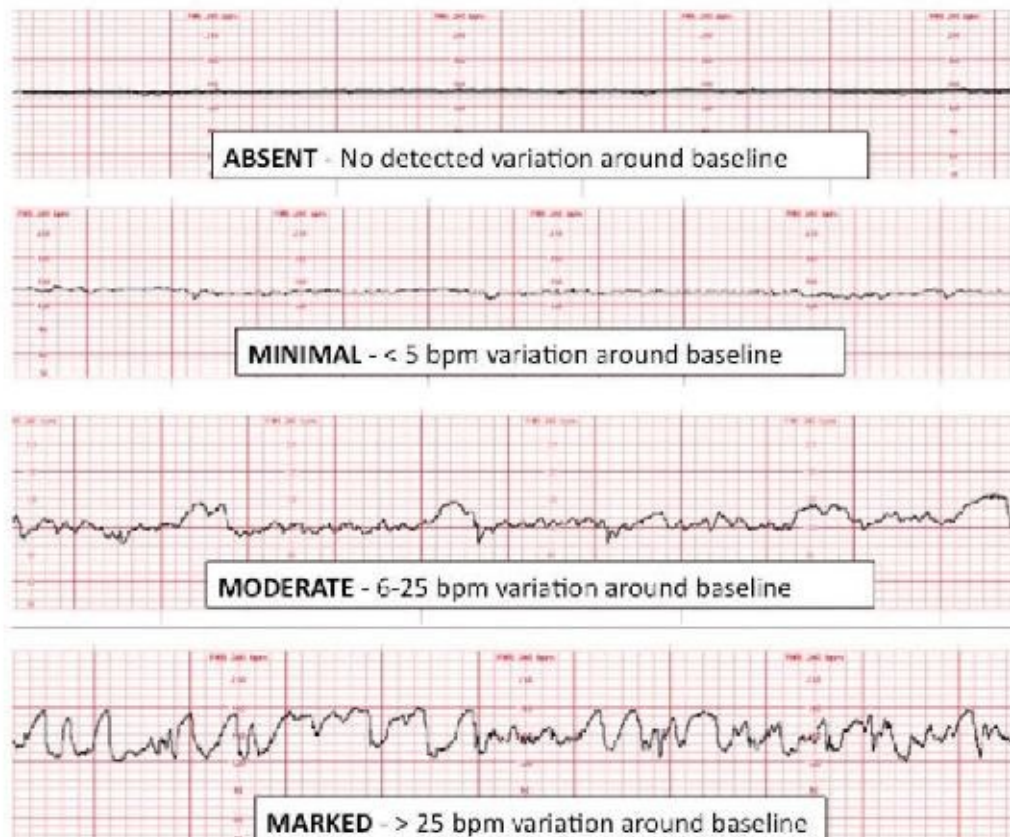

Figure I-16-3. Fetal Heart Rate Baseline Variability

Acceleration: A visually apparent **abrupt** increase (onset to peak in <30 seconds) in the FHR. These are mediated by the sympathetic nervous system in response to fetal movements or **scalp stimulation**.

- **At ≥ 32 weeks gestation**, an acceleration has a peak of >15 beats/min above

baseline, with a duration of >15 seconds but < 2 min from onset to return.

- **At <32 weeks gestation**, an acceleration has a peak of ≥ 10 beats/min above baseline, with a duration of ≥ 10 sec but < 2 min from onset to return.

OB TRIAD

Early Decelerations

- Gradual drop of FHR
- Gradual return of FHR
- Mirror image of contraction

Early deceleration: A visually apparent usually symmetrical **gradual** decrease and return of the FHR associated with a uterine contraction. These are mediated by parasympathetic stimulation and occur in response to **head compression**.

- A gradual FHR decrease is defined as from the onset to the FHR nadir of ≥ 30 seconds.
- The decrease in FHR is calculated from the onset to the nadir of the deceleration.
- The nadir of the deceleration occurs at the same time as the peak of the contraction.

OB TRIAD

Late Decelerations

- Gradual drop of FHR
- Gradual return of FHR
- Delayed in relation to contractions

Late deceleration: A visually apparent usually symmetrical **gradual** decrease and return of the FHR associated with a uterine contraction. These are mediated by either vagal stimulation or myocardial depression and occur in response to **placental insufficiency**.

- A gradual FHR decrease is defined as from the onset to the FHR nadir of ≥ 30 seconds.
- The decrease in FHR is calculated from the onset to the nadir of the deceleration.
- The deceleration is delayed in timing, with the nadir of the deceleration occurring after the peak of the contraction.

OB TRIAD

Variable Decelerations

- Abrupt drop of FHR
- Sudden return of FHR
- Variable in relation to contractions

Variable deceleration: A visually apparent **abrupt** decrease in FHR. These are mediated by **umbilical cord compression**.

- An abrupt FHR decrease is defined as from the onset of the deceleration to the beginning of the FHR nadir of <30 seconds.
- The decrease in FHR is calculated from the onset to the nadir of the deceleration.
- The decrease in FHR is ≥ 15 beats per minute, lasting ≥ 15 seconds, and <2 minutes in duration.

Sinusoidal pattern: A visually apparent, smooth, sine wave-like undulating pattern in FHR baseline with a cycle frequency of 3–5/min which persists for ≥ 20 min.

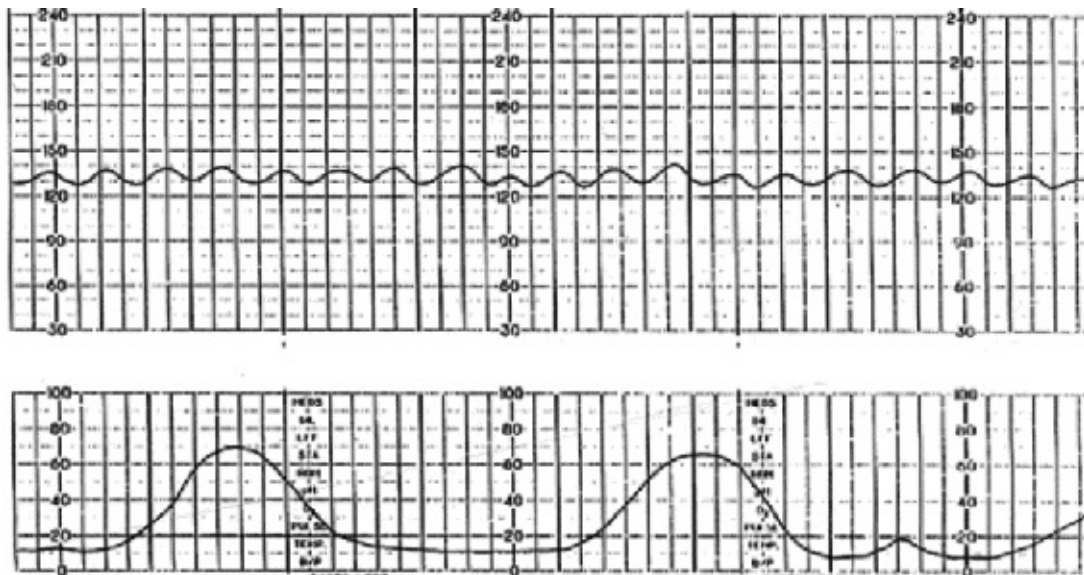

Figure I-16-4. Sinusoidal Fetal Heart Rate Pattern

FETAL HEART RATE CATEGORIES

High-Yield

A **three-tiered system** for the categorization of FHR patterns is recommended. Categorization evaluates the fetus at that point in time; tracing patterns can and will change. FHR tracing may move back and forth between the categories depending on the clinical situation and management strategies used.

NOTE

Remember, FHR tracing patterns provide information only on the current acid–base status of the fetus.

Category I: FHR tracings are normal

Criteria include all of the following:

- **Baseline rate:** 110–160 beats/min
- **Baseline FHR variability:** moderate
- **Late or variable decelerations:** absent
- **Early decelerations:** present or absent
- **Accelerations:** present or absent

Category II: FHR tracings are indeterminate

These include all FHR tracings not categorized as category I or III and may represent an appreciable fraction of those encountered in clinical care.

Category III: FHR tracings are abnormal

Criteria include absent baseline FHR variability and any of the following:

- Recurrent late decelerations
- Recurrent variable decelerations
- Bradycardia
- Sinusoidal pattern

Category I: normal	Interpretation: strongly predictive of normal acid-base status at this time Action: routine monitoring
Category II: indeterminate	Interpretation: not predictive of abnormal acid-base status at this time Action: continued surveillance and re-evaluation
Category III: abnormal	Interpretation: strongly predictive of abnormal acid-base status at this time Action: intrauterine resuscitation; if no resolution, then prompt delivery

Used with permission: Elmar Sakala, MD

Figure I-16-5. Categorization of FHR Patterns

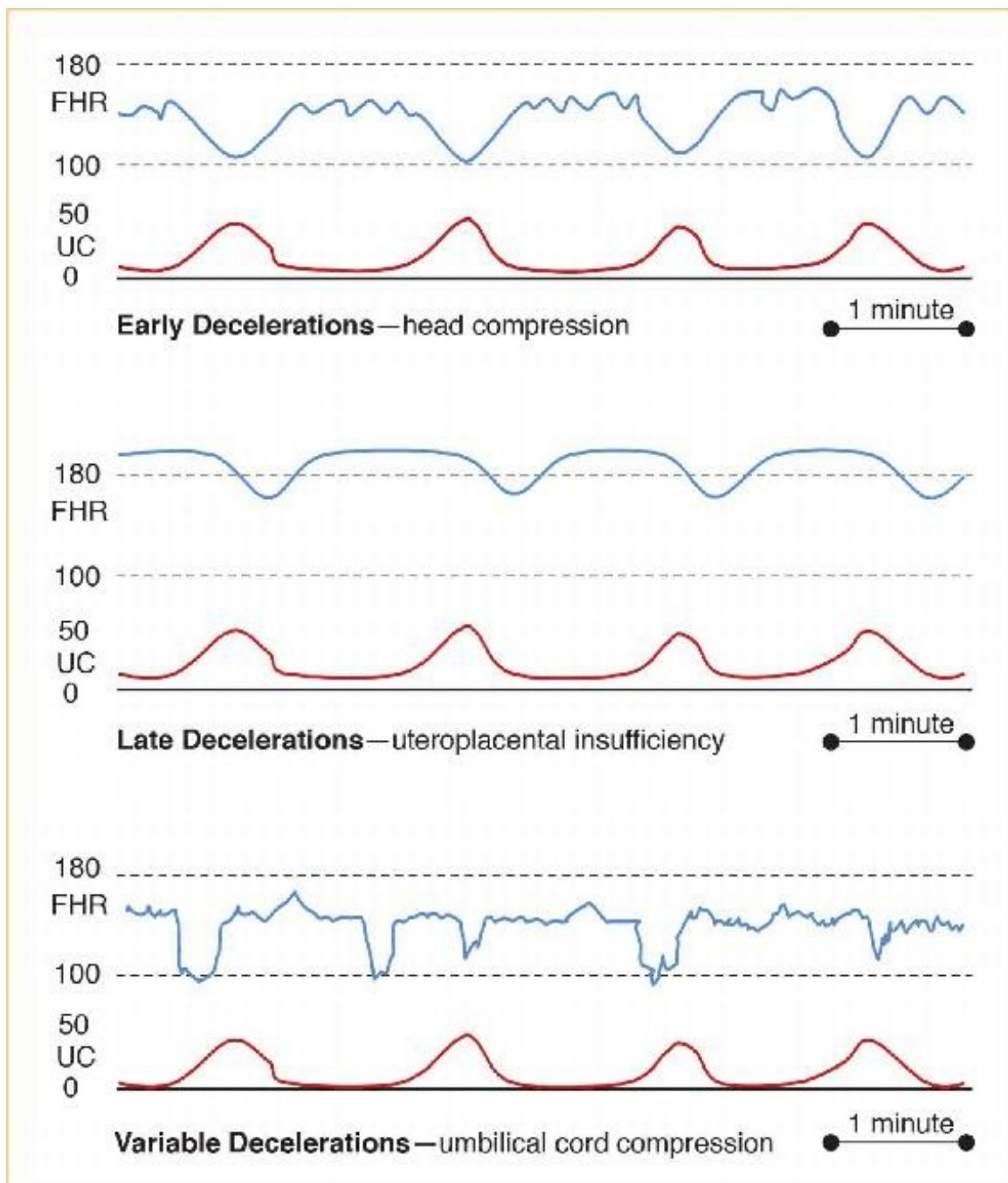

Figure I-16-6. Electronic Fetal Monitor Decelerations

INTRAUTERINE RESUSCITATION

Decrease uterine contractions: Turn off any IV oxytocin infusion or administer terbutaline 0.25 mg subcutaneously to enhance intervillous placental blood flow.

Augment IV fluid volume: Infuse the parturient with a 500 mL bolus of intravenous normal saline rapidly to enhance uteroplacental perfusion.

Administer high-flow oxygen: Give the parturient 8–10 L of oxygen by facemask to increase delivery of maternal oxygen to the placenta.

Amnioinfusion is useful for eliminating or reducing the severity of variable decelerations.

Change position: Removing the parturient from the supine position decreases inferior vena cava compression and enhances cardiac return, thus cardiac output to the placenta. Turning the parturient from one lateral position to the other may relieve any umbilical cord compression that may be present.

Vaginal examination: Perform a digital vaginal examination to rule out possible prolapsed umbilical cord.

Scalp stimulation: Perform a digital scalp stimulation observing for accelerations, which would be reassuring of fetal condition.

FETAL pH ASSESSMENT

Intrapartum: Fetal scalp blood pH may be used in labor if the EFM strip is equivocal. Prerequisites include cervical dilation, ruptured membranes, and adequate descent of the fetal head. Contraindications are suspected fetal blood dyscrasia. A small, shallow fetal scalp incision is made resulting in capillary bleeding. The blood is collected in a heparinized capillary tube and sent to the laboratory for blood gas analysis. Normal fetal pH is ≥ 7.20 . This procedure is seldom performed today.

Postpartum: Umbilical artery blood pH is used to confirm fetal status at delivery. It involves obtaining both umbilical cord venous and arterial samples. Arterial P_{CO_2} and base deficit values are higher than venous, but pH and PO_2 are lower. Normal fetal pH is ≥ 7.20 .

CATEGORY III: ABNORMAL TRACINGS

A 20-year-old primigravida at 39 weeks' gestation is in active labor at 7 cm of cervical dilation. The EFM strip shows a baseline heart rate of 175 beats/min, and variability is absent, but repetitive late decelerations are seen after each contraction. No accelerations are noted.

Recognize that most abnormal tracings are not caused by fetal hypoxia. Ask whether the tracing has biologic plausibility.

- **Examine the EFM strip carefully** looking for baseline heart rate, degree of variability, and presence of periodic changes (accelerations, decelerations).
- **Confirm abnormal findings** using criteria discussed above (category II or III).
- **Identify nonhypoxic causes** present that could explain the abnormal findings.
- **Initiate the intrauterine resuscitation measures** described previously to enhance placental perfusion and fetal oxygenation.
- **Observe for normalization** of the EFM tracing.
- Prepare for delivery promptly if resuscitation measures do not normalize EFM tracing.

Specific interventions if immediate delivery is indicated:

- In stage 1 of labor, the only option is emergency cesarean section.
- In stage 2 of labor, an operative vaginal delivery (e.g., vacuum extractor

assisted or obstetrical forceps) may be appropriate, or an emergency cesarean section must be performed.

ALTERNATIVE OBSERVATIONS

LEARNING OBJECTIVES

- Describe the risks and indications for the use of obstetric forceps, vacuum extractor, emergency cesarean section, and elective cesarean section
-

OPERATIVE OBSTETRICS

Operative obstetrics refers to any method used to deliver the fetus other than uterine contractions and maternal pushing efforts. It may include vaginal or cesarean routes.

FORCEPS

Obstetric forceps are metal instruments used to provide traction, rotation, or both to the fetal head. Classification for use is as follows:

- **Outlet (most common forceps use):** fetal head is on pelvic floor
- **Low:** fetal head is below +2 station but has not reached the pelvic floor
- **Mid** (seldom used today): fetal head is below 0 station but has not reached +2 station
- **High** (never appropriate in modern obstetrics because of risk to both mother and fetus): fetal head is unengaged, above 0 station

Indications are as follows:

- **Prolonged second stage (most common indication for forceps):** may be because of dysfunctional labor or suboptimal fetal head orientation
- **Category III EFM strip:** fetal heart rate monitor pattern suggests fetus is not tolerating labor
- **Avoid maternal pushing:** include various conditions in which pushing efforts may be hazardous to parturient, e.g., cardiac, pulmonary, or neurologic disorders
- **Breech presentation:** shorten the time to deliver the head of a vaginal breech fetus

Prerequisites include the following:

- Clinically adequate pelvic dimensions

- Experienced operator
- Full cervical dilation
- Engaged fetal head
- Orientation of fetal head certain

Complications can include lacerations to the vagina, cervix, perineum, and uterus (**maternal**); and soft-tissue compression or cranial injury caused by incorrectly placed forceps blades (**fetal-neonatal**).

VACUUM EXTRACTOR

A vacuum extractor is a cuplike instrument that is held against the fetal head with suction. Traction is thus applied to the fetal scalp, which along with maternal pushing efforts results in descent of the head leading to vaginal delivery. The cups may be metal or plastic, rigid or soft.

A vacuum extractor has some **advantages** over forceps.

- **Fetal head orientation:** Precise knowledge of fetal head position and attitude is not essential.
- **Space required:** The vacuum extractor does not occupy space adjacent to the fetal head.
- **Perineal trauma:** Third- and fourth-degree lacerations are fewer.
- **Head rotation:** Fetal head rotation occurs spontaneously at the station best suited to fetal head configuration and maternal pelvis.

A vacuum extractor also has some **disadvantages** over forceps.

- **Cup pop-offs:** Excessive traction can lead to sudden decompression as the cup suction is released.
- **Scalp trauma:** Scalp skin injury and lacerations are common.
- **Subgaleal hemorrhage and intracranial bleeding** are rare.
- **Neonatal jaundice** arises from scalp bleeding.

The **indications** for a vacuum extractor are similar to those of forceps.

- **Prolonged second stage:** This may be because of dysfunctional labor or suboptimal fetal head orientation.
- **Nonreassuring EFM strip:** The FHR monitor pattern suggests the fetus is not tolerating labor.
- **Avoid maternal pushing:** These include various conditions in which pushing efforts may be hazardous to the parturient, e.g., cardiac, pulmonary, or neurologic disorders.

Prerequisites for vacuum extractor use include:

- Clinically adequate pelvic dimension
- Experienced operator
- Full cervical dilation
- Engaged fetal head
- Gestational age ≥ 34 weeks

Complications can include vaginal lacerations from entrapment of vaginal mucosa between the suction cup and fetal head (**maternal**), neonatal **cephalohematoma** and scalp lacerations (common), and life-threatening complications of **subgaleal hematoma** or **intracranial hemorrhage** (uncommon but associated with vacuum duration >10 min) (**neonatal**).

CESAREAN SECTION

High-Yield

Cesarean section is a procedure in which the fetus is delivered through incisions in the maternal anterior abdominal and uterine walls. The overall U.S. cesarean section rate in 2011 was ~33% (includes both primary and repeat procedures).

Risks. Maternal mortality and morbidity are higher than with vaginal delivery, especially with emergency cesareans performed in labor. Maternal mortality is largely anesthetic-related, with overall mortality ratio of 25 per 100,000.

- **Hemorrhage:** Blood loss is 2x that of a vaginal delivery, with mean of 1,000 mL.
- **Infection:** Sites of infection include endometrium, abdominal wall wound, pelvis, urinary tract, or lungs. Prophylactic antibiotics can decrease infectious morbidity.
- **Visceral injury:** Surrounding structures can be injured (e.g., bowel, bladder, and ureters).
- **Thrombosis:** Deep venous thrombosis is increased in the pelvic and lower extremity veins.

Uterine Incisions

- **Low segment transverse.** This incision is made in the noncontractile portion of the uterus and is the one most commonly used. The bladder must be dissected off the lower uterine segment. It has a low chance of uterine rupture in subsequent labor (0.5%).

Advantages are trial of labor in a subsequent pregnancy is safe; the risk

of bleeding and adhesions is less.

Disadvantages are the fetus(es) must be in longitudinal lie; the lower segment must be developed.

OB TRIAD

Low Transverse Uterine Incision

- Low risk of rupture (0.5% in labor)
- Less blood loss and adhesions
- Safe for subsequent labor trial

- **Classical.** This incision is made in the contractile fundus of the uterus and is less commonly performed. Technically it is easy to perform, and no bladder dissection is needed. Risk of uterine rupture both before labor as well as in subsequent labor is significant (5%). Repeat cesarean should be scheduled before labor onset.

Advantages are any fetus(es) regardless of intrauterine orientation can be delivered; lower segment varicosities or myomas can be bypassed.

Disadvantages are trial of labor in a subsequent pregnancy is unsafe; the risk of bleeding and adhesions is higher.

OB TRIAD

Classical Uterine Incision

- High risk of rupture (5% in labor)
- More blood loss and adhesions
- Risky for subsequent labor trial

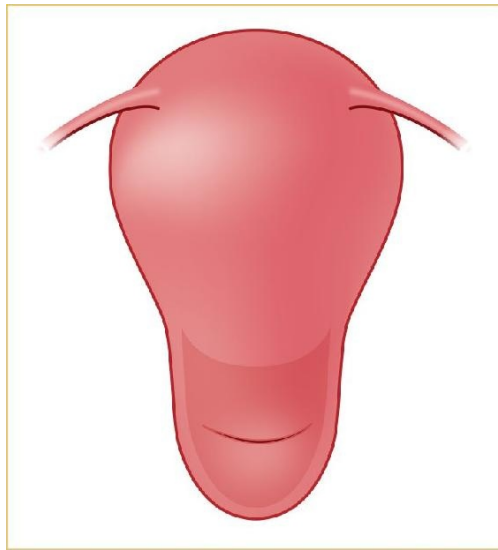

Figure I-17-1. Low Segment Transverse Incision

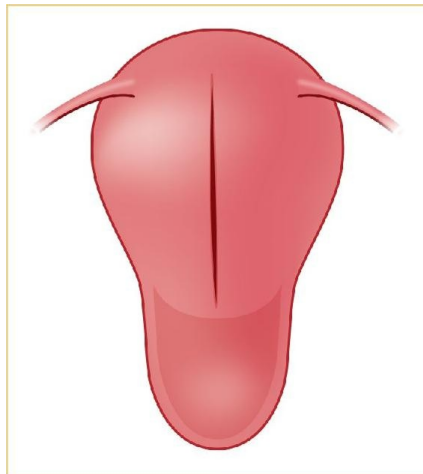

Figure I-17-2. Classical Uterine Incision

Indications for primary cesarean section include the following:

- **Cephalopelvic disproportion (CPD)** (**most common** indication for cesarean delivery): This term literally means the pelvis is too small for the fetal head. In actual practice, it most commonly indicates failure of the adequate progress in labor, which may be related to dysfunctional labor or suboptimal fetal head orientation.
- **Fetal malpresentation:** This refers most commonly to breech presentation, but also means any fetal orientation other than cephalic.
- **Category III EFM strip:** The FHR monitor pattern suggests the fetus may not be tolerating labor, but commonly this is a false-positive finding.

ELECTIVE CESAREAN

The U.S. National Institutes of Health (NIH) held a consensus conference in March 2006 to determine the scientific basis for maternal and fetal risks and benefits to cesarean delivery on maternal request (CDMR). After two days of presentations by experts in the field and input from the audience, the consensus was that “the available information comparing the risks and benefits of CDMR versus planned vaginal birth do not provide the basis for a recommendation in either direction.”

Recommendations from the independent panel of experts include:

- Women should be counseled individually for risks and benefits.
- Women who are considering having >2 children should be aware that a cesarean section causes uterine scarring; these women should avoid a primary cesarean section.
- Women should not have a cesarean section prior to 39 weeks' gestation.

VAGINAL BIRTH AFTER CESAREAN (VBAC)

Successful vaginal delivery rate is up to 80% in carefully selected patients. **Criteria** for trial of labor include patient consent, nonrepetitive cesarean indication (e.g., breech, placenta previa), previous low segment transverse uterine incision, and clinically adequate pelvis.

EXTERNAL CEPHALIC VERSION

External cephalic version consists of externally manipulating the gravid abdomen without anesthesia to turn the fetus from transverse lie or breech presentation. The optimum time for version is 37 weeks' gestation, and success rates are 60–70%.

Potential hazards are umbilical cord compression or placental abruption requiring emergency cesarean section.

FOOTNOTES ON PAGES

LEARNING OBJECTIVES

- Describe the causes and management of postpartum hemorrhage and fever
 - List the sequence of physiologic changes expected after delivery
 - Provide an overview of the special considerations for immunizations and contraception postpartum
-

POSTPARTUM PHYSIOLOGIC ISSUES

REPRODUCTIVE TRACT CHANGES

- **Lochia:** These are superficial layers of the endometrial decidua that are shed through the vagina during the first three postpartum weeks. For the first few days the color is red (**lochia rubra**), changing during the next week to pinkish (**lochia serosa**), ending with a whitish color (**lochia alba**) by the end of the second week.
- **Cramping:** The myometrial contractions after delivery constrict the uterine venous sinuses, thus preventing hemorrhage. These lower midline cramps may be painful and are managed with mild analgesics.
- **Perineal Pain:** Discomfort from an episiotomy or perineal lacerations can be minimized in the first 24 hours with ice packs to decrease the inflammatory response edema. A heat lamp or sitz bath is more helpful after the first day to help mobilize tissue fluids.

URINARY TRACT CHANGES

- **Hypotonic Bladder:** Intrapartum bladder trauma can result in increased post-void residual volumes. If the residuals exceed 250 mL, the detrusor muscle can be stimulated to contract with bethanechol (Urecholine). Occasionally an indwelling Foley catheter may need to be placed for a few days.
- **Dysuria:** Pain with urination may be seen from urethral irritation from frequent intrapartum catheterizations. **Conservative management** may be all that is necessary. A urinary analgesic may be required occasionally.

GASTROINTESTINAL TRACT CHANGES

- **Constipation:** Decreased GI tract motility because of perineal pain and fluid mobilization, can lead to constipation. Management is oral hydration and stool softeners.
- **Hemorrhoids:** Prolonged second-stage pushing efforts can exaggerate preexisting hemorrhoids. **Management** is oral hydration and stool softeners.

OB TRIAD

Impaired Maternal–Infant Bonding

- Postpartum Day 1
- SVD: 1,900-g 31-week-old male in NICU
- Mom shows no interest in baby

OB TRIAD

Postpartum Blues

- Postpartum Day 2
- S/P SVD of term normal baby
- Mom cares for baby: tears

OB TRIAD

Postpartum Depression

- Postpartum Day 21
- S/P SVD of term normal baby
- Mom does not get out of bed, does not care for self or baby

OB TRIAD

Postpartum Psychosis

- Postpartum Day 21
- S/P SVD of term normal baby
- Mom exhibits bizarre behavior, hallucinations

PSYCHOSOCIAL PROBLEMS

High-Yield

- **Bonding:** Impaired maternal–infant bonding is seen in the first few days postdelivery. Lack of interest or emotions for the newborn is noted. Risk is increased if contact with the baby is limited because of neonatal intensive care, as well as poor social support. **Management** is psychosocial evaluation and support.
- **Blues:** Postpartum blues are very common within the first few weeks of delivery. Mood swings and tearfulness occur. Normal physical activity continues and care of self and baby is seen. **Management** is conservative with social support.
- **Depression:** Postpartum depression is common but is frequently delayed up to a month after delivery. Feelings of despair and hopelessness occur. The patient often does not get out of bed with care of self and baby neglected. **Management** includes psychotherapy and antidepressants.
- **Psychosis:** Postpartum psychosis is rare, developing within the first few weeks after delivery. Loss of reality and hallucinations occur. Behavior may be bizarre. **Management** requires hospitalization, antipsychotic medication, and psychotherapy.

POSTPARTUM CONTRACEPTION AND IMMUNIZATIONS

CONTRACEPTION PLANNING

- **Breast feeding:** Lactation is associated with temporary anovulation, so contraceptive use may be deferred for three months. A definitive method should be used after that time.
- **Diaphragm:** Fitting for a vaginal diaphragm should be performed after involution of pregnancy changes, usually at the six-week postpartum visit.
- **Intrauterine Device (IUD):** Higher IUD retention rates and decreased expulsions are seen if IUD placement takes place at six weeks postpartum.
- **Combination Modalities:** Combined estrogen-progestin formulations (e.g., pills, patch, vaginal ring) should not be used in breast-feeding women because of the estrogen effect of diminishing milk production. In nonlactating women, they should be started after three weeks postpartum to allow reversal of the hypercoagulable state of pregnancy and thus decrease the risk of deep venous thrombosis.
- **Progestin-only Contraception:** Progestin steroids (e.g., mini-pill, Depo-Provera, Nexplanon) do not diminish milk production so can safely be used during lactation. They can begin immediately after delivery.

POSTPARTUM IMMUNIZATIONS

- **RhoGAM:** If the mother is Rh(D)-negative and her baby is Rh(D)-positive, she should be administered 300 µg of RhoGAM IM within 72 hours of delivery.
- **Rubella:** If the mother is rubella IgG antibody-negative, she should be administered active immunization with the live-attenuated rubella virus. She should avoid pregnancy for one month to avoid potential fetal infection.

POSTPARTUM HEMORRHAGE

Postpartum hemorrhage is vaginal delivery blood loss ≥ 500 mL **or** cesarean section blood loss $\geq 1,000$ mL

UTERINE ATONY

High-Yield 

Uterine atony is the **most common** cause (80%) of excessive postpartum bleeding.

Risk Factors. Rapid or protracted labor (**most common**), chorioamnionitis, medications (e.g., MgSO_4 , β -adrenergic agonists, halothane), and overdistended uterus.

Clinical Findings. A soft uterus (feels like dough) palpable above the umbilicus.

Management. Uterine massage and uterotonic agents (e.g., oxytocin, methylergonovine, or carboprost).

LACERATIONS

High-Yield 

Lacerations cause 15% of excessive postpartum bleeding.

Risk Factors. Uncontrolled vaginal delivery (**most common**), difficult delivery, and operative vaginal delivery.

Clinical Findings. Identifiable lacerations (cervix, vagina, perineum) in the presence of a contracted uterus.

Management. Surgical repair.

RETAINED PLACENTA

High-Yield 

Retained placenta causes 5% of excessive postpartum bleeding.

Risk Factors. Accessory placental lobe (**most common**) and abnormal trophoblastic uterine invasion (e.g., cervix, vagina, perineum).

Clinical Findings. Missing placental cotyledons in the presence of a contracted uterus.

Management. Manual removal or uterine curettage under ultrasound guidance.

DISSEMINATED INTRAVASCULAR COAGULATION

High-Yield 

Disseminated intravascular coagulation (DIC) is rare.

Risk Factors. Abruptio placentae (**most common**), severe preeclampsia, amniotic fluid embolism, and prolonged retention of a dead fetus.

Clinical Findings. Generalized oozing or bleeding from IV sites or lacerations in the presence of a contracted uterus.

Management. Removal of pregnancy tissues from the uterus, intensive care unit (ICU) support, and selective blood-product replacement.

UTERINE INVERSION

High-Yield

Uterine inversion is rare.

Risk Factors. Myometrial weakness (most common) and previous uterine inversion.

Clinical Findings. Beefy-appearing bleeding mass in the vagina and failure to palpate the uterus abdominally.

Management. Uterine replacement by elevating the vaginal fornices and lifting the uterus back into its normal anatomic position, followed by IV oxytocin.

Clinical	Diagnosis	Management
Uterus not palpable	Inversion (rare)	Elevate vaginal fornices, IV oxytocin
Uterus like dough	Atony (80%)	Uterine massage, oxytocin, ergot, PG F2 α
Tears vagina, cervix	Lacerations (15%)	Suture & repair
Placenta incomplete	Retain placenta (5%)	Manual removal or uterine curettage
Diffuse oozing	DIC (rare)	Remove POC, ICU care, blood products prn
Persistent bleeding	Unexplained (rare)	Ligate vessels or hysterectomy

Table I-18-1. Postpartum Hemorrhage

UNEXPLAINED

High-Yield

If despite careful searching no correctible cause of continuing hemorrhage is found, it may be necessary to perform a laparotomy and bilaterally surgically ligate the uterine or internal iliac arteries. Hysterectomy would be a last resort.

POSTPARTUM FEVER

Postpartum fever is defined as fever ≥ 38 C (≥ 100.4 F) on ≥ 2 occasions ≥ 6 hours apart, excluding first 24 hours postpartum.

PP DAY 0: ATELECTASIS

High-Yield 

Risk Factors. General anesthesia with incisional pain (**most common**) and cigarette smoking.

Clinical Findings. Mild fever with mild rales on auscultation. Patient is unable to take deep breaths.

Management. Pulmonary exercises (e.g., deep breaths, incentive spirometry) and ambulation. Chest x-rays are unnecessary.

PP DAY 1–2: URINARY TRACT INFECTION

High-Yield 

Risk Factors. Multiple intrapartum catheterizations and vaginal examinations due to prolonged labor.

Clinical Findings. High fever, costovertebral flank tenderness, positive urinalysis (e.g., WBC, bacteria) and urine culture.

Management. Single-agent intravenous antibiotics.

PP DAY 2–3: ENDOMETRITIS

High-Yield 

Endometritis is the **most common cause** of postpartum fever.

Risk Factors. Emergency cesarean section after prolonged membrane rupture and prolonged labor.

Clinical Findings. Moderate-to-high fever with exquisite uterine tenderness. Peritoneal signs should be absent and peristalsis should be present.

Management. Multiple-agent intravenous antibiotics (e.g., gentamycin and clindamycin) to cover polymicrobial genital tract flora.

PP DAY 4–5: WOUND INFECTION

High-Yield 

Risk Factors. Emergency cesarean section after prolonged membrane rupture and prolonged labor.

Clinical Findings. Persistent spiking fever despite antibiotics, along with wound erythema, fluctuance, or drainage.

Management. Intravenous antibiotics for cellulitis. Wound drainage with twice-daily, wet-to-dry wound packing used for an abscess, anticipating closure by secondary intention.

PP DAY 5–6: SEPTIC THROMBOPHLEBITIS

High-Yield 

Risk Factors. Emergency cesarean section after prolonged membrane rupture and prolonged labor.

Clinical Findings. Persistent wide fever swings despite broad-spectrum antibiotics with normal pelvic and physical examination.

Management. Intravenous heparin for 7–10 days, keeping PTT values at 1.5 to 2.0 times baseline.

PP DAY 7–21: INFECTIOUS MASTITIS

High-Yield

Risk Factors. Lactational nipple trauma leading to nipple cracking and allowing *Staphylococcus aureus* bacteria to enter breast ducts and lobes.

Clinical Findings. Fever of variable degree with localized, unilateral breast tenderness, erythema, and edema.

Management. Oral cloxacillin. Breast feeding can be continued. Ultrasound imaging is needed to rule out an abscess if lactational mastitis does not respond to antibiotics.

Physical Exam	Diagnosis	Management
Lung “crackles” PP Day 0	Atelectasis	Ambulation, pulmonary exercises
Flank pain, dysuria PP Day 1–2	Pyelonephritis	Single IV antibiotic
Tender uterus PP Day 2–3	Endometritis	IV gentamicin and clindamycin
Wound purulence PP Day 5–6	Wound infection	Wet-to-dry packs
Pelvic mass PP Day 5–6	Pelvic abscess	Percutaneous drainage
“Picket fence” fever PP Day 5–6	Septic thrombophlebitis	Full heparinization

Table I-18-2. Postpartum Fever

Part II

GYNECOLOGY

BASIC PRINCIPLES OF GYNECOLOGY

LEARNING OBJECTIVES

- Provide an overview of female reproductive anatomy
 - List the Tanner stages of development including expected changes and age of onset
 - Describe the most common gynecologic procedures
-

FEMALE REPRODUCTIVE ANATOMY

UTERUS

The **embryologic origin** of the uterus is from fusion of the two Müllerian ducts. **Major structures** include the corpus, cornu, isthmus and cervix. **Internal layers** of the uterus include the serosa, myometrium, and endometrium. The **ligaments** attached to the uterus include the broad ligament, round ligaments, cardinal ligaments, and uterosacral ligaments. **Anatomical positions** of the uterus include anteverted, retroverted, mid-position. Normal uterine position tips slightly anterior in the pelvis.

OVIDUCTS

The oviducts **extend** from the uterus to the ovaries. **Segments** of the oviducts are the interstitium, isthmus, ampulla, and infundibulum. The oviducts function in facilitating sperm migration from the uterus to the ampulla and the transportation of the zygote toward the uterus. They are **attached** medially to the uterine corpus, laterally to the pelvic side wall, and inferiorly to the broad ligament. They receive dual **blood supply** from the ascending uterine artery and ovarian artery.

OVARIES

Functions of the ovaries include **containment** of oocytes within the ovarian follicles and **production** of reproductive and sexual hormones. The ovaries are **attached** by the ovarian ligament to the uterine fundus by the suspensory ligaments to the pelvic side wall, and by the mesovarium to the broad ligament. **Lymphatic drainage** of the ovaries is through the pelvic and paraaortic lymph nodes.

VAGINA

The vagina is a tubular structure 8–9 cm in length that extends from the introitus to the cervix. The vagina traverses the urogenital diaphragm through the genital hiatus of the levator ani. It functions as the female copulatory organ, an outflow tract for menstrual flow, and birth canal in parturition.

GYNECOLOGIC PROCEDURES

GYNECOLOGIC ULTRASOUND

This imaging modality uses low-energy, high-frequency sound waves.

- **Transvaginal** transducers are utilized for lower pelvic masses, producing high-resolution images that are not influenced by the thickness of the maternal abdominal wall.
- **Transabdominal** transducers provide images throughout the entire pelvis as well as abdomen.
- Ultrasound works best when adjacent tissues have differing echodensities, particularly fluid/tissue interfaces.

CERVICAL PAP SMEAR

The cervical Pap smear, an outpatient office procedure, is a screening test for premalignant cervical changes that allows for early intervention and thus prevents cervical cancer. The diagnostic test for cervical dysplasia or cancer requires a histologic assessment made on a tissue biopsy specimen.

A Pap smear should include **cytologic specimens from two areas**: stratified squamous epithelium of transformation zone (TZ) of the ectocervix and columnar epithelium of the endocervical canal (EGC).

- **Ectocervix specimen:** Screening for squamous cell carcinoma, the most common cancer of the cervix (80%), involves scraping the TZ. The TZ is the area of the ectocervix between the old or “original” squamocolumnar junction (SCJ) and the new SCJ.

At puberty the vaginal pH falls, causing the “native” columnar epithelium to be transformed by metaplasia into normal-appearing “metaplastic” stratified squamous epithelium.

The TZ is the location where 95% of cervical dysplasia and cancer develop.

- **Endocervix specimen:** Screening for adenocarcinoma, the second most common cancer of the cervix (15%), involves scraping the endocervical canal with cytobrush.

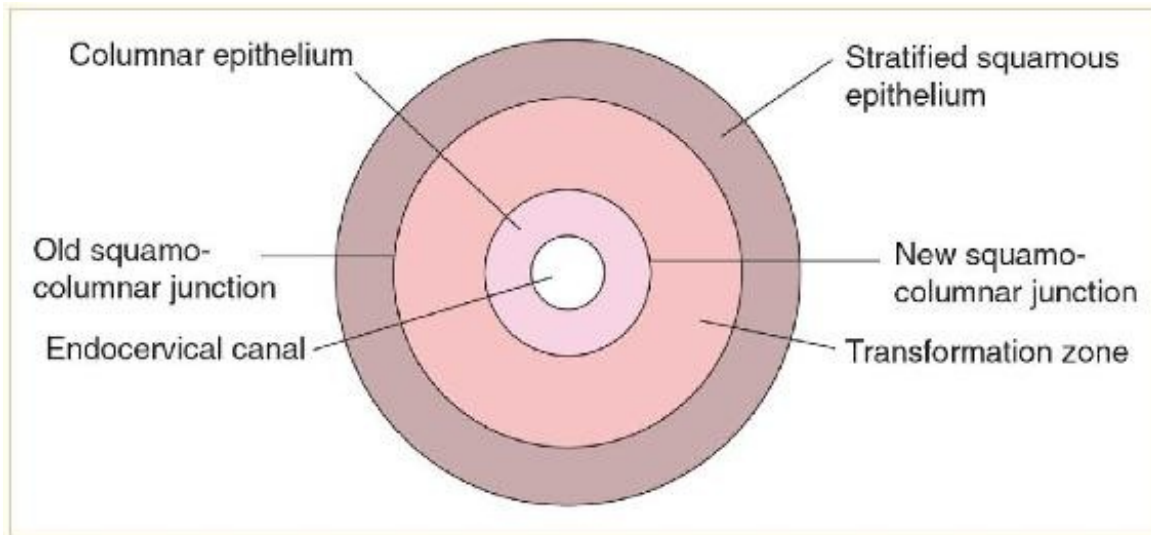

Figure II-1-1. Development of T-Zone

Studies show that while the “liquid-based” methods reduce the percentage of unsatisfactory specimens as compared with the “traditional” method, **both methods are equivalent in performance** for detection of cervical dysplasia.

- With **traditional Pap smear**, samples are obtained using a wooden **spatula** on the ectocervix and a **Cytobrush** for the endocervical canal rotating in one direction 360°. The cells from each area are then smeared evenly onto a glass slide, which is then fixed in formalin and then stained and examined under a microscope by a cytologist. **Potential problems** include insufficient smearing of all abnormal cells onto the glass slide, air drying artifacts if fixing is delayed, and clumping of cells, making cytology assessment difficult.
- With **liquid-based Pap smear**, specimens are obtained using a **cervical broom**. Long central bristles are placed into the endocervix and short outer bristles over the ectocervix. The broom is rotated 5 times in the same direction, collecting and sampling both endocervical cells and transformation zone. The cervical broom is placed in the preservative solution and rotated 10 times vigorously to release collected material into the solution. **Advantages** include a lower chance of abnormal cells being discarded with the collecting

instrument, lower likelihood of air-drying artifacts, and more even spread of cells on the glass slide surface.

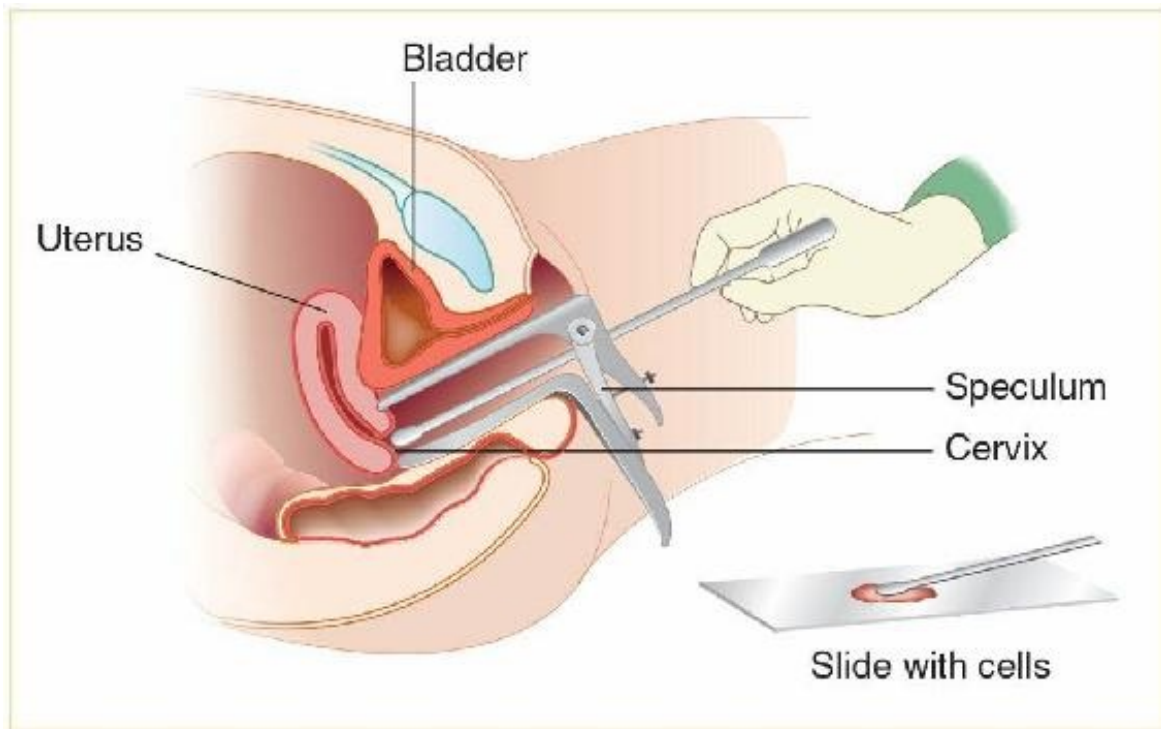

Figure II-1-2. Taking a Sample of Cells during Pap Smear

COLPOSCOPY

Colposcopy is an outpatient office procedure. A binocular, short focal-length instrument with built-in light source is used to look at the cervix through a speculum. The purpose is to (1) visually identify where the abnormal Pap smear cells originated, and (2) biopsy that area to send for histologic diagnosis.

The ectocervix is visually examined to localize areas of abnormal epithelium. Dilute acetic acid is applied to the cervix to aid in the detection of dysplasia. Areas of abnormal-appearing tissue that are biopsied include **punctation**, **mosaicism**, **white epithelium**, and **abnormal vessels**. The specimens are sent to pathology for definitive diagnosis.



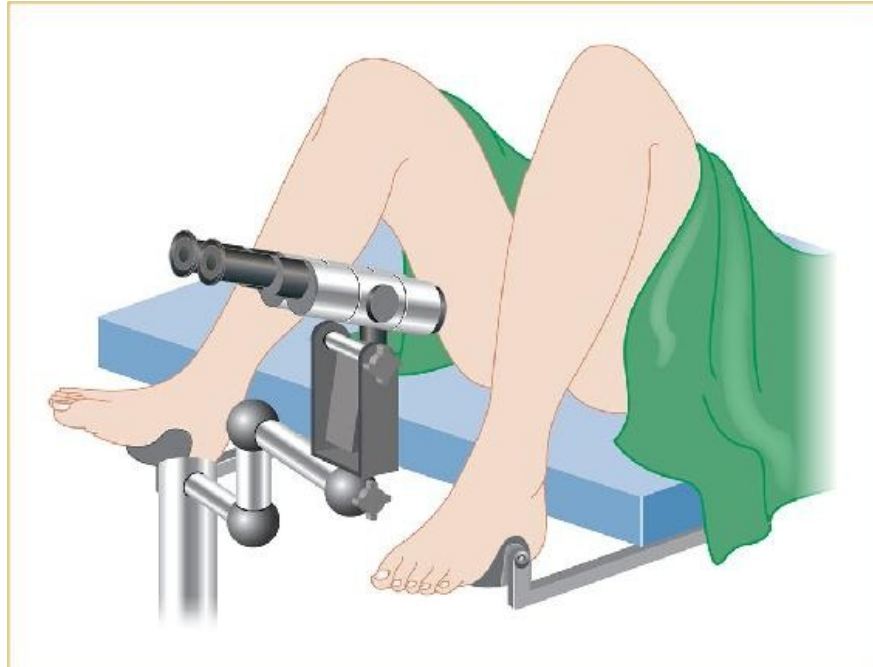

Figure II-1-3. Colposcopy

ENDOCERVICAL CURETTAGE

In endocervical curettage (ECC), the mucous membrane of the cervical canal is scraped at the time of colposcopy using a spoon-shaped instrument called a curette. This is usually performed as a follow-up for an abnormal Pap smear.

- Performed if normal-appearing metaplastic epithelium is seen on colposcopy to enter the endocervical canal
- May also be performed if no lesion is identified on the ectocervix
- Not performed on pregnancy patients due to risk of heavy bleeding

COLD KNIFE CONE BIOPSY

Cold knife cone biopsy is a minor outpatient surgical procedure performed in the operating room under local or general anesthesia. It is a diagnostic test that examines the histology of cervical lesions.

- A cone-shaped tissue specimen is obtained with a scalpel by performing a circumferential incision of the cervix with a diameter that is wider at the cervical os and narrower toward the endocervical canal. The tissue is sent to pathology for histologic diagnosis.
- **Wide-shallow cone** is performed if the Pap smear shows changes more severe than the colposcopically directed biopsy.
- **Narrow-deep cone** is performed if a lesion extends from the exocervix into the endocervical canal.
- Long-term risks include cervical **stenosis**, cervical **insufficiency**, and preterm birth.

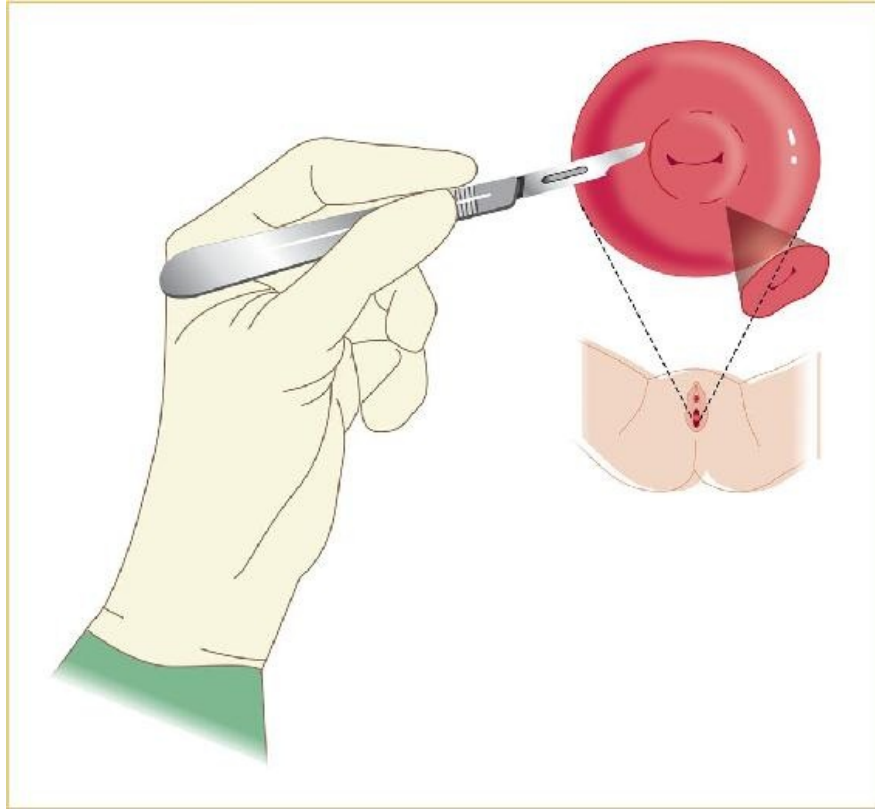

Figure II-1-4. Cold Knife Cone Biopsy

LOOP ELECTROSURGICAL EXCISION PROCEDURE

Loop electrosurgical excision procedure (LEEP) is a minor outpatient surgical procedure performed under local anesthesia. It is a diagnostic test that examines the histology of cervical lesions. Advantages are low cost, high success rate, and ease of use.

- This technique is used for diagnosing and treating cervical dysplasia. An electric current is passed through a thin wire loop to remove abnormal cervical tissues. The heated loop seals off blood vessels as it cuts.
- The tissue is sent to pathology. Follow-up Pap smears are performed every six months for two years to ensure that the dysplastic changes do not return.
- Long-term risks of LEEP include cervical stenosis and cervical insufficiency.

CRYOTHERAPY

Cryotherapy is a minor outpatient procedure performed without anesthesia. It destroys dysplastic cervical tissue identified by colposcopy and cervical biopsy.

- A CryoProbe is placed over the abnormal cervical epithelium. The probe temperature is lowered to -50°C with liquid nitrogen. This causes the metal CryoProbe to freeze and destroy superficial abnormal cervical tissue. The freezing lasts for three minutes; the cervix is then allowed to thaw, and the freezing is repeated for another three minutes.
- A watery discharge will occur over the next few weeks as the destroyed tissue sloughs off. Follow-up Pap smears are performed every six months for two years to ensure that the dysplastic changes do not return.
- Long-term risks of cryotherapy include cervical **stenosis**.

HYSTERECTOMY

Hysterectomy, removal of the uterus, is a major inpatient surgical procedure performed under either regional or general anesthesia. It is used for both diagnosis and therapy.

- Depending on the indications and pelvic exam, the procedure can be performed vaginally, abdominally, laparoscopically, or robot-assisted.
- **Subtotal** or supracervical hysterectomy removes only the corpus of the uterus, leaving the cervix in place.
- **Total hysterectomy**, the most common procedure, removes both the corpus and cervix of the uterus. Total hysterectomy is also known as **simple** hysterectomy.
- **Radical hysterectomy**, performed for early-stage cervical carcinoma, involves removal of the uterus, cervix, and surrounding tissues, including cardinal ligaments, uterosacral ligaments, and the upper vagina.

HYSTEROSCOPY

Hysteroscopy is a minor outpatient surgical procedure performed in the operating room under either local-intravenous or general anesthesia for diagnosis and possibly for therapy.

- A fiberoptic scope is placed through a previously dilated cervix to directly visualize the endometrial cavity. A clear fluid is infused through side ports of the scope to distend the uterine cavity, allowing visualization.
- Other side ports of the hysteroscope can be used in placing instruments to biopsy lesions or to resect submucous leiomyomas, polyps, or uterine septa.

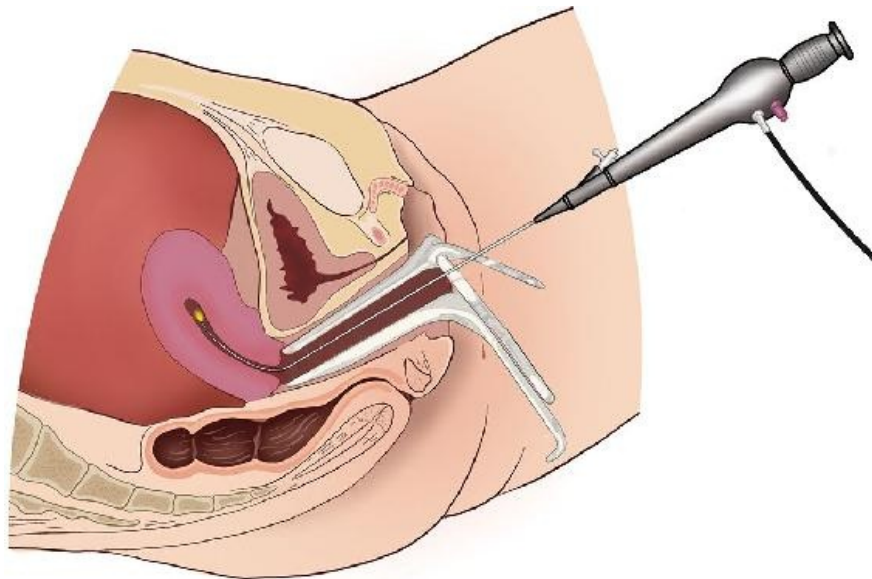

Figure II-1-5. Hysteroscopy

LAPAROSCOPY

Laparoscopy is a minor outpatient surgical procedure performed in the operating room under general anesthesia for diagnosis and possibly for therapy.

- The abdominopelvic cavity is insufflated with pressured carbon dioxide to distend the abdomen and lift the abdominal wall away from the viscera. Through a port that is placed through the umbilicus, a fiberoptic scope is then inserted to visually examine the pelvis and abdomen.
- Common gynecologic indications for laparoscopy include diagnosing and treating causes of chronic pelvic pain (e.g., endometriosis or adhesions), resecting advanced ectopic pregnancies, and diagnosing and lysing tubal adhesions in infertility cases.

HYSTEROSALPINGOGRAM

Hysterosalpingogram (HSG) is a diagnostic outpatient radiologic imaging procedure performed without anesthesia. A cannula is placed in the endocervical canal and radio-opaque fluid is injected, allowing assessment of uterine malformations (e.g., uterine septum, bicornuate uterus) and Asherman's syndrome.

Tubal pathology can also be assessed by observing internal tubal anatomy and seeing whether the dye spills into the pelvic cavity.



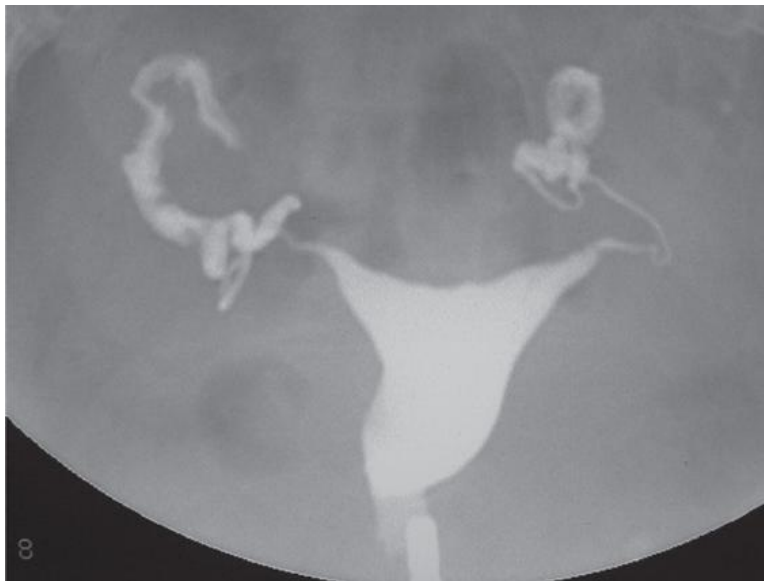

Figure II-1-6. Normal HSG

DILATION AND CURETTAGE

Dilation and curettage (D&C) is a minor outpatient surgical procedure performed under anesthesia in an operating room under either local-intravenous or general anesthesia. It is a diagnostic test that examines the histology of endometrial lesions.

D&C is performed similarly to an endometrial biopsy. However, the cervix frequently requires dilation with cervical dilators prior to introduction of the curette. The curette is used to scrape the endometrium, obtaining larger amounts of endometrial tissue that are then sent to pathology.

ENDOMETRIAL BIOPSY

Endometrial biopsy, an outpatient office procedure, is a diagnostic test that examines the histology of endometrial lesions.

The direction of the cervical canal and endometrial cavity is identified by placing a uterine sound through the endocervical canal. A hollow suction cannula is then placed into the uterine cavity and suction is applied. As the cannula is rotated, endometrial tissue is aspirated into it. When the cannula is removed, the retrieved tissue is placed in formalin and sent to pathology.

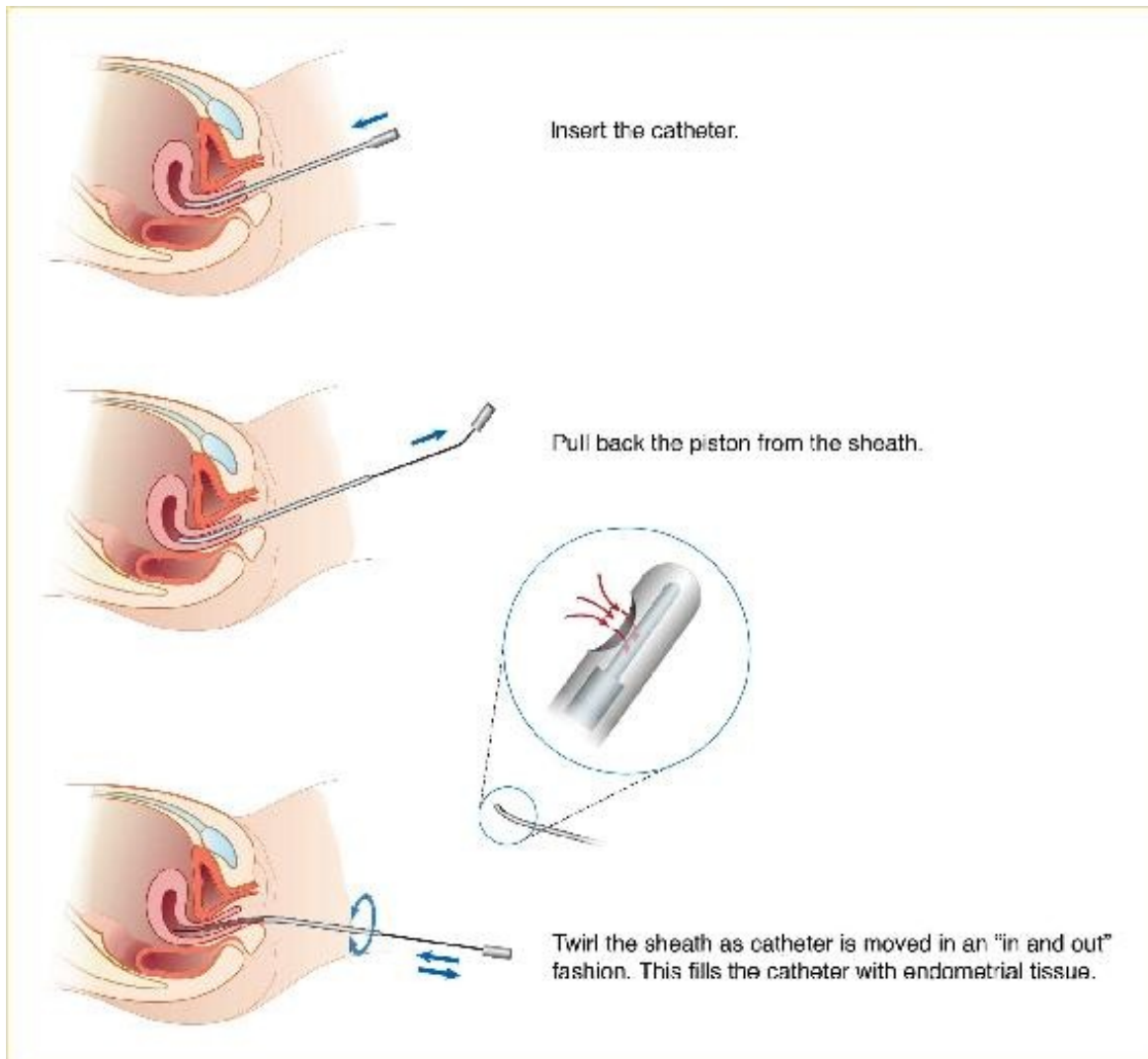

Figure II-1-7. Endometrial Biopsy

VULVAR BIOPSY

Vulvar biopsy is a minor outpatient office procedure performed under local anesthesia. It is a diagnostic test that examines the histology of vulvar lesions that can be performed using a punch biopsy or a scalpel.

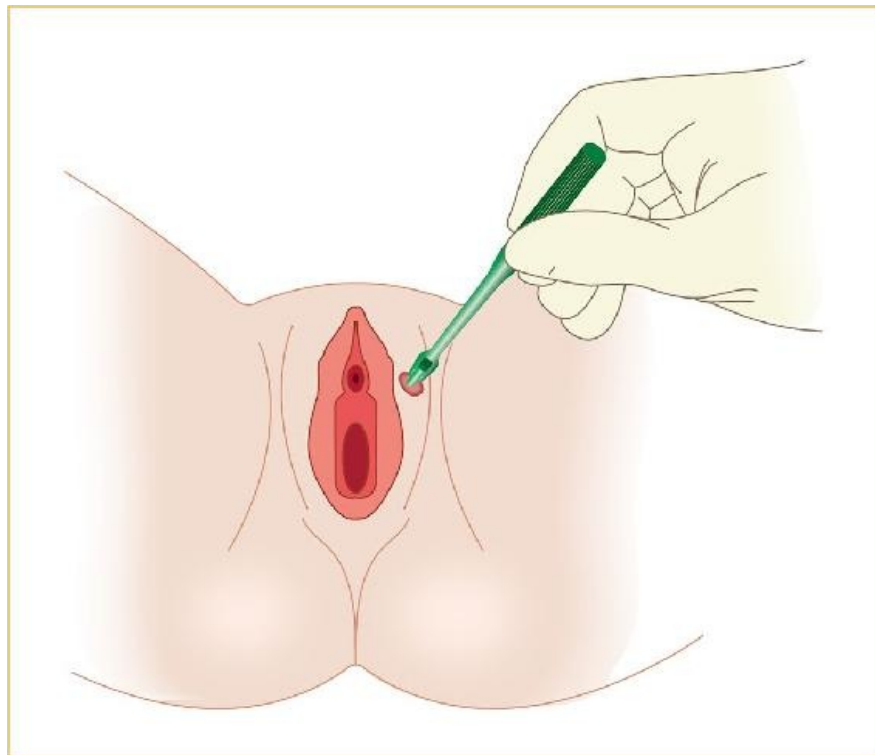

Figure II-1-8. Vulvar Biopsy

HELVIC RELAXATION

LEARNING OBJECTIVES

- Demonstrate the relation between uterine/vaginal prolapse and urinary incontinence
 - Describe other expected complications
-

PELVIC ORGAN PROLAPSE

A 62-year-old woman complains of low back pain and perineal pressure for 18 months. She had been recommended by another physician to wear a pessary, which she is reluctant to do. On pelvic examination a second-degree uterine prolapse with a cystocele and a rectocele is observed.

The pelvic floor is made up of the diaphragm and perineal membrane.

- The **pelvic diaphragm** consists of the levator ani and coccygeus muscles. The levator ani consists of three muscles: puborectalis, pubococcygeus, and iliococcygeus.
- The **perineal membrane** is a triangular sheet of dense fibromuscular tissue that spans the anterior half of the pelvic outlet. The vagina and the urethra pass through the perineal membrane (urogenital diaphragm).
- The main structures that **support the uterus** are the cardinal ligaments, the uterosacral ligaments, and the endopelvic fascia.

The etiology of pelvic relaxation is **most commonly related** to childbirth. The mechanical trauma of childbirth stresses and tears the supporting ligaments of the pelvic retroperitoneum in the pelvis, whose main function is to support the pelvic viscera. Advancing age and obesity are risk factors for pelvic organ prolapse (POP).

The components of pelvic relaxation include uterine prolapse, cystocele, rectocele, and enterocele. Lesser forms of pelvic relaxation include vaginal or vault prolapse.

The severity of prolapse is indicated by **increase in grade** from **1 to 4**:

- **Grade 1**: cervix descends halfway to the hymen
- **Grade 2**: cervix descends to the hymen
- **Grade 3**: cervix extends halfway past the hymen
- **Grade 4** (procidentia): entire uterus, as well as the anterior and posterior vaginal walls, extends outside the introitus

VAGINAL PROLAPSE

- **Cystocele:** herniation or bulging of the **anterior** vaginal wall and overlying bladder base into the vaginal lumen
- **Rectocele:** herniation or bulging of the **posterior** vaginal wall and underlying rectum into the vaginal lumen
- **Enterocele:** herniation of the **pouch of Douglas** containing small bowel into the vaginal lumen

The diagnosis of pelvic relaxation is mainly made through observation at the time of **pelvic examination**. The prolapsed vagina, rectum, and uterus are easily visualized, particularly as the patient increases intra-abdominal pressure by straining.

GYN TRIAD

Cystocele

- Postmenopausal woman
- Anterior vaginal wall protrusion
- Urinary incontinence

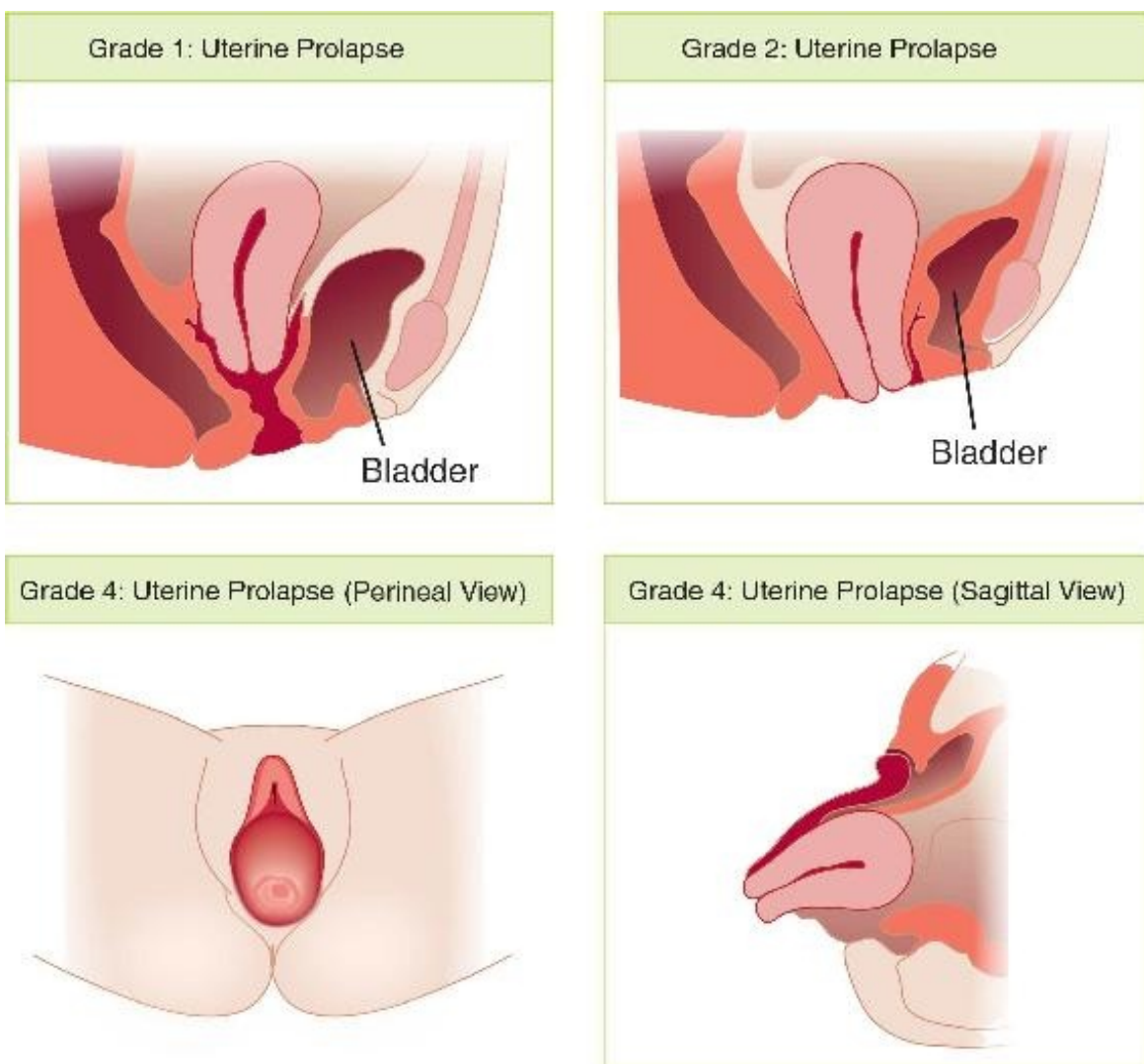

Figure II-2-1. Uterine Prolapse

GYN TRIAD

Rectocele

- Postmenopausal woman
- Posterior vaginal wall protrusion
- Digitally assisted removal of stool

Management. Non-surgical treatment for a minor degree of relaxation.

- **Kegel** exercises involve voluntary contractions of the pubococcygeus muscle.
- **Estrogen** replacement may be useful in postmenopausal women.
- **Pessaries** are objects inserted into the vagina that elevate the pelvic structures into their more normal anatomic relationships.

Surgical treatment when more conservative management has failed.

- The **vaginal hysterectomy** repairs the uterine prolapse, the anterior vaginal repair repairs the cystocele, and the posterior vaginal repair repairs the rectocele.
- The **anterior and posterior colporrhaphy** uses the endopelvic fascia that supports the bladder and the rectum, and a plication of this fascia restores normal anatomy to the bladder and to the rectum.

Limit strenuous activity for 3 months postoperatively to avoid recurrence of the relaxation.

URINARY INCONTINENCE

A 58-year-old woman complains of urinary leakage after exertion. She loses urine while coughing, sneezing, and playing golf. She underwent menopause five years ago and is not on estrogen therapy. On examination there is evidence of urethral hypermobility with a positive Q-tip test.

Urinary incontinence is the inability to hold urine, producing involuntary urinary leakage.

The **physiology of continence** can be explained as follows:

- Continence and micturition involve a balance between urethral closure and detrusor muscle activity. Urethral pressure normally exceeds bladder pressure, causing urine to remain in the bladder.
- The proximal urethra and bladder are normally both within the pelvis.
- Intraabdominal pressure increases (from coughing and sneezing) are transmitted to both urethra and bladder equally, leaving the pressure differential unchanged, resulting in continence. Normal voiding is the result of changes in both of these pressure factors: urethral pressure falls and bladder pressure rises.
- Spontaneous bladder muscle (detrusor) contractions are normally easily suppressed voluntarily.

The **pharmacology of incontinence** can be explained as follows:

- **α -adrenergic receptors** are found primarily in the urethra and when

stimulated cause contraction of urethral smooth muscle, preventing micturition. Drugs: ephedrine, imipramine, and estrogens. α -adrenergic blockers or antagonists relax the urethra, enhancing micturition. Drugs: phenoxybenzamine.

- **β -adrenergic receptors** are found primarily in the detrusor muscle and when stimulated cause relaxation of the bladder wall, preventing micturition. Drugs: flavoxate and progestins.
- **Cholinergic receptors** are found primarily in the detrusor muscle and when stimulated cause contraction of the bladder wall, enhancing micturition. Drugs: bethanechol and neostigmine. Anticholinergic medications block the receptors, inhibiting micturition. Drugs: oxybutynin and propantheline.

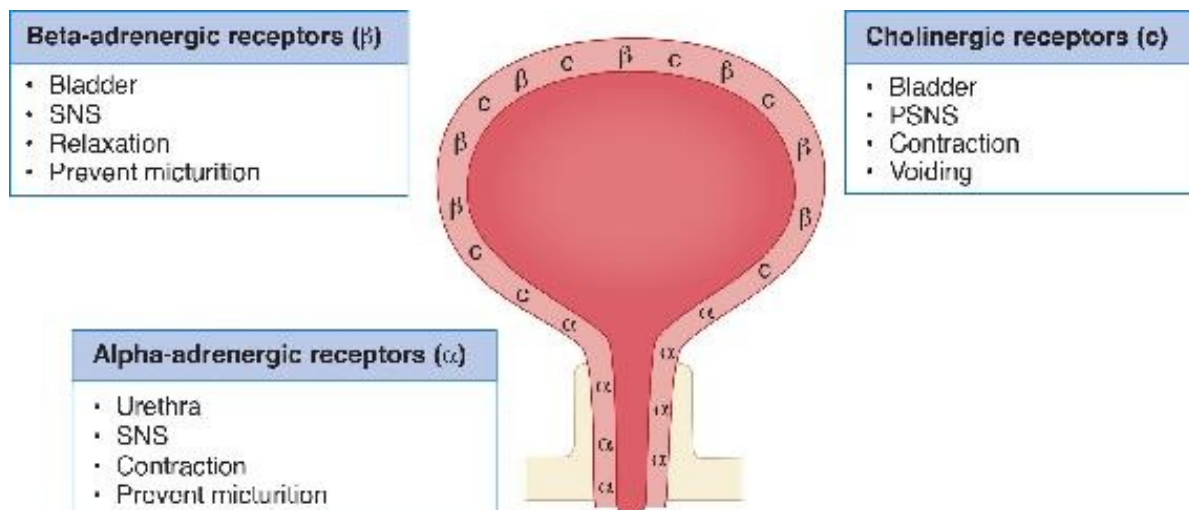

Figure II-2-2. Continence and Micturition

EVALUATION OF INCONTINENCE

History: The patient should complete a 3-day (full, 24-hour days) voiding diary, a record of the bladder's behavior that helps to identify the diagnosis.

- List the amount of fluid taken in and the amount of urine produced.
- Record each individual drink with its volume, each voiding with its volume (by using a measuring cup), and each incident of urine loss.
- For each event, record how much urge is felt and whether there is pain at, before, or after voiding.

Urine loss with physical activity suggests **stress**.

Urge to empty but not getting to the toilet fast enough suggests **urge**.

Incontinence with both physical activity and sense of urgency suggests **mixed**.

Continuous loss of urine day and night suggests **fistula**.

Physical exam: An **abdominal** exam should rule out masses, ascites, and organomegaly, which can influence intra-abdominal pressure.

- Assess **pudendal** nerve innervation of the perineum with the bulbocavernosus and clitoral sacral reflex (lightly brushing the labia majora or tapping the clitoris should produce a reflex of the external anal sphincter muscle).
- Do pelvic exam to evaluate for inflammation, infection, and atrophy, which can increase **bladder** sensitivity and lead to urgency, frequency, and dysuria.
- **Vaginal wall** prolapse findings will identify cystocele, rectocele, and enterocele.
- Perform **Q-tip test** to assess for hypermobility of the urethrovesical junction.

With patient in supine position, place a sterile, well-lubricated cotton-tipped swab in the urethra (angle the swab **<30 degrees from the horizontal**; with inadequate bladder neck support, angle will be >30 degrees)

Urinalysis & culture: A urinalysis should be performed in all patients, looking for leukocytes (WBC), bacteria, and RBC.

- Many **WBC** and **bacteria** would suggest a UTI; do urine culture for identification of bacteria and antibiotic sensitivities. Treat with appropriate antibiotics.
- Microscopic **hematuria** would suggest a bladder stone or foreign body and tumor. Do further work-up with cystoscopy.

Post-void residual	<100 mL
Sensation of fullness	200–225 mL
Urge to void	400–500 mL

Table II-2-1. Cystometric Volume Measurements

Cystometric studies: Basic office cystometry begins with the patient emptying the bladder as much as possible. A urinary catheter is first used to empty the bladder and then left in place to infuse saline by gravity retrograde assessing the following:

- **Residual volume:** how much is left in bladder after voiding (normal <100 mL)
- **Sensation-of-fullness volume:** how much infusion (in mL) until patient senses fluid in bladder (normal 200–225 mL)
- **Urge-to-void volume:** how much infusion (in mL) until patient feels the need to empty bladder (normal 400–500 mL)

- **Involuntary bladder contractions:** detect involuntary detrusor contractions by watching saline level in syringe rise or fall (absence of contractions is normal)

CLASSIFICATION OF INCONTINENCE

Most of the following types of incontinence result when bladder pressure rises in isolation of increases in urethral pressure.

Genuine stress incontinence (most common incontinence in **young women**) is the result of rises in bladder pressure due to intra-abdominal pressure increases (e.g., coughing and sneezing). These rises in bladder pressure are not transmitted to the proximal urethra because it is no longer a pelvic structure, owing to loss of support from pelvic relaxation. This may be associated with urethral hypermobility (see Q-tip test) or less commonly with intrinsic sphincteric deficiency.

GYN TRIAD

Stress Incontinence

- Involuntary loss of urine
- With coughing and sneezing
- No urine lost at night

- **History.** Loss of urine occurs in small spurts simultaneously with coughing or sneezing. **It does not take place when the patient is asleep.**
- **Examination.** Pelvic examination may reveal a cystocele. Neurologic examination is normal. The Q-tip test is positive—when a lubricated cotton-tip applicator is placed in the urethra and the patient increases intraabdominal pressure, the Q-tip will rotate >30 degrees.
- **Investigative studies.** Urinalysis and culture are normal. Cystometric studies are normal with no involuntary detrusor contractions seen.
- **Management.** Medical therapy includes Kegel exercises and estrogen replacement in postmenopausal women. Surgical therapy aims to elevate the urethral sphincter so that it is again an intraabdominal location (urethropexy). This is done by attachment of the sphincter to the symphysis pubis, using the Burch procedure as well as the Marshall-Marchetti-Krantz (MMK) procedure. The success rate of both of these procedures is 85–90%. A minimally invasive surgical procedure is the tension-free vaginal tape procedure in which a mesh tape is placed transcutaneously around and under the mid urethra. It does not elevate the urethra but forms a resistant platform against intra-abdominal pressure.

GYN TRIAD

Hypertonic Bladder

- Involuntary loss of urine
- Cannot suppress urge to void
- Urine loss day and night

Motor urge (hypertonic) incontinence (most common incontinence in **older women**) is the result of involuntary rises in bladder pressure, occurring from idiopathic detrusor contractions that cannot be voluntarily suppressed.

- **History.** Loss of urine occurs in large amounts often without warning. This can take place both day and night. The most common symptom is urgency.
- **Examination.** Pelvic examination shows normal anatomy. Neurologic examination is normal.
- **Investigative studies.** Urinalysis and culture are normal. Cystometric studies show normal residual volume, but involuntary detrusor contractions are present even with small volumes of urine in the bladder.
- **Management.** Anticholinergic medications (e.g., oxybutynin); NSAIDs to inhibit detrusor contractions; tricyclic antidepressants; calcium-channel blockers.

Mixed incontinence (mostly older women) is a combination of both stress and urge incontinence. The contribution of each type of involuntary urine loss varies by individual.

- **History.** Loss of urine may occur with **both** physical activity, coughing and sneezing as well as after experiencing an overwhelming urge to urinate.

- **Examination.** Pelvic exam may or may not show vaginal prolapse (cystocele, rectocele, or enterocele). Q-tip test is variable. Pudendal nerve innervation will be normal.
- **Investigative studies.** Urinalysis will be unremarkable. Cystometry will show a normal residual volume, but sensation-of-fullness and urge-to-void volume may be decreased. Involuntary detrusor contractions may be seen.
- **Management.** No single therapy works for everyone; options will be directed by whether the stress or the urge component is greater.

With **functional incontinence** (mostly older women), urinary storage and emptying functions are intact but the patient is unable to get to the toilet on time, whether physically challenged (not moving quickly enough out of a wheelchair due to arthritis or Parkinson's disease) or psychologically challenged (unclear thinking or communication due to Alzheimer's or dementia).

- **History.** Primary finding is inability to toilet oneself in a timely fashion. Loss of urine can vary, from small leakages to full emptying of the bladder.
- **Examination.** Varies with individual but the bladder support and innervation are intact.
- **Investigative studies.** Urinalysis and cystometry will be unremarkable. Involuntary detrusor contractions are not seen.
- **Management.** Treatment of the underlying medical condition; possible bladder training and pelvic floor exercises (Kegel exercises).

With **overflow (hypotonic) incontinence**, a rise in bladder pressure occurs gradually from an overdistended, hypotonic bladder. When the bladder pressure exceeds the urethral pressure, involuntary urine loss occurs but only until the bladder pressure equals urethral pressure. **The bladder never empties.** Then the process begins all over. This may be caused by denervated bladder (e.g., diabetic

neuropathy, multiple sclerosis) or systemic medications (e.g., ganglionic blockers, anticholinergics).

GYN TRIAD

Hypotonic Bladder

- Involuntary loss of urine
- Detrusor muscle not contracted
- Urine loss day and night

- **History.** Loss of urine occurs intermittently in small amounts. This can take place **both day and night**. The patient may complain of pelvic fullness.
- **Examination.** Pelvic examination may show normal anatomy; however, the neurologic examination will show decreased pudendal nerve sensation.
- **Investigative studies.** Urinalysis and culture are usually normal, but may show an infection. Cystometric studies show **markedly increased residual volume**, but involuntary detrusor contractions do not occur.
- **Management.** Possible intermittent self-catheterization, discontinuation of the offending systemic medications, cholinergic medications to stimulate bladder contractions, and α -adrenergic blocker to relax the bladder neck.

GYN TRIAD

Bypass Incontinence

- Involuntary loss of urine
- History: radical pelvic surgery or radiation
- Urine loss day and night continuously

With **fistula**, the normal urethral-bladder mechanism is intact but is bypassed by urine leaking out through a fistula from the urinary tract.

- **History.** The patient usually has a history of radical pelvic surgery or pelvic radiation therapy. Loss of urine **occurs continually** in small amounts. This can take place **both day and night**.
- **Examination.** Pelvic examination may show normal anatomy and normal neurologic findings.
- **Investigative studies.** Urinalysis and culture are normal. An intravenous pyelogram (IVP) will demonstrate dye leakage from a urinary tract fistula. With a urinary tract-vaginal fistula, intravenous indigo carmine dye will leak onto a vaginal tampon.
- **Management.** Surgical repair of the fistula.

DISORDERS OF THE VAGINA AND VULVA

LEARNING OBJECTIVES

- Describe the common causes, diagnosis, and treatment of vaginal discharge
 - List the most common vulvar diseases
-

VAGINAL DISCHARGE

A 25-year-old woman complains of a whitish vaginal discharge. She states that this is the first time she has this complaint, and it is associated with vaginal and vulvar pruritus. There is no significant medical history, and she is not on oral contraception.

Diagnostic Tests

- **Visual inspection:** The vulva and vagina should be examined for evidence of an inflammatory response as well as the gross characteristics of the vaginal discharge seen on speculum examination.
- **Vaginal pH:** Normal vaginal pH is an acidic <4.5 . Identification of the pH is easily performed using pH-dependent Nitrazine paper. Normal vaginal discharge leaves the paper yellow, whereas an elevated pH turns the paper dark.
- **Microscopic examination:** Two drops of the vaginal discharge are placed on a glass slide with a drop of normal saline placed on one, and a drop of KOH placed on the other. The two sites are covered with cover slips and examined under the microscope for WBC, pseudohyphae, trichomonads, and clue cells.

BACTERIAL VAGINOSIS

Bacterial vaginosis is the **most common** (50%) cause of vaginal complaints in the United States. It is not a true infection, but rather an alteration in concentrations of normal vaginal bacteria. The normal predominant lactobacilli are replaced by massive increases in concentrations of anaerobic species and facultative aerobes. It is frequently seen postmenopausally because of low levels of estrogen.

GYN TRIAD

Bacterial Vaginosis

- Vaginal discharge pH >4.5
- Fishy odor
- “Clue” cells

Bacterial vaginosis is not sexually transmitted, but rather is associated with sexual activity. The **most common** patient complaint is a fishy odor. Itching and burning are not present.

Speculum examination: The vaginal discharge is typically thin, grayish-white. No vaginal inflammation is noted. Vaginal pH is elevated >4.5. A positive “**whiff**” test is elicited when KOH is placed on the discharge, releasing a fishy odor.

Wet mount: Microscopic examination reveals “**clue cells**” on a saline preparation. These are normal vaginal epithelial cells with the normally sharp cell borders obscured by increased numbers of anaerobic bacteria. WBCs are rarely seen.

Management. Oral or vaginal metronidazole or clindamycin; metronidazole is safe during pregnancy (including first trimester).



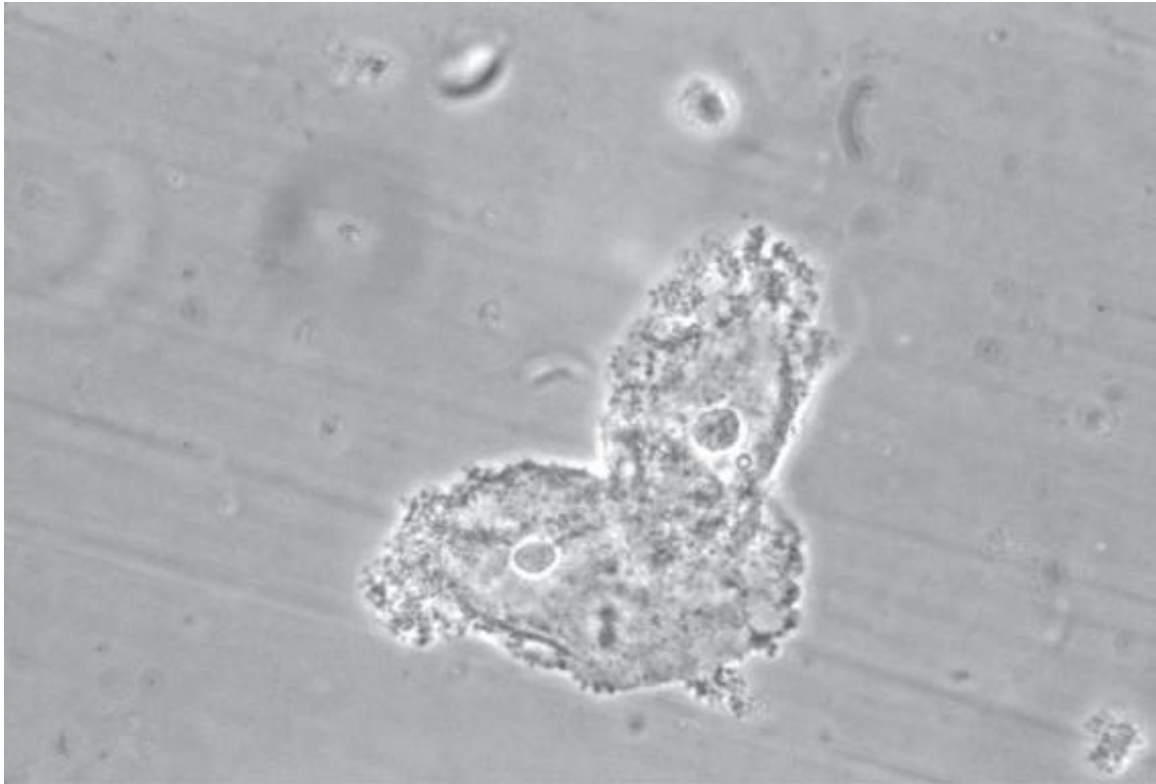

phil.cdc.gov

Figure II-3-1. Clue Cells on Wet Mount

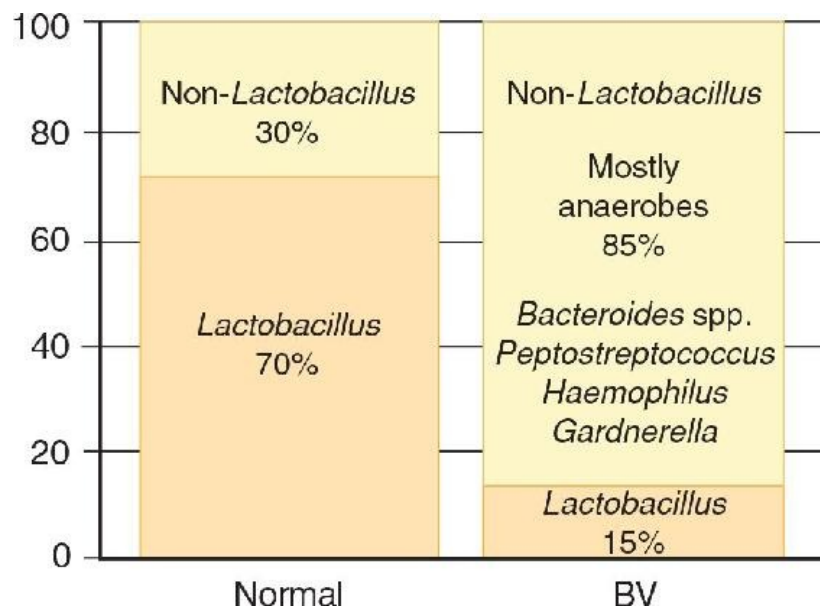

Figure II-3-2. Change in Vaginal Flora with Bacterial Vaginosis (BV)

TRICHOMONAS VAGINITIS

Trichomonas vaginitis is the **most common cause of vaginal complaints worldwide** and the second most common sexually transmitted disease (**STD**) in the United States. It is caused by a flagellated pear-shaped protozoan that can reside asymptotically in male seminal fluid.

GYN TRIAD

Trichomonas Vaginitis

- Vaginal discharge >4.5
- Itching and burning
- “Strawberry” cervix

The **most common patient complaint** is vaginal discharge associated with itching, burning, and pain with intercourse.

Speculum Examination: Vaginal discharge is typically frothy and green. The vaginal epithelium is frequently edematous and inflamed. The erythematous cervix may demonstrate the characteristic “**strawberry**” appearance. Vaginal pH is elevated >4.5.

Wet Mount: Microscopic examination reveals actively motile “trichomonads” on a saline preparation. WBCs are seen.

Management: Oral metronidazole for both the patient and her sexual partner. Vaginal metronidazole gel has a 50% failure rate. Metronidazole is safe during pregnancy (including first trimester).

CANDIDA (YEAST) VAGINITIS

Candida (yeast) vaginitis is the **second most common vaginal complaint in the United States**. The **most common** organism is *Candida albicans*. It is not transmitted sexually.

GYN TRIAD

Candida (Yeast) Vaginitis

- Vaginal discharge pH <4.5
- Itching and burning
- Pseudohyphae

Risk factors include diabetes mellitus, systemic antibiotics, pregnancy, obesity, and decreased immunity.

The **most common patient complaint** is itching, burning, and pain with intercourse. *Candida* vaginitis is seen in non-sexually active patients as well.

Speculum Examination: Vaginal discharge is typically curdy and white. The vaginal epithelium is frequently edematous and inflamed. Vaginal pH is normal <4.5.

Wet Mount: Microscopic examination reveals **pseudohyphae** on a KOH prep. WBCs are frequently seen.

Management: Either a single oral dose of fluconazole or a vaginal “azole” cream. An asymptomatic sexual partner does not need to be treated.

Speculum Exam:

Saline prep
KOH prep

**Fishy
odor**
pH >4.5

Bacterial Vaginosis

#1 in US: anaerobes > lactobacillus

Discharge: thin, gray, + **whiff test**

Wet Mount: no WBC, yeast but + “clue” cells

Rx: **Metronidazole** or **clindamycin** (not STD)

**Itching
Burning**
pH >4.5

Trichomonas Vaginitis

#1 in world protozoa, **STD**

Discharge: frothy & green, “**strawberry cervix**”

Wet Mount: WBC & motile trichomonads (saline)

Rx: **Metronidazole** (treat sex partner)

**Itching
Burning**
pH <4.5

Yeast Vaginitis

#2 in US: Candida species common, not STD

Discharge: “**cottage cheese**”

Wet Mount: WBC (saline) hyphae (KOH)

Rx: PO **fluconazole** or “**azole**” creams (not STD)

Used with permission: Elmar Sakala, MD

Figure II-3-3. Vaginal Discharge

PHYSIOLOGIC DISCHARGE

Physiologic discharge is the result of the thin, watery cervical mucus discharge seen with estrogen dominance. It is a normal phenomenon and becomes a complaint with prolonged anovulation, particularly in patients with wide eversion of columnar epithelium.

Risk factors include chronic anovulatory conditions such as polycystic ovarian syndrome (PCOS).

The **most common patient complaint** is increased watery vaginal discharge. There is no burning or itching.

Speculum Exam: The columnar epithelium of the endocervical canal extends over a wide area of the ectocervix, producing abundant mucus discharge. Vaginal discharge is typically thin and watery. The vaginal epithelium is normal, appearing with no inflammation. Vaginal pH is normal (<4.5).

Wet Mount: Microscopic examination reveals an absence of WBCs, “clue cells,” trichomonads, or pseudohyphae.

Management: Steroid contraception with progestins, which will convert the thin, watery, estrogen-dominant cervical discharge to a thick, sticky progestin-dominant mucus.

VULVAR DISEASES

BENIGN VULVAR LESIONS

- **Molluscum contagiosum.** A common benign, viral skin infection. Most commonly seen in children, sexually active adults, and immunodeficient patients. The molluscipox virus causes spontaneously regressing, umbilicated tumors of the skin rather than pox-like vesicular lesions. Molluscum contagiosum is transmitted primarily through direct skin contact with an infected individual. **Management** includes observation, curettage, and cryotherapy.
- **Condylomata acuminata.** These are benign cauliflower-like vulvar lesions due to HPV types 6 & 11. They have no malignant predisposition. Condylomata are discussed in detail in chapter 7. **Management** is treatment of the clinical lesions only.
- **Bartholin cyst.** If the orifice of the Bartholin duct becomes obstructed, mucous produced by the gland accumulates, leading to cystic dilation proximal to the obstruction. Obstruction is often caused by local or diffuse vulvar edema. Bartholin cysts are usually sterile. **Management** is conservative unless pressure symptoms occur due to size.
- **Bartholin abscess.** An abscess of the Bartholin gland may occur due to infection (mostly caused by *E. coli* and anaerobic *Bacteroides* species, and seldom due to gonococcus). **Management.** Outpatient treatment is I&D with placement of a Word catheter under local anesthesia. The balloon is inflated and left in place for a month to allow a drainage tract to form. Antibiotic treatment is usually not needed.

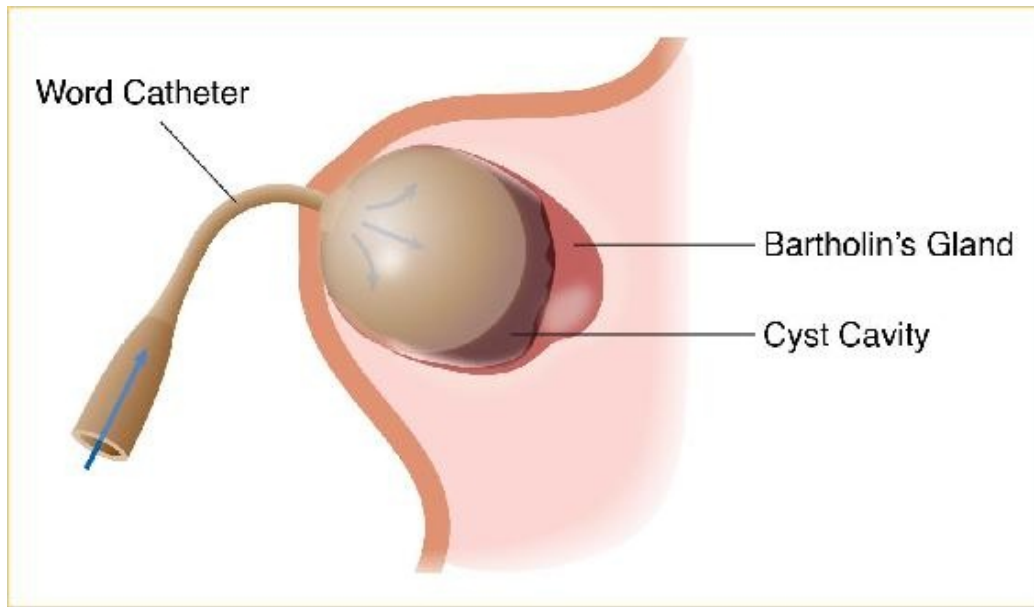

Figure II-3-4. Use of Word Catheter

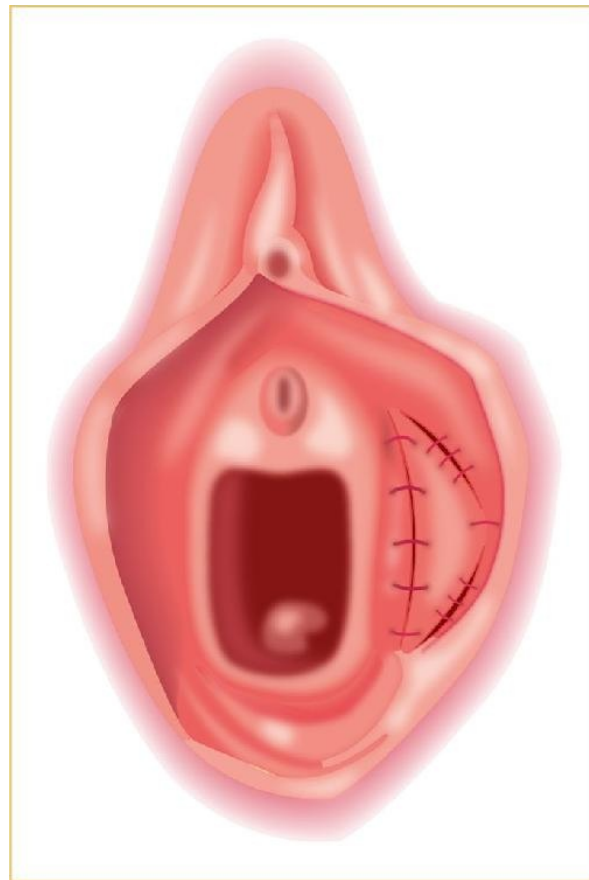

Figure II-3-5. Marsupialization

VULVAR LESION WITH PRURITUS/NEOPLASIA

A 70-year-old woman complains of vulvar itching for a year. She has been treated with multiple steroid medications with no relief. On pelvic examination there is a well-defined, 1 cm white lesion of the left labia minora. No other lesions in the vulva are noted; however, there is a clinical enlargement of a left inguinal node.

The **most common symptom** of both benign and malignant lesions is **vulvar itching**, resulting in scratching. Differential diagnosis includes sexually transmitted diseases, benign vulvar dermatosis, or cancers.

Premalignant vulvar dermatosis

These are benign lesions with **malignant predisposition**. The most common symptom is vulvar itching, but most lesions are asymptomatic.

NOTE

Vulvar dystrophies must also be considered in patients presenting with vulvar itching.

- **Squamous hyperplasia.** These lesions appear as whitish focal or diffuse areas that are firm and cartilaginous on palpation. Histologically, they show thickened keratin and epithelial proliferation. **Management** is fluorinated corticosteroid cream.
- **Lichen sclerosus.** This appears as bluish-white papula that can coalesce into white plaques. On palpation they feel thin and parchment-like. Histologically, they show epithelial thinning. **Management** is clobetasol cream.
- **Squamous dysplasia.** These lesions appear as white, red, or pigmented and are often multifocal in location. Histologically, they show cellular atypia restricted to the epithelium without breaking through the basement membrane. The appearance is almost identical to cervical dysplasia. **Management** is surgical excision.
- **CIS.** The appearance is indistinguishable from vulvar dysplasia. Histologically, the cellular atypia is full thickness but does not penetrate the basement membrane. **Management** is laser vaporization and vulvar wide local excision.

Malignant vulvar lesions

Vulvar carcinoma is an **uncommon** gynecologic malignancy, with mean age at diagnosis age 65. It is the fourth most common gynecologic malignancy. Risk factors include older age, cigarette smoking, HIV, and premalignant vulvar dermatosis.

- **Squamous cell** (90%). The **most common** type of invasive vulvar cancer is squamous cell carcinoma, which has been associated with HPV. Pathogenesis is chronic inflammation (for older women) and HPV infection (for younger women). The **most common** stage at diagnosis is stage 1.
- **Melanoma** (5%). The **second most common** histologic type of vulvar cancer is melanoma of the vulva, and the most important prognostic factor for this type of tumor is the depth of invasion. Any dark or black lesion in the vulva should be biopsied and considered for melanoma.
- **Paget's disease.** An uncommon histologic lesion is Paget's disease of the vulva. Paget's disease is characteristically a **red lesion**, which is **most common** in postmenopausal white women. Any patient with a red vulvar lesion must be considered for the possibility of Paget's disease. Most of the time Paget's disease is an intraepithelial process; however, in approximately 18–20% of cases invasion of the basement membrane has been identified. Patients with Paget's disease of the vulva have a higher association of other cancers mainly from the GI tract, the genitourinary system, and breast.

There is **no screening** test.

Diagnosis. All vulvar lesions of uncertain etiology should be **biopsied**. Patients with vulvar pruritus should be considered for the possibility of preinvasive or invasive vulvar carcinomas if there is a vulvar lesion. A biopsy of this patient's lesion reveals invasive squamous cell carcinoma of the vulva.

Pattern of spread starts with local growth and extension that embolizes to inguinal lymph nodes, and then sees hematogenous spread to distant sites.

Staging. Staging is **surgical** and utilizes the **TNM** (tumor, nodes, metastasis) classification. **Stage 1 is the most common stage.**

Management.

- **Wide local excision only:** used only for stage IA; risk of metastasis is negligible so no lymphadenectomy is needed
- **Modified radical vulvectomy:** involves radical local excision
Ipsilateral inguinal dissection is used only if stage is IB & unifocal, lesion >1 cm from midline, AND no palpable nodes
Bilateral inguinal dissection is used if at least stage IB or a centrally located lesion OR palpable inguinal nodes or positive ipsilateral nodes
- **Radical vulvectomy:** involves removal of labia minora & majora, clitoris, perineum, perineal body, mons pubis; seldom performed due to high morbidity
- **Pelvic exenteration.** In addition to radical vulvectomy, it involves removal of cervix, vagina, and ovaries in addition to lower colon, rectum, and bladder (with creation of appropriate stomas); seldom indicated or performed due to high morbidity.
- **Radiation therapy:** used for patients who cannot undergo surgery

Radical vulvectomy	Removes entire vulva (subcutaneous and fatty tissue, labia minora and majora, perineal skin, clitoris)	Sexual dysfunction
Modified radical vulvectomy	Wide local excision (for unilateral labial lesions that do not cross the midline)	Less sexual morbidity
Lymphadenectomy	Inguinal node dissection (bilateral if midline lesions >1 mm invasion; unilateral selectively)	Lower-extremity edema

Table II-3-1. Management of Vulvar Carcinoma

DISORDERS OF THE CERVIX AND UTERUS

LEARNING OBJECTIVES

- Explain the use of vaccination to prevent cervical dysplasia
 - List the common findings and their significance when diagnosing cervical lesions
 - Give an overview of the epidemiology and management of cervical neoplasia
 - Describe Müllerian anomalies
 - Give a differential diagnosis for enlarged uterus and describe the treatment and prognosis of endometrial neoplasia
-

CERVICAL LESIONS

CERVICAL POLYPS

Cervical polyps are finger-like growths that start on the surface of the cervix or endocervical canal. These small, fragile growths hang from a stalk and push through the cervical opening. Their cause is not completely understood; they may be associated with chronic inflammation, an abnormal response to increased levels of estrogen, or thrombosed cervical blood vessels.

Cervical polyps are relatively common, especially in older multiparous women. In most cases only a single polyp is present, but sometimes two or three are found.

- History is usually positive for vaginal bleeding, often after intercourse; this bleeding occurs between normal menstrual periods.
- Speculum examination reveals smooth, red or purple finger-like projections from cervical canal.
- Cervical biopsy typically reveals mildly atypical cells and signs of infection.

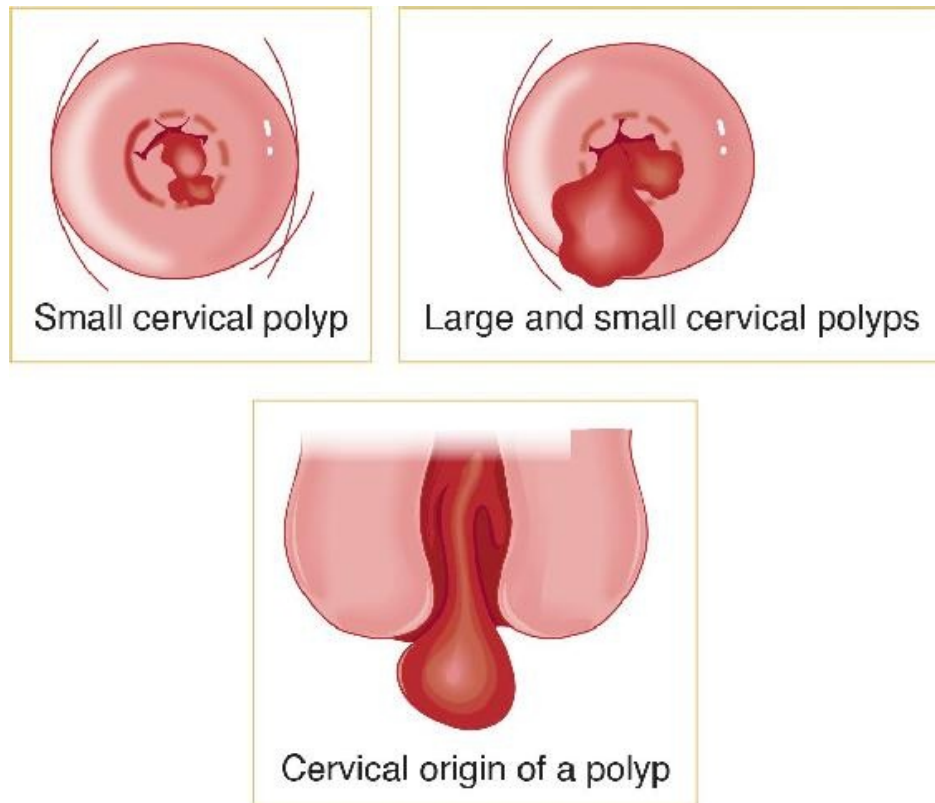

Figure II-4-1. Cervical Polyps

Management. Remove with gentle twisting or by tying a surgical string around the base and cutting it off (the base is removed by electrocautery or laser). Post-removal, give antibiotics even in the absence of infection because many polyps are infected. Although most cervical polyps are benign, the removed tissue should be sent to pathology. Regrowth of polyps is uncommon.

NABOTHIAN CYSTS

Nabothian cysts are mucus-filled cysts on the surface of the uterine cervix. The cervical canal is lined by glandular cells that normally secrete mucus. These endocervical glands can become covered by squamous epithelium through metaplasia.

This is a benign condition. Rarely, cysts may become so numerous or enlarged that the cervix becomes clinically enlarged.

- These nests of glandular cells (nabothian glands) on the cervix may become filled with secretions. As secretions accumulate, a smooth, rounded lump may form just under the surface of the cervix and become large enough to be seen or felt upon examination.
- Each cyst appears as a small, white, pimple-like elevation. The cysts can occur singly or in groups, and they are not a threat to health. The cysts are more common in women of reproductive age, especially women who have already had children. There are no observable symptoms.

Pelvic examination reveals a small, smooth, rounded lump (or collection of lumps) on the surface of the cervix. Rarely, a colposcopic exam is necessary to distinguish nabothian cysts from other types of cervical lesions.

Management. No treatment necessary; however, nabothian cysts do not clear spontaneously. They can be easily cured through electrocautery or cryotherapy, either of which can be done in the doctor's office.

CERVICITIS

Often with cervicitis, there are no symptoms except vaginal discharge. The **most common finding** is mucopurulent cervical discharge and a friable cervix. This diagnostic finding is confirmed by endocervical bleeding easily induced by passage of a cotton swab through the cervical os. No pelvic tenderness is noted. Patient is afebrile.

Routine cervical cultures are positive for chlamydia or gonorrhea. WBC and ESR are normal.

Management. Oral azithromycin in a single dose or oral doxycycline BID for 7 days

CERVICAL NEOPLASIA

ABNORMAL PAP SMEAR

A 24-year-old woman is referred because of a Pap smear showing HSIL (high-grade squamous intraepithelial lesion). The patient states that her Pap smear three years ago was negative. She has been on combination steroid vaginal ring contraception for the past four years. Her cervix appears unremarkable on gross visual inspection.

Premalignant lesions of the cervix are usually **asymptomatic**. The progression from premalignant to invasive cancer has been reported to be approximately 8–10 years. Most lesions will spontaneously regress; others remain static, with only a minority progressing to cancer.

The **most common etiology** of cervical cancer is the human papilloma virus (HPV). More than 75 subtypes of HPV have been identified.

- HPV **16, 18, 31, 33, and 35** are the most common HPV types associated with **premalignant and cancerous lesions of the cervix**.
- HPV **6 and 11** are the most common HPV types associated with **benign condyloma acuminata**.

Figure II-4-2. Natural History of Cervical Dysplasia: Response to HPV Types

Risk factors include early age of intercourse, multiple sexual partners, cigarette smoking, and immunosuppression. The mediating factor for all these conditions is probably HPV.

Screening and Performing of a Pap smear

The best screening test for premalignant lesions is **cytology**. Cytologic screening uses the **Pap test**. The **most common site** for cervical dysplasia is the transformation zone (T-zone).

- **How is it performed?** Two specimens are obtained with the Pap smear: an ectocervical sample performed by scraping the T-zone with a spatula and an endocervical sample obtained with a cytobrush in a nonpregnant woman or a cotton-tip applicator in a pregnant woman.
- **What cytologic screening methods can be used?**
 - With the **conventional method**, the specimens are smeared onto a glass slide, which is placed in fixative and then microscopically examined.
 - With the **thin-layer, liquid-based cytology**, the specimens are rinsed into a preserving solution and then deposited on a slide as a thin layer of processed cells.

Both methods are equivalent for cancer screening but the liquid-based method has the advantage of doing reflex HPV-DNA typing.

Pap smear should be started at the following ages:

- **Age <21:** no Pap test or screening for HPV, regardless of sexual activity
- **Age 21:** Start Pap test with cytology alone without HPV testing; the recommendation is the same whether HPV vaccinated or not

The frequency of recommended Pap smear is as follows:

- **Age 21–29:** repeat Pap every three years with cytology alone; do not perform HPV testing in this age group
- **Age 30–65:** repeat Pap every three years with cytology but no HPV testing **OR** repeat Pap every five years if both cytology and HPV testing (the recommended option in this age group)

Pap smears should be discontinued:

- **After age 65** if negative cytology and/or HPV tests for past 10 years **AND** no history of CIN 2, CIN 3, or cervical carcinoma
- **Any age** if total hysterectomy **AND** no history of cervical neoplasia

Classification of a Pap smear

The **Bethesda system** is the current classification used in the United States.

- **Negative** for intraepithelial lesion or malignancy; comments may report trichomoniasis, candida, BV, HSV, or atrophy

- **Abnormal squamous cells** (99% of abnormal Pap smears)

ASC-US (atypical squamous cells of undetermined significance): changes suggestive of but not adequate to label LSIL

LSIL (low-grade squamous intraepithelial lesion): biopsy is expected to show histologic findings of HPV, mild dysplasia, or CIN 1

ASC-H (atypical squamous cells can't rule out HSIL): changes suggestive of but not adequate to label HSIL

HSIL (high-grade squamous intraepithelial lesion): biopsy is expected to show histologic findings of moderate–severe dysplasia, CIN 2, CIN 3, or CIS

Squamous cell carcinoma: biopsy is expected to show histologic findings of invasive cancer

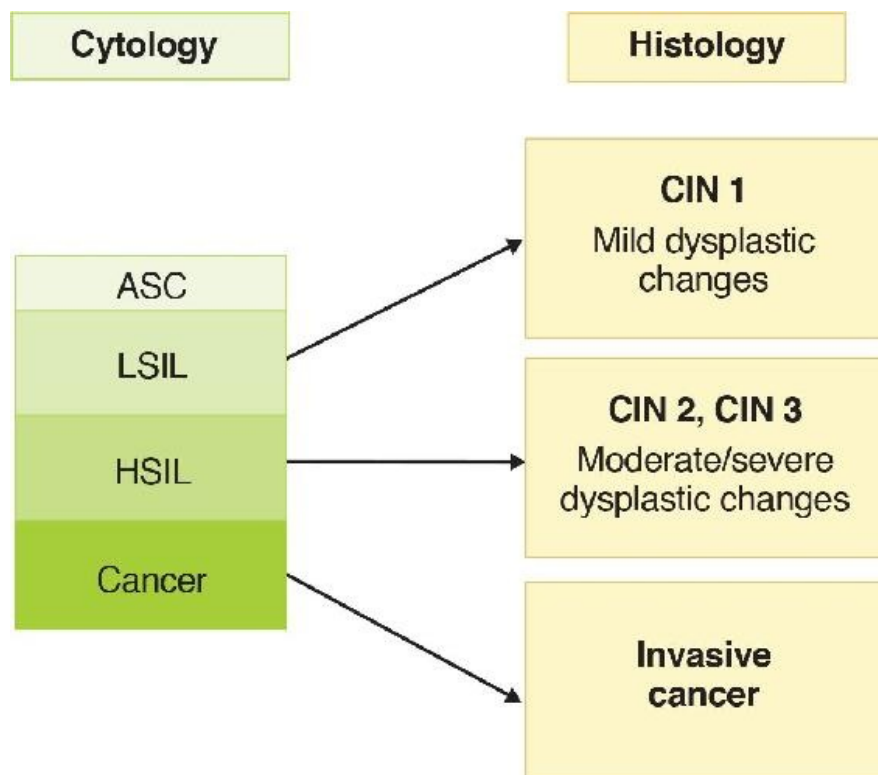

Figure II-4-3. Classification of Cervical Dysplasias

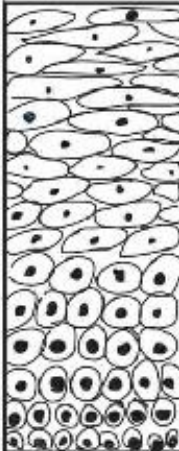





Histology	CIN 1		CIN 2	CIN 3		
	Normal	Very mild dysplasia	Mild dysplasia	Moderate dysplasia	Severe dysplasia	Cancer in situ
						
Cytology		Low-Grade SIL		High-Grade SIL		

Figure II-4-4. Histologic Appearance of Cervical Dysplasia with Progressive Severity

Diagnostic approach to an abnormal Pap smear

- **Accelerated repeat Pap:** an option for findings of ASC-US in patients of any age, and the preferred option with either ASC-US or LSIL in patients age 21–24. Repeat the Pap in 12 months.
 If repeat cytology is negative, repeat Pap in another 12 months.
 If repeat cytology is anything other than negative, proceed to colposcopy and biopsies.
- **HPV DNA testing:** the preferred option for findings of ASC-US in patients age ≥25. It is acceptable but not preferred in patients ages 21–24.
 If liquid-based cytology was used on the initial Pap, one can use this

specimen for DNA testing.

If conventional methods were used, repeat a second Pap. Perform colposcopy only if high-risk HPV DNA is identified.

- **Colposcopy:** indicated for evaluation of LSIL in patients age ≥ 25 and all patients with ASC-H and HSIL. Colposcopy is a magnification of the cervix (10–12x); it is aided by acetic acid, which makes the vascular patterns more visible.

Satisfactory or adequate colposcopy is diagnosed if the entire T-zone is visualized and no lesions disappear into the endocervical canal.

Unsatisfactory or inadequate colposcopy is diagnosed if the entire T-zone cannot be fully visualized.

- **Endocervical curettage (ECC):** All nonpregnant patients undergoing colposcopy that shows metaplastic epithelium entering the endocervical canal will undergo an ECC to rule out endocervical lesions.
- **Ectocervical biopsy:** Lesions identified on the ectocervix by colposcopy (e.g., mosaicism, punctation, white lesions, abnormal vessels) are biopsied and sent for histology.
- **Compare Pap smear and biopsy:** When the biopsy histology is complete, it is compared with the level of Pap smear abnormality to ensure the level of severity is comparable.
- **Cone biopsy:** If the Pap smear is worse than the histology (suggesting the site of abnormal Pap smear cells was not biopsied), then a cone biopsy is performed. Other indications for conization of the cervix include abnormal ECC histology, a lesion seen entering the endocervical canal, and a biopsy showing microinvasive carcinoma of the cervix. Deep cone biopsies can result in an **incompetent cervix**. Another risk of cone biopsy is **cervical stenosis**.

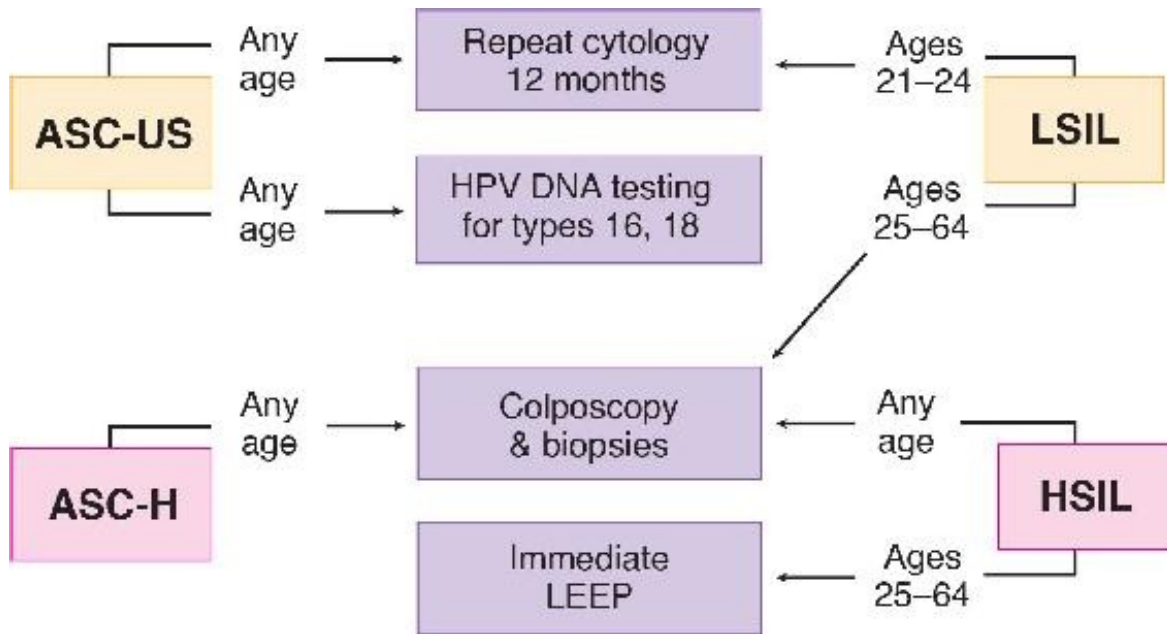

Figure II-4-5. Diagnostic Options for Abnormal Pap Smear (2013)

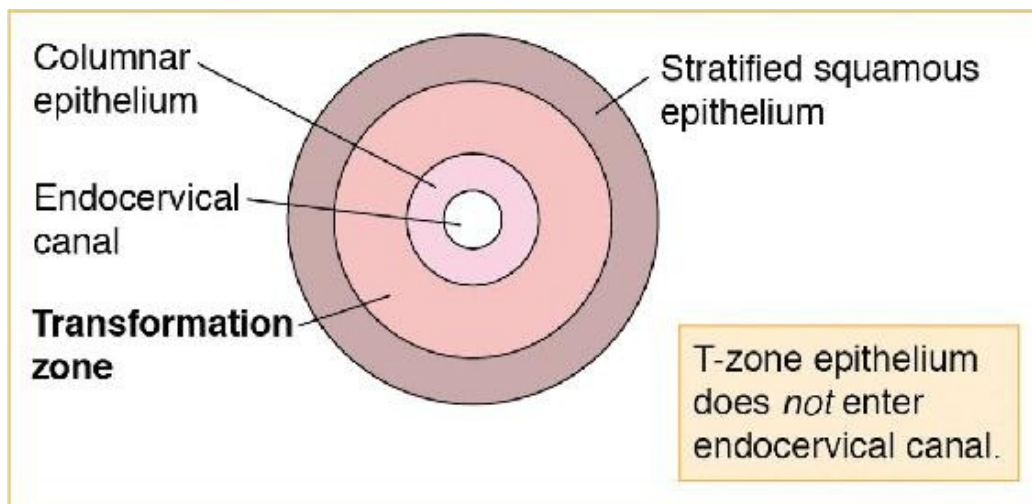

Figure II-4-6. Cervical Dysplasia: Satisfactory Colposcopy

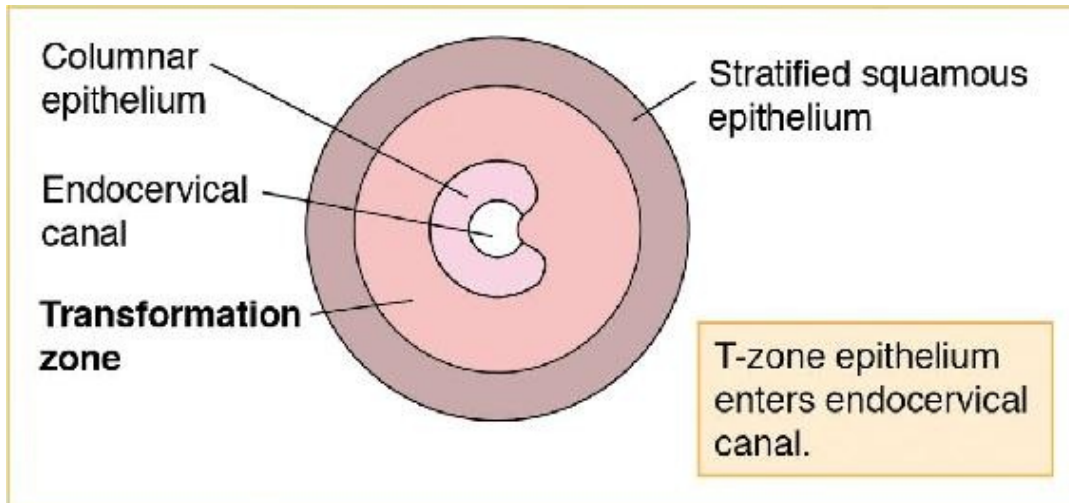

Figure II-4-7. Cervical Dysplasia: Unsatisfactory Colposcopy

Management according to histology

- Observation and follow-up without treatment are appropriate for CIN 1 and include any of the following: repeat Pap in 6 and 12 months; colposcopy and repeat Pap in 12 months; or HPV DNA testing in 12 months.
- Ablative modalities can be used for CIN 1, 2, and 3. These include cryotherapy (freezing), laser vaporization, and electrofulguration.
- Excisional procedures can be used for CIN 1, 2, and 3. These include LEEP (loop electrosurgical excision procedure) or cold-knife conization.
- Hysterectomy is only acceptable with biopsy-confirmed, recurrent CIN 2 or 3.

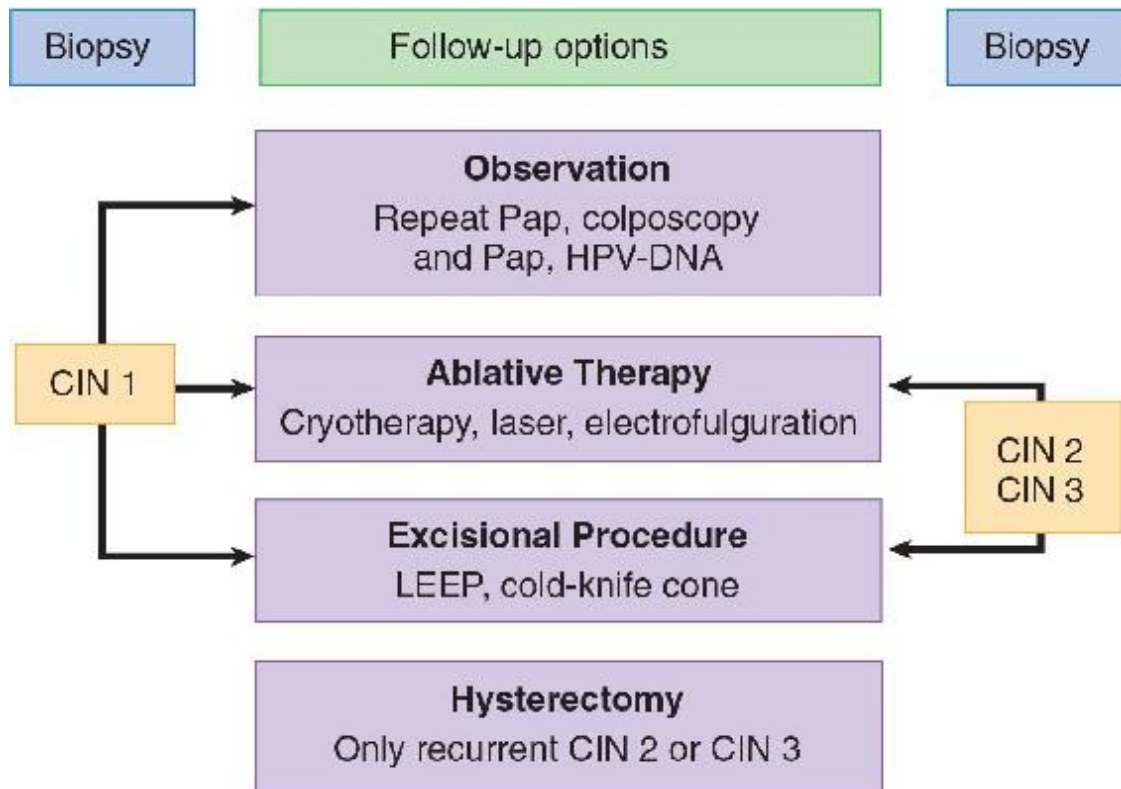

Figure II-4-8. Cervical Dysplasia: Management According to Histology

Follow-Up. Patients treated with either ablative or excisional procedures require follow-up repeat Pap smears, colposcopy and Pap smear, or HPV DNA testing every four to six months for two years.

INVASIVE CERVICAL CANCER

A 43-year-old woman complains of intermenstrual postcoital bleeding for the past six months between regular menstrual cycles that occur every 28 days. On pelvic examination a 3 cm exophytic mass is seen from the anterior lip of the cervix. The rest of the pelvic examination, including a rectovaginal examination, is normal.

Invasive cervical cancer is cervical neoplasia that has penetrated through the basement membrane. Patients can present with postcoital vaginal bleeding. Other symptoms include irregular vaginal bleeding and, in advanced stages, lower extremity pain and edema.

Cervical carcinoma is the **third most common gynecologic malignancy**; 45 is the mean age at diagnosis.

Diagnostic Tests/Findings

- **Cervical biopsy.** The initial diagnostic test should be a cervical biopsy; the most common diagnosis is squamous cell carcinoma.
- **Metastatic workup.** Once a tissue diagnosis of invasive carcinoma is made, a metastatic workup should be done that includes pelvic examination, chest x-ray, intravenous pyelogram, cystoscopy, and sigmoidoscopy.
- **Imaging studies.** Invasive cervical cancer is the only gynecologic cancer that is staged clinically; an abdominal pelvic CT scan or MRI cannot be used for clinical staging.

Staging is **clinical** based on pelvic examination and may include an intravenous pyelogram (IVP), cystoscopy, or proctoscopy. It does not require surgical procedure other than a biopsy. **Stage 1** is the most common stage.

Management. Patients treated surgically are evaluated for risk factors for metastatic disease and tumor recurrence. These include metastatic disease to the lymph nodes, tumor size >4 cm, poorly differentiated lesions, or positive margins. Patients with these findings are offered adjuvant therapy (radiation therapy and chemotherapy).

Specific by stage:

- **Stage Ia1:** total simple hysterectomy, either vaginal or abdominal
- **Stage Ia2:** modified radical hysterectomy
- **Stage IB or IIA:** either radical hysterectomy with pelvic and paraaortic lymphadenectomy (if premenopausal) and peritoneal washings OR pelvic radiation (if postmenopausal); in those who can tolerate surgery, a radical hysterectomy is preferred, although studies have demonstrated equal cure rates with radiation or surgical treatment
- **Stage IIB, III, or IV:** radiation therapy and chemotherapy for all ages

Ia1	<ul style="list-style-type: none"> • ≤3 mm • Minimal invasion 	Total simple hysterectomy
Ia2	<ul style="list-style-type: none"> • >3 mm but ≤5 mm • Microinvasion 	Modified radical hysterectomy
IB	<ul style="list-style-type: none"> • >5 mm • Frank invasion 	Radical hysterectomy

Table II-4-1. Stage I—Most Common (Spread Limited to Cervix)

All patients with invasive cervical cancer should be followed up with Pap smear every three months for two years after treatment, and then every six months for the subsequent three years.

- Patients who have a **local recurrence** can be treated with radiation therapy; if they had received radiation previously, they might be considered candidates for a pelvic exenteration.
- Patients with **distant metastases** should be considered for chemotherapy treatment. The most active chemotherapeutic agent for cervical cancer is cisplatin.

CERVICAL NEOPLASIA IN PREGNANCY

A 25-year-old woman with intrauterine pregnancy at 14 weeks by dates is referred because of a Pap smear showing as HSIL (high-grade squamous intraepithelial lesion). On pelvic examination there is a gravid uterus consistent with 14 weeks size, and the cervix is grossly normal to visual inspection.

Diagnostic Tests/Findings

- **Effect of pregnancy.** Pregnancy per se does not predispose to abnormal cytology and does not accelerate precancerous lesion progression into invasive carcinoma.
- **Colposcopy and biopsy.** A patient who is pregnant with an abnormal Pap smear should be evaluated in the same fashion as when in a nonpregnant state. An abnormal Pap smear is followed with colposcopy with the aid of acetic acid for better visualization of the cervix. Any abnormal lesions of the ectocervix are biopsied.
- **Perform an ECC?** Owing to increased cervical vascularity, ECC is not performed during pregnancy.

Management.

- **CIN.** Patients with intraepithelial neoplasia or dysplasia should be followed with Pap smear and colposcopy every three months during the pregnancy. At 6–8 weeks postpartum the patient should be reevaluated with repeat colposcopy and Pap smear. Any persistent lesions can be definitively treated

postpartum.

- **Microinvasion.** Patients with microinvasive cervical cancer on biopsy during pregnancy should be evaluated with cone biopsy to ensure no frank invasion. If the cone biopsy specimen shows microinvasive carcinoma during pregnancy, these patients can also be followed conservatively, delivered vaginally, reevaluated, and treated two months postpartum.
- **Invasive cancer.** If the punch biopsy of the cervix reveals frankly invasive carcinoma, then treatment is based on the gestational age.

In general, if a diagnosis of invasive carcinoma is made **before 24 weeks** of pregnancy, the patient should receive definitive treatment (e.g., radical hysterectomy or radiation therapy).

If the diagnosis is made **after 24 weeks** of pregnancy, then conservative management up to about 32–33 weeks can be done to allow for fetal maturity to be achieved, at which time cesarean delivery is performed and definite treatment begun.

PREVENTION OF CERVICAL DYSPLASIA BY VACCINATION

The 9 valent HPV recombinant vaccine [Gardasil-9] is recommended for all females age 9–26, with target age 11–12.

- The vaccine uses noninfectious particles to protect against 9 HPV types (6, 11, 16, 18, 31, 33, 45, 52, 58).
- Three doses are given: initial, then two months later, then six months later, for an approximate cost of \$300.

Recommendations

- Administer to all females age 9–26, with target age 11–12. Efficacy is highest before the patient's immune system has been presented with HPV.
- Testing for HPV is not recommended before vaccination. No easy method of identifying all HPV types is currently available.
- Continue regular Pap smears according to current guidelines because the vaccine does not prevent against all HPV types that can cause genital warts or cervical cancer.
- Sexually active women can receive the vaccine. Women with previous abnormal cervical cytology or genital warts also can receive the vaccine, but it may be less effective. It can be given to patients with previous CIN, but benefits may be limited.
- The vaccine is not recommended for pregnant or immunosuppressed women.

MÜLLERIAN ANOMALIES

Uterine anomalies (3% of fertile women, with normal reproductive outcomes) are classified into 7 types (per American Fertility Society 1988) based on the developmental problem responsible for the irregular shape.

Uterine anomalies may result from 3 mechanisms:

- **Stage 1:** failure of one or both of the 2 Müllerian ducts to form
- **Stage 2:** failure of the 2 ducts to fuse completely
- **Stage 3:** failure of the 2 fused Müllerian ducts to dissolve the septum that results from fusion

FAILURE TO FORM

Hypoplasia/Agenesis

A woman may lack a vagina, a cervix (the bottom one-third of the uterus that opens into the vagina), the fallopian tubes, or the entire vagina and body of the uterus (except for the fundus). This occurs from a developmental problem with a section of both of the Müllerian ducts.

These anomalies are commonly associated with urinary tract anomalies because the structures that give rise to the urinary tract lie close to the Müllerian ducts and are affected by the same injurious insult.

Unicornuate Uterus

When one of the Müllerian ducts fails to form, a single-horn (banana-shaped) uterus develops from the healthy Müllerian duct. This single-horn uterus may stand alone. However, in 65% of women with a unicornuate uterus, the remaining Müllerian duct may form an incomplete (rudimentary) horn.

There may be no cavity in this rudimentary horn or it may have a small space within it, but there is no opening that communicates with the unicornuate uterus and vagina.

- In the latter case, a girl may have monthly pain during adolescence because there is no outlet for the menses from this rudimentary horn. That pain would lead to identification of this problem.

- In some cases, the rudimentary horn contains a cavity that is continuous with the healthy single-horn uterus but is much smaller than the cavity within the healthy uterus.
- There is a risk that a pregnancy will implant in this rudimentary horn, but because of space limitations 90% of such pregnancies rupture.

FAILURE TO FUSE

Didelphys Uterus

A double uterus results from the complete failure of the 2 Müllerian ducts to fuse together (stage 1 of development). So each duct develops into a separate uterus, each narrower than a normal uterus and with only a single horn.

These 2 uteri may each have a cervix or they may share a cervix. In 67% of cases, a didelphys uterus is associated with 2 vaginas separated by a thin wall. Preterm delivery is common if pregnancy occurs in these patients.

Bicornuate Uterus

Bicornuate uterus (most common congenital uterine anomaly [45%]) results from failure of fusion between the Müllerian ducts at the “top.” This failure may be “complete,” resulting in 2 separate single-horn uterine bodies sharing one cervix.

Alternatively, in a “partial” bicornuate uterus, fusion between the Müllerian ducts occurs at the “bottom” but not the “top.” Thus, there is a single uterine cavity at the bottom with a single cervix, but it branches into 2 distinct horns at the top. Because the ducts never fuse at the top, these 2 horns are separate structures when seen from the outside of the uterus.

Preterm delivery and malpresentation are common with pregnancy.

FAILURE TO DISSOLVE SEPTUM

Septate Uterus

A septate uterus results from a problem in stage 2 or 3 of uterine development. The two Müllerian ducts fuse normally; however, there is a failure in degeneration of the median septum.

- If the failure is “complete,” a median septum persists in the entire uterus, separating the uterine cavity into 2 single-horned uteri that share one cervix.
- If the failure is “partial,” resorption of the lower part of the median septum occurs in stage 2 but the top of the septum fails to dissolve in stage 3. Thus, there is a single cervix and uterine cavity at the bottom, but at the top that cavity divides into 2 distinct horns.

Because this uterine anomaly occurs later in uterine development after complete duct fusion, the external shape of the uterus is a normal-appearing single unit. This is distinct from the bicornuate uterus, which can be seen branching into 2 distinct horns when viewed from the outside.

Preterm delivery and malpresentation are common with pregnancy.

Arcuate Uterus

This type of uterus is essentially normal in shape with a small midline indentation in the uterine fundus, which results from failure to dissolve the median septum completely. It is given a distinct classification because it seems

to have no negative effects on pregnancy with regard to preterm labor or malpresentation.

DES Uterus

The daughters of mothers exposed to diethylstilbestrol (DES) during pregnancy are predisposed to uterine abnormalities and clear cell carcinoma of the vagina.

- >70% have abnormalities, including a small, incompletely formed uterus (“hypoplastic”) and/or a T-shaped cavity.
- 50% have cervical defects (e.g., an incompletely formed cervix that predisposes to cervical insufficiency).

The mechanism by which DES disrupts normal uterine development is not known.

ENLARGED UTERUS

LEIOMYOMA UTERI

Leiomyoma uteri is a benign smooth muscle growth of the myometrium (**most common benign uterine tumor**). It is 5 times more common in black women than white women.

Leiomyoma uteri can develop in a number of anatomic locations.

- **Intramural:** The **most common location** of a leiomyoma is within the wall of the uterus. When small it is usually asymptomatic and cannot be felt on examination, unless it enlarges to where the normal uterine external contour is altered.
- **Submucosal:** These myomas are located beneath the endometrium and can distort the uterine cavity. The distorted overlying endometrium may not respond appropriately to the normal hormonal fluctuations, resulting in unpredictable, often intermenstrual bleeding. Abnormal vaginal bleeding is the **most common symptom** of a submucosal myoma and can result in anemia. Menorrhagia is defined as heavy menses and metrorrhagia is defined as irregular bleeding in between menses. Menometrorrhagia consists of both heavy menses and bleeding in between the menses.
- **Subserosal:** These are located beneath the uterine serosa. As they grow they distort the external contour of the uterus causing the firm, nontender asymmetry. Depending on their location they can put pressure on the bladder, rectum, or ureters. If they are pedunculated, or attached to the uterus by a stalk, they can become parasitic fibroids. They break away from the uterus

and receive their blood supply from another abdominal organ (such as the omentum or the mesentery of the intestine).

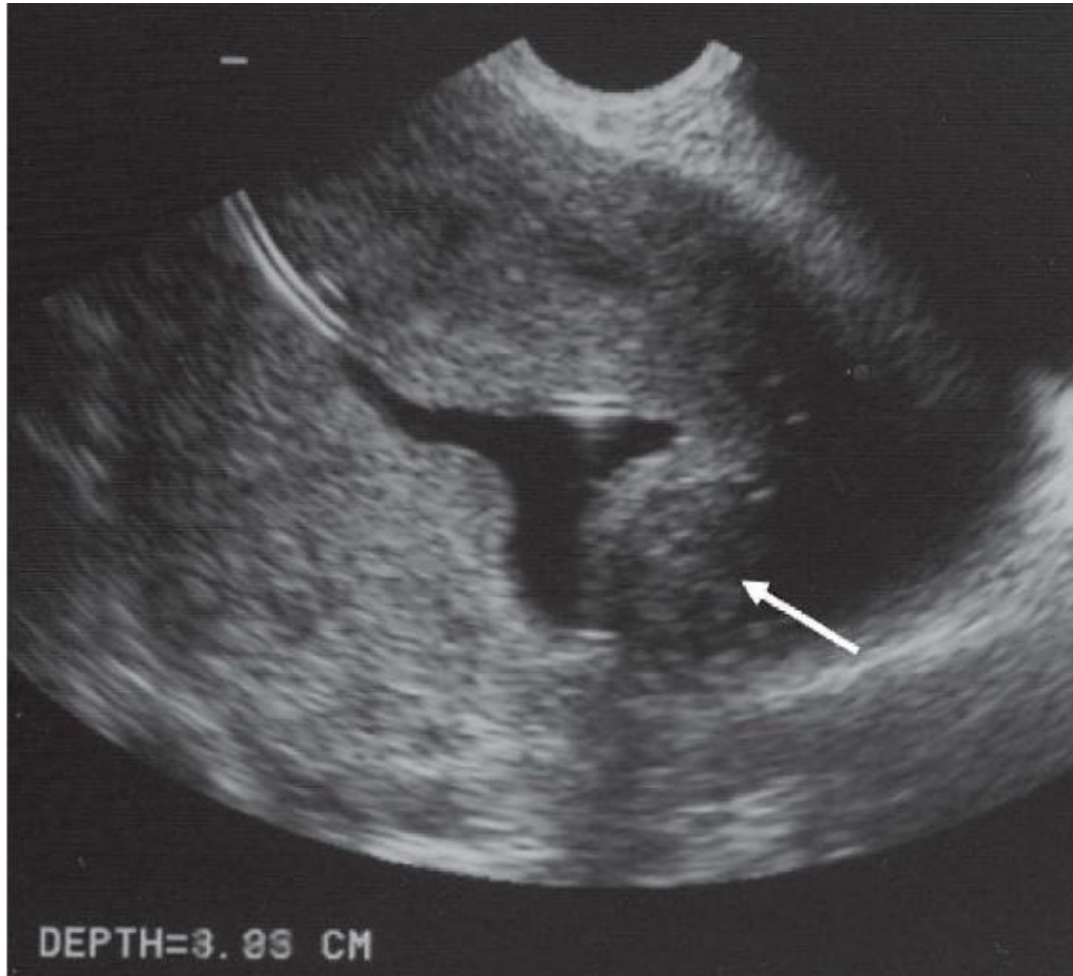

Figure II-4-9. Submucosal Leiomyoma

Changes in size are dependent on the reproductive life stage of the woman.

- **Slow growth:** Most leiomyomas are small, grow slowly, and cause no symptoms. Only when massive in size do they cause pelvic pressure symptoms.
- **Rapid growth:** Estrogen receptors are increased in leiomyomas, causing rapid enlargement during times of high estrogen levels, such as pregnancy.

- **Degeneration:** During times of rapid growth, myomas may outgrow their blood supply, resulting in ischemic degeneration of a fibroid. Common degenerations that are seen include hyaline, calcific, and red degeneration. The latter, also known as carneous degeneration, can cause such extreme, acute pain that the patient requires hospitalization and narcotics. This is **most common** during pregnancy.
- **Shrinkage:** When estrogen levels fall, with estrogen receptors no longer stimulated, leiomyomas will typically decrease in size. This predictably occurs after menopause but can also occur when estrogen levels are medically reduced through gonadotropin releasing hormone (GnRH) agonist suppression of follicle-stimulating hormone (FSH).

Diagnosis.

- **Pelvic examination:** In most cases the diagnosis is made clinically by identifying an enlarged, asymmetric, nontender uterus in the absence of pregnancy. The size of the fibroid is compared with the size of a pregnant uterus. A pregnant uterus that reaches the umbilicus is approximately 20 weeks in gestation; if the pregnant uterus reaches the symphysis pubis, it is approximately 12 weeks in gestation.
- **Sonography:** Traditional abdominal or vaginal ultrasound can image large intramural or subserosal myomas. Saline infusion sonography is helpful for identifying submucosal myomas by instilling 5–10 mL of saline into the uterine cavity before visualizing the uterine cavity with an endovaginal sonogram probe.
- **Hysteroscopy:** Submucosal myomas may be identified by visualizing them directly with hysteroscopy.
- **Histology:** The only definitive diagnosis is by surgical confirmation of excised tissue.



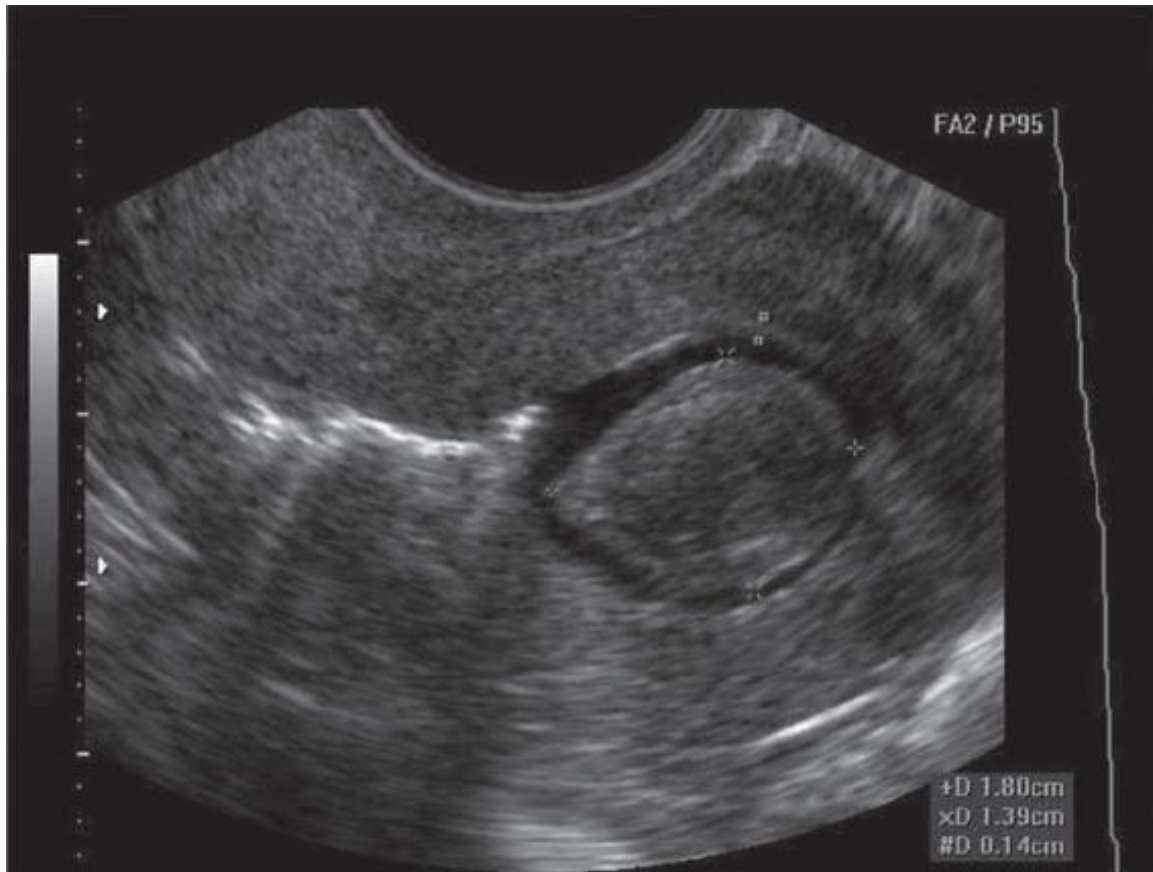

Figure II-4-10. Saline Ultrasonography Demonstrating an Intracavitary Leiomyoma

Management. Most leiomyomas can be **managed conservatively** and followed expectantly with regular pelvic examinations.

- **Presurgical shrinkage:** After 3–6 months of GnRH analog therapy, with resultant hypoestrogenic state, a 60–70% reduction in size of the fibroids can be expected. However, once the leuprolide (Lupron) is terminated, there will be a regrowth of the fibroid within 6 months. Thus, GnRH analogs cannot be used for definitive cure, but they can be used in the adjuvant setting with surgical therapy. If a myomectomy is done, a decrease in size will be associated with a decrease in blood loss, and if a hysterectomy is planned, then perhaps a vaginal instead of an abdominal hysterectomy can be

performed.

- **Myomectomy** if patient wishes to maintain fertility. The uterus is incised and the myoma removed through either a laparoscopic or laparotomy approach. If the myomectomy incision entered the endometrial cavity, delivery of any subsequent pregnancy should be by cesarean section because of increased risk of scar rupture in labor.
- **Embolization:** an invasive radiology procedure in which a catheter is placed into the vessels supplying the myoma. Microspheres are injected, causing ischemia and necrosis of the myoma.
- **Hysterectomy:** If patient has completed her childbearing, definitive therapy is an abdominal or vaginal hysterectomy.

Management	Clinical effect/Method of Treatment
Observation	Most Serial pelvic exams
Presurgical shrinkage	↓ size by 70% GnRH analog 3–6 months; regrowth after stopping
Myomectomy	Preserves fertility Laparotomy, laparoscopy
Embolization	Preserves uterus Invasive radiology
Hysterectomy	Fertility completed Total abdominal hysterectomy; total vaginal hysterectomy

Table II-4-2. Management of Leiomyomas

ADENOMYOSIS

A 42-year-old woman complains of increasing pain with her menstrual periods for the past 8 months. She also states her periods are getting heavier, leaving her tired and weak. She underwent a postpartum tubal ligation after her last child 10 years ago. She has been treated for chronic hypertension for the past 3 years. On pelvic examination her uterus is 12-week size, globular, soft, and tender. Rectovaginal examination is unremarkable.

Adenomyosis is the presence of ectopic endometrial glands and stroma located within the myometrium of the uterine wall. The **most common presentation** is diffuse involvement of the myometrium. The lesion is known as an **adenomyoma** if the involvement is focal, surrounded by a pseudocapsule.

In most cases the diagnosis is made clinically by identifying an enlarged, symmetric, tender uterus in the absence of pregnancy. The only definitive diagnosis is by histologic confirmation of the surgically excised tissue.

Leiomyoma	Adenomyosis
Asymmetric	Symmetric
Firm	Soft
Nontender	Tender

Table II-4-3. Differential Diagnosis for Enlarged Nonpregnant Uterus

The majority of women are asymptomatic. The most common symptoms are secondary dysmenorrhea and menorrhagia.

Examination reveals a uterus that is globular and diffusely up to 2–3 times the normal size. Tenderness is most common immediately before and during menses.

U/S study or MRI imaging shows a diffusely symmetrically enlarged uterus with cystic areas found within the myometrial wall.

Management. Medical treatment includes the levonorgestrel (LNG) intrauterine system (IUS), which may decrease heavy menstrual bleeding. Surgery in the form of hysterectomy is the definitive treatment.

ENDOMETRIAL NEOPLASIA

POSTMENOPAUSAL BLEEDING

A 65-year-old patient complains of vaginal bleeding for three months. Her last menstrual period was at age 52. She has not taken any hormone replacement. She was diagnosed with type 2 diabetes 20 years ago and was treated with oral hypoglycemic agents. She has chronic hypertension, for which she is treated with oral antihypertensives. Her height is 62 inches and weight 200 lb. Physical examination is normal with a normal-sized uterus and no vulvar, vaginal, or cervical lesions.

Postmenopausal bleeding is any bleeding that occurs after menopause. A patient is considered to be in menopause after 3 continuous months of cessation of menses and elevated gonadotropins. Menopause usually occurs at around age 52.

Endometrial carcinoma is the **most common** gynecologic malignancy (1% of women), with age 61 the mean age at diagnosis. **Lynch syndrome**, an autosomally dominant disease, accounts for 2–5% of all endometrial carcinoma (mean age at diagnosis age 50). In women with Lynch, lifetime risk of endometrial cancer is 10–20 times the general population.

There is **no screening test**.

The **differential diagnosis** of postmenopausal bleeding includes endometrial carcinoma, vaginal or endometrial atrophy, and postmenopausal hormonal

replacement therapy. Although the **most common** cause of postmenopausal bleeding is vaginal or endometrial atrophy, the most important diagnosis to rule out is endometrial carcinoma.

The mediating factor for most endometrial carcinomas appears to be unopposed estrogen. This results from excessive hyperstimulation of the endometrium without the stabilizing effect of progesterone.

Risk factors include **obesity**, **hypertension**, and **diabetes mellitus**. Other risk factors include tamoxifen, nulliparity, late menopause, and chronic anovulation conditions, such as PCO disease.

Diagnostic Tests: Endometrial biopsy or transvaginal ultrasound can be used as an initial test for evaluating the endometrium.

- **Endometrial sampling.** This office procedure has historically been the initial diagnostic test for postmenopausal bleeding, due to its high sensitivity, low complication rate, and low cost. It is ideal for global lesions but not very sensitive for diagnosing localized structural lesions such as polyps or submucous leiomyomas.
- **Transvaginal sonogram.** This is an acceptable alternative initial test for non-persistent minimal bleeding in women who are not on hormone replacement. A thin, homogenous endometrial stripe <5 mm can reasonably exclude endometrial carcinoma. A thicker endometrial stripe warrants further assessment with an endometrial sampling.
- **Hysteroscopy.** This procedure allows direct visualization of the endocervical canal and endometrial cavity. Endocervical or endometrial polyps, or submucous leiomyomas, can be removed at the time of the hysteroscopy.



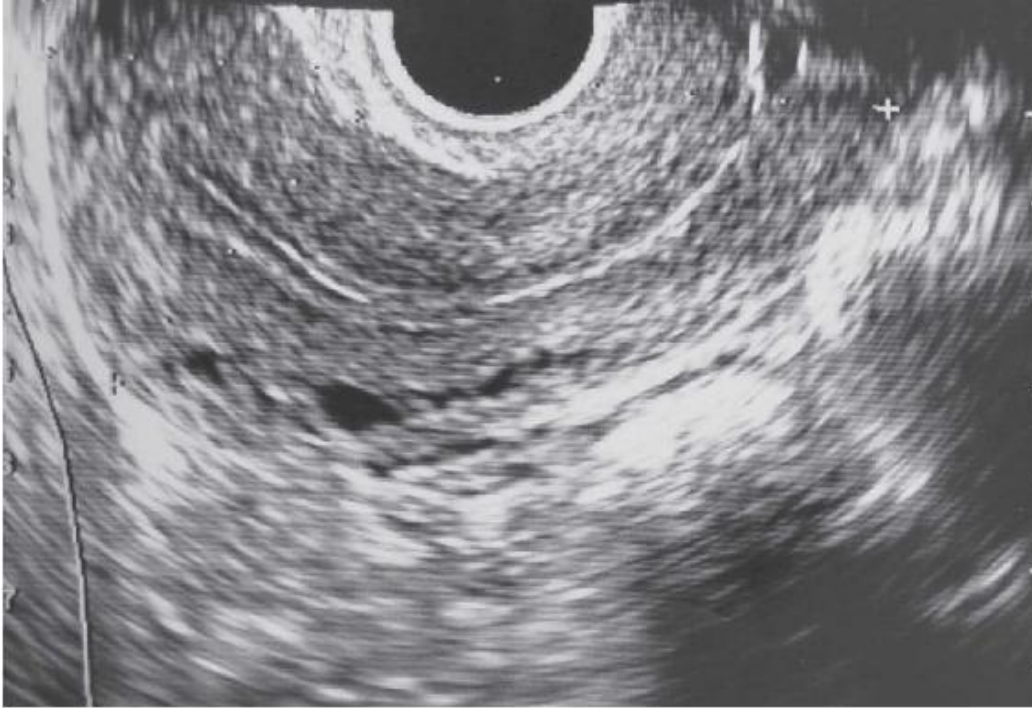

Figure II-4-11. Ultrasonography Demonstrating Normal Endometrial Stripe (<5 mm)

Staging

Staging is **surgical** and utilizes the **TNM** (tumor, nodes, metastasis) classification. **Stage 1 is the most common stage.**

Management. If the endometrial histology sampling reveals atrophy and no evidence of cancer, it can be assumed the patient is bleeding from atrophy and can be treated with hormone replacement therapy. With hormone replacement therapy, estrogen and progesterone should be given to the patient. If estrogen is given alone, the risk of endometrial cancer increases.

If the endometrial sampling reveals adenocarcinoma, the patient should be treated surgically.

- **Surgical therapy.** The mainstay of treatment of endometrial carcinoma is a total abdominal hysterectomy (TAH) and bilateral salpingo-oophorectomy (BSO), pelvic and para-aortic lymphadenectomy, and peritoneal washings.
- **Radiation therapy.** An evaluation of the postoperative pathology report will classify patients into poor or good prognosis. Patients with poor prognosis should be considered for radiation therapy. Poor prognostic factors include metastasis to lymph nodes, >50% myometrial invasion, positive surgical margins, or poorly differentiated histology.
- **Chemotherapy.** Medical treatment is used for metastatic disease and involves **progestins** and cytotoxic agents.

TAH-BSO: Basic Treatment for All Stages		
Stage I	TAH BSO Lymph node dissection	—
Stage II		Radiation
Stage III		Radiation, chemotherapy
Stage IV		

Table II-4-4. Management of Endometrial Carcinoma

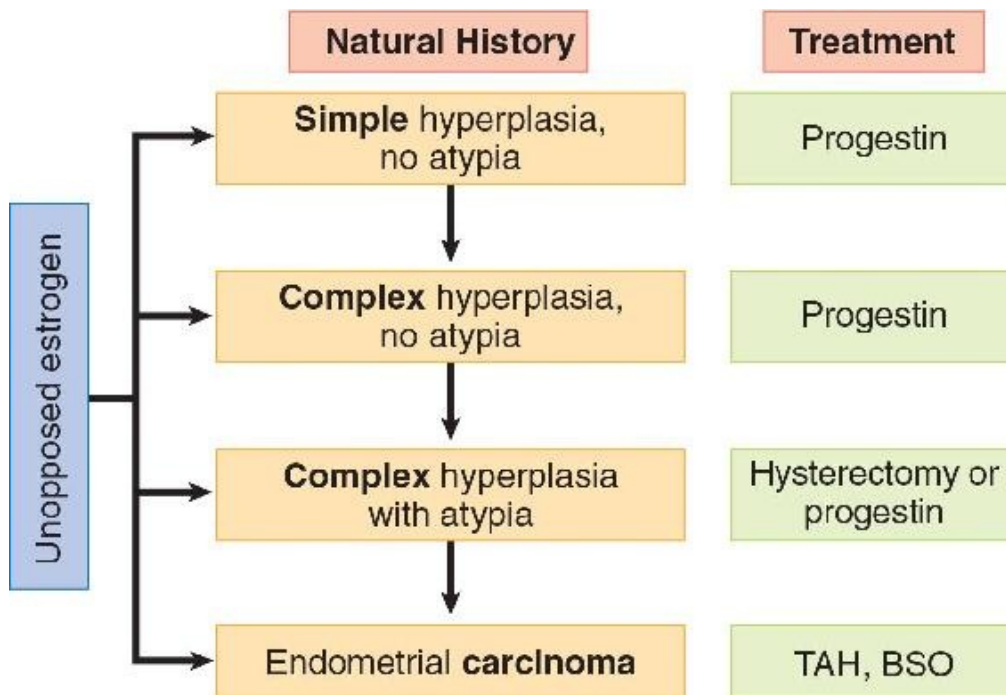

Figure II-4-12. Management of Endometrial Hyperplasia

Postmenopausal women taking estrogen replacement therapy must also be treated with progestins to prevent unopposed estrogen stimulation, which may lead to endometrial cancer. **Reproductive age women** with chronic anovulation (e.g., PCO syndrome) should also be treated with progestins to avoid endometrial hyperplasia from unopposed estrogen.

DISORDERS OF THE OVARIES AND OVIDUCTS

LEARNING OBJECTIVES

- Differentiate between physiologic enlargement of the adnexa and abnormal enlargement or painful adnexal mass
 - List the causes of pelvic mass found prepubertal, premenopausal, and postmenopausal
-

PHYSIOLOGIC ENLARGEMENT

FUNCTIONAL CYSTS

A 22-year-old woman comes for an annual examination and requests oral contraceptive pills. On pelvic examination a 6 cm mobile, smooth, soft, left adnexal mass is palpable. Endovaginal pelvic ultrasound shows a 6 cm, round, fluid-filled, simple ovarian cyst without septations or calcifications. She has no other significant personal or family history.

GYN TRIAD

Functional Ovarian Cyst

- Pelvic mass in reproductive years
- β -hCG (–)
- Sonogram: fluid-filled ovarian simple cyst

In the reproductive age years, the **most common cause** of a simple cystic mass is a physiologic cyst (luteal or follicular cyst). During those years the ovaries are functionally active, producing a dominant follicle (in the first half of the cycle) and a corpus luteum after ovulation (in the second half of the menstrual cycle). Either of these structures can become fluid-filled and enlarged, producing a functional cyst.

Differential Diagnosis.

- **Pregnancy: most common cause** of a pelvic mass in the reproductive years
- **Complex mass:** most common complex adnexal mass in young women is a **dermoid cyst** or **benign cystic teratoma**; other diagnoses include endometrioma, tubo-ovarian abscess, and ovarian cancer

Diagnosis.

- **Qualitative β -human chorionic gonadotropin (β -hCG) test.** If negative, this will rule out pregnancy.
- **Sonogram.** A complex mass on ultrasound appearance is incompatible with a functional cyst.

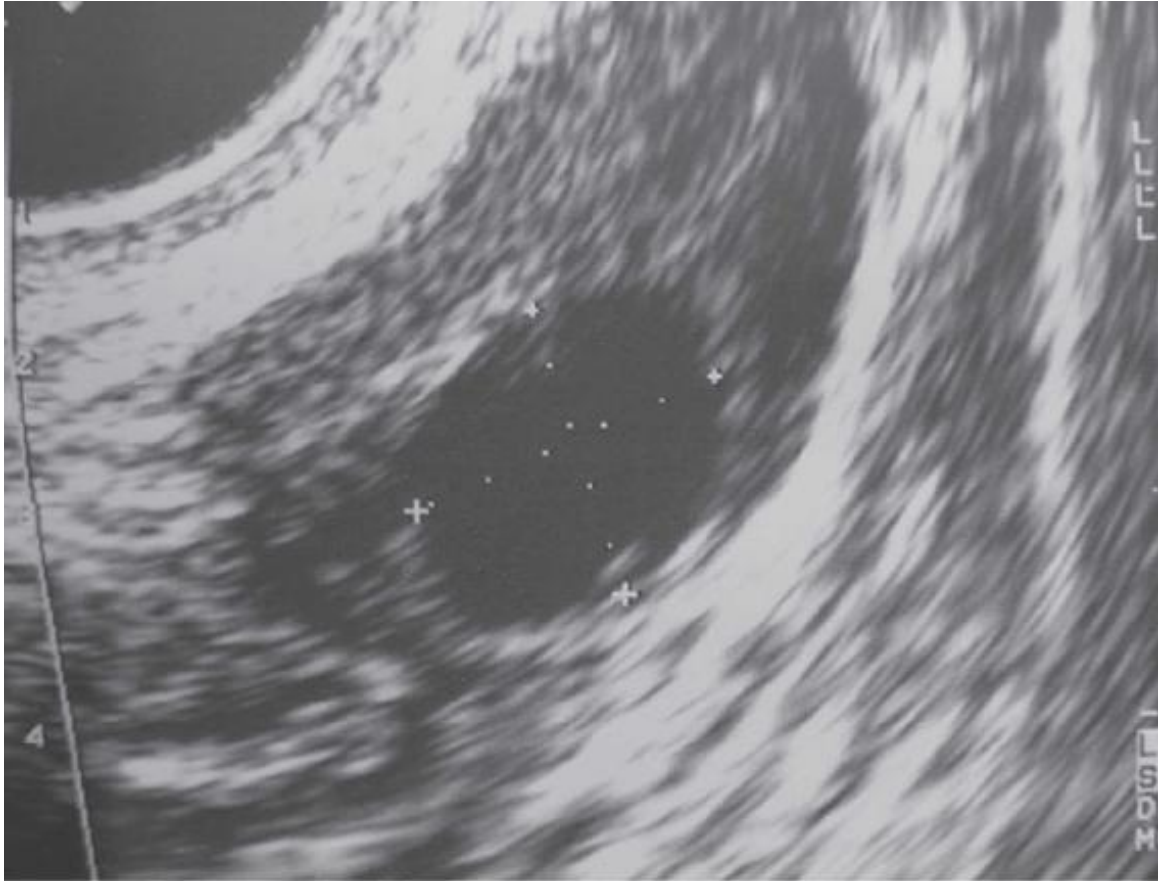

Figure II-5-1. Ultrasonographic Appearance of a Functional Cyst

Management. Most functional cysts can be managed expectantly, but surgery is indicated if certain characteristics are present.

- **Observation.** If the sonogram shows a simple cyst it is probably benign, but careful follow-up is needed. Follow-up exam should be in 6–8 weeks, at which time the functional cyst should have spontaneously resolved. During this period of observation the patient should be alerted to the possibility of acute onset of pain, which may be indicative of torsion of the adnexal cyst. Oral contraceptive medication can be used to help prevent further functional cysts from forming.
- **Laparoscopy.** Even if the cyst is simple in appearance, surgical evaluation should be performed if the cyst >7 cm or if patient had been on prior steroid

contraception. Physiologic cysts do not usually get >7 cm in diameter.

Functional cysts should not form if the patient has been on oral contraception for at least two months because gonadotropins should have been suppressed.

POLYCYSTIC OVARIAN SYNDROME

The ovaries are bilaterally enlarged with multiple peripheral cysts (20–100 in each ovary). This is due to high circulating androgens and high circulating insulin levels causing arrest of follicular development in various stages. This, along with stromal hyperplasia and a thickened ovarian capsule, results in enlarged ovaries bilaterally. PCOS is associated with **valproic acid** use. Management is conservative regarding ovaries.

For further discussion of PCOS pathophysiology and treatment, refer to Chapter 12, Hormonal Disorders.

OVARIAN HYPERTHECOSIS

In ovarian hyperthecosis, nests of luteinized theca cells are scattered in the ovarian stroma, rather than being confined to areas around cystic follicles (as in PCOS). Large amounts of androgens are produced, leading to increased peripheral estrone production and markedly increased risk of endometrial hyperplasia and carcinoma.

The clinical features are similar to those of PCOS; however, hirsutism is more severe and virilization is frequent.

- Patients present with anovulation, amenorrhea, or oligomenorrhea. Most patients will have severe insulin-resistance, with type 2 diabetes mellitus and cardiovascular disease.
- Unlike PCOS, which occurs only during the reproductive years, hyperthecosis of the ovaries can occur in postmenopausal women.

Management. Treatment is similar to that for hirsutism. Use oral contraceptive pills both to suppress androgen production (by reducing LH stimulation of the theca cells) and to decrease free androgens (by stimulating sex hormone-binding globulin).

LUTEOMA OF PREGNANCY

Luteoma of pregnancy is a rare, **non-neoplastic tumor-like mass** of the ovary that emerges during pregnancy and **regresses spontaneously** after delivery. It is usually **asymptomatic** and is found **incidentally** during a cesarean section or postpartum tubal ligation. It can be **hormonally active** and produce **androgens** resulting in maternal and fetal hirsutism and virilization.

THECA LUTEIN CYSTS

These are **benign** neoplasms stimulated by **high levels of FSH and β -hCG**. They are **associated with twins** and **molar** pregnancies but they are only rarely associated with a normal singleton pregnancy. The **natural course** of these tumors is postpartum **spontaneous regression** and require only **conservative management**.

PREPUBERTAL PELVIC MASS

An 8-year-old girl is evaluated in the emergency department for sudden onset of severe lower abdominal pain. A general surgery consult is obtained and appendicitis is ruled out. Pelvic ultrasound reveals a 7 cm solid and irregular right adnexal mass. Pelvic examination is consistent with a 7 cm right adnexal mass, and there is lower abdominal tenderness but no rebound present.

An adnexal mass in the prepubertal age group is abnormal. During the prepubertal and the postmenopausal years, functional ovarian cysts are not possible because ovarian follicles are not functioning. Therefore any ovarian enlargement is suspicious for neoplasm.

Sudden onset of acute abdominal pain is a typical presentation of germ cell tumors of the ovary. These tumors characteristically grow rapidly and give early symptomatology, as opposed to the epithelial cancers of the ovary that are diagnosed in advanced stages. Germ cell tumors of the ovary are **most common in young women** and present in early stage disease.

Differential Diagnosis. If sonography shows a complex adnexal mass in a girl or teenager, the possibility of **germ cell** tumors of the ovary has to be considered. The following serum **tumor markers** should be obtained: lactate dehydrogenase (LDH) for dysgerminoma, β -hCG for choriocarcinoma, and α -fetoprotein for endodermal sinus tumor.

Diagnosis. In a prepubertal patient who is symptomatic and has U/S evidence of an adnexal mass, a **surgical evaluation** is recommended.

- **Simple mass:** If the U/S shows the consistency of the mass to be simple (no septations or solid components), this mass can be evaluated through a laparoscopic approach.
- **Complex mass:** If the mass has septations or solid components, a laparoscopy or laparotomy should be performed, depending on the experience of the surgeon.

Surgical diagnosis	Simple cyst	Laparoscopy
	Complex mass	Laparotomy
Management	Benign	Cystectomy Annual follow-up
	Malignant	Unilateral S&O Staging, chemotherapy
Prognosis	95% survival with chemotherapy	
Definition of abbreviations: S&O, Salpingo-oophorectomy.		

Table II-5-1. Prepubertal Pelvic Mass

Management.

- **Benign histology.** A cystectomy should be performed instead of a salpingo-oophorectomy. Because of the patient's age the surgical goal should be toward conservation of both ovaries. If the frozen section pathology analysis is benign, no further surgery is needed. Follow-up is on an annual basis.
- **Germ cell tumor.** A unilateral salpingo-oophorectomy and surgical staging (peritoneal and diaphragmatic biopsies, peritoneal cytology, pelvic and para-aortic lymphadenectomy, and omentectomy) should be done. All patients with

germ cell tumors require postoperative chemotherapy. The most active regimens used are vinblastine, bleomycin, and cisplatin. Follow-up after conservative surgery is every three months with pelvic examination and tumor marker measurements.

The current survival rate is >95% in patients with germ cell tumors managed with conservative management and chemotherapy. Before the chemotherapy era, most patients succumbed to their disease.

PREMENOPAUSAL PELVIC MASS

COMPLEX MASS

A 28-year-old woman is in the emergency department complaining of lower abdominal discomfort the last five days. She has no history of steroid contraceptive use. A year ago, her pelvic exam and Pap smear were negative. Pelvic exam today shows a 7 cm, mobile, painless right adnexal mass. An endovaginal sonogram in the emergency department confirms a 7 cm, mobile, irregular complex mass with prominent calcifications.

GYN TRIAD

Dysgerminoma

- **Solid** pelvic mass in reproductive years
- β -hCG (–)
- \uparrow LDH level

In young women, the **most common complex adnexal mass** is a dermoid cyst or benign cystic teratoma (discussed below). Other diagnoses include endometrioma, tubo-ovarian abscess, and ovarian cancer.

Differential diagnosis includes pregnancy and functional cysts.

Diagnosis. Qualitative β -human chorionic gonadotropin (β -hCG) test to rule out pregnancy; the appearance of a complex mass on U/S will rule out a functional cyst.

Management. Patients of reproductive age with a complex adnexal mass should be treated surgically (laparoscopy or laparotomy, depending on experience of the surgeon).

- **Cystectomy.** At the time of surgery an ovarian cystectomy should be attempted to preserve ovarian function in the reproductive age. Careful evaluation of the opposite adnexa should be performed, as dermoid cysts can occur bilaterally in 10–15% of cases.
- **Oophorectomy.** If an ovarian cystectomy cannot be done because of the size of the dermoid cyst, then an oophorectomy is performed, but conservative management should always be attempted before an oophorectomy is done.

Benign cystic teratoma

Dermoid cysts are benign tumors. They can contain cellular tissue from all 3 germ layers. The most common histology seen is ectodermal skin appendages (hair, sebaceous glands), thus the name “dermoid.” Gastrointestinal histology can be identified, and carcinoid syndrome has been described originating from a dermoid cyst. Thyroid tissue can also be identified, and if it comprises >50% of the dermoid, then the condition of struma ovarii is identified.

GYN TRIAD

Benign Cystic Teratoma

- Pelvic mass: reproductive years
- β -hCG (-)
- Sonogram: complex mass, calcifications

Rarely, a malignancy can originate from a dermoid cyst, in which case the most common histology would be squamous cell carcinoma, which can metastasize.



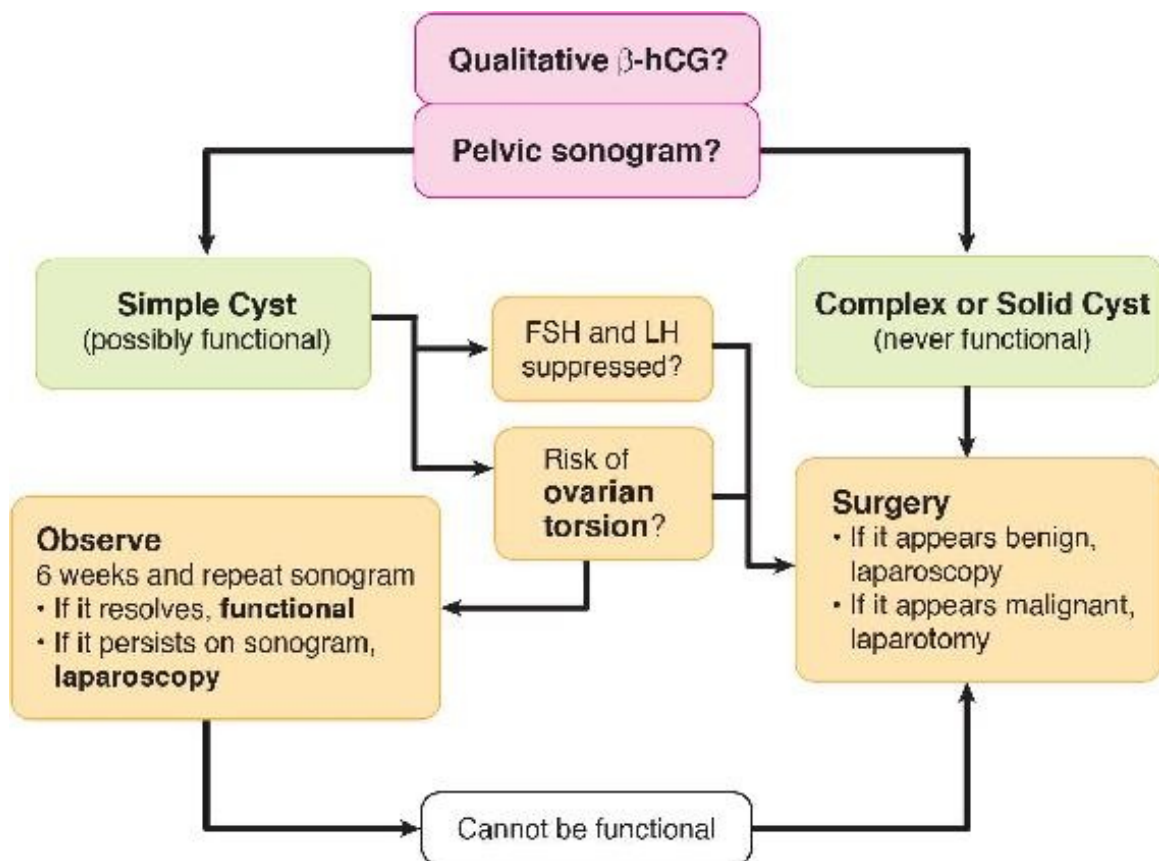

Used with permission: Elmar Sakala, MD

Figure II-1-2. Premenopausal Pelvic Mass

PAINFUL ADNEXAL MASS

A 31-year-old woman is taken to the emergency department complaining of severe sudden lower abdominal pain for approximately three hours. She was at work when she suddenly developed lower abdominal discomfort and pain, which got progressively worse. On examination the abdomen is tender, although no rebound tenderness is present, and there is a suggestion of an adnexal mass in the cul-de-sac area. Ultrasound shows an 8 cm left adnexal mass with a suggestion of torsion of the ovary.

Sudden onset of severe lower abdominal pain in the presence of an adnexal mass is presumptive evidence of ovarian torsion.

GYN TRIAD

Ovarian Torsion

- Abrupt **unilateral** pelvic pain
- β -hCG (–)
- Sonogram: >7 cm adnexal mass

Management. Untwist the ovary (with laparoscopy or laparotomy) and observe the ovary for a few minutes in the operating room to ensure revitalization. If revitalization occurs, an ovarian **cystectomy** can be performed with preservation of the ovary. If the ovary is necrotic, a unilateral **salpingo-oophorectomy** is performed.

Patients should have routine examination 4 weeks post-operation and then yearly. The pathology report should be checked carefully to confirm it is benign; if that is the case, go to routine follow-up.

POSTMENOPAUSAL PELVIC MASS

A 70-year-old woman comes for annual examination. She complains of lower abdominal discomfort; however, there is no weight loss or abdominal distention. On pelvic examination a nontender, 6 cm, solid, irregular, fixed, left adnexal mass is found. Her last examination one year ago was normal.

Postmenopausal pelvic mass is a pelvic mass identified after menopause.

Ovaries in the postmenopausal age group should be atrophic; anytime they are enlarged the suspicion of **ovarian cancer** arises.

Ovarian carcinoma is the **second most common gynecologic malignancy**, with age 69 the mean age at diagnosis. It is the **most common gynecologic cancer** leading to death (1% of women die of ovarian cancer).

Diagnostic Tests.

- **GI tract lesions.** Abdominal pelvic CT scan or a pelvic U/S and GI studies (barium enema) to rule out any intestinal pathology such as diverticular disease
- **Urinary tract lesions.** IVP to identify any impingement of the urinary tract

There is currently **no screening test** for ovarian cancer. Pelvic U/S is excellent for finding pelvic masses, but is not specific for identifying which of these are benign. Only 3% of patients undergoing laparotomy for sonographically detected pelvic masses actually have ovarian cancer.

The most compelling theory of epithelial ovarian carcinogenesis suggests that serous, endometrioid, and clear cell carcinomas are derived from the fallopian tube and endometrium—not directly from the ovary.

Risk factors include **BRCA1 gene**, positive family history, high number of lifetime ovulations, infertility, and use of perineal talc powder. **Protective factors** include conditions that decrease the total number of lifetime ovulations.

- Removal or occlusion of the fallopian tubes: bilateral salpingectomy or tubal ligation
- Decreased lifetime ovulations: combination steroid contraception, chronic anovulation, breastfeeding, and short reproductive life

GYN TRIAD

Serous Carcinoma

- Postmenopausal woman
- Pelvic mass
- ↑ CEA or CA-125 level

GYN TRIAD

Choriocarcinoma

- Postmenopausal woman
- Pelvic mass
- ↑ hCG level

GYN TRIAD

Sertoli-Leydig Tumor

- Postmenopausal pelvic mass
- Masculinization
- ↑ testosterone level

Classification of Ovarian Cancer

- **Epithelial tumors** (80%) (**most common type** of histologic ovarian carcinoma) occur predominantly in postmenopausal women. These include serous, mucinous, Brenner, endometrioid, and clear cell tumors. The **most common** malignant epithelial cell type is **serous**.
- **Germ cell tumors** (15%) occur predominantly in teenagers. These include dysgerminoma, endodermal sinus tumors, teratomas, and choriocarcinoma. The **most common** malignant germ cell type is **dysgerminoma**. It is uniquely x-ray sensitive.
- **Stromal tumors** (5%) are functionally active. These include granulosa-theca cell tumors (which secrete estrogen and can cause bleeding from endometrial hyperplasia) and Sertoli-Leydig cell tumors (which secrete testosterone and can produce masculinization syndromes). Patients usually present with early stage disease and are treated either with removal of the involved adnexa (for those who desire further fertility) or a TAH and BSO (for those whose families have been completed). They metastasize infrequently and then require chemotherapy (vincristine, actinomycin, and Cytosan).

Type	Percentage	Age Group
Epithelial	80%	Older

Germ cell	15%	Young
Stromal	5%	All

Table II-5-2. Classic Histology Types of Ovarian Cancer

Metastatic tumors are cancers from a primary site other than the ovary. The **most common sources** are the endometrium, GI tract, and breast. **Krukenberg tumors** are mucin-producing tumors from the stomach or breast metastatic to the ovary.

GYN TRIAD

Endometrial Carcinoma Metastatic to Ovaries

- Postmenopausal woman with **bilateral** pelvic masses
- Postmenopausal bleeding
- Enlarged uterus

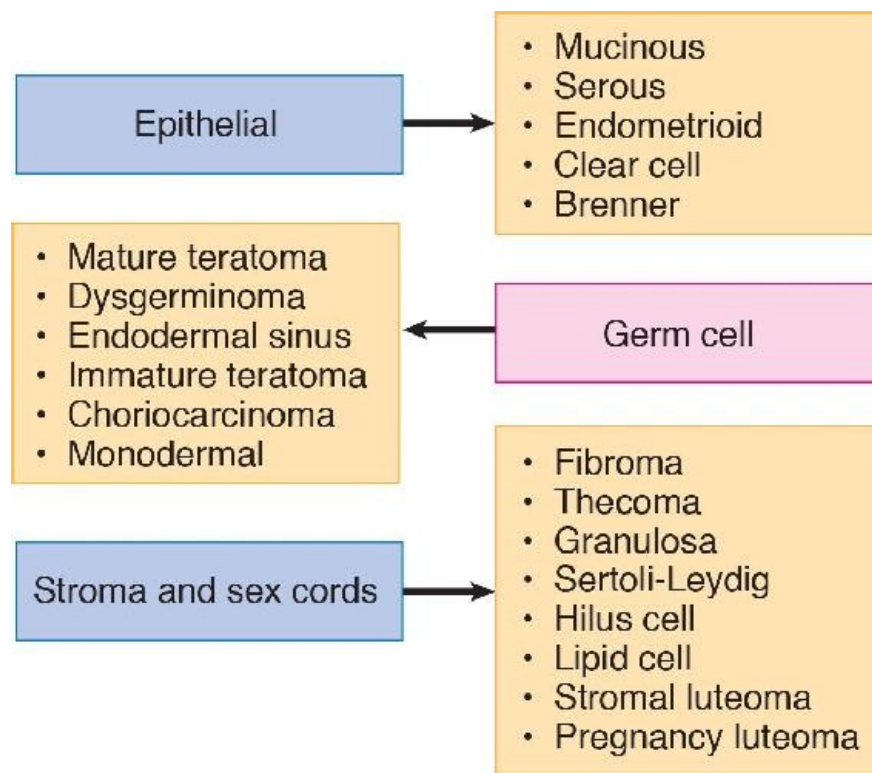

Figure II-5-3. Ovarian Oncology

Tumor Markers.

- **CA-125** (cancer antigen 125) and **CEA** (carcinoembryonic antigen) should be drawn for the possibility of ovarian epithelial cancer.
- **LDH**, **hCG**, and **α-fetoprotein** should be drawn for the possibility of germ cell tumors.

- **Estrogen** and **testosterone** should be drawn for the possibility of stromal tumors.

Staging. Staging is surgical.

Stage I: Spread limited to the **ovaries**

- IA. Limited to one ovary, capsule intact, negative cytology
- IB. Limited to both ovaries, capsules intact, negative cytology
- IC. One or both ovaries but ruptured capsule, positive cytology

Stage II: Extension to the **pelvis**

- IIA. Extension to uterus or tubes
- IIB. Extension to other pelvic structures
- IIC. Extension to pelvis with positive cytology

Stage III: **Peritoneal** metastases or positive nodes. This is the **most common** stage at diagnosis.

- IIIA. Microscopic peritoneal metastases
- IIIB. Macroscopic peritoneal metastases ≤ 2 cm
- IIIC. Macroscopic peritoneal metastases > 2 cm

Stage IV: **Distant** metastases

- IVA. Involves bladder or rectum
- IVB. Distant metastasis

Management. Surgical exploration should follow preoperative studies and medical evaluation. If abdominal or pelvic CT scan shows no evidence of ascites or spread to the abdominal cavity and if the surgeon is an experienced laparoscopist, then the evaluation could be performed laparoscopically. At the

time of surgery, a unilateral salpingo-oophorectomy (USO) is done and sent for frozen section.

- **Benign histology:** If the patient is not a good surgical candidate or the patient desires to maintain her uterus and contralateral ovary, a USO is sufficient treatment. If the USO by frozen section is benign and the patient is a good surgical candidate, then a TAH and BSO may be performed even though it is benign disease because the uterus and ovaries are not unusual sites of pathology in a woman.
- **Malignant histology:** In this case, a debulking procedure (cytoreduction) should be performed. This procedure consists of a TAH and BSO, omentectomy, and bowel resection, if necessary. Postoperative chemotherapy (carboplatin and Taxol) should be administered.

If the final pathology report of the enlarged adnexa was benign, the patient can be followed up in the office on a yearly basis for regular examination. If the pathology report was carcinoma, the patient can be followed up every three months for the first two years and then every six months for the next two years with follow-up of the CA-125 tumor marker.

Borderline Cancers. Another entity of ovarian cancer is the borderline tumors also known as tumors of low malignant potential. These are characterized by no invasion of the basement membrane and can also be treated conservatively.

- **Conservative surgery.** A patient who desires further fertility with a unilateral borderline cancer of the ovary can be treated with a USO with preservation of the uterus and the opposite adnexa.
- **Aggressive surgery.** If the patient has completed her family then the most acceptable treatment would be a TAH and BSO.
- **Chemotherapy.** Patients with borderline cancer of the ovary do not require

chemotherapy unless they have metastasis; this is a rare occurrence.

ADNEXAL MASS WITH ASCITES

A 65-year-old woman is referred for evaluation of abdominal distention and ascites and an adnexal mass. The patient has noted abdominal distention for the past six months, and on pelvic examination there is a 7 cm irregular and solid mass in the cul-de-sac, which is palpable by rectovaginal examination.

GYN TRIAD

Ovarian Carcinoma with Peritoneal Metastasis

- Postmenopausal bilateral pelvic masses
- Weight gain, anorexia
- Abdominal “shifting dullness”

Ascites is an abdominal accumulation of fluid in the peritoneal cavity, which usually causes abdominal distention. The etiology of ascites can be multifactorial and includes heart/kidney/liver disease and ovarian cancer.

In a female patient with ascites, ovarian carcinoma must always be considered. Although the etiology of ovarian carcinoma is not known, ovulation inhibition, as occurs with OCPs or pregnancy, does decrease the risk of epithelial ovarian cancer. **Meigs syndrome** is the triad of ascites, pleural effusion, and benign ovarian fibroma.

Lab abnormalities/diagnostic criteria. In a patient with an adnexal mass and ascites, an abdominal pelvic CT scan should be ordered for evaluation of the upper abdomen. The **most common method of ovarian carcinoma spread** is by peritoneal dissemination (exfoliation) and is commonly seen metastatic to the omentum and to the GI tract. The cause of death of patients with advanced ovarian carcinoma is bowel obstruction.

Management.

- **Surgical staging.** After an abdominal pelvic CT scan confirms the presence of ascites and the adnexal mass, an exploratory laparotomy and surgical

staging should be performed. A salpingo-oophorectomy of the enlarged ovary should be done and sent for frozen section evaluation.

- **Debulking surgery.** If ovarian carcinoma is confirmed, then a debulking (cytoreductive) surgical procedure should be performed. This procedure usually includes a TAH, BSO, omentectomy, and, frequently, bowel resection.
- **Chemotherapy.** Postoperatively patients should be treated with six courses of a standard chemotherapy regimen, which includes Taxol and carboplatin. Patients are followed with the tumor marker CA-125.

GESTATIONAL TROPHOBLASTIC NEOPLASIA

LEARNING OBJECTIVES

- Explain origin of gestational trophoblastic neoplasia
-

GESTATIONAL TROPHOBLASTIC NEOPLASIA

A 24-year-old Filipino nurse is 14 weeks pregnant by dates. She complains of vaginal bleeding as well as severe nausea and vomiting. Her uterus extends to her umbilicus but no fetal heart tones can be heard. Her blood pressure is 150/95 mm Hg. A dipstick urine shows 2+ proteinuria.

GYN TRIAD

Molar Pregnancy

- Pregnancy <20 weeks
- HTN and proteinuria
- No fetal heart tones (FHT)

GYN TRIAD

Molar Pregnancy

- Pregnancy <20 weeks
- HTN and proteinuria
- Vaginal passage of vesicles

Gestational trophoblastic neoplasia (GTN), or **molar pregnancy**, is an abnormal proliferation of placental tissue involving both the cytotrophoblast and/or syncytiotrophoblast. **Classification** of GTN is done as follows:

- **Benign GTN** is the classic hydatidiform mole (H-mole). Incidence is 1:1200 in the U.S., but 1:120 in the Far East.

Complete mole (most common benign GTN) results from fertilization of an empty egg with a single X sperm resulting in paternally derived (androgenetic) **normal 46,XX** karyotype. No fetus, umbilical cord, or amniotic fluid is seen. The uterus is filled with grape-like vesicles composed of edematous avascular villi. Progression to malignancy is 20%.

Incomplete mole (less common) results from fertilization of a normal egg with 2 sperm resulting in **triploid 69,XXY** karyotype. A fetus, umbilical cord, and amniotic fluid is seen, which results ultimately in fetal demise. Progression to malignancy is 10%.

- **Malignant GTN** is the gestational trophoblastic tumor (**GTT**) which can develop in 3 categories.

Non-metastatic disease is localized only to the uterus.

Good prognosis metastatic disease has distant metastasis; the most common location is the pelvis or lung. Cure rate is >95%.

Poor prognosis metastatic disease has distant metastasis (most

commonly brain or liver). Other poor prognosis factors are serum β -hCG levels >40,000, >4 months from the antecedent pregnancy, and following a term pregnancy. Cure rate is 65%.

NOTE

Malignant GTN is characterized as localized or metastatic, and is classified as **good prognosis** or **poor prognosis**.

Complete	Incomplete
Empty egg	Normal egg
Paternal X's only	Maternal and paternal X's
46,XX (diploidy)	69,XXY (triploidy)
Fetus absent	Fetus nonviable
20% → malignancy	10% → malignancy
No chemotherapy; serial β -hCG titers until (–); follow-up 1 year on oral contraceptive pill	

Table II-6-1. Benign Gestational Trophoblastic Neoplasia—H Mole

Nonmetastatic	Good Prognosis	Poor Prognosis
Uterus only	Pelvis or lung	Brain or liver
100% cure	>95% cure	65% cure
Single-agent chemotherapy	Multiple agent chemotherapy	
1 year follow-up on oral contraceptive pill after β -hCG (–)	5 year follow-up on oral contraceptive pill	

Table II-6-2. Malignant Gestational Trophoblastic Neoplasia

Risk factors. Increased prevalence **geographically** is most common in **Taiwan** and the **Philippines**. Other risk factors are maternal age extremes (age <20, age >35) and folate deficiency.

Clinical Findings.

- The **most common symptom** is bleeding prior to 16 weeks' gestation and passage of vesicles from the vagina. Other symptoms of a molar pregnancy include hypertension, hyperthyroidism, hyperemesis gravidarum, and no fetal heart tones appreciated.
- The **most common signs** are fundus larger than dates, absence of fetal heart tones, and bilateral cystic enlargements of the ovary known as **theca-lutein cysts**.
- The **most common site of distant metastasis** is the **lungs**.

Diagnosis. “Snowstorm” ultrasound. The diagnosis is confirmed with sonogram showing homogenous intrauterine echoes without a gestational sac or fetal parts.

Management. Baseline quantitative β -hCG titer; chest x-ray to rule out lung metastasis; and suction D&C to evacuate the uterine contents.

Place the patient on effective contraception (oral contraceptive pills) for the duration of the follow-up period to ensure no confusion between rising β -hCG titers from recurrent disease and normal pregnancy.

β -hCG titer	Baseline for future comparison
Chest x-ray	Lung metastasis is ruled out
Suction D&C	Empty uterus contents
Oral contraceptive pills for 1 year	Prevent confusion: recurrent disease and normal pregnancy

Table II-6-3. Gestational Trophoblastic Neoplasia—Basic Approach

Treatment is then based on histology and location of metastasis.

- **Benign GTN:** Weekly serial β -hCG titers until negative for 3 weeks, then monthly titers until negative for 12 months. **Follow-up is for 1 year.** If serial β -hCG titers plateau or rise and normal intrauterine pregnancy is ruled out by vaginal sonogram, patient is diagnosed with persistent gestational trophoblastic disease. Proceed with a metastatic workup (CT scan of the brain, thorax, abdomen, and pelvis) and manage as indicated below.
- **Non-metastatic or good prognosis metastatic disease: single agent** (**methotrexate** or actinomycin D) until weekly β -hCG titers become negative for 3 weeks, then monthly titers until negative for 12 months. **Follow-up is for 1 year.**
- **Poor prognosis metastatic disease: multiple agent** chemotherapy (which includes methotrexate, actinomycin-D, and cyclophosphamide until weekly β -hCG titers become negative for 3 weeks, then monthly titers for 2 years, then every 3 months for another 3 years. **Follow-up is for 5 years.**

Clinical staging	Cervical cancer
Surgical staging	Endometrial, ovarian, vulvar, and trophoblastic cancer

Table II-6-4. Gynecologic Malignancy

SEXUALLY TRANSMITTED DISEASES

LEARNING OBJECTIVES

- Give an overview of the organisms involved in STDs
 - Differentiate between STDs with and without ulcers
 - Describe what is known about the sexual transmission of hepatitis B and HIV
-

SPECTRUM OF ORGANISMS

Bacterial organisms include chancroid, lymphogranuloma venereum, granuloma inguinale, chlamydia, gonorrhea, and syphilis.

Viral organisms include condyloma acuminatum, herpes simplex, hepatitis B virus, and human immunodeficiency virus.

Protozoan organisms include trichomoniasis.

STDs WITH ULCERS

HERPES SIMPLEX VIRUS (HSV)

Refer to Obstetrics, Chapter 7, Perinatal Infections.

SYPHILIS

Refer to Obstetrics, Chapter 7, Perinatal Infections.

CHANCROID

Chancroid is caused by *Haemophilus ducreyi*, a gram-negative bacterium. It is uncommon in the United States. It is a cofactor for HIV transmission.

Chancroid is one of two STDs which present with a **painful ulcer**. A pustule, usually on the vulva, becomes a painful ulcer within 72 hours, with a typically “ragged edge.”

Diagnosis. A positive culture confirms the diagnosis, although a diagnosis is often made clinically after excluding syphilis and genital herpes.

Management. Single oral dose of azithromycin, single IM dose of ceftriaxone, or oral erythromycin base for seven days (CDC-recommended treatment).

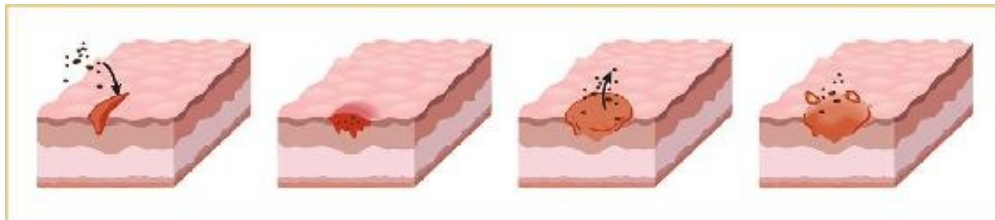

Figure II-7-1. Pathophysiology of Chancroids

LYMPHOGRANULOMA VENEREUM

Lymphogranuloma venereum (LGV) is caused by the L serotype of *Chlamydia trachomatis*. It is uncommon in the United States. The initial lesion is a **painless** ulcer.

A painless vesiculopustular eruption, usually on the vulva, spontaneously heals. This is replaced within a few weeks by perirectal adenopathy that can lead to abscesses and fistula formation.

The classic clinical lesion is a double genitocrural fold, the “groove sign.”

Diagnosis. A positive culture of pus aspirated from a lymph node confirms the diagnosis.

Management. Oral doxycycline or erythromycin for three weeks (CDC-recommended treatment).

GRANULOMA INGUINALE (DONOVANOSIS)

This disease is caused by *Calymmatobacterium granulomatis*, a gram-negative intracellular bacterium. It is uncommon in the United States. The initial lesion is a **painless** ulcer.

A vulvar nodule breaks down, forming a painless, beefy red, highly vascular ulcer with fresh granulation tissue without regional lymphadenopathy. Lymphatic obstruction can result in marked vulvar enlargement. Chronic scarring can lead to lymphatic obstruction.

Diagnosis. Culture of the organism is difficult, but microscopic examination of an ulcer smear will reveal Donovan bodies.

Management. Oral doxycycline or azithromycin for three weeks (CDC-recommended treatment)

With Ulcers	No Ulcers	Painful Ulcers
Chancroid	Chlamydia	Chancroid
Granuloma inguinale	HPV	Genital herpes
Genital herpes	Gonorrhea	
LGV	Hepatitis B	
Syphilis	HIV	

Table II-7-1. Comparison of STDs

Chancroid (painful)	Ragged, soft edge inflamed
---------------------	----------------------------

LGV	Groove sign
Granuloma inguinale	Beefy red; Donovan bodies
Syphilis	Rolled, hard edge
Herpes (painful)	Smooth edge inflamed

Table II-7-2. Comparison of STDs with Ulcers

STDs WITHOUT ULCERS

CONDYLOMA ACUMINATUM

Condyloma acuminatum is caused by the **human papilloma virus (HPV)**. It is the **most common overall STD in women**, as well as the most common viral STD. Transmission can occur with subclinical lesions. HPV subtypes 16 and 18 are associated with cervical and vulvar carcinoma, whereas condyloma is associated with HPV types 6 and 11. Predisposing factors include immunosuppression, diabetes, and pregnancy.

HPV is subclinical in most infected women. Symptoms of pain, odor, or bleeding occur only when lesions become large or infected. Clinical lesions are found in only 30% of infected women.

The characteristic appearance of a condyloma is a **pedunculated, soft papule that progresses into a cauliflower-like mass**. The most common site of lesions is the cervix.

Diagnosis. The lesions have an appearance so characteristic that biopsy is seldom necessary.

Management. Topical or local. Systemic therapy is not available.

- **Patient-applied topical treatment:** podofilox [Condylox] solution or gel (antimitotic drug), imiquimod [Aldara] cream (topically active immune-enhancer), or sinecatechins ointment (green-tea extract)

- **Provider-administered local treatment:** cryotherapy (liquid nitrogen or CryoProbe), podophyllin resin (not used in pregnancy), trichloroacetic acid [TCA] or bichloroacetic acid [BCA] (caustic agents), or surgical removal

TRICHOMONAS VAGINITIS

Refer to Gynecology, Chapter 3, Disorders of the Vagina and Vulva.

CHLAMYDIA

Chlamydia is caused by *Chlamydia trachomatis*, an obligatory intracellular bacterium. It is the **most common bacterial STD** in women, occurring up to five times more frequently than gonorrhea. The long-term sequelae arise from pelvic adhesions, causing chronic pain and infertility. When the active infection ascends to the upper genital tract and becomes symptomatic, it is known as acute pelvic inflammatory disease (**acute PID**). Transmission from an infected gravida to her newborn may take place at delivery, causing conjunctivitis and otitis media.

Most chlamydial cervical infections, and even salpingo-oophoritis, are asymptomatic.

The classic cervical finding is mucopurulent cervical discharge. Urethral and cervical motion tenderness may or may not be noted.

Diagnosis. Nucleic acid amplification test (NAAT) of either cervical discharge or urine is used.

Management. Single oral dose of azithromycin or oral doxycycline for seven days (CDC-recommended treatment). Patients should avoid coitus for seven days after therapy. A test-of-cure (repeat testing 3–4 weeks after completing therapy) is recommended for pregnant women.

GONORRHEA

Gonorrhea is caused by *Neisseria gonorrhoeae*, a gram-negative diplococcus. The long-term sequelae arise from pelvic adhesions, causing chronic pain and infertility. When the active infection becomes symptomatic, it is known as acute pelvic inflammatory disease (**acute PID**). Systemic infection can occur.

Lower genital tract infection may lead to vulvovaginal discharge, itching, and burning with dysuria or rectal discomfort. **Upper genital tract infection** leads to bilateral abdominal-pelvic pain. Disseminated gonorrhea is characterized by dermatitis, polyarthralgia, and tenosynovitis.

Vulvovaginitis is seen on inspection. Mucopurulent cervical discharge is seen on speculum exam. Cervical motion tenderness is common with bimanual pelvic exam. Petechial skin lesions, septic arthritis, and, rarely, endocarditis or meningitis, may demonstrate with disseminated gonorrhea.

Diagnosis. Nucleic acid amplification test (NAAT) of either cervical discharge or urine is used.

Management. Single dose of IM ceftriaxone plus a single oral dose of azithromycin (CDC recommends dual therapy for gonococcus and chlamydia because of the frequency of coinfection). A Bartholin abscess needs to undergo incision and drainage with a Word catheter.

HEPATITIS B VIRUS (HBV)

Refer to Obstetrics, Chapter 7, Perinatal Infections.

HUMAN IMMUNODEFICIENCY VIRUS (HIV)

Refer to Obstetrics, Chapter 7, Perinatal Infections.

REVISION

LEARNING OBJECTIVES

- Differentiate primary and secondary dysmenorrhea
 - Provide an overview of the diagnosis and treatment of pelvic inflammatory disease
-

PELVIC INFLAMMATORY DISEASE

A 19-year-old nulligravida presents to the emergency department with bilateral lower abdominal pelvic pain. The onset was 24 hours ago after she had just finished her menstrual period. She is sexually active but using no contraception. Speculum examination reveals mucopurulent cervical discharge. Bimanual pelvic examination shows bilateral adnexal tenderness and cervical motion tenderness. She is afebrile. Qualitative urinary β -hCG test is negative. Complete blood cell count shows WBC 14,000. ESR is elevated.

Pelvic inflammatory disease (PID) is a nonspecific term for a **spectrum of upper genital tract conditions** ranging from acute bacterial infection to massive adhesions from old inflammatory scarring.

The **most common** initial organisms are **chlamydia** and **gonorrhea**. With persistent infection, secondary bacterial invaders include anaerobes and gram-negative organisms.

PID is an ascending infection that starts within the cervix and moves up to involve the oviducts and ovaries.

- **Cervicitis:** The initial infection starts with invasion of endocervical glands with chlamydia and gonorrhea. A mucopurulent cervical discharge or friable cervix may be noted. Cervical cultures will be positive, but symptoms are usually absent.
- **Acute salpingo-oophoritis:** Usually after a menstrual period with breakdown

of the cervical mucus barrier, the pathogenic organisms ascend through the uterus causing an endometritis; then the bacteria enter the oviduct where acute salpingo-oophoritis develops.

- **Chronic PID:** If the salpingo-oophoritis is not appropriately treated, the body's immune defenses will often overcome the infection but at the expense of persistent adhesions and scarring.
- **Tubo-ovarian abscess (TOA):** If the body's immune defenses cannot overcome the infection, the process worsens, producing an inflammatory mass involving the oviducts, ovaries, uterus, bowel, and omentum.

Risk Factors. The **most common** risk factor is female sexual activity in adolescence, with multiple partners. PID is increased in the month after insertion of an IUD, but this is probably exacerbation of preexisting subclinical infection.

CERVICITIS

Often there are no symptoms except vaginal discharge. The **most common finding** is mucopurulent cervical discharge or a friable cervix. No pelvic tenderness is noted. The patient is afebrile.

Investigative findings can be a lab diagnosis or a clinical diagnosis. See Diagnosis section for chlamydia. WBC and ESR are normal.

Management. Single dose orally of cefixime and azithromycin.

ACUTE SALPINGO-OOPHORITIS

Bilateral lower abdominal-pelvic pain may be variable, ranging from minimal to severe. Onset may be gradual to sudden, often after menses. Nausea and vomiting may be found if abdominal involvement is present.

GYN TRIAD

Acute Salpingo-Oophoritis

- **Bilateral** abdominal/pelvic pain
- Mucopurulent cervical discharge
- Cervical motion tenderness

On examination, mucopurulent cervical discharge, cervical-motion tenderness, and bilateral adnexal tenderness are present. Fever, tachycardia, abdominal tenderness, peritoneal signs, and guarding may be found depending on the extent of infection progression.

Investigative findings include elevated WBC and ESR. Pelvic sonography is usually unremarkable. Laparoscopy will show erythematous, edematous, purulent oviducts. Cervical cultures will come back positive for chlamydia or gonorrhea.

Differential diagnosis includes adnexal torsion, ectopic pregnancy, endometriosis, appendicitis, diverticulitis, Crohn disease, and ulcerative colitis.

Diagnosis. This is made on **clinical grounds** using the following:

- **Minimal criteria:**

- Sexually active young woman

- Pelvic or lower abdominal pain

- Tenderness: cervical motion or uterine or adnexal

- **Supportive criteria (but not necessary for diagnosis):**

- Oral temperature $>38.3\text{ C}$ ($>101\text{ F}$)

Abnormal cervical or vaginal mucopurulent discharge
Presence of abundant WBC on vaginal fluid saline microscopy
Elevated erythrocyte sedimentation rate
Positive lab findings of cervical *N. gonorrhoeae* or *C. trachomatis*

- **Most specific criteria for diagnosis:**

Endometrial biopsy showing endometritis
Vaginal sono or MRI imaging showing abnormal adnexa
Laparoscopic abnormalities consistent with PID

Management is often based on a presumptive diagnosis. Empiric broad spectrum coverage need to include *N. gonorrhoeae* or *C. trachomatis* as well as anaerobes (e.g., *B. fragilis*).

- **Outpatient treatment** is equivalent to inpatient in mild to moderate cases.

Criteria: absence of inpatient criteria

Antibiotics: ceftriaxone IM x 1 plus doxycycline po bid for 14 days
with/without metronidazole po bid for 14 days

- **Inpatient treatment** is essential with severe cases.

Criteria: cannot rule out; failed outpatient therapy; unable to tolerate oral medications; severe illness, high fever, nausea/vomiting; tubo-ovarian abscess or pregnancy

Antibiotics: (1) cefotetan IV 12 h plus doxycycline po or IV q 12 h or
(2) clindamycin plus gentamicin IV q 8 h

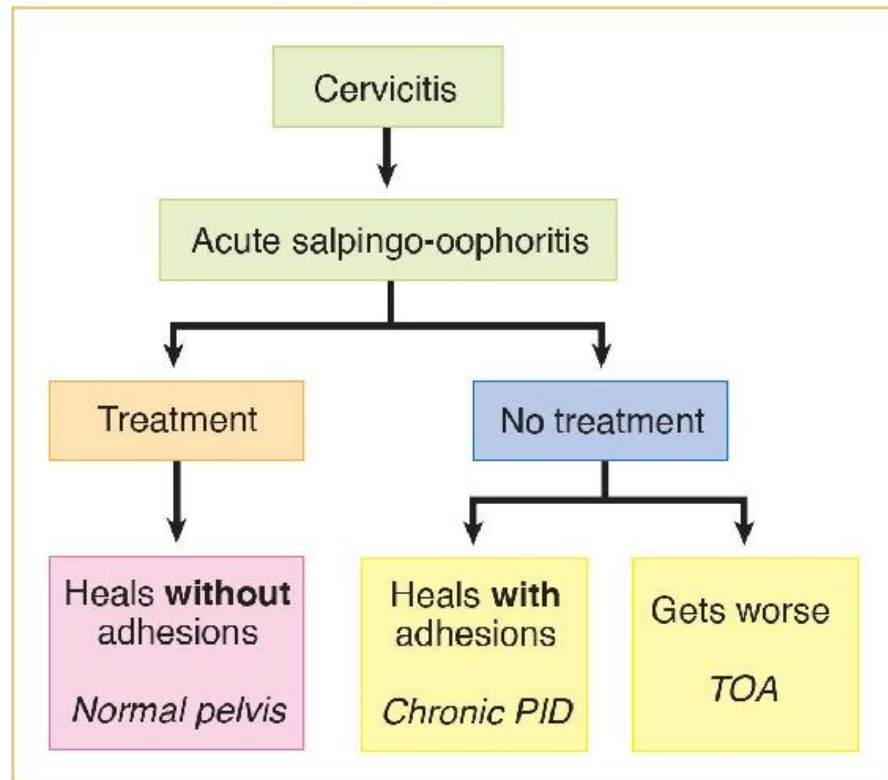

Figure II-8-1. Pelvic Inflammatory Disease

TUBO-OVARIAN ABSCESS

Tubo-ovarian abscess (TOA) is the accumulation of pus in the adnexa forming an inflammatory mass involving the oviducts, ovaries, uterus, or omentum. The typical clinical presentation is similar to severe acute PID with acute pain, fever, chills, and vaginal discharge; some patients present with chronic pain and are afebrile.

The patient will look septic. Lower abdominal-pelvic pain is severe. Often there is severe back pain, rectal pain, and pain with bowel movements. Nausea and vomiting are present.

On examination the patient appears gravely sick. She has high fever with tachycardia. She may be in septic shock with hypotension. Abdominal examination shows peritoneal signs, guarding, and rigidity. Pelvic examination may show such severe pain that a rectal examination must be performed. Bilateral adnexal masses may be palpated.

Investigative findings include positive cervical cultures for chlamydia or gonorrhea. Blood cultures may be positive for gram-negative bacteria and anaerobic organisms such as *Bacteroides fragilis*. Culdocentesis may yield pus. WBC and ESR are markedly elevated. Sonography or CT scan will show bilateral complex pelvic masses.

Differential diagnosis includes septic abortion, diverticular or appendiceal abscess, and adnexal torsion.

Management. Inpatient IV clindamycin and gentamicin should result in fever defervescence within 72 hours. If there is no response or there is rupture of the abscess exposing free pus into the peritoneal cavity, significant mortality can occur. Exploratory laparotomy with possible TAH and BSO or percutaneous drainage through a colpotomy incision may be required.

GYN TRIAD

Chronic Salpingo-Oophoritis

- **Bilateral** abdominal/pelvic pain
- No cervical discharge
- Cervical motion tenderness

CHRONIC PID

Chronic bilateral lower abdominal-pelvic pain is present, varying from minimal to severe. Other symptoms may include history of infertility, dyspareunia, ectopic pregnancy, and abnormal vaginal bleeding. Nausea and vomiting are absent.

On examination, bilateral adnexal tenderness and cervical-motion tenderness is present, but mucopurulent cervical discharge is absent. Fever and tachycardia are absent.

Investigative findings include negative cervical cultures with normal WBC and ESR. Sonography may show bilateral cystic pelvic masses consistent with hydrosalpinges.

Diagnosis. Diagnosis is based on laparoscopic visualization of pelvic adhesions.

Management. Outpatient mild analgesics for pain. Lysis of tubal adhesions may be helpful for infertility. Severe unremitting pelvic pain may require a pelvic clean-out (TAH, BSO). If the ovaries are removed, estrogen replacement therapy is indicated.

PRIMARY DYSMENORRHEA

A 15-year-old girl comes to the outpatient office complaining of severe menstrual-period pain that started six months ago. Onset of menarche was age 13. The pain can be so severe that she is unable to attend school or carry on normal activities. She describes it as cramping in nature, and it is associated with nausea, vomiting, and diarrhea. When her menses are completed, the pain is gone. She is not sexually active. General exam is normal for age. Pelvic exam is unremarkable.

NOTE

Secondary dysmenorrhea refers to painful menstruation in the presence of pelvic pathology. It is more common among women in decades 4 and 5.

Primary dysmenorrhea refers to recurrent, crampy lower abdominal pain, along with nausea, vomiting, and diarrhea that occurs during menstruation in the absence of pelvic pathology. It is the **most common gynecologic complaint** among adolescent girls.

- Onset of pain generally does not occur until ovulatory menstrual cycles are established. Maturation of the hypothalamic-pituitary-gonadal axis leading to ovulation occurs in half of teenagers within 2 years postmenarche, and the majority of the remainder by 5 years postmenarche.
- Symptoms typically begin several hours prior to the onset of menstruation and continue for 1–3 days.
- Severity can be categorized by a grading system based on the degree of menstrual pain, presence of systemic symptoms, and impact on daily activities.

Pathogenesis.

- Symptoms appear to be caused by excess production of endometrial **prostaglandin** $F_{2\alpha}$ resulting from the spiral arteriolar constriction and necrosis that follow progesterone withdrawal as the corpus luteum involutes. The prostaglandins cause dysrhythmic uterine contractions, hypercontractility, and increased uterine muscle tone, leading to **uterine ischemia** that causes severe crampy lower abdominal pain.

- The effect of the prostaglandins on the gastrointestinal smooth muscle also can account for nausea, vomiting, and diarrhea via stimulation of the gastrointestinal tract.

GYN TRIAD

Endometriosis

- Chronic pelvic pain
- Painful intercourse
- Painful bowel movements

Management. Suppression of prostaglandins is the objective of treatment, with NSAIDs (e.g., prostaglandin synthetase inhibitors) the first choice and continuous combination estrogen-progesterone steroid agents (e.g., oral contraceptives) the second choice.

SECONDARY DYSMENORRHEA

ENDOMETRIOSIS

A 34-year-old woman complains of painful periods, painful sex, painful bowel movements, and infertility for 2 years. She had used combination oral contraceptive pills from age 25–30. Pelvic examination reveals a tender, 5 cm cul-de-sac mass, along with tenderness and nodularity of the uterosacral ligaments.

Endometriosis is a benign condition in which endometrial glands and stroma are seen outside the endometrial cavity. While it is associated with increased risks of epithelial ovarian carcinoma, it is not a premalignant condition. Although the etiology is not known, the most accepted theory of explanation is that of Sampson, which is **retrograde menstruation**.

- The **most common site** of endometriosis is the ovary; because this is functioning endometrium, it bleeds on a monthly basis and can create adnexal enlargements known as endometriomas, also known as a **chocolate cyst**.
- The **second most common site** of endometriosis is the **cul-de-sac**, and in this area the endometriotic nodules grow on the uterosacral ligaments, giving the characteristic **uterosacral ligament nodularity** and tenderness appreciated by rectovaginal examination. Menstruation into the cul-de-sac creates fibrosis and adhesions of bowel to the pelvic organs and a rigid cul-de-sac, which accounts for **dyspareunia**.

Pelvic-abdominal pain is not necessarily related to the extent of disease. Painful intercourse (**dyspareunia**) is often experienced along with painful bowel movements (dyschezia). Infertility of endometriosis is not necessarily related to the extent of disease.

On examination, pelvic tenderness is common. A fixed, retroverted uterus is often caused by cul-de-sac adhesions. Uterosacral ligament nodularity is characteristic. Enlarged adnexa may be found if an endometrioma is present.

WBC and erythrocyte sedimentation rate (ESR) are normal. CA-125 may be elevated. Sonogram will show an endometrioma if present.

Diagnosis. Diagnosis of endometriosis is made by laparoscopy. There is a suspicion of the disease based on history and physical exam; however, laparoscopic identification of endometriotic nodules or endometriomas is definitive.

Management seeks to prevent shedding of the ectopic endometrial tissue, thus decreasing adhesion formation and pain.

- **Pregnancy** can be helpful to endometriosis because during this time there is no menstruation; also, the dominant hormone throughout pregnancy is progesterone, which causes atrophic changes in the endometrium. However, infertility may make this impossible.
- **Pseudopregnancy** achieves this goal through preventing progesterone withdrawal bleeding. Continuous oral medroxyprogesterone acetate (MPA [Provera]), subcutaneous medroxyprogesterone acetate (SQ-DMPA [Depo-Provera]), or combination oral contraceptive pills (OCPs) can mimic the atrophic changes of pregnancy.
- **Pseudomenopause** achieves this goal by making the ectopic endometrium

atrophic. The treatment is based on inhibition of the hypothalamic–pituitary–ovarian axis to decrease the estrogen stimulation of the ectopic endometrium. Testosterone derivative (danazol) and gonadotropin-releasing hormone (GnRH) analog (leuprolide) can be used to achieve inhibition of the axis.

The best inhibition of the hypothalamic–pituitary–ovarian axis is achieved by GnRH analogs. GnRH stimulates the pituitary in a pulsatile fashion, and GnRH analogs stimulate by continuous stimulation, which produces a condition known as down-regulation of the pituitary.

Although regression of the endometriotic nodules can be achieved, the patient can become symptomatic with menopausal complaints. Patients on leuprolide therapy for >3–6 months can complain of menopausal symptoms such as hot flashes, sweats, vaginal dryness, and personality changes. Leuprolide is continued for 3–6 months and then a more acceptable medication for the inhibition of the axis can be used, e.g., birth control pill medication. An alternative to leuprolide is depot medroxyprogesterone acetate (DMPA), which also suppresses FSH and LH but does not result in vasomotor symptoms.

Surgical management can be conservative or aggressive.

- **Conservative.** If preservation of fertility is desired, the procedures can be performed in many cases through laparoscopic approach. Lysis of paratubal adhesions may allow adherent fimbria to function and achieve pregnancy. Ovarian cystectomies as well as oophorectomies can be treatment for endometriomas. Laser vaporization of visible lesions is also performed laparoscopically.
- **Aggressive.** If fertility is not desired, particularly if severe pain is present because of diffuse adhesions, definitive surgical therapy may be carried out through a total abdominal hysterectomy (TAH) and bilateral salpingo-

oophorectomy (BSO). Estrogen replacement therapy is then necessary.

Endometriosis is not a malignant condition, but is associated with higher risk of ovarian carcinoma; mechanism unclear.

ADENOMYOSIS

Refer to Chapter 4, Disorders of the Cervix and Uterus.

ECTOPIC PREGNANCY

Refer to Obstetrics, Chapter 2, Failed Pregnancy.

PERMIT CONTROL

LEARNING OBJECTIVES

- List the advantages and disadvantages of different forms of contraception including barrier-spermicidal methods, steroid contraception, intrauterine contraception, coitus interruptus, natural family planning, lactation, vaginal douche, and sterilization
-

FERTILITY CONTROL

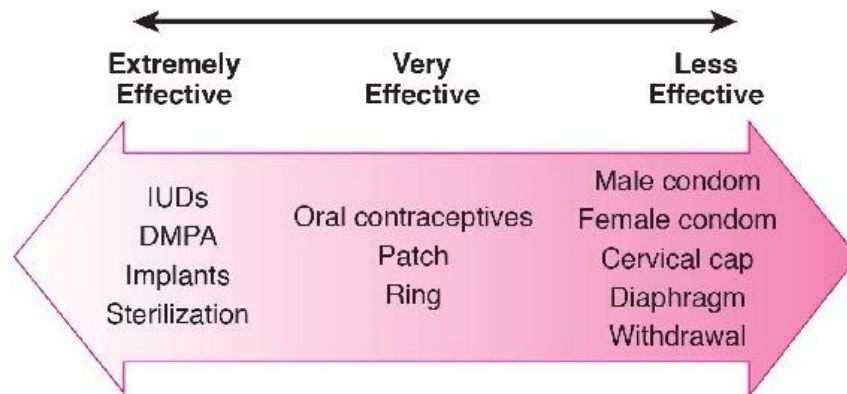

Figure II-9-1 Contraception

BARRIER-SPERMICIDAL METHODS

A 16-year-old adolescent comes to the family planning clinic requesting contraception. She has heard about the diaphragm and wonders if it would be appropriate for her.

Barrier-spermicidal methods of fertility control are locally active devices preventing entry of sperm in through the cervix, thus preventing pregnancy.

- **Advantages:** become increasingly effective with advancing age and the associated natural decline in fertility; protect against some STDs; have no systemic side effects
- **Disadvantages:** failure rate near 20%; are coitally dependent, requiring a decision for each use and thus decreasing spontaneity; have no impact on excessive menstrual flow or excessively painful menses

There are several types of barrier-spermicidal methods.

- **Condoms (most common):** penile sheaths that must be placed on the erect penis; no individual fitting is required
- **Vaginal diaphragm:** dome-shaped device placed in the anterior and posterior vaginal fornices holding spermicidal jelly against the cervix; can be placed an hour before intercourse; individual fitting is required (if too large a size is used, can result in urinary retention)
- **Spermicides:** active ingredient is nonoxynol-9, a surface-active agent that

disrupts cell membranes (and thus may cause side effect of genital membrane irritation); can take the form of jellies or foams placed into the vagina

STEROID CONTRACEPTION

A 44-year-old woman, gravida 4 para 4, presents with questions about oral steroid contraception. She uses a diaphragm but is worried about contraceptive failure. She also expresses concern that her menses have become slightly heavier and more painful. She does not smoke and has no other medical problems.

Steroid contraception inhibits the midcycle luteinizing hormone (LH) surge, thus preventing ovulation; alters cervical mucus making it thick and viscid, thus retarding sperm penetration; and alters endometrium, thus inhibiting blastocyst implantation.

Pituitary	Decreased LH surge
Ovary	Decreased ovulation
Endometrium	Atrophy
Cervix	Hostile mucus

Table II-9-1. Mechanism of Action of Steroid Contraception

Estrogen-mediated metabolic effects include fluid retention from decreased sodium excretion, accelerated development of cholelithiasis, increase in hepatic protein production (e.g., coagulation factors, carrier proteins, angiotensinogen), healthy lipid profile changes (increased HDL, decreased LDL), and increased venous and arterial thrombosis.

Progestin-mediated metabolic effects include mood changes and depression from decreased serotonin levels, androgenic effects (e.g., weight gain, acne), and unhealthy lipid profile changes (decreased HDL, increased LDL).

Absolute contraindications include pregnancy, acute liver disease, history of vascular disease (e.g., thromboembolism, deep venous thrombosis [DVT], cerebrovascular accident [CVA], systemic lupus erythematosus [SLE]), hormonally dependent cancer (e.g., breast), smoker age ≥35, uncontrolled hypertension, migraines with aura, diabetes mellitus with vascular disease, and known thrombophilia.

Relative contraindications include migraine headaches, depression, diabetes mellitus, chronic hypertension, and hyperlipidemia.

Noncontraceptive benefits include decreased ovarian and endometrial cancer, decreased dysmenorrhea and dysfunctional uterine bleeding, and decreased PID and ectopic pregnancy.

Mostly Progestin Component
Decreased dysmenorrhea
Decreased dysfunctional uterine bleeding
Decreased pelvic inflammatory disease
Decreased ectopic pregnancy

Table II-9-2. Noncontraceptive Benefits of Steroid Contraception

COMBINATION MODALITIES

Combination OCPs contain both an estrogen and a progestin. They are administered most commonly in one of two ways:

NOTE

Of all the steroid contraceptives, combination OCPs are the only one to have regular, predictable menses.

- Daily with 21 days on and 7 days off
- Daily 24 days on and 4 days off

When one is “off” the hormones, withdrawal bleeding will occur. Failure rate is 2% with ideal use.

A newer combination is with daily hormones for 12 weeks followed by 1 week of placebo, which results in 4 periods a year rather than 13 with the traditional schedule.

Oral contraceptives: A unique combination of OCP (YAZ) reduces severe PMDD symptoms by 50%. It contains **ethinyl estradiol** and a new progestin, **drospirenone**. The dosing is 24 days of active pills then 4 days of placebo, rather than the traditional 21 days, followed by 7 days of placebo.

Combination vaginal ring, marketed under the trade name of NuvaRing, contains both an estrogen and a progestin. It is inserted into the vagina and then removed after 3 weeks for 1 week to allow for a withdrawal bleed. A major advantage is relatively stable and constant blood levels of hormones. Failure rate is similar to combination OCPs.

Transdermal skin patch, marketed under the trade name of Ortho Evra, contains both an estrogen and a progestin. A patch is replaced every week for 3

weeks then removed for 1 week to allow for a withdrawal bleed. Levels of steroids are 60% higher than combination OCPs.

PROGESTIN-ONLY MODALITIES

Progestin-only OCPs contain only progestins and are sometimes called the “minipill.” They need to be taken daily and continuously. A frequent side effect is breakthrough bleeding. Failure rate is 3% with ideal use.

Progestin-only injectable is an IM injection of **depo-medroxyprogesterone acetate** (DMPA) marketed under the trade name of Depo-Provera. The slow release allows administration only every 3 months. A frequent side effect is breakthrough bleeding. Other side effects are prolonged time for fertility return and decreased bone mineral density. Failure rate is <1%.

Progestin-only subcutaneous implant uses **etonogestrel** as the active ingredient and is marketed under the trade name of Nexplanon. The core contains a small amount of barium, making it visible on x-ray. The continuous release continues for 3 years. A frequent side effect is breakthrough bleeding. Failure rate is <1%.

“Morning-after” pill uses **levonorgestrel** tablets and is marketed under the trade name of “Plan B.” This postcoital contraception is administered as one tablet, immediately followed by one additional tablet in 12 h. Failure rate is 1%.

General. A recent evaluation of women’s views regarding contraceptive health benefits demonstrated that most women are unaware of the protective effects of OCPs against endometrial and ovarian cancer, PID, ectopic pregnancy, benign breast disease, anemia, and dysmenorrhea.

Risks and Benefits. In nonsmoking women age >40, currently available OCPs are extremely safe. Low-dose contraceptive pills do not significantly increase the risk of cancer, heart disease, or thromboembolic events in women with no associated risk factors (hypertension, diabetes, or smoking). The combination estrogen/progestin pill tends to reduce menstrual flow and dysmenorrhea and regulates the menses, all excellent benefits for the patient.

INTRAUTERINE CONTRACEPTION

A 30-year-old woman with Crohn's disease who periodically requires steroid therapy seeks advice regarding long-term contraception. She has had 3 pregnancies. A subserosal, fundal fibroid was noted at the time of her previous cesarean section delivery. She states that she is in a mutually monogamous relationship. She was treated for a chlamydia infection 2 months ago but does not like the idea of hormonal contraception and is asking about the risks associated with an IUS.

Intrauterine system (IUS) contraception is a long-acting reversible contraceptive method that involves placement of a small T-shaped object inside the uterus. Failure rate is <1%. Continuation rates at 1 year are almost 80%.

Mechanisms of action include the following:

- Decreased sperm transport
- Increased tubal motility (causing failure of implantation of immature zygote)
- Decreased implantation secondary to endometrial inflammation
- Phagocytic destruction of sperm and blastocyst
- Alteration of cervical mucus (only progesterone IUSs)

Absolute contraindications include a confirmed or suspected pregnancy, known or suspected pelvic malignancy, undiagnosed vaginal bleeding, and known or suspected salpingitis. **Relative contraindications** include abnormal uterine size or shape, medical condition (e.g., corticosteroid therapy, valvular heart disease,

or any instance of immune suppression increasing the risk of infection), nulligravidity, abnormal Pap smears, and history of ectopic pregnancy.

Side effects of IUS include increased menstrual bleeding and menstrual pain (with copper IUS but not progesterone IUS).

Potential complications include:

NOTE

The popularity of the IUS has varied greatly during the past 2 decades. Despite its excellence as a method of contraception, it has yet to recover from the negative publicity generated by the Dalkon Shield in the late 1970s. The LNG-containing IUS is effective for 5 years and the copper T-380A is effective for 10 years, making it potentially the **least expensive** contraceptive available.

- **Expulsion** is higher in young, low parity women.
- **Ectopic pregnancy.** The IUS does not increase ectopic pregnancies. However, with pregnancy from failed IUS, the likelihood of it being ectopic is higher because primarily, intrauterine pregnancies are prevented.
- **Septic abortion** occurs in 50% of patients with concurrent pregnancy.
- **Uterine perforation**, although rare, occurs more likely at time of insertion.
- **PID** may occur within the first 2 months after placement if pathogenic organisms are present in the reproductive tract.

Four types of IUD are available in the United States. Failure rate for all is <1%.

- Copper IUD: “**Paragard**” contains 380 mm² copper, approved for 10 years (abbrev TCu380A)
- Levonorgestrel (LNg) IUD: “**Mirena**” contains 52 mg LNg, approved for 5 years (abbrev LNg52/5)
- Levonorgestrel (LNg) IUD: “**Liletta**” contains 52 mg LNg, approved for 3 years (abbrev LNg52/3)
- Levonorgestrel (LNg) IUD: “**Skyla**” contains 13.5 mg LNg, approved for 3 years

LONG-ACTING REVERSIBLE CONTRACEPTION

Long-acting reversible contraceptives (LARCs) provide effective contraception for an extended period without requiring user action. Methods used include intramuscular injection (e.g. DMPA), IUD (Mirena, Paragard), and subdermal contraceptive implant (Nexplanon).

- **Advantages:** considered the most effective reversible method of contraception because patient compliance is not required; "typical use" failure rates (<1% per year) are about the same as "perfect use" failure rates (similar to sterilization procedures); long-lasting, convenient, well-liked by users, and very cost-effective
- **Disadvantages:** higher up-front cost (\$800–900 in United States) as compared with other methods such as oral contraceptive pills, the patch, and vaginal ring

NATURAL FAMILY PLANNING— PERIODIC ABSTINENCE

This method is based on avoiding sexual intercourse around the time of predicted ovulation. It assumes the egg is fertilizable for 12–24 hours and sperm is capable of fertilizing the egg for 24–48 hours. It requires a high degree of discipline from both sexual partners. Methods include prediction or identification of ovulation inferred from menstrual records, basal body temperature charting (temperature rise from thermogenic effect of progesterone), and change in cervical mucus from thin and watery to thick and sticky (reflects the change from estrogen dominance preovulation to progesterone dominance postovulation).

- **Advantages:** inexpensive, readily available, no steroid hormonal side-effects, may be preferred for religious reasons
- **Disadvantages:** inaccurate prediction of ovulation, high failure rate because of human frailties and the passions of the moment

COITUS INTERRUPTUS

In this practice, also known as **withdrawal** or pull-out method, the man withdraws his penis from the woman's vagina prior to orgasm and ejaculation. It is one of the oldest contraceptive methods described.

- **Advantages:** readily available, inexpensive, free of systemic side effects
- **Disadvantages:** high failure rate, no protection against STDs, high degree of discipline required, semen can enter vagina and cervical mucus prior to ejaculation

VAGINAL DOUCHE

With vaginal douche, plain water, vinegar, and other products are used immediately after orgasm to theoretically flush semen out of the vagina. It has a long history of use in the United States.

- **Advantages:** none
- **Disadvantages:** high failure rate, no protection against STDs; sperm can enter the cervical mucus within 90 seconds of ejaculation

LACTATION

With lactation, elevated prolactin levels with exclusive breastfeeding inhibit pulsatile secretion of GnRH from the hypothalamus. Effectiveness is dependent on the frequency (at least every 4-6 hours day and night) and intensity (infant suckling rather than pumping) of milk removal.

- **Advantages:** enhanced maternal/infant health, bonding, and nutrition; readily available and inexpensive; needs no supplies; free of systemic side effects; acceptable to all religious groups
- **Disadvantages:** high failure rate if not exclusively breastfeeding; only reliable for up to six months, no protection against STDs

STERILIZATION

A 38-year-old multipara has completed her childbearing and is requesting sterilization. All three of her children were delivered vaginally. She has no medical problems and is in good health. General and pelvic examination is unremarkable.

Sterilization is a surgical procedure usually involving ligation of the female oviduct or male vas deferens. After the procedure is performed, there is nothing to forget and nothing to remember. This method is considered permanent and irreversible.

- **Tubal ligation (most common)** modality of pregnancy prevention in the United States). Destruction or removal of a segment of the oviduct is performed in an operating room through a transabdominal approach usually using a laparoscopy or minilaparotomy. Failure rate is 1 in 200; if the procedure fails and pregnancy results, an ectopic pregnancy should be ruled out.
- **Vasectomy:** Destruction or removal of a segment of vas deferens is performed as an outpatient procedure using local anesthesia. Failure rate is 1 in 500. A successful procedure can be confirmed by absence of sperm on a semen specimen obtained 12 ejaculations after the surgery. Sperm antibodies can be found in 50% of vasectomized patients.
- **Hysteroscopic sterilization (Essure):** This a permanently implanted device for female sterilization that requires no surgical incision. In an office procedure, flexible coils are hysteroscopically placed through the vagina and uterus into the isthmic portion of the fallopian tubes. Over about three

months, scar tissue forms around the inserts. The build-up of tissue creates a barrier that keeps sperm from reaching the eggs, thus preventing conception. A hysterosalpingogram is used to confirm tubal blockage.

HOME IN SEASON 1

LEARNING OBJECTIVES

- Take a sexual history
 - Outline the human sexual response cycle
 - List common sexual dysfunctions and their possible causes and treatments
 - Explain the responsibilities of a health professional when examining a sexual assault victim
-

HUMAN SEXUAL RESPONSE CYCLE

A 31-year-old woman, mother of four children, comes to the office stating she has little interest in sexual intercourse with her husband for the past year. She says sex is painful, but she is able to experience orgasm occasionally. She has had no other sexual partners than her husband. These problems are affecting her marriage. She had a tubal sterilization procedure performed after her last delivery two years ago. Medications include thyroid replacement and fluoxetine.

LINEAR MODEL

Desire. In both women and men the desire for sexual activity is also known as libido. Desire is maintained by a balance between **dopamine** stimulation and **serotonin** inhibition. The threshold of response is determined by androgens, especially **testosterone**. This is true for women as well as men.

Excitement. This phase is also known as **arousal**. It is mediated by **parasympathetic** connections to the pelvic organs and results in vascular **engorgement**. Arousal in women is generally slower, responds more to **touch** and **psychic stimuli**, and is manifested by vaginal lubrication. Arousal in men is generally faster, responds more to **visual** stimuli, and is manifested by penile **erection**.

Plateau. This phase entails progression and intensification of the excitement phase. The length of this phase is variable. The neural pathway and physiologic mechanism are the same as excitement.

Orgasm. This phase is mediated by **sympathetic** connections resulting in reflex tonic-clonic **muscle contractions** of the pelvic floor followed by contractions of the uterus. Women have more individual orgasmic **variability** than men. A unique characteristic of women is the potential for consecutive **multiple orgasms**.

Resolution. This phase is marked by a return to basal physiologic state with reversal of vasocongestion and muscle tension. Resolution tends to be faster for men and slower for women.

Refractory Phase. This is a unique characteristic of men and is the period of inability to be aroused before another orgasm. It frequently varies directly with the age of the man.

CIRCULAR RELATIONAL MODEL

Masters and Johnson's **linear**, four-stage **biologic model of sexual response** for both men and women assumes that men and women have similar sexual responses. Many women, however, do not move progressively and sequentially through the phases as described. Women may not even experience all of the phases—for example, they may move from sexual arousal to orgasm and satisfaction without experiencing sexual desire, or they can experience desire, arousal, and satisfaction but not orgasm.

The biologic model **may be limited** because it does not take into account nonbiologic experiences such as pleasure and satisfaction. It also does not place sexuality into the context of the relationship.

Much of female sexual desire is actually a reaction to a partner's sexual interest rather than a spontaneous stirring of the woman's own libido. Women have many reasons for engaging in sexual activity other than sexual hunger or drive, as the traditional model suggests.

The **circular**, variable-stage **relationship model of female sexual response** acknowledges how emotional intimacy, sexual stimuli, and relationship satisfaction affect the female sexual response.

- Female sexual functioning proceeds in a more complex and circuitous manner than does male sexual functioning. Also, female functioning is dramatically and significantly affected by numerous psychosocial issues.
- Many women start from a point of sexual neutrality—where a woman is

receptive to being sexual but does not initiate sexual activity—and the desire for intimacy prompts her to seek ways to become sexually aroused via conversation, music, reading or viewing erotic materials, or direct stimulation. Once she is aroused, sexual desire emerges and motivates.

- The goal of sexual activity for women is not necessarily orgasm, but rather personal satisfaction, which may be orgasm and/or feelings of intimacy and connection.

Non-linear model acknowledges how emotional intimacy, sexual stimuli, and relationship satisfaction affect female sexual response.

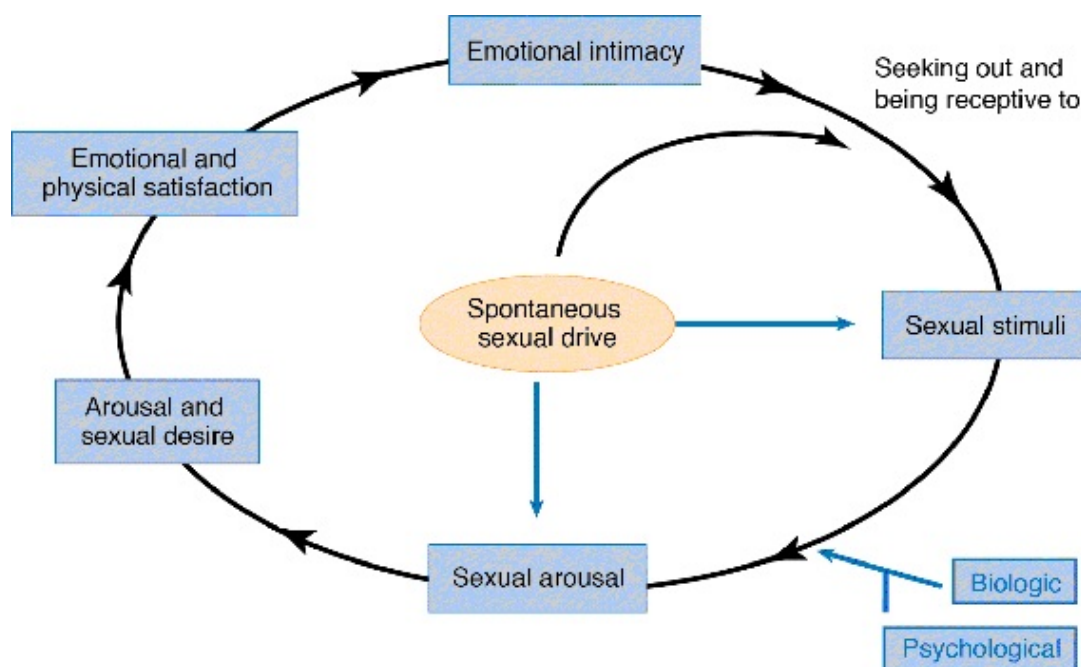

Figure II-10-1. Non-linear Model of Female Sexual Response

Copyright Rosemary Basson, MD

SEXUAL HISTORY-TAKING

The following questions should be asked of all new patients in developing a medical database and problem list.

- **Sexual activity.** Start out with the following initial question: Is the patient currently sexually active? If not now, has she been in past?
- **Current history.** If she is currently sexually active, ask the following: Is the relationship with men or women or both? Is the relationship satisfying? Does she have any difficulty lubricating? Does she have pain with intercourse?
- **Previous history.** What was her age at first intercourse? What is the number of lifetime and current sexual partners? Does she have a history of sexual abuse or rape?

SEXUAL DYSFUNCTION

Each phase of the sexual response cycle can be dysfunctional.

- **Desire disorders.** Decreased sexual desire is the most common female sexual complaint. It may be organic (e.g., low androgens), medication related (e.g., selective serotonin reuptake inhibitors [SSRIs]), or psychological (e.g., poor partner relationship). **Treatment** can be difficult if it is relational in etiology. **Flibanserin** (Addyi), a serotonin 5-HT receptor agonist, is approved for premenopausal women with hypoactive sexual desire disorder that causes distress. Alcohol is contraindicated due to risk of severe hypotension and syncope.
- **Excitement disorders.** This usually results in difficulty in vaginal lubrication. The most common cause is estrogen deficiency. **Treatment** is highly successful.
- **Anorgasmia.** This can be primary or secondary. Inadequate clitoral stimulation is the most common cause. **Treatment** is highly successful using initially self-stimulation then partner education.
- **Dyspareunia.** Since pain with intercourse may arise from both psychological or physical causes, a thorough history and physical examination is essential. **Treatment** is directed at the specific cause found.
- **Vaginismus.** This occurs with painful reflex spasm of the paravaginal thigh adductor muscles. It is the only sexual dysfunction that can be diagnosed on physical examination. **Treatment** is highly successful using vaginal dilators.

SEXUAL ASSAULT

A 21-year-old university student presents to the emergency department stating she was walking home after an evening class when she was assaulted by a male stranger and was raped. She is not crying or upset, but rather looks almost without emotions. She is accompanied by her female roommate.

Definition. Rape is defined as sexual activity without the individual's consent occurring under coercion.

Management.

- **Stabilization.** The first step is to determine the patient's vital signs and take whatever is needed to stabilize them. An informed consent needs to be obtained.
- **History-taking.** Record the events that happened in the patient's own words. Also obtain a reproductive, obstetric, sexual, and contraceptive history.
- **Examination.** A thorough general and pelvic examination should be performed with photographic or drawing documentation of any injuries or trauma.
- **Specimens.** A rape kit should be used to obtain biologic specimens (e.g., vaginal, oral, or anal specimens) for DNA or other evidence for use in potential legal proceedings. These must be appropriately labeled and documented, including signatures of receiving authorities. Also obtain baseline laboratory tests: VDRL, HIV screen, pregnancy test, urine drug screen, and blood alcohol level.

- **Prophylaxis.** Antibiotic therapy should be administered prophylactically for gonorrhea (ceftriaxone 125 mg IM \times 1), chlamydia (azithromycin 1 g PO \times 1), and trichomoniasis (metronidazole 2 g PO \times 1). Antiviral HIV prophylaxis should be administered within 24 hours after exposure, but no medication should be given after 36 hours. Active and passive immunization for hepatitis B is appropriate.
- **Pregnancy prevention.** Administer two tablets of high progestin OCPs immediately, repeating two tablets in 12 h. A newly released formulation of levonorgestrel tablets (Plan B) is available specifically for postcoital pregnancy prevention.

MENSTRUAL ABNORMALITIES

LEARNING OBJECTIVES

- Describe the menstrual cycle
 - Give a differential diagnosis and management of disorders of the menstrual cycle, including premenarchal menstrual bleeding, abnormal vaginal bleeding, and primary/secondary amenorrhea
-

MENSTRUAL PHYSIOLOGY

The menstrual cycle is the cyclic pattern of activity of hypothalamus, pituitary, ovary, and uterus that produces a rhythm of bleeding every month for 30 years or more during the active reproductive phase of a woman's life.

Menarche is the first flow that signifies potential reproductivity. **Menopause** is the termination of the menstrual flow, which signifies diminished ovarian function.

Menstrual cycle occurs with the maturation of the hypothalamic–pituitary–ovarian axis. The hormones produced include gonadotropin-releasing hormone (GnRH) from the hypothalamus, which stimulates follicle-stimulating hormone (FSH) and luteinizing hormone (LH) from the anterior pituitary, which stimulate estrogen and progesterone from the ovarian follicle.

LAYERS OF THE ENDOMETRIUM

Functionalis zone is the superficial layer that undergoes cyclic changes during the menstrual cycle and is sloughed off during menstruation. It contains the spiral arterioles that undergo spasm with progesterone withdrawal.

Basalis zone is the deeper layer that remains relatively unchanged during the menstrual cycle and contains stem cells that function to renew the functionalis. It contains the basal arteries.

PHASES OF THE ENDOMETRIUM

Menstrual phase is defined as the first four days of the menstrual cycle, with the first day of menses taken as day 1. It is characterized by disintegration of the endometrial glands and stroma, leukocyte infiltration, and red blood cell (RBC) extravasation. Sloughing of the functionalis and compression of the basalis occurs.

Proliferative phase follows the menstrual phase and is characterized by endometrial growth secondary to estrogen stimulation, including division of stem cells that migrate through the stroma to form new epithelial lining of the endometrium and new endometrial glands. The length of the spiral arteries also increases. An **estrogen-dominant endometrium is unstable** and, in the presence of **prolonged anovulation**, will **undergo hyperplasia with irregular shedding over time**.

Secretory phase follows the proliferative phase and is characterized by glandular secretion of glycogen and mucus stimulated by progesterone from the corpus luteum. Endometrial stroma becomes edematous, and spiral arteries become convoluted. **A progesterone-dominant endometrium is stable** and will **not undergo irregular shedding**. Regression of the corpus luteum occurs by day 23 if there is no pregnancy, causing decreased levels of progesterone and estradiol and endometrial involution. Constriction of the spiral arteries occurs one day before menstruation, causing endometrial ischemia and release of prostaglandins, followed by leukocyte infiltration and RBC extravasation. The resulting necrosis leads to painful cramps and menstruation. When a pregnancy occurs, the serum β -human chorionic gonadotropin (β -hCG) becomes positive at

day 22–23 of the cycle. The β -hCG becomes positive when the zygote implants into the endometrium, usually 7–8 days after ovulation. Therefore, the serum β -hCG becomes positive before the missed period.

MENSTRUAL CYCLE HORMONES

FSH stimulates the growth of granulosa cells and induces the **aromatase** enzyme that converts androgens to estrogens. It raises the concentration of its own receptors on the granulosa cells. It stimulates the secretion of inhibin from the granulosa cells and is suppressed by inhibin.

LH stimulates the production of androgens by the theca cells, which then get converted to estrogens in the granulosa cells by the aromatase enzyme (two-cell theory). It raises the concentration of its own receptors in FSH-primed granulosa cells. The LH surge, which is dependent on a rapid rise in estrogen levels, stimulates synthesis of prostaglandins to enhance follicle rupture and ovulation. The LH surge also promotes luteinization of the granulosa cells in the dominant follicle, resulting in progesterone production as early as the 10th day of the cycle.

Estrogen is produced in the granulosa cells in response to even low FSH concentrations and stimulates proliferative changes in the endometrium. It has a negative feedback to FSH at the hypothalamic–pituitary level, but has a positive feedback to increase GnRH receptor concentrations. At low estrogen levels there is negative inhibitory feedback for LH release, but as the level of estradiol increase is sustained for 50 hours, there is a transition to a positive stimulatory feedback, leading to the LH surge.

Androgens include androstenedione and testosterone. They are precursors of estrogen and are produced in the theca cells. In lower concentrations they

stimulate aromatase enzyme activity, whereas at high levels they inhibit it.
Androgens inhibit FSH induction of LH receptors.

Progesterone is produced by the corpus luteum and stimulates secretory changes in the endometrium in preparation for blastocyst implantation.

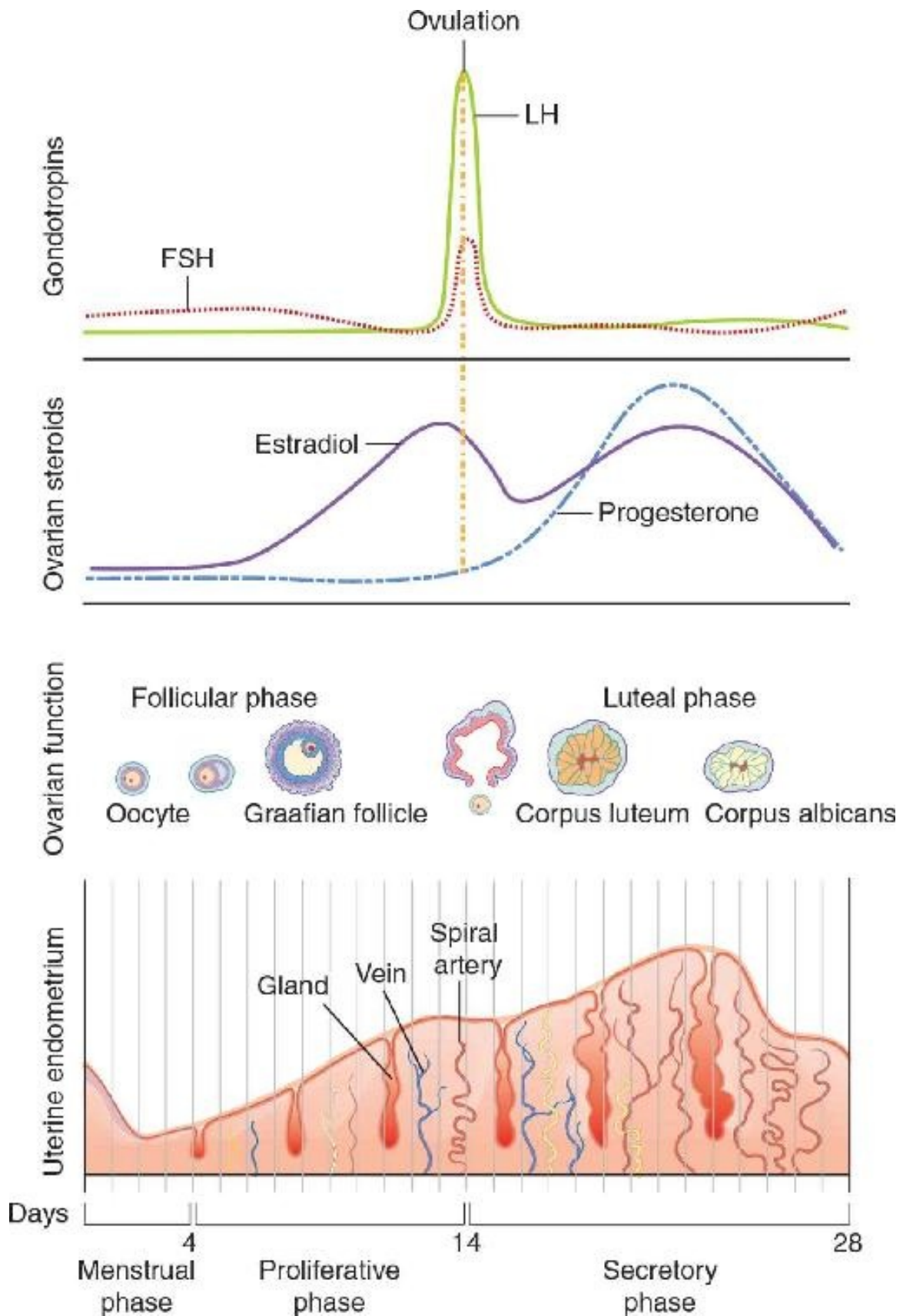

Figure II-11-1. Menstrual Cycle: Pituitary, Ovarian, and Endometrial Correlations

PREMENARCHAL VAGINAL BLEEDING

An 8-year-old girl is brought by her mother to the gynecologist's office because of vaginal bleeding for two weeks. The girl states that she has not taken any medication and gives no history suggestive of sexual abuse. She does not complain of headache or visual disturbance and has been doing well in school. On physical examination she is normal for her age without pubertal changes, and pelvic examination under sedation reveals a vaginal foreign body.

Premenarchal bleeding is bleeding that occurs before menarche (the average age at menarche is age 12). Possible causes include ingestion of estrogen medication, a foreign body that irritates the vaginal lining, a cancer of the vagina or of the cervix (sarcoma botryoides), a tumor of the pituitary or adrenal gland, an ovarian tumor, sexual abuse, or idiopathic precocious puberty. The most common cause of premenarchal bleeding is a foreign body.

Diagnosis and Management.

- **Pelvic examination.** The patient who complains of premenarchal bleeding should have a pelvic examination under sedation. In this examination, evidence of a foreign body, sexual abuse, or tumor is looked for. Sarcoma botryoides typically looks like grapes arising from the vaginal lining or from the cervix.
- **Imaging study.** CT scan or MRI scan of the pituitary, abdomen, and pelvis

should be done. The scans are looking for evidence of a pituitary, ovarian, or adrenal tumor, which may cause early estrogen production.

ABNORMAL VAGINAL BLEEDING

A 31-year-old woman complains of six months of menometrorrhagia. The patient states that she started having menstruation at age 13 and that she has had regular menses until the past six months. The pelvic examination, including a Pap smear, is normal. She has no other significant personal or family history.

Pregnancy

In a patient who has abnormal bleeding during the reproductive age group, pregnancy or a complication must first be considered. Complications of early pregnancy that are associated with bleeding include incomplete abortion, threatened abortion, ectopic pregnancy, and hydatidiform mole.

Diagnosis. Urine or serum β -hCG test is required to confirm pregnancy. If pregnancy is identified vaginal ultrasound will help sort out which pregnancy complication is operative.

Management. Varies with the individual diagnosis.

Anatomic Lesion

If the pregnancy test is negative, then an anatomic cause of vaginal bleeding should be considered. The classic history is that of unpredictable bleeding (without cramping) occurring between normal, predictable menstrual periods (with cramping).

GYN TRIAD

Endometrial Polyp or Submucosal Leiomyoma

- Predictable vaginal bleeding with intermenstrual bleeding
- 33-year-old woman
- Normal height and weight

Various lower and upper reproductive tract factors can cause bleeding:

- Vaginal lesions: lacerations, varicosities, or tumors
- Cervical lesions: polyps, cervicitis, or tumors
- Endometrial lesions: submucous leiomyomas, polyps, hyperplasia, or cancer
- Myometrial lesions: adenomyosis

Diagnosis. A number of tests can be used to for anatomic diagnosis.

- Lower genital tract: pelvic and speculum exam
- Upper genital tract: saline sonogram, endometrial biopsy, or hysteroscopy

Management. Varies according to the individual diagnosis.

Inherited Coagulopathy

Up to 15% of patients with abnormal vaginal bleeding (especially in the adolescent age group) have coagulopathies. Review of systems may be positive for other bleeding symptoms including epistaxis, gingival bleeding, and ecchymoses. Von Willebrand disease is the most common hereditary coagulation abnormality. The three types can vary in severity.

Coagulopathies can be due to vessel wall disorders, platelet disorders, coagulation disorders, and fibrinolytic disorders. Von Willebrand disease arises from a deficiency of von Willebrand factor (vWF), a protein required for platelet adhesion.

Diagnosis. Positive family history and review of systems are helpful for screening. Initial lab tests include CBC with platelet count, PT, and PTT. The best screening test for Von Willebrand disease is a vWF antigen.

Management. Consultation with a hematology specialist for managing patients with inherited coagulopathies.

Dysfunctional Uterine Bleeding (DUB)

If the pregnancy test is negative, there are no anatomic causes for bleeding, and coagulopathy has been ruled out, then the diagnosis of hormonal imbalance should be considered. The classic history is that of bleeding which is unpredictable in amount, duration, and frequency (without cramping).

The most common cause of DUB is anovulation, which results in unopposed estrogen. With unopposed estrogen, there is continuous stimulation of the endometrium with no secretory phase.

An estrogen-dominant endometrium is structurally unstable as it increasingly thickens. With inadequate structural support, it eventually undergoes random, disorderly, and unpredictable breakdown resulting in estrogen breakthrough bleeding.

Diagnosis. Anovulatory cycles can usually be diagnosed from a history of irregular, unpredictable bleeding.

- Bleeding is usually without cramping since there is no PG release to cause myometrial contractions.
- Cervical mucus will be clear, thin, and watery, reflecting the estrogen dominant environment.
- Basal-body temperature (BBT) chart will not show a midcycle temperature rise due to the absence of the thermogenic effect of progesterone.
- Endometrial biopsy will show a proliferative endometrium.

GYN TRIAD

Abnormal Uterine Bleeding

PALM-COEIN Classification (FIGO 2011)

Visualizable by inspection or imaging:

- P: Polyps (AUB-P)
- A: Adenomyosis (AUB-A)
- L: Leiomyoma (AUB-L)
- M: Malignancy (AUB-M)

Needs further workup:

- C: Coagulopathy (AUB-C)
- O: Ovulatory disorders (AUB-O)
- E: Endometrial (AUB-E)
- I: Iatrogenic (AUB-I)
- N: Not yet classified (AUB-N)

Progesterone trial involves administering progestin to stabilize the endometrium, stop the bleeding, and prevent random breakdown. When the progestin is stopped, spiral arteriolar spasm results in PG release, necrosis, and an orderly shedding of the endometrium.

- A positive progesterone trial confirms a clinical diagnosis of anovulation.
- A negative progesterone trial rules out anovulation.

Anovulation can be secondary to other medical conditions. It is important to identify and **correct a reversible cause of anovulation if present.**

- Hypothyroidism is a common cause of anovulation, diagnosed by a high TSH and treated with thyroid replacement.
- In hyperprolactinemia, diagnosed by a serum prolactin test, an elevated prolactin inhibits GnRH by increasing dopamine. Treatment depends on the cause of the elevated prolactin.

Progestin management. Replacement of the hormone that is lacking (progesterone or progestin). These methods help regulate the menstrual flow and prevent endometrial hyperplasia, but do not reestablish normal ovulation.

- Cyclic MPA. Medroxyprogesterone acetate can be administered for the last 7–10 days of each cycle.
- Oral contraceptive pills (OCs). Estrogen-progestin oral contraceptives are often used for convenience. The important ingredient, however, is the progestin—not the estrogen.
- Progestin intrauterine system (LNG-IUS). The levonorgestrel IUS (Mirena or Skyla) delivers the progestin directly to the endometrium. This treatment can significantly decreasing menstrual blood loss.

Other managements. If progestin management is not successful at controlling blood loss, the following generic methods have been successful:

- **NSAIDs** can decrease dysmenorrhea, improve clotting, and reduce menstrual blood loss. They are administered for only five days of the cycle and can be used and can be combined with OCs.
- **Tranexamic acid** (Lysteda) works by inhibiting fibrinolysis by plasmin. It is contraindicated with history of DVT, PE, or CVA, and not recommended with E+P steroids.
- **Endometrial ablation** procedure destroys the endometrium by heat, cold, or microwaves. It leads to an iatrogenic Asherman syndrome and minimal or no

menstrual blood loss. Fertility will be affected.

- **Hysterectomy** (removal of the uterus) is a last resort and performed only after all other therapies have been unsuccessful.

PRIMARY AMENORRHEA

A 16-year-old girl presents with her mother, complaining she has never had a menstrual period. All of her friends have menstruated, and the mother is concerned about her daughter's lack of menstruation. On examination she seems to be well-nourished, with adult breast development and pubic hair present. Pelvic examination reveals a rudimentary vagina. No uterus is palpable on rectal examination.

Amenorrhea means an absence of menstrual bleeding. *Primary* means that menstrual bleeding has never occurred. Primary amenorrhea is diagnosed with an absence of menses at age 14 **without** secondary sexual development or at age 16 **with** secondary sexual development.

GYN TRIAD

Imperforate Hymen

- Primary amenorrhea
- (+) breasts and uterus
- Normal height and weight

The origins of primary amenorrhea can be multiple; the two main categories are anatomic (e.g., vaginal agenesis/septum, imperforate hymen, or Müllerian agenesis) and hormonal (e.g., complete androgen insensitivity, gonadal dysgenesis [Turner syndrome], or hypothalamic-pituitary insufficiency).

Clinical Approach—Preliminary Evaluation

- **Are breasts present or absent?** A physical examination will evaluate secondary sexual characteristics (breast development, axillary and pubic hair, growth). **Breasts are an endogenous assay of estrogen.** Presence of breasts indicates adequate estrogen production. Absence of breasts indicates inadequate estrogen exposure.
- **Is a uterus present or absent?** An ultrasound of the pelvis should be performed to assess presence of a normal uterus.

Breasts Present/Uterus Absent	Müllerian Agenesis(46,XX)	Androgen Insensitivity(46,XY)
Uterus absent?	Idiopathic	MIF
Estrogen from?	Ovaries	Testes
Pubic hair?	Present	Absent
Testosterone level?	Female	Male

Treatment	No hormones Create vagina IVF—surrogate	Estrogen Create vagina Remove testes
<i>Definition of abbreviations:</i> MIF, Müllerian inhibitory factor.		

Table II-11-1. Müllerian Agenesis versus Androgen Insensitivity

Breasts Absent/Uterus Present	Gonadal Dysgenesis(45,X)	HP Axis Failure(46,XX)
FSH	↑	↓
Why no estrogen?	No ovarian follicles	Follicles not stimulated
Ovaries?	“Streak”	Normal
Treatment pregnancy	E + P Egg donor	E + P Induce ovulation (HMG)
Diagnostic test?	—	CNS imaging
<i>Definition of abbreviations:</i> E + P, estrogen and progestin; HMG, human menopausal gonadotropin.		

Table II-11-2. Gonadal Dysgenesis versus HP Axis Failure

GYN TRIAD

Müllerian Agenesis

- Primary amenorrhea
- (+) breasts but (-) uterus
- (+) pubic and axillary hair

GYN TRIAD

Androgen Insensitivity

- Primary amenorrhea
- (+) breasts but (-) uterus
- (-) **pubic and axillary hair**

GYN TRIAD

Gonadal Dysgenesis

- Primary amenorrhea
- (–) breasts but (+) uterus
- ↑ FSH levels

GYN TRIAD

Hypothalamic–Pituitary Failure

- Primary amenorrhea
- (–) breasts but (+) uterus
- ↓ FSH levels

GYN TRIAD

Kallmann Syndrome

- Primary amenorrhea
- (–) breasts but (+) uterus
- Anosmia

Clinical Approach—Based on Findings Regarding Breasts and Uterus

- **Breasts present, uterus present.** Differential diagnosis includes an imperforate hymen, vaginal septum, anorexia nervosa, excessive exercise, and possible pregnancy before first menses.

History and physical examination will identify the majority of specific diagnoses.

Otherwise the workup should proceed as if for secondary amenorrhea.

- **Breasts present, uterus absent.** Differential diagnosis is Müllerian agenesis (Mayer-Rokitansky-Kuster-Hauser syndrome) and complete androgen insensitivity (testicular feminization). Testosterone levels and karyotype help make the diagnosis.

Müllerian agenesis. These are genetically normal females (46,XX) with idiopathic absence of the Müllerian duct derivatives: fallopian tubes, uterus, cervix, and upper vagina; the lower vagina originates from the urogenital sinus.

- Patients develop secondary sexual characteristics because ovarian function is intact; Müllerian ducts do not give rise to the ovaries.
- Normal pubic and axillary hair is present. Testosterone levels are normal female.
- **Management.** Surgical elongation of the vagina for satisfactory sexual

intercourse

Androgen insensitivity. In these genetically male (46,XY) individuals with complete lack of androgen receptor function, their bodies do not respond to the high levels of androgens present.

- Without androgen stimulation, internal Wolffian duct structures atrophy. With testicular Müllerian inhibitory factor present, the Müllerian duct derivatives involute.
 - Without body recognition of dihydrotestosterone, external genitalia differentiate in a female direction. Patients function psychologically and physically as females and are brought up as girls. At puberty, when primary amenorrhea is noted, the diagnosis is made.
 - Female secondary sexual characteristics are present because the testes do secrete estrogens without competition from androgens. No pubic or axillary hair is noted. Testosterone levels are normal male.
 - **Management.** Testes removal at age 20 because the higher temperatures associated with the intra-abdominal position of the testes may lead to testicular cancer. Estrogen replacement is then needed.
- **Breasts absent, uterus present.** Differential diagnosis is gonadal dysgenesis (Turner syndrome) and hypothalamic–pituitary failure. FSH level and karyotype help make the diagnosis.

Gonadal dysgenesis. Turner syndrome (45,X) is caused by the lack of one X chromosome, essential for the presence of normal ovarian follicles. Instead of developing ovaries, patients develop streak gonads. FSH is elevated because of lack of estrogen feedback to the hypothalamus and pituitary. No secondary sexual characteristics are noted.

- **Management.** Estrogen and progesterone replacement for development of the secondary sexual characteristics.

Hypothalamic–pituitary failure. In the patient without secondary sexual characteristic but uterus present by ultrasound, another possibility is the hypothalamic causes of amenorrhea (stress, anxiety, anorexia nervosa,

excessive exercise). FSH will be low. Kallmann syndrome is the inability of the hypothalamus to produce GnRH and also anosmia. The defect is in the area of the brain that produces GnRH, but it's also close to the olfactory center. CNS imaging will rule out a brain tumor.

Management. Estrogen and progesterone replacement for development of the secondary sexual characteristics.

SECONDARY AMENORRHEA

A 32-year-old woman states that her last menstrual period was one year ago. She started menses at age 12 and was irregular for the first couple of years, but since age 14 or 15 she has menstruated every 28–29 days. She has not been pregnant and is concerned about the amenorrhea. She has not been sexually active and has not used contraception. She has no other significant personal or family history. Physical examination, including a pelvic exam, is normal.

GYN TRIAD

Anovulatory Bleeding (Physiologic)

- Irregular, unpredictable vaginal bleeding
- 13-year-old adolescent
- Normal height and weight

Amenorrhea means an absence of menstrual bleeding. *Secondary* means that menstrual bleeding had previously occurred. Secondary amenorrhea is diagnosed with absence of menses for three months **if previously regular menses** or six months **if previously irregular menses**.

There are multiple etiologies for secondary amenorrhea, which can be classified by alterations in FSH and LH levels. They include hypogonadotropic (suggesting hypothalamic or pituitary dysfunction), hypergonadotropic (suggesting ovarian follicular failure), and eugonadotropic (suggesting pregnancy, anovulation, or uterine or outflow tract pathology).

Specific etiology.

GYN TRIAD

Anovulatory Bleeding (Chronic)

- Irregular, unpredictable vaginal bleeding
- 33-year-old woman
- Obese, hypertensive

- **Pregnancy.** The first step is a β -hCG to diagnose pregnancy. This is the most common cause of secondary amenorrhea.
- **Anovulation.** If no corpus luteum is present to produce progesterone, there can be no progesterone-withdrawal bleeding. Therefore, **anovulation** is associated with unopposed estrogen stimulation of the endometrium. Initially the anovulatory patient will demonstrate amenorrhea, but as endometrial hyperplasia develops, irregular, unpredictable bleeding will occur. The causes of anovulation are multiple, including PCOS, hypothyroidism, pituitary adenoma, elevated prolactin, and medications (e.g., antidepressants).
- **Estrogen Deficiency.** Without adequate estrogen priming the endometrium will be atrophic with no proliferative changes taking place. The causes of hypoestrogenic states are multiple, including absence of functional ovarian follicles or hypothalamic–pituitary insufficiency.
- **Outflow Tract Obstruction.** Even with adequate estrogen stimulation and progesterone withdrawal, menstrual flow will not occur if the endometrial cavity is obliterated or stenosis of the lower reproductive tract is present.

Management.

- **Pregnancy Test.** The first step in management of secondary amenorrhea is to obtain a qualitative β -hCG test to rule out pregnancy.

- **Thyrotropin (TSH) Level.** If the β -hCG test is negative, hypothyroidism should be ruled out (TSH level). The elevated thyrotropin-releasing hormone (TRH) in primary hypothyroidism can lead to an elevated prolactin. If hypothyroidism is found, treatment is thyroid replacement with rapid restoration of menstruation.

- **Prolactin Level.**

Medications. An elevated prolactin level may be secondary to antipsychotic medications or antidepressants, which have an anti-dopamine side effect (it is known that the hypothalamic prolactin-inhibiting factor is dopamine).

Tumor. A pituitary tumor should be ruled out with CT scan or MRI of the brain. If a pituitary tumor is found and is <1 cm in its greatest dimension, treat medically with bromocriptine (Parlodel), a dopamine agonist. If >1 cm, treat surgically.

Idiopathic. If the cause of elevated prolactin is idiopathic, treatment is medical with bromocriptine.

- **Progesterone Challenge Test (PCT).** If the β -hCG is negative, and TSH and prolactin levels are normal, administer either a single IM dose of progesterone or seven days of oral medroxyprogesterone acetate (MPA).

Positive PCT. Any degree of withdrawal bleeding is **diagnostic of anovulation**. Cyclic MPA is required to prevent endometrial hyperplasia. Clomiphene ovulation induction will be required if pregnancy is desired.

Negative PCT. Absence of withdrawal bleeding is caused by either inadequate estrogen priming of the endometrium or outflow tract obstruction.

- **Estrogen–Progesterone Challenge Test (EPCT).** If the PCT is negative, administer 21 days of oral estrogen followed by 7 days of MPA.

Positive EPCT. Any degree of withdrawal bleeding is diagnostic of inadequate estrogen. An FSH level will help identify the etiology.

- **Elevated FSH suggests ovarian failure.** If this occurs age <25, the

cause could be Y chromosome mosaicism associated with malignancy, so order a karyotype. **Savage syndrome** or resistant ovary syndrome is a condition in which follicles are seen in the ovary by sonogram, though they do not respond to gonadotropins.

- **Low FSH suggests hypothalamic–pituitary insufficiency.** Order a CNS imaging study to rule out a brain tumor. Whatever the result, women with a positive EPCT will need estrogen-replacement therapy to prevent osteoporosis and estrogen-deficiency morbidity. Cyclic progestins are also required to prevent endometrial hyperplasia.

Negative EPCT. Absence of withdrawal bleeding is diagnostic of either an outflow tract obstruction or endometrial scarring (e.g., **Asherman syndrome**). A hysterosalpingogram (HSG) will identify where the lesion is. Asherman is the result of extensive uterine curettage and infection-produced adhesions. It is treated by hysteroscopic adhesion lysis followed by estrogen stimulation of the endometrium. An inflatable stent is then placed into the uterine cavity to prevent re-adhesion of the uterine walls.

HORMONAL DISORDERS

LEARNING OBJECTIVES

- Describe the causes of premenstrual disorders including precocious puberty
 - Describe normal menopause and approaches to treating symptoms
 - Outline the causes of hirsutism
 - Provide epidemiology, diagnosis, and management information about polycystic ovarian syndrome
 - List the steps for diagnosing infertility and treatment options available
-

PRECOCIOUS PUBERTY

A 6-year-old girl is brought to the office by her mother who has noticed breast budding and pubic hair development on her daughter. She has also experienced menstrual bleeding. Her childhood history is unremarkable until three months ago when these changes began.

The criteria for diagnosis of precocious puberty include development of female secondary sexual characteristics and accelerated growth before age 8 in girls and age 9 in boys. Precocious puberty is more common in girls than boys.

Normal Pubertal Landmarks. Complete puberty is characterized by the occurrence of all pubertal changes.

- The **most common initial change** is thelarche (breast development at age 9–10).
- This is followed by **adrenarche** (pubic and axillary hair at age 10–11).
- Maximal growth rate occurs at age 11 and 12.
- Finally, the last change is **menarche** (onset of menses at age 12–13).

Diagnosis	Female secondary sexual characteristics Accelerated growth <8 years of age in girls	
Normal pubertal landmarks	Thelarche	9–10 years
	Breast development	
	Adrenarche	10–11 years
	Pubic and axillary hair	

Maximal growth	11–12 years
Growth spurt	
Menarche	12–13 years
Onset of first menses	

Table II-12-1. Precocious Puberty

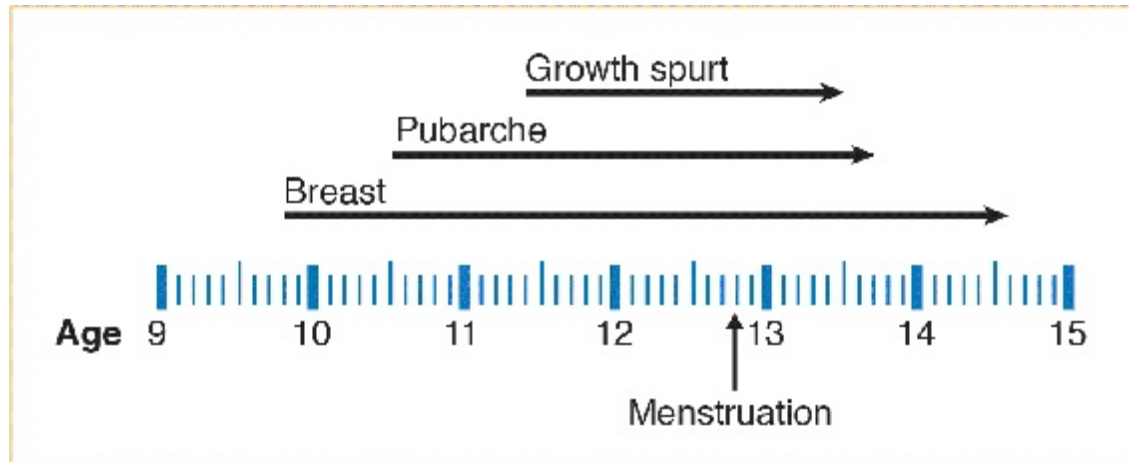

Figure II-12-1. Overview of Puberty

Incomplete isosexual precocious puberty

Incomplete isosexual precocious puberty involves only *one* change: thelarche, adrenarche, or menarche. It is the result of either transient hormone elevation or unusual end-organ sensitivity. Management is conservative.

Complete isosexual precocious puberty

Complete isosexual precocious puberty involves all changes of puberty, including breast development, growth spurt, and menstrual bleeding. The primary concern is premature closure of the distal epiphyses of the long bones, resulting in short stature. Fertility and sexual response are not impaired.

GYN TRIAD

Idiopathic or Constitutional

- Precocious complete isosexual puberty
- 6-year-old girl
- Normal head MRI

GYN TRIAD

CNS Lesions

- Precocious complete isosexual puberty
- 4-year-old girl
- Abnormal head MRI

GYN TRIAD

McCune-Albright Syndrome

- Precocious complete isosexual puberty
- 6-year-old girl
- Café-au-lait skin lesions

GYN TRIAD

Granulosa Cell Ovarian Tumor

- Precocious complete isosexual puberty
- 6-year-old girl
- Pelvic mass

- **Gonadotropin-dependent** occurs because of increased secretion of estrogens that are dependent on premature release of gonadotropins from the hypothalamus and pituitary.

Idiopathic (80% of cases): The **most common explanation** is constitutional without a pathologic process present. Patient typically age 6–7. The diagnosis is usually one of exclusion after CNS imaging is shown to be normal. **Management:** GnRH agonist suppression (leuprolide or Lupron) of gonadotropins until appropriate maturity or height has been reached.

CNS pathology (rare): A CNS pathologic process stimulates hypothalamic release of GnRH, which leads to FSH release and ovarian follicle stimulation of estrogen production. This may include hydrocephalus, von Recklinghausen disease, meningitis, sarcoid, and encephalitis. CNS imaging is abnormal. Patient typically age <6.

Management: Directed at the specific pathologic process.

- **Gonadotropin-independent** occurs when estrogen production is independent of gonadotropin secretion from the hypothalamus and pituitary.

McCune-Albright syndrome (or polyostotic fibrous dysplasia) (5% of cases) is characterized by autonomous stimulation of aromatase enzyme production of estrogen by the ovaries. The syndrome includes multiple cystic bone lesions and **café au lait** skin spots. **Management:** Aromatase

enzyme inhibitor.

Granulosa cell tumor (rare) is a gonadal-stromal cell ovarian tumor that autonomously produces estrogen. A **pelvic mass** will be identified on examination or pelvic imaging. **Management:** Surgical removal of the tumor.

Patients with idiopathic precocious puberty should be maintained with inhibition of the hypothalamic–pituitary–ovarian axis until the chronologic age catches up with the bone age.

Idiopathic	GnRH agonist
CNS lesions	Medical or surgical treatment
Ovarian tumor	Surgical excision
McCune-Albright	Aromatase inhibitors

Table II-12-2. Management of Precocious Puberty

PREMENSTRUAL DISORDERS

PREMENSTRUAL SYNDROME

A 36-year-old patient complains of depression, anxiety, irritability, and breast tenderness, which occur on a monthly basis. On further questioning, the symptoms most commonly occur two weeks before her menstruation and disappear with menses.

Premenstrual syndrome (PMS) (5% of adult women) includes a wide range of physical and emotional difficulties, as well as the more severe affective changes included in premenstrual dysphoric disorder (PMDD). The basis for diagnosis is a **symptom diary** that the patient keeps throughout three menstrual cycles. The specific symptoms are less important than their temporal relationship to the menstrual cycle. All of the following must be present:

- Must be recurrent in at least three consecutive cycles
- Must be absent in the preovulatory phase of the menstrual cycle
- Must be present in the two postovulatory weeks
- Must interfere with normal functioning
- Must resolve with onset of menses

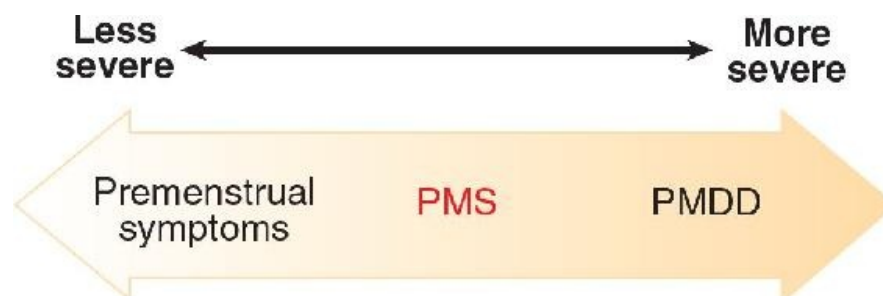

Figure II-12-2. Premenstrual Syndrome Diagnosis by Symptoms

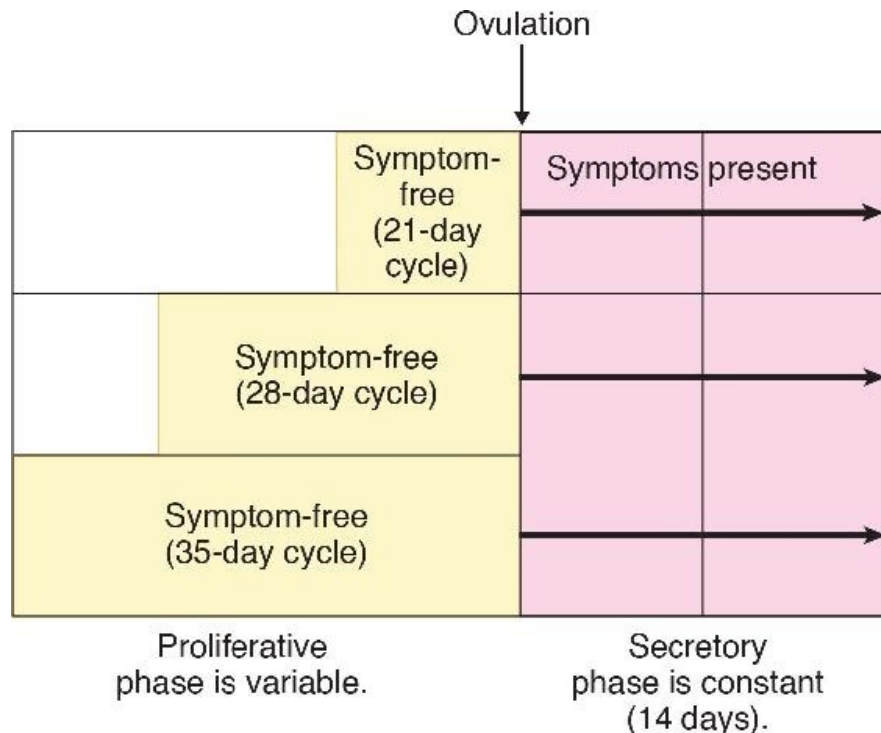

Figure II-12-3. Premenstrual Syndrome Diagnosis by Timing

Symptoms may vary, but they include fluid retention (bloating, edema, breast tenderness), autonomic changes (insomnia, fatigue, heart pounding), emotional symptoms (crying, anxiety, depression, mood swings), and musculoskeletal complaints (headache, muscle aches, joint aches). The most common affective symptom is **mood swings**, and the most common physical symptom is **abdominal bloating**.

Fluid Retention <ul style="list-style-type: none"> • Breast tenderness • Extremity edema • Weight gain • Bloating 	Autonomic <ul style="list-style-type: none"> • Heart pounding • Confusion • Dizziness • Insomnia • Fatigue
Emotional <ul style="list-style-type: none"> • Nervous tension • Mood swings • Depression • Irritability • Anxiety, crying 	Musculoskeletal <ul style="list-style-type: none"> • Muscle aches • Joint aches • Headaches • Cramps

Figure II-12-4. PMS Symptoms

Management. Proven treatments include the following:

- **Selective serotonin reuptake inhibitors (SSRIs).** Fluoxetine hydrochloride, natural progesterone vaginal suppositories, medroxyprogesterone acetate, spironolactone, and vitamin B6 (pyridoxine). All of these options have been proposed for the treatment of PMS, but only fluoxetine, alprazolam, and GnRH agonists have been shown in controlled, double-blind trials to be superior to placebo for the more severe symptoms of PDD. Recently reported double-blind trials of fluoxetine have shown reductions of 40–75% in troublesome behavioral and emotional symptoms. Similar outcomes have been reported for buspirone hydrochloride and meclufenamate sodium in descriptive studies. SSRIs are the **treatment of choice** for emotional symptoms of PMS.
- **Drospirenone/ethinyl estradiol (Yaz),** with the unique progestin drospirenone (DRSP), has been approved by the FDA for the treatment of

PMS. It is a low-dose, monophasic combination oral contraceptive with 24 hormone days and only a four-day hormone-free interval. Studies show that PMS symptoms are decreased with a shorter hormone-free time period. DRSP is an analogue of spironolactone, which differs from other OCP progestins by exhibiting both antimineralocorticoid and antiandrogenic effects.

Unproven treatments include the following:

- **Progesterone therapy** has a long history in the treatment of PMS, but neither natural progesterone (vaginal suppositories) nor progestin therapy has been shown to be any more effective than placebo. Because of both a lack of efficacy and the possibility of inducing menstrual irregularities, these agents should not be used.
- **Diuretics.** Because of the common complaint of “bloating” voiced by many patients with PMS, diuretics such as spironolactone have been advocated. Spironolactone has been studied in double-blind, randomized trials, and the results have been mixed. Although spironolactone may relieve some symptoms for some patients, the lack of consistent response across the studies in the literature suggests that other therapy is more effective.
- **Pyridoxine.** Vitamin B6 in doses of 50–200 mg/d has been suggested as a treatment for PMS. A number of randomized, blinded studies have been performed, but no conclusive findings have emerged. Because of the lack of demonstrated efficacy and the possibility of permanent sensory neuropathy associated with high-dose vitamin B6 consumptions, the use of vitamin B6 should be discouraged.

Nutritional <ul style="list-style-type: none"> • Balanced diet • ↓ caffeine • ↓ sugar • ↓ salt 	Lifestyle <ul style="list-style-type: none"> • Relaxation techniques • Regular exercise • Support groups
Medications <ul style="list-style-type: none"> • Progesterone • Spironolactone • Pyridoxine (B6) 	SSRIs <ul style="list-style-type: none"> • Fluoxetine OCPs <ul style="list-style-type: none"> • Yaz

Figure II-12-5. PMS Treatment

HIRSUTISM

A 28-year-old woman complains of increased hair growth on the face and on the chest. She states that this has been going on for the past 10 years; however, she is more conscious of it at the present time. Her menses are irregular and unpredictable. Even though she has been married for 8 years and never used contraception, she has never been pregnant. On pelvic examination the ovaries bilaterally are slightly enlarged but no other abnormalities are noted.

NOTE

Virilization is excessive male-pattern hair growth in a woman **plus other masculinizing signs** such as clitoromegaly, baldness, lowering of voice, increasing muscle mass, and loss of female body contours.

Hirsutism (5–10% of adult women) is excessive male-pattern hair growth in a woman on the upper lip, chin, chest, abdomen, back, and proximal extremities. It involves the conversion of **vellus hair** (fine, nonpigmented hair) to **terminal hair** (coarse, dark hair) within the hair follicle. This conversion is under the influence of androgens.

In women, androgens are generally produced in only three body locations: the ovaries, the adrenal glands, and within the hair follicle. The workup of hirsutism will seek to identify which of these body locations is producing the androgens that are responsible for the excess terminal hair.

Clinical Approach.

- **History.** Is there a positive family history? What was the age of onset? Was onset gradual or abrupt? Have menstrual periods been irregular or regular? Is medication history positive for androgenic steroids?
- **Examination.** What is body-mass index? Location of excess hair? Evidence of virilization (frontal balding, loss of female body contour, clitoromegaly)? Presence of adnexal masses?

Lab tests will help to identify the elevated free androgens.

- **Dehydroepiandrosterone sulfate (DHEAS)** is produced only in the adrenal

glands. A markedly elevated DHEAS is consistent with an adrenal tumor.

- **17-OH progesterone** is a precursor in the biosynthesis pathway of cortisol. It is elevated in late-onset congenital adrenal hyperplasia (CAH), with 21-hydroxylase deficiency. It is converted peripherally into androgens.
- **Testosterone** is produced by both the ovary and the adrenal glands. A mildly elevated level is suggestive of polycystic ovarian syndrome (PCOS). A markedly elevated level is consistent with an ovarian tumor.

GYN TRIAD

Adrenal Tumor

- Abrupt-onset virilization
- Abdominal/flank mass
- ↑↑ DHEAS levels

Clinical entities

Adrenal tumor: typically the onset has been **rapid** without positive family history.

- **Examination.** Physical examination will show evidence of **virilization**. Pelvic examination is unremarkable.
- **Laboratory tests.** DHEAS level is markedly elevated.
- **Imaging.** CT or MRI scan will show an abdominal-flank mass.
- **Management.** Surgical removal of tumor.

GYN TRIAD

Ovarian Tumor (Sertoli-Leydig)

- Abrupt-onset virilization
- Pelvic mass
- ↑↑ testosterone levels

Ovarian tumor: typically the onset has been **rapid** without positive family history.

- **Examination.** Physical examination will show evidence of **virilization**. An adnexal mass will be palpated on pelvic examination.
- **Laboratory tests.** Testosterone level is markedly elevated.
- **Imaging.** Pelvic U/S will show an adnexal mass.
- **Management.** Surgical removal of the mass, usually a Sertoli-Leydig or hilus cell tumor.

GYN TRIAD

Congenital Adrenal Hyperplasia 21-OH Deficiency

- Gradual-onset hirsutism
- Normal exam
- ↑ 17-OH progesterone

Congenital adrenal hyperplasia (21-hydroxylase deficiency): typically the onset has been **gradual** in the second or early third decade of life and is associated with menstrual irregularities and anovulation. Precocious puberty with short stature is common. Family history may be positive. Late-onset CAH is one of the most common autosomal recessive genetic disorders.

- **Examination.** Physical examination will show evidence of **hirsutism** without virilization. Pelvic examination is unremarkable.
- **Laboratory tests.** Serum 17-OH progesterone level is markedly elevated.
- **Management.** Continuous corticosteroid replacement to arrest the signs of androgenicity and restore ovulatory cycles.

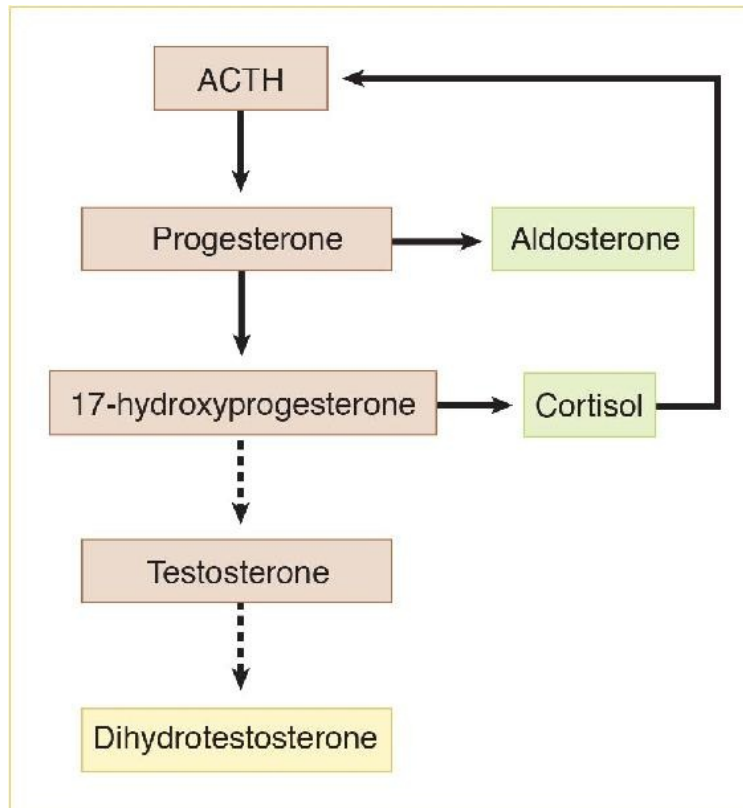

Figure II-12-6. Normal Adrenal Function

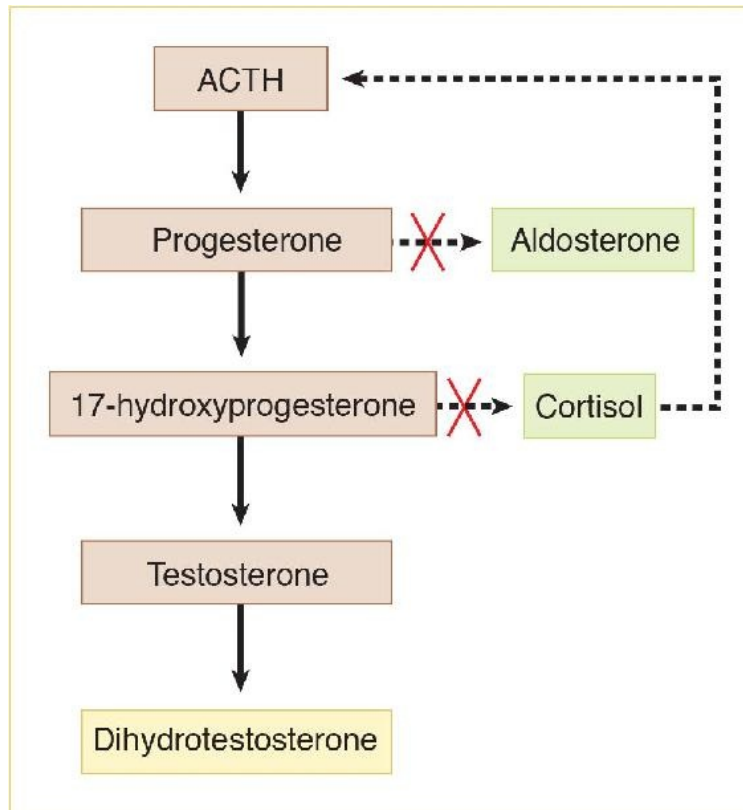

Figure II-12-7. Adrenal Hyperplasia

Polycystic Ovarian Syndrome (PCOS): typically the onset has been **gradual**, frequently with a positive family history. In addition, the history is positive for irregular bleeding and infertility.

- **Examination.** Physical examination usually reveals **hirsutism**, often with obesity and increased acne. Bilaterally enlarged, smooth, mobile ovaries will be palpated on pelvic examination. **Acanthosis nigricans** may be seen.
- **Laboratory tests.** Testosterone level is mildly elevated. LH to FSH ratio is elevated (3:1). Sex hormone binding globulin (SHBG) is decreased.
- **Imaging.** Pelvic U/S will show bilaterally enlarged ovaries with multiple subcapsular small follicles and increased stromal echogenicity.
- **Management.** Combination OCPs, which will lower free testosterone levels in two ways: by suppressing LH stimulation of the ovarian follicle theca cells

and by increasing SHBG (thus decreasing free testosterone). Metformin can decrease insulin resistance and lower testosterone levels.

GYN TRIAD

Idiopathic (Hair Follicle) \uparrow 5- α Reductase Activity

- Gradual-onset hirsutism
- Normal exam
- Normal DHEAS, testosterone, 17-OH progesterone

Idiopathic: typically the onset has been **gradual**, frequently with a positive family history. Menses and fertility are normal. This is the **most common** cause of androgen excess in women.

- **Examination.** Physical examination reveals **hirsutism** without virilization. Pelvic examination is normal.
- **Laboratory tests.** Normal levels of testosterone, DHEAS, and 17-OH progesterone are identified.
- **Management. Spironolactone**, a potassium-sparing diuretic whose mechanism of action as an antiandrogen is twofold: it is an androgen-receptor blocker and it also suppresses hair follicle 5- α reductase enzyme conversion of androstenedione and testosterone to the more potent dihydrotestosterone. **Eflornithine** is the first topical drug for the treatment of unwanted facial and chin hair. It blocks ornithine decarboxylase (ODC), which slows the growth and differentiation of the cells within the hair follicles.

POLYCYSTIC OVARIAN SYNDROME

A 32-year-old woman visits the gynecologist's office complaining of vaginal bleeding, facial hair growth, and obesity. She states that she has noted the facial hair growth for many years and the irregular bleeding has been progressively getting worse during the past six months. She has no other significant personal or family history, and on pelvic examination she has slightly enlarged bilateral ovaries. A rectovaginal examination is confirmatory.

Polycystic ovarian syndrome (PCOS), historically called Stein-Leventhal syndrome, is a condition of chronic anovulation with resultant infertility. The patient presents typically with irregular vaginal bleeding. Other symptoms include obesity and hirsutism.

- **Chronic anovulation.** Instead of showing the characteristic hormone fluctuation of the normal menstrual cycle, PCOS gonadotropins and sex steroids are in a steady state, resulting in anovulation and **infertility**. Without ovulation, there is no corpus luteum to produce progesterone. Without progesterone, there is unopposed estrogen. Endometrium, which is chronically stimulated by estrogen, without progesterone ripening and cyclic shedding becomes hyperplastic with **irregular bleeding**. With time **endometrial hyperplasia** can result, which could progress to endometrial cancer.
- **Increased testosterone.** Increased LH levels cause increased ovarian

follicular theca cell production of androgens. The increased levels of androstenedione and testosterone suppress hepatic production of SHBG by 50%. The combined effect of increased total testosterone and decreased SHBG leads to mildly elevated levels of free testosterone. This results in **hirsutism**. PCOS is one of the **most common** causes of hirsutism in women.

- **Ovarian enlargement.** On ultrasound the ovaries demonstrate the presence of the necklace-like pattern of multiple peripheral cysts (20–100 cystic follicles in each ovary). The increased androgens prevent normal follicular development, inducing premature follicle atresia. These multiple follicles, in various stages of development and atresia, along with stromal hyperplasia and a thickened ovarian capsule result in ovaries that are bilaterally enlarged.

HA	HyperAndrogenism
IR	Insulin Resistance
AN	Acanthosis Nigricans

Table II-12-3. “HA-IR-AN” Syndrome (Polycystic Ovarian Syndrome)

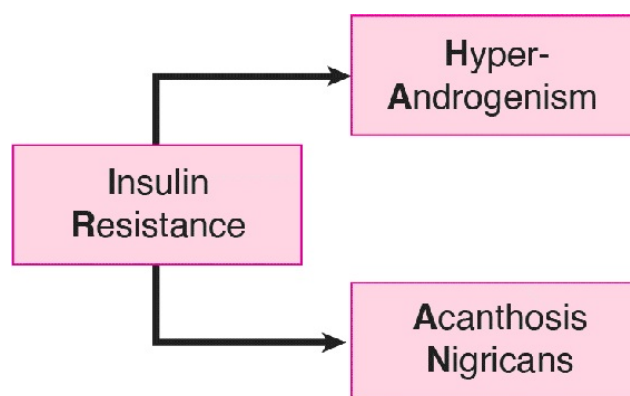

Figure II-12-8. Polycystic Ovarian Syndrome

Diagnosis is based on the Rotterdam criteria, which requires two of the following three findings:

- **Oligomenorrhea** or menstrual dysfunction
- **Hyperandrogenism**, clinically or biochemically
- **Polycystic ovaries** on TV sonogram (≥ 12 peripheral cysts)

Management. Directed toward the primary problem and the patient's desires.

- With **irregular bleeding**, OCPs will normalize the bleeding. The progestin component will prevent endometrial hyperplasia.
- **Hirsutism** can be suppressed two ways: OCPs will (a) lower testosterone production by suppressing LH stimulation of the ovarian follicle theca cells, and (b) increase SHBG (thus decreasing free testosterone). Spironolactone suppresses hair follicle 5- α reductase enzyme conversion of androstenedione and testosterone to the more potent dihydrotestosterone.
- **Infertility.** If patient desires pregnancy, ovulation induction can be achieved through clomiphene citrate or human menopausal gonadotropin. Metformin, a hypoglycemic agent that increases insulin sensitivity, can enhance the likelihood of ovulation both with and without clomiphene.

INFERTILITY

A 30-year-old woman comes to the gynecologist's office complaining of infertility for one year. She and her husband have been trying to achieve pregnancy for more than a year and have been unsuccessful. There is no previous history of pelvic inflammatory disease and she used oral contraception medication for six years. Pelvic examination is normal, and a Pap smear is done.

Infertility (affected by 15% of couples in United States) is defined as the inability to achieve pregnancy with frequent and unprotected sexual intercourse for **12 months if woman age <35** or **6 months if woman age ≥35**. Both male and female factors have to be evaluated in the patient with infertility.

Fecundability is the likelihood of conception occurring with one cycle of appropriately timed mid-cycle intercourse. With the female partner age 20, the fecundity rate is 20%. By age 35, the rate drops to 10%.

INITIAL NONINVASIVE TESTS

Semen analysis

- **Normal values.** Expected findings are volume >2 ml; pH 7.2–7.8; sperm density >20 million/ml; sperm motility >50%; and sperm morphology >50% normal. If values are abnormal, repeat the semen analysis in 4–6 weeks because semen quality varies with time.
- **Timing.** The first step in the infertility evaluation is a semen analysis, which should be obtained after 2–3 days of abstinence and examined within 2 h.
- **Minimally abnormal.** If sperm density is mild to moderately lower than normal, intrauterine insemination may be used. Washed sperm are directly injected into the uterine cavity. Idiopathic oligozoospermia is the most common male infertility factor.
- **Severely abnormal.** If semen analysis shows severe abnormalities, intracytoplasmic sperm injection may be used in conjunction with in vitro fertilization and embryo transfer.
- **No viable sperm.** With azoospermia or failed ICSI, artificial insemination by donor (AID) may be used.

ANOVULATION

Of all causes of infertility, treatment of anovulation results in the greatest success.

- **History.** Typically history is irregular, unpredictable menstrual bleeding, most often associated with minimal or no uterine cramping.
- **Objective data.** A basal body temperature (BBT) chart will not show the typical midcycle temperature elevation. A serum progesterone level will be low. An endometrial biopsy shows proliferative histology.
- **Correctible causes.** Hypothyroidism or hyperprolactinemia
- **Ovulation induction.** The agent of choice is **clomiphene** citrate administered orally for five days beginning on day five of the menstrual cycle. The biochemical structure of clomiphene is very similar to estrogen, and clomiphene fits into the estrogen receptors at the level of the pituitary. The pituitary does not interpret clomiphene as estrogen and perceives a low estrogen state, thus producing high levels of gonadotropins. **HMG** is administered parenterally and is used to induce ovulation if clomiphene fails. Careful monitoring of ovarian size is important because ovarian hyperstimulation is the **most common major side effect** of ovulation induction. When a patient is given clomiphene, her own pituitary is being stimulated to secrete her own gonadotropins, whereas when a patient is administered HMG, the patient is being stimulated by exogenous gonadotropins.

FOLLOW-UP INVASIVE TESTS

Hysterosalpingogram and Laparoscopy

Tubal disease. Assessment of fallopian tube abnormalities is the next step if the semen analysis is normal and ovulation is confirmed.

- **Hysterosalpingogram (HSG).** In this imaging procedure, a catheter is placed inside the uterine cavity, and contrast material is injected. The contrast material should be seen on x-ray images spilling bilaterally into the peritoneal cavity. It should be scheduled during the week after the end of menses after prophylactic antibiotics to prevent causing a recurrent acute salpingitis. No further testing is performed if the HSG shows normal anatomy. If abnormal findings are seen, the extent and site of the pathology are noted and laparoscopy considered.
- **Chlamydia antibody.** A negative IgG Antibody test for chlamydia virtually rules out infection induced tubal adhesions.
- **Laparoscopy.** If potentially correctible tubal disease is suggested by the HSG, the next step in management is to visualize the oviducts and attempt reconstruction if possible (tuboplasty). If tubal damage is so severe surgical therapy is futile, then IVF should be planned.

UNEXPLAINED INFERTILITY

A diagnosis of unexplained fertility is reserved for couples in which the semen analysis is normal, ovulation is confirmed, and patent oviducts are noted.

Approximately 60% of patients with unexplained infertility will achieve a spontaneous pregnancy within the next three years.

Management. Controlled ovarian hyperstimulation (COH) with clomiphene, and appropriately timed preovulatory intrauterine insemination (IUI). The fecundity rates for six months are comparable with IVF with a significantly lower cost and risk.

With IVF, eggs are aspirated from the ovarian follicles using a transvaginal approach with the aid of an ultrasound. They are fertilized with sperm in the laboratory, resulting in the formation of embryos. Single embryo transfer is recommended for most patients to avoid iatrogenic high-order multiple pregnancy.

OVARIAN RESERVE TESTING

Ovarian reserve testing (ORT) (mostly reserved for infertile women age ≥ 35) refers to assessment of the capacity of the ovary to provide eggs that are capable of fertilization. It is a function of (a) the number of follicles available for recruitment, and (b) the health and quality of the eggs in the ovaries.

The most significant factor affecting ORT is a woman's chronological age, with a major decrease around age 35. The ORT tests help predict whether a woman will respond to ovarian stimulation or whether it would be best to proceed directly to in vitro fertilization (IVF).

- **Day 3 FSH level (most commonly used)** is expected to be low due to the feedback of estrogen from the stimulated follicles. An increased FSH occurs if there is follicle depletion.
- **Anti-Müllerian hormone (AMH):** This glycoprotein is produced exclusively by small antral ovarian follicles and is therefore a direct measure of the follicular pool. As the number of ovarian follicles declines with age, AMH concentrations will decline.
- **Antral follicle count (AFC)** is the total number of follicles measuring 2–10 mm in diameter that is observed during an early follicular phase transvaginal sonogram. The number of AF correlates with the size of the remaining follicle pool retrieved by ovarian stimulation. AFC typically declines with age.

MENOPAUSE

A 53-year-old woman visits the gynecologist's office complaining of hot flashes, vaginal dryness, and irritability. She states that her symptoms started one year ago and have progressively been getting worse. Her last gynecologic examination was two years ago, at which time her mammogram was normal.

Menopause is a retrospective diagnosis and is defined as 12 months of amenorrhea. It is associated with the elevation of gonadotropins (FSH and LH). The mean age of 51 years is genetically determined and unaffected by pregnancies or use of steroid contraception. Smokers experience menopause up to two years earlier.

GYN TRIAD

Premature Ovarian Failure r/o Y Chromosome Mosaic

- Hot flashes, sweats
- Age 25 years
- ↑ FSH level

- **Premature menopause** occurs age 30–40 and is mostly idiopathic, but can also occur after radiation therapy or surgical oophorectomy.
- **Premature ovarian failure** occurs age <30 and may be associated with autoimmune disease or Y chromosome mosaicism.

The etiology of menopausal symptoms is lack of estrogen.

Diagnosis. The laboratory diagnosis of menopause is made through serial identification of elevated gonadotropins.

Clinical Findings. The majority of menopausal symptoms and signs are caused by a lack of estrogen.

- **Amenorrhea (most common symptom** is secondary amenorrhea): menses typically become anovulatory and decrease during a period of 3–5 years known as perimenopause.
- **Hot flashes** (75% of menopausal women): unpredictable profuse sweating and sensation of heat, probably mediated through the hypothalamic thermoregulatory center. Obese women are less likely to undergo hot flashes, owing to peripheral conversion of androgens to estrone in their peripheral adipose tissues.

- **Reproductive tract.** Low estrogen leads to decreased vaginal lubrication, increased vaginal pH, and increased vaginal infections.
- **Urinary tract.** Low estrogen leads to increased urgency, frequency, nocturia, and urge incontinence.
- **Psychic.** Low estrogen leads to mood alteration, emotional lability, sleep disorders, and depression.
- **Cardiovascular disease (most common cause of mortality (50%) in postmenopausal women).** Prevalence rises rapidly after menopause.
- **Osteoporosis,** a disorder of decreased bone density, leads to pathologic fractures when density falls below fracture threshold

OSTEOPOROSIS

The most common bone type of osteoporosis is trabecular bone. The **most common anatomic site** is in the vertebral bodies, leading to crush fractures, kyphosis, and decreased height. Hip and wrist fractures are the next most frequent sites.

Diagnosis. The **most common** method of assessing bone density is with a **DEXA** scan (dual-energy x-ray absorptiometry). The **most common** method of assessing **calcium loss** is 24-h urine hydroxyproline or NTX (N-telopeptide, a bone breakdown product).

The **most common risk factor** is positive family history in a thin, white female. Other risk factors are steroid use, low calcium intake, sedentary lifestyle, smoking, and alcohol.

Prevention. Maximum bone density is found in the mid-20s. Maintenance of bone density is assisted by both lifestyle and medications.

Lifestyle	Ca ²⁺ and vitamin D intake
	Weight-bearing exercise
	Stop cigarettes and alcohol
Medical	Historic gold standard for comparing therapies: estrogen replacement
	Inhibit osteoclasts: bisphosphonates (alendronate, risedronate)
	Increase bone density: SERMs (raloxifene)
Definition of abbreviations: SERMs, selective estrogen receptor modulators.	

Table II-12-4. Osteoporosis

- **Lifestyle.** Calcium and vitamin D intake, weight-bearing exercise, and elimination of cigarettes and alcohol.
- **Medications.** Bisphosphonates (e.g., alendronate, risedronate) inhibit osteoclastic activity. Selective estrogen receptor modulators (SERMs; e.g., raloxifene) increase bone density. Bisphosphonates and SERMs are the first choices for osteoporosis treatment. Calcitonin and fluoride have also been used. While estrogen is a highly effective therapy, it should not be primarily used to treat osteoporosis because of concerns detailed in the next paragraph.

HORMONE REPLACEMENT THERAPY

There are both **benefits** and **risks** associated with hormone replacement therapy.

GYN TRIAD

Limitations of WHI

- Women with prominent vasomotor symptoms, the most common reason for initiating HT, were excluded from the study.
- The mean age of 63 was 10 years past the age that most women begin HT, thus missing the “window of opportunity” immediately after menopause.
- The same hormone dose was used in both older and younger women.

- Estrogen therapy continues to be the most effective and FDA-approved method for relief of menopausal vasomotor symptoms (hot flashes), as well as genitourinary atrophy and dyspareunia.
- The Women’s Health Initiative (WHI) study of the National Institutes of Health (NIH) studied 27,000 postmenopausal women with mean age 63. These included women with a uterus on hormone therapy (HT), both estrogen and progestin, and hysterectomized women on estrogen therapy (ET) only.

Excludes patients with vasomotor symptoms

Primary indication for hormone replacement

Mean patient age was 63 years

Missed the 10-year “window of opportunity”

Same dose of hormone for all ages

Older women don’t need as a high dose as do younger women

Patients were not all healthy

Hypertension (40%), ↑ cholesterol (15%), diabetes mellitus (7%), myocardial infarction (3%)

Table II-12-5. Critique of Women’s Health Initiative Study

- **Benefits:** Both HT and ET groups in WHI had decreased osteoporotic fractures and lower rates of colorectal cancer.
- **Risks:** Both HT and ET groups in WHI were found to have small increases in

deep vein thrombosis (DVT). The HT group also had increased heart attacks and breast cancer, but these were not increased in the ET group.

	Estrogen and Progestin	Estrogen Only
Vaginal dryness	Benefit	Benefit
Hot flashes	Benefit	Benefit
Vasomotor symptoms	Benefit	Benefit
Osteoporosis	Benefit	Benefit
Breast cancer	Risk	No change
Heart disease	Risk	No change
Stroke	Risk	Risk

Table II-12-6. WHI–Benefit and Risk (Mean Age of 63 Years)

Estrogen can be administered by oral, transdermal, vaginal, or parenteral routes. All routes will yield the benefits described.

- The **most common current regimen** is oral estrogen and progestin given continuously.
- Women without a uterus can be given continuous estrogen.
- All women with a uterus should also be given progestin therapy to prevent endometrial hyperplasia.

Contraindications for hormone replacement therapy include personal history of an estrogen-sensitive cancer (breast or endometrium), active liver disease, active thrombosis, or unexplained vaginal bleeding.

In 2013, the **Global Consensus Statement on Menopausal Hormonal Therapy (MHT)** by the International Menopause Society made the following recommendations.

Proven Benefits of MHT and Only Indications For Use.

- **Vasomotor symptoms.** MHT is the most effective treatment for vasomotor symptoms associated with menopause at any age, but benefits are more likely to outweigh risks for symptomatic women age <60 or within 10 years after menopause.
- **Vaginal dryness.** Local low-dose estrogen therapy is preferred for women whose symptoms are limited to vaginal dryness or associated discomfort with intercourse.
- **Premature menopause.** In women with premature ovarian insufficiency, systemic MHT is recommended at least until the average age of the natural menopause.

Benefits of MHT but Not Indications For Use.

- **Osteoporosis.** MHT is effective and appropriate for the prevention of osteoporosis-related fractures in at-risk women age <60 or within 10 years after menopause.
- **Coronary heart disease.** Findings depend on the kind of MHT used.
 - Estrogen-alone (ET)** may decrease coronary heart disease and all-cause mortality in women age <60 and within 10 years of menopause.
 - Estrogen plus progestogen (HT)** in this age group shows a similar trend for decreased mortality but no significant increase or decrease in coronary heart disease has been found.

Risks of MHT.

- The **risk of venous thromboembolism (VTE) and ischemic stroke** increases with oral MHT but the absolute risk is rare age <60. Observational studies point to a lower risk with transdermal therapy.
- The **risk of breast cancer** in women age >50 associated with MHT is a complex one. The increased risk of breast cancer is primarily associated with the addition of a progestogen to estrogen therapy (HT) and related to the duration of use. The risk of breast cancer attributable to HT is small and decreases after treatment is stopped. Current safety data do not support the use of MHT in breast cancer survivors.

Administration of Menopausal Hormone Therapy (MHT).

- **Uterus present or absent.** Estrogen as a single systemic agent (ET) is appropriate in women after hysterectomy, but additional progestogen (HT) is required in the presence of a uterus.
- **Individualized management.** The option of MHT is an individual decision in terms of quality of life and health priorities, as well as personal risk factors such as age, time since menopause, and risk of venous thromboembolism, stroke, ischemic heart disease, and breast cancer.
- **Dose and duration.** Dose and duration of MHT should be consistent with treatment goals and safety issues, and thus should be individualized.
- **Bioidentical hormones.** The use of custom-compounded bioidentical hormone therapy is not recommended.

Estrogen alternatives

In patients with contraindications to estrogen-replacement therapy, **SERMs** can be used. These are medications with estrogen agonist effects in some tissues and

estrogen antagonist effects on others. Although protective against the heart as well as bone, these medications do not have much effect on hot flashes and sweats.

- **Tamoxifen** is a SERM with endometrial and bone agonist effects, but breast antagonist effects.
- **Raloxifene** has bone agonist effects, but endometrial antagonist effects.

THE FEMALE DREAM

LEARNING OBJECTIVES

- Describe normal breast development
 - Differentiate between benign breast disorders and breast cancer, in terms of diagnosis and treatment
-

NORMAL BREAST DEVELOPMENT

EMBRYOLOGY

Breasts begin developing in the embryo about 7–8 weeks after conception, consisting only of a thickening or ridge of tissue.

- From weeks 12–16, tiny groupings of cells begin to branch out, laying the foundation for future **ducts** and milk-producing **glands**. Other tissues develop into muscle cells that will form the nipple (the protruding point of the breast) and areola (the darkened tissue surrounding the nipple).
- In the later stages of pregnancy, maternal hormones cause fetal breast cells to organize into branching, tube-like structures, thus forming the milk ducts. In the final 8 weeks, lobules (milk-producing glands) mature and actually begin to secrete a liquid substance called colostrum.
- In both female and male newborns, swellings underneath the nipples and areolae can easily be felt, and a clear liquid discharge (colostrum) can be seen.

PUBERTY

From infancy to just before puberty, there is no difference between female and male breasts.

- With the beginning of female puberty, however, the release of estrogen—at first alone, and then in combination with progesterone when the ovaries are functionally mature—causes the breasts to undergo dramatic changes that culminate in the fully mature form.
- This process, on average, takes 3–4 years and is usually complete by age 16.

ANATOMY

The breast is made of lobes of glandular tissue with associated ducts for transfer of milk to the exterior and supportive fibrous and fatty tissue. On average, there are 15–20 lobes in each breast, arranged roughly in a wheel-spoke pattern emanating from the nipple area. The distribution of the lobes, however, is not even.

NOTE

Refer to chapter 1 for a discussion of Tanner stages.

- There is a preponderance of glandular tissue in the upper outer portion of the breast. This is responsible for the tenderness in this region that many women experience prior to their menstrual cycle.
- About 80–85% of normal breast tissue is fat during the reproductive years. The 15–20 lobes are further divided into lobules containing alveoli (small sac-like features) of secretory cells with smaller ducts that conduct milk, to larger ducts, and finally to a reservoir that lies just under the nipple. In the nonpregnant, nonlactating breast, the alveoli are small.
- During pregnancy, the alveoli enlarge. During lactation, the cells secrete milk substances (proteins and lipids). With the release of oxytocin, the muscular cells surrounding the alveoli contract to express the milk during lactation.
- Ligaments called **Cooper's ligaments**, which keep the breasts in their characteristic shape and position, support breast tissue. In the elderly or during pregnancy, these ligaments become loose or stretched, respectively, and the breasts sag.
- The lymphatic system drains excess fluid from the tissues of the breast into the axillary nodes. Lymph nodes along the pathway of drainage screen for foreign bodies such as bacteria or viruses.

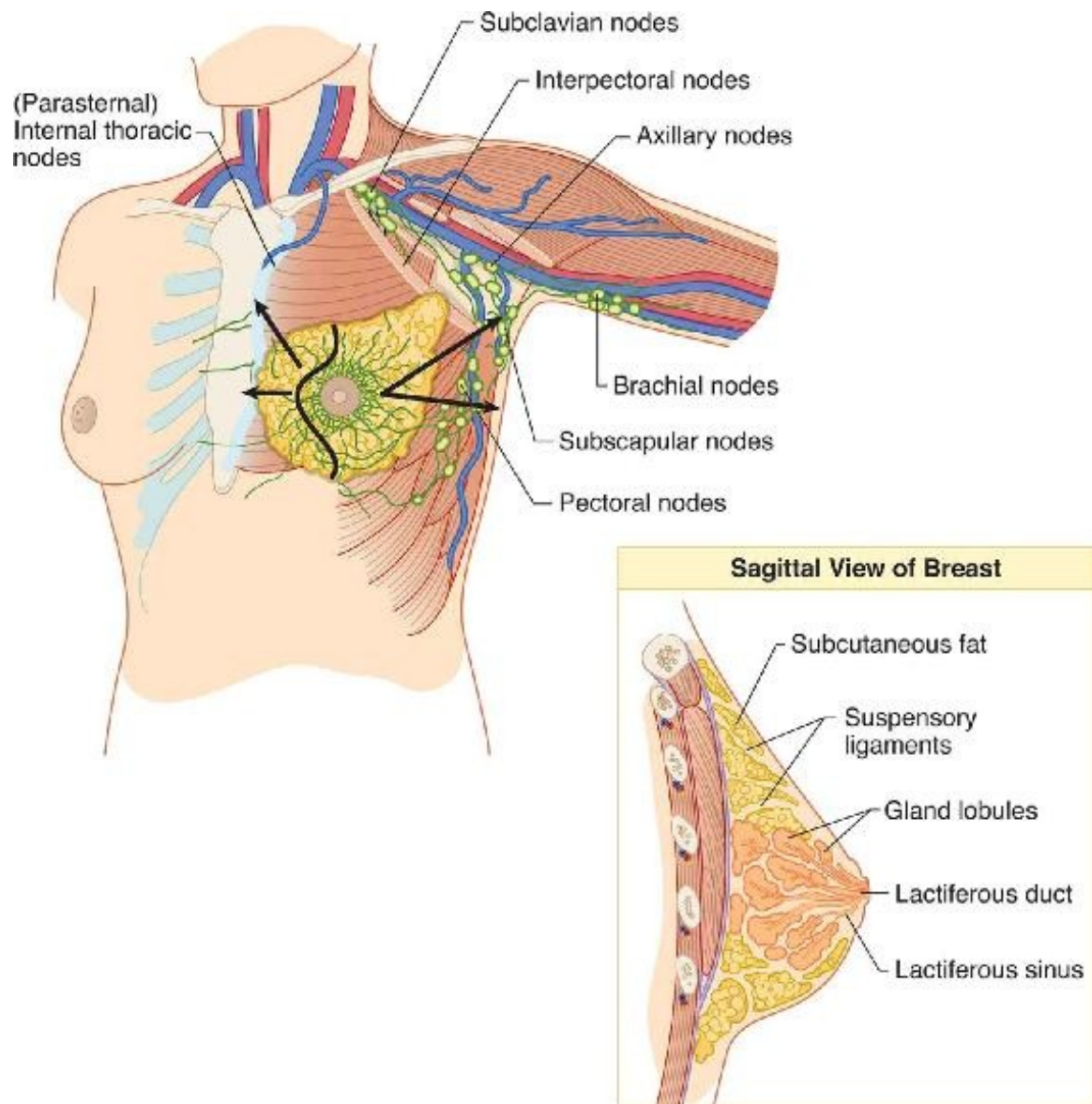

Figure II-13-1. Breast

HORMONES

Reproductive hormones are important in the development of the breast in puberty and in lactation.

- **Estrogen**, released from the ovarian follicle, promotes the growth ducts.
- **Progesterone**, released from the corpus luteum, stimulates the development of milk-producing alveolar cells.
- **Prolactin**, released from the anterior pituitary gland, stimulates milk production.
- **Oxytocin**, released from the posterior pituitary in response to suckling, causes milk ejection from the lactating breast.

LACTATION

- The breasts become fully developed under the influence of **estrogen**, **progesterone**, and **prolactin** during pregnancy. **Prolactin** causes the production of milk, and **oxytocin** release (via the suckling reflex) causes the contraction of smooth-muscle cells in the ducts to eject the milk from the nipple.
- The first secretion of the mammary gland after delivery is colostrum. It contains more protein and less fat than subsequent milk, and contains IgA antibodies that impart some **passive immunity** to the infant. Most of the time it takes 1–3 days after delivery for milk production to reach appreciable levels.
- The expulsion of the placenta at delivery initiates milk production and causes the drop in circulating estrogens and progesterone. **Estrogen** antagonizes the positive effect of prolactin on milk production.
- The physical stimulation of suckling causes the release of oxytocin and stimulates prolactin secretion, causing more milk production.

MAMMOGRAPHY

Mammography is an outpatient office radiologic procedure.

NOTE

The conflicting recommendations for age to start mammography are the result of differing views of “harm versus benefit” studies.

- Mammography may be a screening test for breast cancer when performed on asymptomatic women. Screening typically uses 2 views of each breast: **craniocaudal** and **lateral**. The patient is encouraged to lean in toward the device to image as much of the breast tissue as possible.
- Recommended **age to start mammograms** varies among medical organizations, ranging from age 40–50.

Start screening at age 40 gives potentially earlier cancer diagnosis (benefit) but at the cost of higher false-positives with unnecessary follow-up testing and anxiety (harms). False-negatives occur more in younger women and those with denser breasts.

Start screening at age 50 gives fewer false-negatives (benefit) but at a cost of potentially later diagnosis (harm).

The best strategy is for doctors to assess individual patient risk and engage in **shared decision-making** with the patient.

- Mammography may also be performed because of a breast complaint (e.g., breast mass, nipple discharge, abnormal screening mammogram); in those cases many images are taken, some under higher magnification to better visualize the target area.
- **Risks:** ionizing radiation exposure 0.7 mSv (about the same that the average person receives from background radiation in three months [1 Rad = 10 mSv])

BENIGN BREAST DISORDERS

CYSTIC BREAST MASS

A 40-year-old menstruating woman had a 2 cm cystic breast mass confirmed by breast ultrasonography.

NOTE

Mammograms are discussed in detail in Gynecology, chapter 1.

Diagnosis. Cyst aspiration and fine-needle aspiration are important components in the preliminary diagnosis of breast disorders. Fine-needle aspiration of a palpable macrocyst, the appropriate procedure for this patient, can be performed in an office setting. Interpretation of fine-needle aspiration requires the availability of a trained cytopathologist.

Management. Preaspiration mammography should be obtained. If the cyst disappears and the cytology is benign, no further workup is required.

FIBROCYSTIC BREAST CHANGES

A 30-year-old woman experiences bilateral breast enlargement and tenderness, which fluctuates with her menstrual cycle. On physical examination the breast feels lumpy, and the patient indicates a sensitive area with a discrete 1.5 cm nodule, which she says is consistently painful. A fine-needle aspiration is performed, and clear fluid is withdrawn. Clinically the cysts resolved.

Diagnosis. Cyclic premenstrual mastalgia is often associated with fibrocystic changes of the breast, a condition that is no longer considered a disease but a heterogeneous group of disorders. Breast discomfort may be accompanied by a palpable mass. Fine-needle aspiration can easily distinguish whether a mass is solid or cystic. The procedure requires no special skill other than stabilizing the mass so that needle aspiration can be done with precision. The goal of cyst aspiration is complete drainage of the cyst with collapse of the cyst wall.

Management.

- **Mass disappears.** If the cyst fluid is clear, it may be discarded. If the cyst fluid is grossly bloody, it should be sent for cytologic examination to rule out the possibility of intracystic carcinoma. After aspiration, the affected area must be palpated to determine whether there is a residual mass. If there is no residual mass, the patient may be reexamined in 4–6 weeks for the reaccumulation of fluid. If fluid reaccumulates, it may be aspirated again.
- **Mass persists.** A mass that persists requires further workup. A persistent accumulation is managed by mammography and excision. Because changes

such as hematoma related to aspiration may affect mammographic appearances, it is recommended that mammography not be performed until two weeks after aspiration. Definitive evaluation of a persistent mass requires excisional biopsy.

- **Conservative.** Ultrasonography is useful in distinguishing cysts from solid masses. If ultrasonography has been performed before aspiration and has shown a cyst with distinct smooth contours, an alternative management plan would be conservative follow-up with serial ultrasound scans. If the cyst disappears on aspiration and the fluid is clear, no further workup is required.

BREAST FIBROADENOMA

A 25-year-old woman visits the gynecologist for routine annual examination. During the examination she has a palpable, rubbery breast mass, which has been present and stable for the past two years. The pathology report of fine-needle aspiration was consistent with fibroadenoma.

Diagnosis. Fibroadenomas are the **most common breast tumors** found in adolescents and young women. In approximately 15% of patients they occur as multiple lesions. Clinically, fibroadenomas are discrete, smoothly contoured, rubbery, nontender, freely moveable masses. The most distinctive gross feature of fibroadenomas that allows them to be distinguished from other breast lumps is their mobility. Fibroadenomas arise from the epithelium and stroma of the terminal duct lobular unit, most frequently in the upper outer quadrant of the breast. An association of fibroadenomas with the development of breast cancer has not been well established. Any associated increases in breast cancer risk depends on the presence of proliferative changes in the fibroadenoma itself or in the surrounding breast and on a family history of breast carcinoma.

Although cysts and fibroadenomas may be indistinguishable on palpation, ultrasound examination easily distinguishes cystic from solid lesions. On fine-needle aspiration, cysts typically collapse, whereas samples from a fibroadenoma present a characteristic combination of epithelial and stromal elements.

Management.

- **Conservative.** Some clinicians advocate conservative management of fibroadenomas, especially in young women, because they can be diagnosed by ultrasonography and core-needle biopsy or fine-needle aspiration with a high degree of confidence, and in some cases they will resolve. A survey of patient preferences, however, has revealed that many women choose excisional biopsy even when they are assured that the lesion is benign by fine-needle aspiration.
- **Excision.** Typically, the lesion is “shelled out” with a surrounding thin rim of breast tissue to avoid the necessity of re-excision in the rare instances when the tumor proves to be a **phyllodes tumor**. This is a mixed epithelial and stromal tumor that has benign, borderline, and malignant variants. The biology of the phyllodes tumor is determined by its stromal elements; in its fully malignant form, it behaves as a sarcoma.

MAMMOGRAPHY

MICROCALCIFICATIONS

A 45-year-old woman visits her gynecologist after having her yearly mammogram done. The mammogram reveals a “cluster” of microcalcifications.

Diagnosis. A geographic cluster of microcalcifications is nonpalpable. Although most of these lesions are benign, approximately 15–20% represent early cancer. An occult lesion requires stereotactic needle localization and biopsy under mammographic guidance. The coordinates of the lesion are calculated by the computer according to the basic principles of stereotaxis. The radiologist selects the length of the biopsy needle, and a core biopsy is obtained. The procedure is performed in an outpatient setting.

Management. Treatment is based on the established histologic diagnosis.

PERSISTENT BREAST MASS

A 35-year-old woman has a persistent breast mass after a fine-needle aspiration has been performed. The breast mass is confirmed by ultrasonography.

Diagnosis. With the combination of physical examination, fine-needle aspiration or core biopsy, and mammography, open biopsies are being performed less frequently. Excisional biopsy has the advantage of a complete evaluation of the size and histologic characteristics of the tumor before definitive therapy is selected. An excisional biopsy is usually recommended in the following circumstances:

- Cellular bloody cyst fluid on aspiration
- Failure of a suspicious mass to disappear completely upon fluid aspiration
- Bloody nipple discharge, with or without a palpable mass
- Skin edema and erythema suggestive of inflammatory breast carcinoma, and a needle core biopsy cannot be performed

In the past, recurrent or persistent simple breast cysts were routinely excised. Because of improvement in ultrasonographic technology, these cysts may now be followed conservatively. This patient, who has had a fine-needle aspiration before, is a candidate for an excisional biopsy.

Management. Treatment is based on the established histologic diagnosis.

BLOODY NIPPLE DISCHARGE

A 60-year-old woman comes to the gynecologist's office complaining of a left breast bloody nipple discharge.

Diagnosis. A bloody nipple discharge usually results from an intraductal papilloma. The treatment is total excision of the duct and papilloma through a circumareolar incision. Modern ductography does not reliably exclude intraductal pathology and is not a substitute for surgery in patients with pathologic discharge. Its utility is in identifying multiple lesions or lesions in the periphery of the breast.

Management. Treatment is based on the established histologic diagnosis.

BREAST CANCER

A 65-year-old woman visits the gynecologist with a solid 2 cm mass in the upper outer quadrant of the left breast. A biopsy of the lesion is done, which is consistent with “infiltrating ductal breast cancer.”

Breast cancer continues to be the **most common cancer** diagnosed in women of western industrialized countries. In 2018, an estimated 266,00 new cases of invasive breast cancer are expected to be diagnosed in women in the United States, along with 64,000 new cases of non-invasive (in situ) breast cancer.

Management. The preferred treatment for most patients with stage I or II breast cancer is considered to be breast-conserving therapy with a wide excision, axillary lymph node dissection or sentinel lymph node biopsy, and radiotherapy. Lymphatic mapping and sentinel lymph node biopsy are new procedures that offer the ability to avoid axillary lymph node dissection and its associated morbidity in patients with small primary tumors who are at low risk of axillary node involvement, while still offering nodal staging information.

Prognostic Factors. Some of the key decisions in the current management of primary breast cancer involve the need for prognostication. Prognostic factors serve to identify those patients who might benefit from adjuvant therapy.

- **Lymph node status.** This is important in determining cancer staging and treatment options. Axillary lymph node status is the most important factor in the prognosis of patients with breast cancer. As the number of positive axillary lymph nodes increases, survival rate decreases and relapse rate

increases. An adequate dissection usually contains at least 10 lymph nodes; however, because these tumors in 25–30% of patients with negative nodes eventually recur, other biologic prognostic factors also are needed.

- **Tumor size.** This correlates with the number of histologically involved lymph nodes; however, it is also an independent prognostic factor, particularly in node-negative women. The use of size of the tumor as the most significant prognostic factor is problematic because 15% of patients with small tumors have positive nodal involvement.
- **Receptor status.** It is standard practice to determine both estrogen and progesterone receptor status at the time of diagnosis for definitive surgical therapy. Although hormone receptor status correlates with the prognosis, it does so to a lesser degree than nodal status. Hormone receptor determination is, however, of critical importance as a predictive factor. A predictive factor is any measurement associated with response or lack of response of a particular therapy.

Estrogen receptor status has clearly shown to be a predictive factor for hormone therapy, either in the adjuvant therapy or the metastatic disease setting. **HER-2** (also known as HER-2.neu and c-erbB-2) is an epidermal growth factor receptor on the surface of a cell that transmits growth signals to the cell nucleus.

Approximately 25–30% of breast cancers overexpress HER-2, and overexpression of the receptor is associated with poor prognosis. This may be more of a reflection of the biologic correlates of HER-2 overexpression, e.g., rapid tumor cell proliferation, larger tumor size, and loss of hormone receptors, than an independent prognostic indicator.

- **DNA ploidy status.** DNA ploidy status of tumors is determined by flow cytometry. It measures the average DNA per cell. Tumors can be classified as diploid with normal DNA content or aneuploid. Disease-free survival rates are

significantly worse in patients with aneuploid tumors than in those with diploid tumors; however, it is unclear whether ploidy has an independent prognostic value.

INFILTRATING DUCTAL CARCINOMA

This is the **most common breast malignancy**, accounting for 80% of breast cancers. Most are unilateral and start as atypical ductal hyperplasia, which may progress to ductal carcinoma in situ (DCIS), which then may break through the basement membrane and progress to invasive ductal carcinoma. Over time the tumor will become a stony hard mass as it increases in size and undergoes a fibrotic response.

INFILTRATING LOBULAR CARCINOMA

This is the **second most common breast malignancy**, accounting for 10% of breast cancers. Most are unilateral and start as lobular carcinoma in situ (LCIS), which then may break through the basement membrane and progress to invasive lobular carcinoma. The prognosis is better with lobular than with ductal carcinoma.

INFLAMMATORY BREAST CANCER

This is an uncommon breast malignancy that can mimic **mastitis**. Usually, there is no single lump or tumor. It is characterized by rapid growth with early metastasis. As the lymphatics get blocked, the breast becomes erythematous, swollen, and warm to examination. The edematous skin of the breast appears pitted, like the skin of an orange, giving the classic **peau d'orange** appearance.

PAGET DISEASE OF THE BREAST/NIPPLE

This is an uncommon breast malignancy with a generally better prognosis than infiltrating ductal carcinoma. The lesion is pruritic and appears red and scaly; it is often located in the nipple spreading to the areola. The skin appearance can mimic dermatosis like eczema or psoriasis. The nipple may become inverted and discharge may occur. It is almost always associated with DCIS or infiltrating ductal carcinoma.

BREAST CANCER RISK FACTORS

BRCA 1 or 2 gene mutation	RR 15
Ductal or Lobular CIS	RR 15
Atypical hyperplasia	RR 4
Breast irradiation age <20	RR 3
Positive family history	RR 3

SENTINEL NODE BIOPSY

A sentinel node (SLN) is the first lymph node(s) to which cancer cells are likely to spread from the primary tumor. Cancer cells may appear in the sentinel node before spreading to other lymph nodes. A dye is injected near the tumor to allow flow to the SLN. A biopsy of the dye-stained node is performed to help determine the extent or stage of cancer. Because SLN biopsy involves the removal of fewer lymph nodes than standard lymph node removal procedures, the potential for side effects is lower.

NODE-POSITIVE EARLY BREAST CANCER

A healthy 55-year-old woman had a lumpectomy (negative margins) and axillary node dissection for a 2.5 cm tumor in the upper outer quadrant of the left breast, with three positive lymph nodes. The tumor was positive for both estrogen and progesterone receptors. She comes to the gynecologist's office wanting an opinion about further therapy.

Breast-conserving therapy with a wide excision (lumpectomy), axillary dissection (or sentinel node biopsy), and radiation therapy are considered the preferred treatment for most patients with stage I or II breast cancer.

In patients at moderate or high risk of developing systemic metastasis, it is preferable to give adjuvant therapy, beginning with chemotherapy followed by radiation therapy.

This patient has a high risk of recurrence because of the presence of lymph node metastasis, and it would be inappropriate to withhold further therapy. Another high risk factor here is that her tumor is larger than 1 cm.

A large number of prospective randomized trials, as well as recent overviews and meta-analysis of adjuvant systemic therapy, have determined that both chemotherapy and tamoxifen therapy reduce the odds of recurrence in breast cancer patients. A few randomized clinical trials and the overview of meta-analysis of randomized clinical trials have suggested that the combination of chemotherapy and tamoxifen is superior to chemotherapy alone or tamoxifen alone in postmenopausal patients with node-positive breast cancer. Women with

estrogen receptor-negative breast cancer appear to have no improvement in recurrence or survival from tamoxifen use.

It has been established that combination chemotherapy is superior to single-agent therapy, and that 4–6 cycles of combination therapy are as effective as >6 cycles of treatment.